**Case Report** 

# Unexpected Collection of Pulmonary Venous Blood from a Pulmonary Artery Catheter: A Case Report

# Naomi Ono,<sup>1</sup> Junko Nakahira,<sup>1,\*</sup> Sayuri Matsunami,<sup>1</sup> Toshiyuki Sawai,<sup>1</sup> and Toshiaki Minami<sup>1</sup>

<sup>1</sup>Department of Anesthesiology, Osaka Medical College, Takatsuki, Japan

<sup>\*</sup> *Corresponding author*: Junko Nakahira, Department of Anesthesiology, Osaka Medical College, 2-7 Daigaku-machi, Takatsuki, Osaka 569-8686, Japan. Tel: +81-726831221, Fax: +81-726846552, E-mail: ane052@osaka-med.ac.jp

Received 2016 September 28; Accepted 2016 October 10.

#### Abstract

**Background:** Pressure and waveform at the catheter tip are continuously monitored during catheterization of pulmonary artery to ensure accurate catheter placement. We present a case in which pulmonary venous blood was unexpectedly collected from the pulmonary artery catheter despite pulmonary artery pressure and waveform detection at the catheter tip, and describe the measures taken to correct the catheter placement.

**Case Presentation:** A 74-year-old male underwent mitral valve plasty for cardiac failure caused by mitral valve regurgitation. Preoperative transthoracic echocardiography showed no septal shunt. The pulmonary artery was catheterized through a sheath introducer in the right jugular vein, and the balloon was inflated after insertion of a 15-cm catheter. The catheter was advanced until a pulmonary artery waveform was detected and the pulmonary artery wedge pressure was 21 mmHg at end-expiration. The balloon was deflated and the catheter tip was pulled back 3 cm. Pulmonary artery waveforms and appropriate a and v waves were detected, and transesophageal echocardiography confirmed the location of the catheter tip in the right pulmonary artery. The first collected blood sample had an oxygen partial pressure of 358.8 mmHg, carbon dioxide partial pressure of 20.1 mmHg, and oxygen saturation of 99%, indicating pulmonary venous blood. The pulmonary artery catheter was pulled back 5 cm, but a second blood sample showed the same results. The catheter was pulled back a further 6 cm while the location of the catheter tip was monitored on Xray fluoroscopy. Blood gas testing through the catheter tip showed oxygen saturation of 84.4 % and oxygen partial pressure of 41.6 mmHg. Surgery was performed uneventfully. Postoperative chest radiographs showed proper placement of the pulmonary artery catheter, but radiographs on postoperative day 1 showed over-insertion, although the insertion length was unchanged. The catheter was removed. The patient was discharged 2 months postoperatively.

**Conclusions:** Our case highlights the fact that the tip of the pulmonary artery catheter can easily advance into a peripheral branch of the pulmonary artery and cause pulmonary venous blood to be sampled instead of pulmonary arterial blood. A variety of monitoring techniques are needed to confirm accurate catheter placement.

Keywords: Pulmonary Artery Catheter, Blood Sampling, Pulmonary Artery, Blood Sampling, Pulmonary Artery, Case Report

# 1. Introduction

The pulmonary artery (PA) catheter is usually inserted while the pressure waveform detected from the catheter tip is continuously monitored (1). The detection of the PA wedge pressure (PAWP) indicates when the catheter tip is located in the PA. The PA blood sample is then collected through the catheter tip. The inserted length of the PA catheter varies according to parameters including the size of the cardiac chambers and the course of the PA catheter. Blood must not be sampled while the PA branch is obstructed with an inflated balloon because this may cause the PA branch to rupture (2-4). Here, we report our experience of a case in which pulmonary venous blood was unexpectedly collected via the PA catheter tip, even though the blood pressure and waveform at the PA catheter tip were typical of those in the PA.

#### 2. Case Presentation

A74-year-old male with the height of 162 cm and weight of 68 kg was scheduled for mitral valve plasty for cardiac failure caused by mitral valve regurgitation. An atrial septal defect had been surgically closed when the patient was 56 years old. Preoperative oral medications were digoxin, furosemide, aspirin, and warfarin. The patient also had chronic atrial fibrillation. The cardiothoracic ratio on a preoperative chest radiograph was 72%. Preoperative transthoracic echocardiography showed severe mitral regurgitation with an annulus enlargement and decreased posterior leaflet mobility, ejection fraction of 70%, estimated PA pressure of 65 mmHg, moderate pulmonary hypertension, and tricuspid regurgitation with a peak pressure gradient of 46 mmHg. There was no residual shunt at the atrial septum. Renal function was mildly reduced without electrolyte disturbance. Preoperative percutaneous

Copyright © 2016, Iranian Society of Regional Anesthesia and Pain Medicine (ISRAPM). This is an open-access article distributed under the terms of the Creative Commons Attribution-NonCommercial 4.0 International License (http://creativecommons.org/licenses/by-nc/4.0/) which permits copy and redistribute the material just in noncommercial usages, provided the original work is properly cited.

oxygen saturation was 98%.

Anesthesia was induced via intravenous administration of propofol, remifentanil, rocuronium, and sevoflurane inhalation. Volume-controlled ventilation was started with a fraction of inspired oxygen ( $FiO_2$ ) of 0.6, tidal volume of 0.8 mL/kg, and a positive end-expiratory pressure of 0 cmH2O. A transesophageal echocardiography probe was inserted. General anesthesia was maintained with inhalation of sevoflurane, and intravenous administration of remifentanil and rocuronium.

After endotracheal intubation, a central venous catheter was inserted from the right internal jugular vein at the level of the thyroid cartilage; the inserted length was 10 cm from the site where the catheter was inserted transcutaneously. A PA catheter sheath introducer® (Edwards Lifesciences, CA, USA) was then inserted into the right internal jugular vein at the level of the cricoid cartilage. The PA was catheterized with a Swan Ganz thermodilution catheter® (Edwards Lifesciences) of size 8 Fr and length 110 cm. After a 15-cm PA catheter inserted through the sheath, the balloon was inflated with 1.5 mL of air. We slowly advanced the tip of the PA catheter forwards, while monitoring the pressure and detecting its waveform from the catheter tip. When the tip of the PA catheter showed the PA pressure waveforms, systolic pressure of 32 mmHg and diastolic of 21 mmHg following right ventricular pressure, the PAWP was 21 mmHg at the end-expiration. We then deflated the balloon and pulled the tip of the PA catheter back 3 cm so that the inserted length was 58 cm from the sheath inlet. We confirmed that the tip of the PA catheter showed a waveform typical of the PA and appropriate a and v waves, and also transesophageal echocardiography showed that the tip of the PA catheter was located in the right PA.

We collected 0.5 mL of blood through the tip of the PA catheter without inflating the catheter balloon. The blood sample had an oxygen partial pressure  $(PaO_2)$  of 358.8 mmHg, carbon dioxide partial pressure  $(PaCO_2)$  of 20.1 mmHg, and oxygen saturation of 99% (Table 1).

Alveolar PaO<sub>2</sub> is calculated as follows:

 $PaO_2 = (PB - 47 \text{ mmHg}) \times FiO_2 - PaCO_2 / 0.8$ 

Where PB: atmospheric pressure,  $FiO_2$ : fraction of inspired oxygen, and PaCO<sub>2</sub>: partial pressure of carbon dioxide in arterial blood. In the present case, PaO<sub>2</sub> was calculated as 374.5 mmHg after PB of 760 mmHg, FiO<sub>2</sub> of 0.6, and PaCO<sub>2</sub> of 32.0 mmHg applied to the equation. The blood sample collected from the tip of the PA catheter showed a PaO<sub>2</sub> of 358.8 mmHg; therefore, the sample must have either been from the pulmonary vein or alveolar blood. We have never performed blood sampling from the pulmonary veins, because sampling from pulmonary veins requires obstruction of the PA branch. We thought that the tip of the PA catheter had been over-inserted into a branch of the PA and pulled the tip of the PA catheter back 5 cm, but the second blood sample showed the same results (Table 1). We then pulled the PA catheter back until the inserted length of the PA catheter was 47 cm, while watching the location of the catheter tip on X-ray fluoroscopy (Figure 1A and 1B). The blood gas testing on a sample collected through the catheter tip showed an oxygen saturation of 84.4% and  $PaO_2$  of 41.6 mmHg (Table 1). The surgical procedure was performed without problems.

Postoperative chest radiography showed proper placement of the PA catheter, but a chest radiograph taken the next day showed over-insertion, although the insertion length was unchanged (Figure 2A and 2B). The PA catheter was removed from the patient. The postoperative course was uneventful, but long-term rehabilitation was required. The patient was discharged from the hospital 2 months after the surgery.

#### 2.1. Consent

Written informed consent was obtained from the patient for publication of this case report and any accompanying images. A copy of the written consent is available for review by the Editor-in-Chief of this journal.

## 3. Discussion

The PA catheter is usually inserted while continuously monitoring the pressure and its waveform from the catheter tip. After the waveform and pressures of the right atrium, right ventricle, and PA confirmed on the monitor, the PA branch can be wedged and the PAWP is shown on the monitor. After about 2 - 3 cm of the PA catheter pulled back with the balloon deflated in order to avoid obstruction of the PA branch, the PA catheter is fastened to the skin with thread and tape. Because the tip of the PA catheter is advanced under the guidance of monitoring of intracardiac blood pressures and their waveforms, the exact location of the catheter tip cannot be detected until transesophageal echocardiography or chest radiography is performed (1). In the present case, the PA catheter was inserted quickly, but over-insertion was first detected after blood testing and X-ray fluoroscopy. Blood testing could provide enough information to determine over-insertion.

Major and minor complications caused by PA catheterization include bleeding from PA, pneumothorax, ventricular arrhythmia, complete heart block, carotid and subclavian arterial puncture, catheter sepsis, endocarditis, pulmonary embolism, difficulty in catheter removal, pseudoaneurysm, thrombosis, pulmonary infarction, balloon rupture, catheter knotting, and cardiac tamponade (2-5). Fac-

Inserted Length of PA Catheter, cm	58	58	-	53	47
Site of blood Sampling	Tip of PA Catheter	Opening 26 cm from the Tip	Radial Artery	Tip of the PA Catheter	Tip of the PA Catheter
FiO <sub>2</sub>	0.6	0.6	0.6	0.6	0.6
рН	7.64	7.48	7.49	7.59	7.48
PaO <sub>2</sub> , mmHg	358.8	37.0	310.0	340.6	41.6
PaCO <sub>2</sub> , mmHg	20.1	37.1	32.0	22.0	36.2
SpO2, %	99.7	78.2	100.0	99.7	84.4
Base excess, mEq/L	2.1	3.4	2.2	0.7	0.7

Table 1. Parameters of Blood Sampled Through the Pulmonary Artery Catheter From Various Sites

Abbreviations: FiO<sub>2</sub>, fraction of inspired oxygen; PA, pulmonary artery; PaO<sub>2</sub>, oxygen partial pressure; PaCO<sub>2</sub>, carbon dioxide partial pressure; SpO<sub>2</sub>, oxygen saturation.

Figure 1. Intraoperative X-ray Fluoroscopy Images

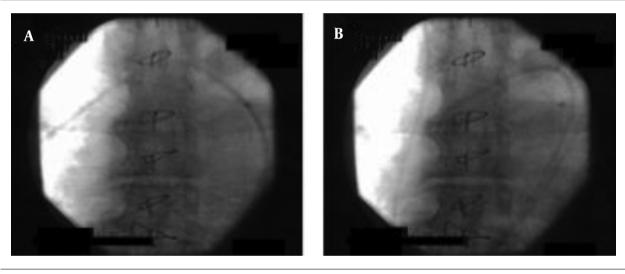

A, The inserted catheter length was 53 cm; B, the inserted catheter length was 47 cm.

tors associated with increased risk of PA injury include female sex, age above 60 years, pulmonary hypertension, improper balloon inflation, and active anticoagulation treatment (6, 7).

In the present case, the tip of the PA catheter showed PA pressure and its waveform just before blood sampling, and the balloon was not inflated when the blood was taken. The unexpected sampling results may be attributable to the followings: movement of the catheter tip to a peripheral branch of the PA because of negative pressure created when taking the blood sample, increase in left atrial pressure and backward flow of pulmonary venous blood due to severe mitral regurgitation, and/or insertion of the catheter tip into an intrapulmonary shunt (Figure 3). Although there were no obvious intrapulmonary shunts in the pre- and post-operative computed tomography images in this case, small shunts may have been presented.

When using cardiopulmonary bypass for cardiothoracic surgery, the catheter tip may accidentally show the PAWP when weaning from cardiopulmonary bypass, because the course of the PA catheter varies and the catheter tip can easily move to a peripheral branch of the PA because of the collapse of the cardiac chambers (8). The appropriate site of the catheter tip is the hilum of the lung, and if the PAWP must be measured intra- and postoperatively, the catheter tip can be easily advanced using a cover for the PA catheter.

The use of PA catheterization has decreased recently (9); however, PA catheterization is still needed for patients with shock and patients undergoing cardiovascular surgery because it gives important information on accurate PA pressure and PAWP in patients with pulmonary

#### Figure 2. Postoperative Chest Radiographs

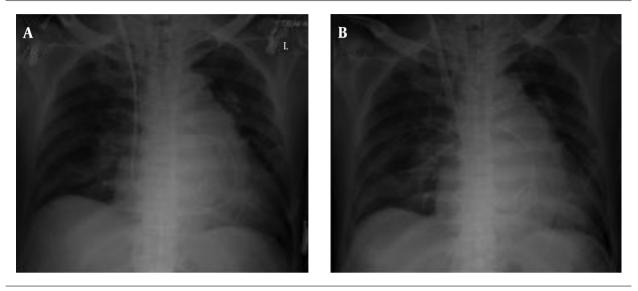

A, The postoperative image showed appropriate placement of the pulmonary artery catheter; B, the image taken on postoperative day 1 showed that the catheter tip had moved peripherally.

Figure 3. Schema of Three Possible Reasons for the Unexpected Sampling of Venous Blood Through the Pulmonary Artery Catheter Tip

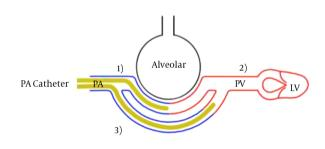

1) Movement of the catheter tip to a peripheral branch of the pulmonary artery caused by negative pressure during blood sampling, 2) increase in left atrium pressure caused by severe mitral regurgitation and backflow from the pulmonary veins, and 3) insertion of the catheter into an intrapulmonary shunt. PA, pulmonary artery; PV, pulmonary vein; IV, left ventricle.

hypertension (10, 11). Although the physician who inserted the PA catheter in the present case was not a pulmonary and critical care fellow, she was an anesthetic fellow with catheterization experience in over 50 cases, and also an expert cardiovascular anesthesiologist observed the catheterization. The shape of the loop of the PA catheter can vary, especially in dilated cardiac chambers. If the loop is small, the tip can be over-inserted. Thus, the catheter tip can move easily, and over-insertion must be avoided by pulling the catheter back several centimeters at catheterization.

#### 3.1. Conclusions

We experienced a case in which pulmonary venous blood was unexpectedly sampled through the PA catheter tip, even though the blood pressure at the PA catheter tip showed PA pressure. This indicates that the PA catheter tip can easily advance into a peripheral branch of the PA, and that the over-inserted catheter should be pulled back immediately with careful monitoring to ensure correct catheter placement in order to avoid PA rupture.

## Acknowledgments

None.

## Footnotes

Authors' Contribution: Naomi Ono collected the data and wrote the case report. Junko Nakahira helped write the manuscript and edit the figures. Sayuri Matsunami helped write the manuscript. Toshiyuki Sawai assisted with the literature review. Toshiaki Minami revised and approved the manuscript. All authors read and approved the final manuscript.

**Financial Disclosure:** Junko Nakahira and Toshiaki Minami reported receiving research grant, KAKENHI (grantsin-aid for scientific research) from the Japan society for the promotion of science.

Funding/Support: Self-funding.

**Conflict of Interests:** The authors declare that they have no competing interests.

# References

- Aggarwal N, Kupfer Y, Yoon TS, Tessler S. Pulmonary artery catheter coiled in the main pulmonary artery trunk. *BMJ Case Rep.* 2013 Jul 4;2013 doi:10.1136/bcr-2013-200049. [PubMed: 23833008].
- Boyd KD, Thomas SJ, Gold J, Boyd AD. A prospective study of complications of pulmonary artery catheterizations in 500 consecutive patients. *Chest.* 1983;84(3):245–9. doi: 10.1378/chest.84.3.245. [PubMed: 6884097].
- Elliott CG, Zimmerman GA, Clemmer TP. Complications of pulmonary artery catheterization in the care of critically ill patients. A prospective study. *Chest.* 1979;**76**(6):647–52. doi: 10.1378/chest.76.6.647. [PubMed: 510002].
- Shammaa ML, Hassan M, Bittar MN. Pulmonary artery catheter induced pulmonary haemorrhage. BMJ Case Rep. 2009 doi: 10.1136/bcr.11.2008.1233.
- Nellaiyappan M, Omar HR, Justiz R, Sprenker C, Camporesi EM, Mangar D. Pulmonary artery pseudoaneurysm after Swan-Ganz catheterization: a case presentation and review of literature. *Eur Heart J Acute Cardiovasc Care*. 2014;3(3):281–8. doi: 10.1177/2048872613520252. [PubMed: 24470440].

- Kearney TJ, Shabot MM. Pulmonary artery rupture associated with the Swan-Ganz catheter. *Chest.* 1995;**108**(5):1349–52. doi: 10.1378/chest.108.5.1349. [PubMed: 7587440].
- Feng WC, Singh AK, Drew T, Donat W. Swan-Ganz catheter-induced massive hemoptysis and pulmonary artery false aneurysm. *Ann Thorac Surg.* 1990;**50**(4):644–6. [PubMed: 2222056].
- Watanabe M, Yamauchi M, Iwasaki S, Asano M, Namiki A. [A case of pulmonary artery rupture due to pulmonary artery catheter malposition after the weaning of cardiopulmonary bypass]. *Masui*. 2003;**52**(7):786–8. [PubMed: 12910987].
- Tukey MH, Wiener RS. The current state of fellowship training in pulmonary artery catheter placement and data interpretation: a national survey of pulmonary and critical care fellowship program directors. *J Crit Care.* 2013;28(5):857–61. doi: 10.1016/j.jcrc.2013.06.003. [PubMed: 23876703].
- D'Alto M, Romeo E, Argiento P, D'Andrea A, Vanderpool R, Correra A, et al. Accuracy and precision of echocardiography versus right heart catheterization for the assessment of pulmonary hypertension. *Int J Cardiol.* 2013;**168**(4):4058–62. doi: 10.1016/j.ijcard.2013.07.005. [PubMed: 23890907].
- Tonelli AR, Minai OA. Saudi Guidelines on the Diagnosis and Treatment of Pulmonary Hypertension: Perioperative management in patients with pulmonary hypertension. *Ann Thorac Med.* 2014;9(Suppl 1):S98–S107. doi: 10.4103/1817-1737.134048. [PubMed: 25077004].