Published online 2019 December 1.

Research Article

Comparison of the Ketamine-Lidocaine and Fentanyl-Lidocaine in Postoperative Analgesia in Axillary Block in Upper Limb Fractures By Ultrasound Guidance

Reza Akhondzadeh¹, Mahboobe Rashidi^{1,*}, Mohammadreza Gousheh¹, Alireza Olapour¹ and Bahrammohamad Tasbihi¹

¹Department of Anesthesiology, Pain Research Center, Ahvaz Jundishapur University of Medical Sciences, Ahvaz, Iran

^c Corresponding author: Department of Anesthesiology, Pain Research Center, Ahvaz Jundishapur University of Medical Sciences, Ahvaz, Iran. Email: rashidi.mahbobe@yahoo.com

Received 2019 April 29; Revised 2019 October 12; Accepted 2019 October 25.

Abstract

Background: Regional anesthesia provides safe anesthesia for upper extremity surgery. Axillary plexus block approach for hand and forearm surgery is commonly used. The use of adjuvants in combination with local anesthetics for peripheral nerve blocks enhances the quality and duration of anesthesia and postoperative analgesia.

Methods: This double-blind clinical trial was performed on 60 patients who were candidates for the surgery of upper extremity fractures with ASA I and II classes. The patients were randomly divided into two equal groups (n = 30). The intervention group 1 received 4 mg/kg lidocaine 1% and 50 μ g fentanyl and the intervention group 2 received 4 mg/kg lidocaine 1% and 30 mg ketamine during the axillary block. After the necessary monitoring, a pinprick test was performed to evaluate sensory block, and a three-point scale test for the motor block was performed for median, ulnar, radial and musculocutaneous nerves. The duration of postoperative analgesia, the time of the first request for a painkiller, and the amount of opioid received were compared in the two groups.

Results: Onset of sensory and motor block was shorter in the fentanyl group but did not differ significantly. The sensory and motor block length was slightly higher in the fentanyl group, but no significant difference was observed. The severity of pain (VAS) and the mean of received opioid (pethidine) were significantly lower in the fentanyl group 24 hours after the surgery (P < 0.0001). The duration of postoperative analgesia and the time of the first request for painkiller were longer in the fentanyl group, but there was no significant difference.

Conclusions: The severity of pain and analgesic intake in the fentanyl group decreased significantly. Therefore, fentanyl is a better drug than ketamine for using as an adjuvant in the axillary block.

Keywords: Upper Extremity Fractures, Axillary Block, Fentanyl, Ketamine, Postoperative Analgesia

1. Background

Today, trauma is one of the main problems that threaten the health of the community. In the Third World and developing countries, which make up about 15% of the world's population, 11% of the total disability is caused by traumatic disease (1). Upper extremity fractures are some of the things that can have long-lasting effects on a person's life due to organ failure and disability (2). The upper extremity surgery is performed under the general anesthesia or regional block. Recently, the regional block has been used more often than general anesthesia. Performing this block in patients with difficult airway and underlying comorbid diseases is believed to be beneficial (3). Lower hospital stay, lower financial cost, and avoidance of general anesthesia complications, postoperative analgesia, and reduced opioid use and increased patient satisfaction are remarkable benefits that can be cited in comparison to a general anesthetic for peripheral nerve blocks (4, 5). The peripheral nerve blocks in the upper extremity include the interscalene, supraclavicular, infraclavicular, axillary, etc. nerve plexus. The axillary block is the most common block in this network because it is easy, reliable, and safe. The axillary block indication is forearm and hand surgery but is not suitable for the upper arm and shoulder surgeries (6). There are several techniques to determine the location of the nerve in the axillary block, and the use of sonography for this has found great popularity in anesthesia (7). Using sonography allows direct observation of needles and nerve visualization and surrounding anatomy(6, 8). There-

Copyright © 2019, Author(s). This is an open-access article distributed under the terms of the Creative Commons Attribution-NonCommercial 4.0 International License (http://creativecommons.org/licenses/by-nc/4.0/) which permits copy and redistribute the material just in noncommercial usages, provided the original work is properly cited.

fore, it reduces complications associated with blind techniques, such as intravascular injection, hematoma, and pneumothorax (9). Local anesthetic drugs prevent the directing of electrical impulses in nervous-muscular membranes by blocking sodium channels, causing neural block and loss of sensory and motor perception (5). Lidocaine is a commonly used local anesthetics of the amino amide bunch with a median duration effect which is also used in the epidural and spinal anesthesia (10). Local anesthetics provide good regional anesthesia, but the effect of analgesia is short-acting. Therefore, various adjuvant drugs such as opioids, clonidine, dexmedetomidine, magnesium, dexamethasone, ketamine, etc. are used to provide excellent analgesia in addition to prolonging the duration of the anesthetic effect (9). On the other hand, the time gap between block administration and adequate analgesia is a complaint, especially for surgeons. The use of adjuvants and local anesthetic has been proposed for this shortcoming (3). Opioids are commonly known as analgesics that have their place of action in the central nervous system and the spinal cord, although their analgesic effect can also occur with the activation of peripheral chemoreceptors. Fentanyl is used as a synthetic opioid in the peripheral nerve blocks to increase the length of the block effect and its quality, as well as to produce analgesia without causing central complications (11). Ketamine is an anesthetic drug with N-methyl-D-aspartic acid (NMDA) receptor which its antagonistic effect inhibits or reverses central nervous system (CNS) sensitivity to painful stimuli leading to pain relief after surgery (12). Ketamine is used as premedication, analgesic, sedation, and induction and maintenance in general anesthesia. It is also used as a central, local, and regional analgesia (13).

2. Objectives

The present study aims to comparatively investigate the effects of ketamine-lidocaine and fentanyl-lidocaine on the postoperative analgesic duration in axillary block in the upper extremity fractures.

3. Methods

The present study was a double-blinded clinical trial (IRCT20181220042064N1) performed on 60 patients aged 18 - 75 years who were candidates for the surgery of upper extremity fractures under the axillary block with ASA class I and II in Imam Khomeini and Razi Hospitals in Ahvaz in 2018. After approval by the Ethics Committee of the Ahvaz Jundishapur University of Medical Sciences (code of ethics: IR.AJUMS.REC.1397.023), written informed consent

was obtained from all patients after being informed of the method of conducting the study.

The inclusion criteria included male and female patients aged 18 to 75 years. The exclusion criteria were the patient's dissatisfaction with the study, history of any kind of seizure, allergy to drugs, patients with coagulation disorders, block site infection, traumatic upper extremity neurological damage, neuropathy, and addiction to drugs or opiates. After entering the operating room, initial monitoring, including ECG, pulse oximetry, and BP were performed.

After inserting IV line (Angiocath no. 20), 8 mg/mL normal saline and oxygen with mask 4 L/min were initiated for patients and they received 0.03 mg/kg of midazolam in the form of IV premedication. Group F received 4 mg/kg lidocaine 1% (Aburaihan Co., Iran) and 50 μ g fentanyl (Aburaihan Co., Iran), and group K received 4 mg/kg lidocaine 1% and 30 mg ketamine (ROTEXMEDICA Co., Germany) during the axillary block.

The used syringe was impregnated with adrenaline 1:200000. The patients were placed in the supine position and, while the arm abducted, hands were placed behind the head. The axilla area was cleaned using an antiseptic iodine solution and draped. The neural network was identified using an ultrasound machine (EdgeTM Mini-Dock, FU-JIFILMSonosite, WA98021), and a sterile needle (90 mm, 22 G) (DR.JapanCo. ltd., Japan) was inserted into the axillary block site under the ultrasound guide and the medication was injected around the neural network.

After the block was performed, the patient was monitored for complications such as hematoma, hypotension, and bradycardia. A pinprick test was performed every 5 minutes to evaluate sensory block for the median, ulnar, radial and musculocutaneous nerves (0 = not blocked, 1 = incomplete block, and 2 = complete sensory block). A threepoint scale test was performed for the motor block (0 = normal motion, 1 = paresis, 2 = paralysis).

If the block was not successful, the patient was excluded from the study. After complete sensory and motor block, the surgery started. The mean of systolic and diastolic blood pressure and heart rate was measured at 8 different times, including before axillary block, and immediately, 15, 30, 45, 60, 75, 90 minutes after block. Upon completion of the surgery and transferring the patient to the recovery room, the completion of the sensory and motor block was evaluated.

The evaluation of postoperative pain was performed based on visual analogue scale (VAS) at 15, 30 minutes, 1, 2, 3, 4, 5, 6, 9, 12, and 24 hours after the block. When the VAS score exceeds 3, the patient received 0.2 mg/kg of intravenous pethidine and the overall dose of opioid received by the patient was calculated for a 24-hour postoperation period. The duration of analgesia was monitored from the onset of the complete block to the occurrence of pain with an intensity of greater than 3 (VAS > 3).

To blind the study, the patient information was recorded by a person who did not know the type of medicine. In addition, the data were analyzed by a person who was unaware of the patient groups. To describe the data, the mean and standard deviation (SD) were used for quantitative variables and frequency and percentage for qualitative variables. Chi-square, *t*-test (or Mann-Whitney test) were used to analyze the data. All analyses were performed using SPSS software version 20.

4. Results

The demographic data of the patients in both groups are presented in Table 1.

Variable	Ketamine- Lidocaine	Fentanyl- Lidocaine	P Value
Age, y	35.3 ± 13.6	40.6 ± 15.2	0.16
Gender			0.08
Female	10 (33.3)	12 (40)	
Male	20 (66.7)	18 (60)	
Duration of operation, min	56.3 ± 11.8	60.4 ± 9.6	0.14

^aValues are expressed as mean \pm SD or No. (%).

^bThe statistical test used was *t*-test for continuous data and chi-square test for qualitative data.

There was no significant difference in mean age, distribution of gender, and duration of operation in the two groups (P > 0.05).

The mean pain intensity at 9, 12, and 24 hours after the surgery was significantly lower in the fentanyl group than in the ketamine group (P < 0.0001), in other times of the measurement, pain intensity did not differ significantly between the two groups (P < 0.05) (Table 2).

The mean duration of analgesia in the fentanyl group was slightly higher, but there was no significant difference between the two groups (P > 0.05). The time of the first request for a painkiller in the fentanyl group was slightly longer, but there was no significant difference between the two groups (P > 0.05). The mean of the received opioid (pethidine) was significantly lower in the fentanyl group 24 hours after surgery (P < 0.0001). It should be noted that in the ketamine group, all patients received pethidine within 24 hours of surgery, but in the fentanyl group, 8 patients (26.7%) had no pain intensity more than 3 hours after 24 hours and did not receive pethidine.

 $\mbox{Table 2.}$ Comparison of Postoperative Pain Intensity at Different Times in the Two \mbox{Groups}^a

Different Time	Pain Scores (Measured by VAS)		P Value
Points After Surgery	Ketamine	Fentanyl	r value
15 min	0.00 ± 00	0.00 ± 00	-
30 min	0.00 ± 00	0.00 ± 00	-
One hour	0.1 ± 0.0	0.1 ± 0.1	0.82
Two hours	0.1 ± 0.1	0.2 ± 0.1	0.302
Three hours	0.1 ± 0.1	0.2 ± 0.1	0.64
Four hours	0.5 ± 0.1	0.6 ± 0.2	0.668
Five hours	0.9 ± 0.2	0.8 ± 0.2	0.685
Six hours	1.4 ± 0.3	0.9 ± 0.2	0.154
Nine hours	3.4 ± 0.3	1.2 ± 0.3	< 0.0001 ^b
12 hours	3.9 ± 0.3	1.5 ± 0.3	< 0.0001 ^b
24 hours	3.9 ± 0.3	1.0 ± 0.2	< 0.0001 ^b

^aValues are expressed as mean \pm SE.

^bThe statistical test used was the *t*-test.

The mean duration of complete sensory and motor block for the median, ulnar, radial and musculocutaneous nerves was shorter in the fentanyl group, but the difference was not significant between the two groups (P > 0.05). The mean of onset of the sensory and motor block for the median, ulnar, radial and musculocutaneous nerves in the fentanyl group was shorter than the ketamine group, but there was no significant difference between the two groups (P > 0.05)(Table 3).

Changes in hemodynamic parameters, including systolic and diastolic blood pressure and heart rate in both groups were stable during normal surgery (Figures 1 and 2).

Complications during and after surgery, including seizure, nausea, and vomiting, respiratory depression and hallucination were reported in none of the patients in both groups.

5. Discussion

In this study, at 9, 12, and 24 hours after the surgery, the severity of pain (based on VAS) in the fentanyl group was significantly lower than the ketamine group, and the mean received opioid (pethidine) within 24 hours after the surgery in the fentanyl group (35.5 mg) was significantly lower than the ketamine group (66 mg). The mean duration of analgesia in patients receiving fentanyl-lidocaine (356 min) was slightly higher than that in the ketaminelidocaine group (290 min), but there was no significant difference between the two groups. Moreover, the time of the first request for a painkiller in the group receiving

Variable	Ketamine	Fentanyl	P Value
Duration of regional analgesia, min	290.0 ± 20.8	356.0 ± 62.9	0.32
Time of administration of first dose of pethidine, h	7.70 ± 2.4	8.6 ± 2.8	0.25
Total pethidine dose, mg	66.0 ± 18.5	35.5 ± 14.4	< 0.0001 ^b
Duration of sensory block, min			
Median	226.0 ± 56.1	248.0 ± 60.5	0.15
Ulnar	218.0 ± 56.9	246.0 ± 57.6	0.07
Radial	226.0 ± 49.1	244.0 ± 62.9	0.22
Musculocutaneous	232.0 ± 49.6	248.0 ± 66.3	0.29
Duration of motor block, min			
Median	198.0 ± 44.9	220.0 ± 9.2	0.08
Ulnar	192.0 ± 48.3	216.0 ± 55.9	0.08
Radial	198.0 ± 42.1	218.0 ± 48.5	0.09
Musculocutaneous	196.0 ± 44.4	222.0 ± 54.9	0.06
Onset of sensory block, min			
Median	8.0 ± 3.4	7.7 ± 3.1	0.69
Ulnar	8.3 ± 3.3	7.6 ± 3.4	0.44
Radial	9.4 ± 5.3	8.5 ± 3.5	0.39
Musculocutaneous	9.5 ± 3.3	8.0 ± 3.4	0.09
Onset of motor block, min			
Median	8.2 ± 3.6	7.8 ± 3.4	0.71
Ulnar	8.5 ± 3.5	8.3 ± 5.3	0.87
Radial	9.8 ± 5.4	8.5 ± 3.5	0.57
Musculocutaneous	9.3 ± 3.4	7.8 ± 3.1	0.08

^aValues are expressed as mean \pm SD.

^bThe statistical test used was the *t*-test.

fentanyl-lidocaine (8.5 h) was slightly higher than that in the group receiving ketamine-lidocaine (7.7 h), but there was no significant difference between the two groups. In the study of Mudaraddi and Kumar Kanthi, in which 100 μ g fentanyl was used as an adjuvant with 20 cc bupivacaine 0.5% and 10 cc lidocaine 2% in the supraclavicular block, the duration of postoperative analgesia was increased (14). Lashgarinia et al. (15) used 2 mg/kg of ketamine with 5 mg/kg lidocaine1.5% in the supraclavicular block for elbow, forearm and wrist surgery, and in the group that did not receive ketamine, the mean score of VAS was significantly higher. In addition, the time of the first request for a painkiller in the group that did not receive ketamine was significantly lower (15). In our study, the mean sensory and motor length for all four median, ulnar, radial, and musculocutaneous nerves was slightly higher in the fentanyl group, but there was no significant difference between the two groups. The onset of the sensory and motor block was

also lower in the fentanyl group, but there was no significant difference.

Senel et al. (16) in a study conducted in Turkey showed that adding 50 mg ketamine to 40 cc of ropivacaine 0.375% for patients undergoing arm and shoulder surgery did not improve the effects of local anesthesia in the brachial network and did not prolong analgesia after surgery. The results of Karakaya et al. (17) showed that adding 100 μ g fentanyl to 40 cc bupivacaine 0.25% in the axillary block significantly increased the sensory and motor block and postoperative analgesia compared to the control group. The results of Lee et al. (18) showed that the use of 30 mg ketamine as an additive with 30 cc rupivacaine 0.5% did not have any effect on sensory and motor block and postoperative analgesia. In our study, the mean change in systolic and diastolic blood pressure in both groups was normal and did not change significantly before the anesthesia. Heart rate changes in both groups were decreased in the

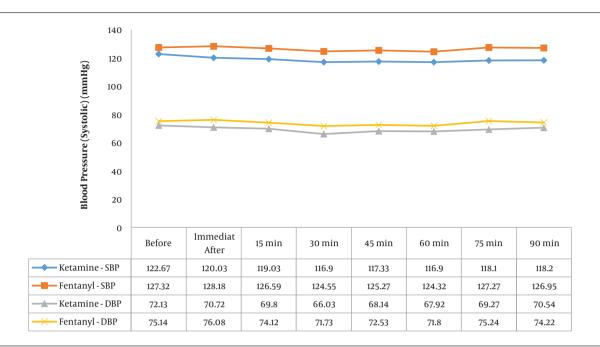

Figure 1. Comparison of mean systolic and diastolic blood pressure at different times in the two groups is shown.

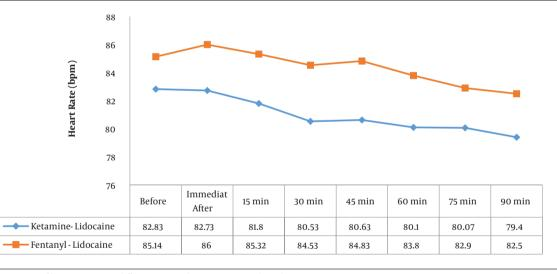

Figure 2. Comparison of heart rate mean at different times in the two groups is indicated.

normal range and did not change significantly before the anesthesia. Overall, hemodynamic status was stable during the surgery in both groups.

5.1. Conclusions

Both drugs are useful for the axillary block, but due to the less pain intensity and less need of analgesics in the fentanyl group, fentanyl may be a better drug for use as an adjuvant in the axillary block in comparison to ketamine. It is recommended that in subsequent studies, higher ketamine dosages should be used for comparison and also studying and comparing other drugs to achieve better drugs as an adjuvant.

Acknowledgments

We gratefully acknowledge the financial support from Ahvaz Jundishapur University of Medical Sciences

(AJUMS) [IR.AJUMS.REC.1396.938] and Pain Research Center of AJUMS.

Footnotes

Authors' Contribution: Reza Akhondzadeh has taken part in giving the original idea, study design, implementation, data analysis, and writing the manuscript. Mahboobe Rashidi has taken part in study design, implementation, and reviewing the manuscript. Bahrammohamad Tasbihi has taken part in study design, implementation, data analysis, writing the manuscript. Mohammadreza Gousheh and Alireza Olapour has taken part in study implementation and reviewing the manuscript.

Clinical Trial Registration: The code is IRCT20181220042064N1.

Conflict of Interests: The authors declared no conflict of interests.

Ethical Approval: The Ethics Committee of the Ahvaz Jundishapur University of Medical Sciences has approved the research (code of ethics: IR.AJUMS.REC.1397.023).

Funding/Support: The study received no fund-ing/support.

Informed Consent: Informed consent was obtained from all patients after being informed of the method of conducting the study.

References

- Dolatabadi AA, Ebrahimzadeh N, Amini A, Shojaee M, Amiri M. Epidemiology of upper extremity trauma in patients visiting the emergency department. *Iran J Emerg Med.* 2016;3(1):34–9.
- Golchin M, Attarchi M, Mirzamohammadi E, Ghaffari M, Mohammadi S. Assessment of the relationship between quality of life and upper extremity impairment due to occupational injuries. *Med JIslam Repub Iran.* 2014;28:15. [PubMed: 25250260]. [PubMed Central: PMC4153528].
- Faiz HR, Imani F, Entezary SR, Ziaifard M, Koleini ZS, Rahimzadeh P. Adding 5% dextrose water to bupivacaine in ultrasound-guided axillary brachial plexus block. *Ann Anesthesiol Crit Care*. 2016;1(1). doi: 10.5812/aacc.8313.
- Rukewe A, Fatiregun A, Alonge TO. Orthopaedic anaesthesia for upper extremity procedures in a Nigerian hospital. *Malawi Med J.* 2014;26(3):90–2. [PubMed: 27529017]. [PubMed Central: PMC4248045].
- 5. Olapour AR, Mohtadi AR, Soltanzadeh M, Ghomeishi A, Akhondzadeh R, Jafari M. The effect of intravenous magnesium sulfate versus intravenous sufentanil on the duration of analgesia and postoperative pain in patients with tibia fracture. *Anesth Pain Med.* 2017;7(2).

e44035. doi:10.5812/aapm.44035. [PubMed: 28920052]. [PubMed Central: PMC5594416].

- Ms A. Axillary Block. Peripheral nerve blocks. 57. Amsterdam, Netherlands: Elsevier; 2015.
- Ortiz-Gomez JR, Perepérez-Candel M, Hidalgo-Nozal M. Adjuvants to local anaesthetics for plexus nerve blocks: A systematic review. Anaesthesiol Rscue Med. 2015;9(2).
- Warman P, Nicholls B. Ultrasound-guided nerve blocks: Efficacy and safety. Best Pract Res Clin Anaesthesiol. 2009;23(3):313–26. doi: 10.1016/ji.bpa.2009.02.004. [PubMed: 19862890].
- Akhondzade R, Nesioonpour S, Gousheh M, Soltani F, Davarimoghadam M. The effect of magnesium sulfate on postoperative pain in upper limb surgeries by supraclavicular block under ultrasound guidance. *Anesth Pain Med*. 2017;7(3). e14232. doi: 10.5812/aapm.14232. [PubMed: 28924560]. [PubMed Central: PMC5594567].
- Akhondzadeh R, Rashidi M, Gousheh M, Olapour A, Baniahmad A. The effect of adding dexmedetomidine as an adjuvant to lidocaine in forearm fracture surgeries by supraclavicular block procedure under ultrasound-guided. *Anesth Pain Med.* 2018;8(4). e74355. doi: 10.5812/aapm.74355. [PubMed: 30250821]. [PubMed Central: PMC6139532].
- Hamed MA, Ghaber S, Reda A. Dexmedetomidine and fentanyl as an adjunct to bupivacaine 0.5% in supraclavicular nerve block: A randomized controlled study. *Anesth Essays Res.* 2018;**12**(2):475–9. doi: 10.4103/aer.AER_50_18. [PubMed: 29962619]. [PubMed Central: PMC6020562].
- Imani F, Faiz HR, Sedaghat M, Hajiashrafi M. Effects of adding ketamine to fentanyl plus acetaminophen on postoperative pain by patient controlled analgesia in abdominal surgery. *Anesth Pain Med.* 2014;4(1). e12162. doi: 10.5812/aapm.12162. [PubMed: 24660145]. [PubMed Central: PMC3961015].
- Zaman B, Hojjati Ashrafi S, Seyed Siamdoust S, Hassani V, Mohamad Taheri S, Noorizad S. The effect of ketamine and dexamethasone in combination with lidocaine on the onset and duration of axillary block in hand and forearm soft tissue surgery. *Anesth Pain Med.* 2017;7(5). e15570. doi: 10.5812/aapm.15570. [PubMed: 29696115]. [PubMed Central: PMC5903223].
- Mudaraddi RR, Kumar Kanthi A. Evaluation of fentanyl as an adjuvant in ultrasound guided supraclavicular brachial plexus block. *Indian J Anaesth Analg*. 2017;4(1):123–8. doi: 10.21088/ijaa.2349.8471.4117.20.
- Lashgarinia M, Naghibi K, Honarmand A, Safavi M, Khazaei M. Effect of ketamine as an adjuvant in ultrasound-guided supraclavicular brachial plexus block: A double-blind randomized clinical trial study. *Adv Biomed Res.* 2014;3:232. doi: 10.4103/2277-9175.145730. [PubMed: 25538918]. [PubMed Central: PMC4260270].
- Senel AC, Ukinc O, Timurkaynak A. Does the addition of tramadol and ketamine to ropivacaine prolong the axillary brachial plexus block? *Biomed Res Int.* 2014;2014:686287. doi: 10.1155/2014/686287. [PubMed: 24883319]. [PubMed Central: PMC4032708].
- Karakaya D, Buyukgoz F, Baris S, Guldogus F, Tur A. Addition of fentanyl to bupivacaine prolongs anesthesia and analgesia in axillary brachial plexus block. *Reg Anesth Pain Med*. 2001;**26**(5):434–8. doi: 10.1053/rapm.2001.24675. [PubMed: 11561263].
- Lee IO, Kim WK, Kong MH, Lee MK, Kim NS, Choi YS, et al. No enhancement of sensory and motor blockade by ketamine added to ropivacaine interscalene brachial plexus blockade. *Acta Anaesthesiol Scand.* 2002;46(7):821–6. doi: 10.1034/j.1399-6576.2002.460711.x. [PubMed: 12139537].