Published online 2021 January 4.

Research Article

Prevalence of Demodex in Association with Ocular Signs and Symptoms: Evidence from a Large Population of Male Soldiers Living in Garrison

Ali Fatourechi 💿 ^{1, 2}, Maryam Fakhri ², Keyvan Shirzad ¹, Keyvan Khosravi ¹ and Ali Makateb 💿 ^{1,*}

¹Imamreza Hospital, Aja University of Medical Sciences, Tehran, Iran

²Ophthalmic Research Center, Shahid Beheshti University of Medical Sciences, Tehran, Iran

Corresponding author: Imamreza Hospital, Aja University of Medical Sciences, Fatemi Ave, Tehran, Iran. Email: dr.ali.ophthalmologist@gmail.com

Received 2020 October 10; Revised 2020 December 06; Accepted 2020 December 16.

Abstract

Background: The Demodex mite is the most common ectoparasite on human skin. It's a matter of debate whether this colonization should be an area of concern and can cause pathologic consequences or, in contrast, Demodex should merely be considered as an innocent saprophytic organism living on the skin.

Objectives: We aimed to evaluate the prevalence of ocular Demodex infestation in a large population of male soldiers with a similar range of age, in whom we expected a high transmission rate due to environmental factors and close contacts. Besides, we evaluated the correlation between Demodex and ocular clinical manifestations.

Methods: In total 903 soldiers living on a military base in Iran were enrolled in this epidemiological cross-sectional prevalence study conducted in the summer of 2020. Data were collected using a questionnaire on ocular symptoms, and participants were assessed for the presence of Demodex spp.

Results: A total of 904 males with a mean age of 21 ± 2 years (ranging from 19 to 25) were included. The overall prevalence of Demodex infestation was 77.2% (86.8 and 26% in patients with and without blepharitis, respectively). Of 698 patients who were positive for Demodex, 58.6% reported eye discomfort, whereas it was experienced by 23.9% of Demodex negative participants, the difference was statistically significant (P-value < 0.001).

Conclusions: There is a strong association between the prevalence of Demodex spp. and symptoms, in particular itchy eyes. However, some patients are asymptomatic. This finding supports the notion that the number of mites may be important concerning the manifestation of clinical signs of blepharitis; however, the role of Demodex spp., as a commensal, should not be overlooked. Treatment should not be aimed at full eradication of the mite but rather restoring the ocular ecology to a balanced state.

Keywords: Prevalence, Blepharitis, Demodex, Military Base

1. Background

The Demodex mite is the most common ectoparasite on human skin. Two common species of human Demodex are Demodex folliculorum, typically found in hair follicles, and Demodex brevis, mainly located in sebaceous glands (1). This mite is found in almost the entire human skin and to a greater extent in the facial area, including meibomian glands of lid margins and eyelash follicles. It's reported that Demodex can cause the development or aggravation of some inflammatory skin diseases such as pustular folliculitis, perioral dermatitis, and rosacea or rosacealike dermatitis (2-5). The anatomical position of the eyes seems to reduce the reach of facial cleansing agents to eyelashes, even if regularly used, and makes the situation even more suitable for Demodex growth and augmentation in lid margins.

It's a matter of debate whether this colonization should be an area of concern and can cause pathologic consequences or, in contrast, Demodex should merely be considered as an innocent saprophytic organism living on the skin. Several studies aimed to answer this question; however, the literature evidence is controversial. Some studies have pointed to Demodex as the possible cause of blepharitis by showing a high prevalence of concomitance of these two conditions (6), while others found no difference in Demodex prevalence between blepharitis and non-

Copyright © 2021, Annals of Military and Health Sciences Research. This is an open-access article distributed under the terms of the Creative Commons Attribution-NonCommercial 4.0 International License (http://creativecommons.org/licenses/by-nc/4.0/) which permits copy and redistribute the material just in noncommercial usages, provided the original work is properly cited. blepharitis cases (7-9).

Studies have postulated the pathogenic role of Demodex by various mechanisms, including mechanical blockage and reactive hyper keratinization, granulomatous reaction, delayed hypersensitivity, and vector role for bacteria (4). However, the presence of Demodex in many asymptomatic individuals with no sign of blepharitis remains irreconcilable and highlights the conflicts.

Demodex is also transmissible by direct contact with the infested skin of an infected person or dust containing eggs of the mite, mainly by using shared bed linen (8, 10). The importance of knowing the clinical significance of Demodex is to clarify the necessity of treatment as well as the need to pay attention to preventing transmission, especially in conditions and places with a higher probability of transmission such as dormitories.

2. Objectives

Previous studies mentioned age and gender as two factors that are related to Demodex prevalence as well as the presence of attributable symptoms and blepharitis (11-13). In the present study, we aimed to evaluate the prevalence of ocular Demodex infestation in a large population of individuals of the same gender and range of age, in whom we expected a high transmission rate due to environmental factors as well as close contacts. Besides, we evaluated the correlation between Demodex and ocular clinical manifestations, helping to elucidate whether to consider it as a troublesome pathogen or an asymptomatic saprophyte.

3. Methods

In this cross-sectional study, 903 soldiers living in a military base in Iran in the summer of 2020 are investigated. After obtaining signed informed consent, participants were enrolled consequently for taking a comprehensive history of demographic as well as medical and ocular related data. They were excluded from the study for any of the following conditions: administration of topical medications other than artificial tears in the last 3 months, use of contact lens, active ocular infection or inflammation (other than blepharitis), presence of special established ocular surface diseases including Stevens-Jhonson syndrome, ocular cicatricial pemphigoid, and chemical burn, eyelid disorders such as ectropion and entropion and any prior ocular trauma or surgery.

All participants completed a questionnaire assessing ocular symptoms in the recent 3 months, including sand sensation, itching, redness, tearing, burning, tired eye, and blurred vision. Thereafter, they went through a complete slit-lamp examination followed by eyelash epilation. Documented ocular examination findings included presence or absence of conjunctival injection, oily scales, telangiectasia, cylindrical dandruff, and expression of meibomian glands in lid margins, as well as chalazion, madarosis, poliosis, and trichiasis.

A total of 4 eyelashes, one from each quadrant, were intended to be epilated from superior and inferior eyelids of the eye of each individual. Before epilation with sterile forceps, eyelashes were rotated in clockwise and counterclockwise directions several times to stimulate Demodex mites, if present, to come out of eyelash follicles, get visible, or remain stuck to the shaft of sampled eyelash by a greater chance. This is why lash manipulation has even been suggested as an alternative to lash epilation for examining the presence of Demodex by direct visualization in clinical settings (14, 15). However, eyelash epilation and subsequent microscopic examination remain a recommended method of diagnosis (15, 16).

Each eyelash was placed on a sterile slide, and a drop of sterile immersion oil was put on the surface. Light microscopic evaluation was subsequently done at magnifications of $\times 40$ and $\times 100$, within 24 hours. Visualization of at least 1 mite in any of 4 eyelash samples taken from a single participant was considered as Demodex positive (Figure 1 and 2).

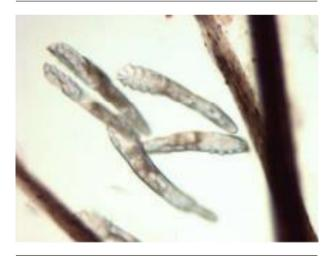

Figure 1. Demodex on the lash on light microscopy \times 40

Data were analyzed to assess the overall prevalence of Demodex and identifying any significant correlation between signs, symptoms, and ocular demodicosis.

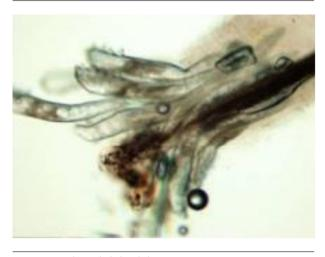

Figure 2. Demodex on the lash on light microscopy $\times 100$

To present data, mean, standard deviation, frequency, and percent have been used. To evaluate the difference between the groups, the Chi-square test was employed. At the last step, we used binary logistic regression to assess the effects of signs and symptoms on Demodex. All statistical analyses were performed by SPSS (IBM Corp. Released 2017. IBM SPSS Statistics for Windows, Version 25.0. Armonk, NY: IBM Corp.). Statistical significance was considered when Pvalue < 0.05.

4. Result

A total of 904 males with a mean age of 21 \pm 2 years (ranging from 19 to 25 years) were included. The overall prevalence of Demodex infestation was 77.2% (86.8 and 26% in patients with and without blepharitis, respectively). Almost 50% of all cases showed at least one symptom related to eye discomfort, and 84.3% had at least a suggestive sign for blepharitis. Of 698 patients who were positive for Demodex, 58.6% reported eye discomfort, whereas it was experienced by 23.9% of Demodex negative participants, the difference was statistically significant (P-value < 0.001). Compared to Demodex's negative cases, all evaluated symptoms were found to have a higher prevalence in Demodex positive individuals; however, a significant association was only found with experiencing tired eye (Pvalue = 0.018). Comparative data of ocular symptoms in Demodex positive and negative groups are shown in Table 1 and 2.

Prevalence of blepharitis was reported 94.7% and 48.8% in Demodex positive and Demodex negative groups, re-

spectively. According to the chi-square test, blepharitis prevalence was significantly different between the two groups (P-value < 0.001); however, further regression analysis indicated a lower level of significance (P-value = 0.444, OR = 0.67). Among all related signs of blepharitis, conjunctival injection (P-value < 0.001, OR = 17) and corneal vascularization (P-value < 0.001, OR = 5.85) were significantly associated with Demodex presence. As shown in Table 3, the prevalence of all blepharitis related signs was higher in Demodex positive group. Besides, conjunctival injection, expression of Meibomian glands, and lid margin telangiectasia were the most prevalent signs in Demodex positive subjects.

5. Discussion

The main goal of the present survey was to reveal the overall prevalence of Demodex infestation among the studied population, which was reported to be 77.2%. This high prevalence is consistent with the results of studies by de Venecia et al. and Bhandari et al., who reported a prevalence of 73% and 68%, respectively, for Demodex (17, 18). However, some studies reported values as low as 41, 27.4, and 26.1% (7, 8, 19).

The high prevalence of this mite in the present study can be attributed to the large sample size as well as particular living conditions of participants and shared pillows and bedsheets in dormitories, which in turn made the mite transmission easier and more probable. We also found a remarkable, meaningful higher prevalence of parasite among subjects with symptoms of ocular discomfort compared to asymptomatic cases, whereas a noticeable higher prevalence of Demodex among patients with at least a sign of chronic blepharitis (86.8%) was not statistically significant.

Lopez et al. investigated patients with blepharitis and reported a prevalence of Demodex 83.7%, which is consistent with our findings (6). In the present study, 58.6% of infected patients complained of at least one ocular symptoms. Similarly, Sędzikowska et al. reported that 64% of Demodex positive patients were symptomatic (20). Kabatas et al. found that ocular redness, tearing, and foreign body sensation were not suggestive for Demodex infestation, while itching was the only symptom with meaningfully higher prevalence in Demodex positive individuals (21). In our study, although itching was the most common symptom in the Demodex positive group, most of the participants (65%) did not report this symptom, while a consider-

_		- P-Value			
	Total	No	Yes	i value	
ge				0.404 ^a	
Mean \pm SD	21 ± 2	21 ± 2	21 ± 2		
Median (Range)	20 (18,25)	20 (18,25)	20 (18,25)		
iscomfort, No. (%)				< 0.001 ^b	
No	445 (49.3)	156 (76.1)	289 (41.4)		
Yes	458 (50.7)	49 (23.9)	409 (58.6)		
epharitis, No. (%)				< 0.001 ^b	
No	142 (15.7)	105 (51.2)	37 (5.3)		
Yes	761 (84.3)	100 (48.8)	661 (94.7)		

^aBased on t-test

^bBased on Chi-square

able number of Demodex negative cases (86%) reported experiencing this symptom. So, in contrast to the study by Kebatas et al., in the present study itching was not a strongly correlated symptom, while the tired eye was.

In the current study, the most prevalent sign reported by Demodex positive patients was conjunctival injection, followed by lid margin telangiectasia and cylindrical dandruff. Despite their high prevalence, lid margin telangiectasia and cylindrical dandruff did not seem to have a significant correlation with Demodex presence and, as shown in Table 3, a considerable number of patients without Demodex infestation also presented these signs. In ocular demodicosis, conjunctival injection is the result of conjunctival irritation, which is believed to occur secondary to Meibomian gland dysfunction (14), concomitant bacterial pathogens carried by Demodex, or delayed hypersensitivity reaction to mite proteins and debris (10, 22-25).

Corneal vascularization was another ocular sign that had a significant correlation with Demodex infection in the present study. In an interventional case series in patients with Demodex blepharitis who also exhibited corneal abnormalities, Kheirkhah et al. documented noticeable regression of corneal superficial vascularization after treatment for Demodex mite (26). Luo et al. also reported an early resolution of refractory keratitis and corneal vascularization after treating Demodex mite and suggested that this early response occurred before complete eradication of mite, indicates that corneal presentations related to Demodex infestation are mainly caused by immune response mechanisms (27). Based on our results,

we suggest considering Demodex as a probable cause in eyes with evidence of corneal vascularization, especially in the absence of clear signs of blepharitis, as these eyes can be easily and mistakenly treated for other presumed pathogens for a long time. Therefore, eyelash sampling and looking for mites or considering mite treatment seem reasonable and are recommended in these cases.

The higher prevalence of all evaluated ocular signs and symptoms in Demodex positive participants, compared to Demodex negative group, indicates that these signs and symptoms may be common in clinical settings of ocular demodicosis, but further, they are not all highly suggestive for this mite and their absence should not be considered as a hint making Demodex diagnosis significantly less probable.

As a whole, our study demonstrates that Demodex infestation may be responsible, at least in some people, for ocular discomfort and especially tired eye sensation, but in general, is not necessarily correlated with blepharitis. Many individuals infested by this mite demonstrate no clinical sign, although they may experience several ocular symptoms.

This finding supports the notion that the number of mites may be of importance to play a role in manifesting clinical signs of blepharitis. In other words, a smaller number of mites may be enough to cause ocular discomfort, while ocular signs may present in a smaller number of patients who are infected by a larger number of mites. This issue highlights the importance of evaluating the cumulative effect of Demodex mite on ocular signs. This find-

	Demodex, No. (%)		- OR	95% CI	P-Value ^a
	No	Yes	UK	93% CI	r-value
Discomfort					
No	156 (76.1)	289 (41.4)	1		
Yes	49 (23.9)	409 (58.6)	3.145	1.724 - 5.736	< 0.001
Sand sensation					
No	191 (93.2)	506 (72.5)	1		
Yes	14 (6.8)	192 (27.5)	1.303	0.656 - 2.587	0.45
Itching					
No	177 (86.3)	459 (65.8)	1		
Yes	28 (13.7)	239 (34.2)	0.806	0.441 - 1.472	0.482
Redness					
No	201 (98.0)	565 (80.9)	1		
Yes	4 (2.0)	133 (19.1)	2.901	0.844 - 9.974	0.091
Burning					
No	187 (91.2)	528 (75.6)	1		
Yes	18 (8.8)	170 (24.4)	0.707	0.37 - 1.352	0.294
Tearing					
No	193 (94.1)	536 (76.8)	1		
Yes	12 (5.9)	162 (23.2)	1.464	0.724 - 2.958	0.288
Crusting					
No	198 (96.6)	589 (84.4)	1		
Yes	7(3.4)	109 (15.6)	1.403	0.58 - 3.394	0.452
Tired_eye					
No	199 (97.1)	538 (77.1)	1		
Yes	6 (2.9)	160 (22.9)	3.216	1.225 - 8.446	0.018
Blurred_vision					
No	196 (95.6)	593 (85.0)	1		
Yes	9 (4.4)	105 (15.0)	0.684	0.299 - 1.568	0.37

^a Based on Chi-square

ing can also be attributed to the high probability of recent transmission among our studied population, which may lead to the early sensation of different feelings in eyelids, while it might take a longer time to cause changes in tissues, leading to the manifestation of visible signs of blepharitis in the same eye. This probability highlights the necessity of following up patients.

The positive aspects of this study include the large

number as well as the narrow age range of evaluated subjects. To the best of our knowledge, such a large group of cases has not been investigated so far for the presence of Demodex blepharitis. Limitations include a lack of quantitative data regarding mite load in eyelashes and a lack of comparative data of blepharitis signs during the time. Further prospective, quantitative studies are needed for delighting the role of Demodex in ocular diseases.

able 3. Comparison of Ocular Signs Prevalenc	e in Demodex Infestation	1.			
-	Demodex, No. (%)		OR	95% CI	P-Value ^a
	No	Yes			
Blepharitis					
No	105 (51.2)	37 (5.3)	1		
Yes	100 (48.8)	661 (94.7)	0.677	0.25 - 1.836	0.444
Conj_inj					
No	191 (93.2)	70 (10.0)	1		
Yes	14 (6.8)	628 (90.0)	17.018	74.291 - 389.096	0
Expression of the meibomian gland					
No	124 (60.5)	288 (41.3)	1		
Yes	81 (39.5)	410 (58.7)	1.243	0.521 - 2.967	0.624
Oily_scales					
No	189 (92.2)	531 (76.1)	1		
Yes	16 (7.8)	167 (23.9)	0.809	0.29 - 2.26	0.686
Lid margin telangiectasia					
No	152 (74.1)	471 (67.5)	1		
Yes	53 (25.9)	227 (32.5)	0.535	0.252 - 1.133	0.102
Cylindrical_dandruf					
No	159 (77.6)	480 (68.8)	1		
Yes	46 (22.4)	218 (31.2)	0.955	0.411 - 2.223	0.915
Corneal_vascularization					
No	183 (89.3)	498 (71.3)	1		
Yes	22 (10.7)	200 (28.7)	5.851	2.448 - 13.984	0
Trichiasis					
No	145 (70.7)	473 (67.8)	1		
Yes	60 (29.3)	225 (32.2)	0.624	0.267-1.461	0.277
Poliosis					
No	199 (97.1)	573 (82.1)	1		
Yes	6 (2.9)	125 (17.9)	1.598	0.42 - 6.077	0.491
Madarosis					
No	197 (96.1)	600 (86.0)	1		
Yes	8 (3.9)	98 (14.0)	2.549	0.697 - 9.316	0.157
Chalazion					
No	200 (97.6)	637 (91.3)	1		
Yes	5(2.4)	61 (8.7)	0.478	0.07-3.257	0.451

^a Based on Chi-square

Footnotes

Authors' Contribution: All the authors equally contributed to the writing and revision of this paper.

Conflict of Interests: The authors declare no conflict of interest.

Ethical Approval: The process was fully explained to all the participants. This study was approved by the Aja University of Medical Sciences Ethics Committee (code: IR. AJAUMS.1398.01.23).

Funding/Support: This study has no financial support.

References

- Lacey N, Kavanagh K, Tseng SC. Under the lash: Demodex mites in human diseases. *Biochem (Lond)*. 2009;**31**(4):2-6. [PubMed: 20664811].
 [PubMed Central: PMC2906820].
- Basta-Juzbasic A, Subic JS, Ljubojevic S. Demodex folliculorum in development of dermatitis rosaceiformis steroidica and rosacearelated diseases. *Clin Dermatol.* 2002;20(2):135–40. doi: 10.1016/s0738-081x(01)00244-9. [PubMed: 11973047].
- Ayyildiz T, Sezgin FM. The effect of ocular demodex colonization on schirmer test and OSDI scores in newly diagnosed dry eye patients. *Eye Contact Lens*. 2020;46 Suppl 1:S39–41. doi: 10.1097/ICL.000000000000640. [PubMed: 31393313].
- Murphy O, O'Dwyer V, Lloyd-McKernan A. Ocular Demodex folliculorum: prevalence and associated symptoms in an Irish population. *Int Ophthalmol*. 2019;**39**(2):405–17. doi: 10.1007/s10792-018-0826-1. [PubMed: 29380184].
- Baima B, Sticherling M. Demodicidosis revisited. Acta Derm Venereol. 2002;82(1):3-6. doi: 10.1080/000155502753600795. [PubMed: 12013194].
- Dolenc-Voljc M, Pohar M, Lunder T. Density of Demodex folliculorum in perioral dermatitis. *Acta Derm Venereol*. 2005;85(3):211–5. doi: 10.1080/00015550510030069. [PubMed: 16040404].
- López-Ponce D, Zuazo F, Cartes C, Salinas-Toro D, Pérez-Valenzuela C, Valenzuela F, et al. High prevalence of Demodex spp. infestation among patients with posterior blepharitis: Correlation with age and cylindrical dandruff. *Arch Soc Esp Oftalmol (English Edition)*. 2017;92(9):412–8. doi: 10.1016/j.oftale.2017.07.002.
- Kemal M, Sumer Z, Toker MI, Erdogan H, Topalkara A, Akbulut M. The prevalence of Demodex folliculorum in blepharitis patients and the normal population. *Ophthalmic Epidemiol*. 2005;**12**(4):287–90. doi: 10.1080/092865805910057. [PubMed: 16033750].
- Wesolowska M, Knysz B, Reich A, Blazejewska D, Czarnecki M, Gladysz A, et al. Prevalence of Demodex spp. in eyelash follicles in different populations. *Arch Med Sci.* 2014;10(2):319–24. doi: 10.5114/aoms.2014.42585. [PubMed: 24904668]. [PubMed Central: PMC4042053].
- Kabatas N, Dogan AS, Kabatas EU, Acar M, Bicer T, Gurdal C. The effect of Demodex infestation on blepharitis and the ocular symptoms. *Eye Contact Lens*. 2017;43(1):64–7. doi: 10.1097/ICL.00000000000234. [PubMed: 26783981].
- Kot K, Czepita M, Kosik-Bogacka D, Łanocha-Arendarczyk N, Czepita D. Blepharitis and Demodex spp. infection. *Ophthalmology Journal*. 2017;2(1):22-7. doi: 10.5603/0j.2017.0006.

- Kaya A, Gurdal C. Office-Based Diagnosis of Demodex Using Smartphone. *Eye Contact Lens.* 2018;44(6):e25–6. doi: 10.1097/ICL.000000000000507. [PubMed: 29944512].
- Vargas-Arzola J, Reyes-Velasco L, Segura-Salvador A, Marquez-Navarro A, Diaz-Chiguer DL, Nogueda-Torres B. Prevalence of Demodex mites in eyelashes among people of Oaxaca, Mexico. *Acta Microbiol Immunol Hung.* 2012;**59**(2):257–62. doi: 10.1556/AMicr.59.2012.2.10. [PubMed: 22750785].
- Mohammad-Rabei H, Behnaz N, Javadi MA, Roshandel D, Feizi S, Ghadyani Z, et al. Prevalence of demodex infestation in chronic blepharitis. *Bina J Ophthalmol*. 2018;24(1):3–8.
- Aycan OM, Otlu GH, Karaman U, Daldal N, Atambay M. [Frequency of the appearance of Demodex sp. in various patient and age groups]. *Turkiye Parazitol Derg.* 2007;31(2):115–8. [PubMed: 17594651].
- Zhao YE, Guo N, Xun M, Xu JR, Wang M, Wang DL. Sociodemographic characteristics and risk factor analysis of Demodex infestation (Acari: Demodicidae). *J Zhejiang Univ Sci B*. 2011;12(12):998-1007. doi: 10.1631/jzus.B1100079. [PubMed: 22135149]. [PubMed Central: PMC3232433].
- Mastrota KM. Method to identify Demodex in the eyelash follicle without epilation. *Optom Vis Sci.* 2013;**90**(6):e172-4. doi: 10.1097/OPX.0b013e318294c2c0. [PubMed: 23670124].
- Wolffsohn JS, Arita R, Chalmers R, Djalilian A, Dogru M, Dumbleton K, et al. TFOS DEWS II Diagnostic Methodology report. *Ocul Surf.* 2017;15(3):539–74. doi: 10.1016/j.jtos.2017.05.001. [PubMed: 28736342].
- Liu J, Sheha H, Tseng SC. Pathogenic role of Demodex mites in blepharitis. *Curr Opin Allergy Clin Immunol*. 2010;**10**(5):505–10. doi: 10.1097/ACI.ob013e32833df9f4. [PubMed: 20689407]. [PubMed Central: PMC2946818].
- de Venecia AB, Lim Bon Siong R. Demodex sp. infestation in anterior blepharitis, meibomian-gland dysfunction, and mixed blepharitis. *Philipp J Ophthalmol.* 2011;36(1):15–22.
- Bhandari V, Reddy JK. Blepharitis: always remember demodex. *Middle East Afr J Ophthalmol*. 2014;**21**(4):317–20. doi: 10.4103/0974-9233.142268.
 [PubMed: 25371637]. [PubMed Central: PMC4219223].
- Sedzikowska A, Oseka M, Grytner-Ziecina B. Ocular symptoms reported by patients infested with Demodex mites. *Acta Parasitol.* 2016;61(4):808–14. doi: 10.1515/ap-2016-0112. [PubMed: 27787205].
- Gao YY, Di Pascuale MA, Elizondo A, Tseng SC. Clinical treatment of ocular demodecosis by lid scrub with tea tree oil. *Cornea*. 2007;26(2):136–43. doi: 10.1097/01.ico.0000244870.62384.79. [PubMed: 17251800].
- Lacey N, Delaney S, Kavanagh K, Powell FC. Mite-related bacterial antigens stimulate inflammatory cells in rosacea. *Br J Dermatol.* 2007;**157**(3):474–81. doi: 10.1111/j.1365-2133.2007.08028.x. [PubMed: 17596156].
- Georgala S, Katoulis AC, Kylafis GD, Koumantaki-Mathioudaki E, Georgala C, Aroni K. Increased density of Demodex folliculorum and evidence of delayed hypersensitivity reaction in subjects with papulopustular rosacea. *J Eur Acad Dermatol Venereol*. 2001;15(5):441–4. doi: 10.1046/j.1468-3083.2001.00331.x. [PubMed: 11763386].
- Kheirkhah A, Casas V, Li W, Raju VK, Tseng SC. Corneal manifestations of ocular demodex infestation. *Am J Ophthalmol.* 2007;**143**(5):743–9. doi:10.1016/j.ajo.2007.01.054. [PubMed: 17376393].
- Luo X, Li J, Chen C, Tseng S, Liang L. Ocular demodicosis as a potential cause of ocular surface inflammation. *Cornea*. 2017;**36 Suppl 1**:S9–S14. doi: 10.1097/ICO.00000000001361. [PubMed: 28902017]. [PubMed Central: PMC5676568].