



# Investigating the Possible Ameliorating Impact of Black Seed (*Nigella sativa*) Hydroethanolic Extract on Liver and Brain Tissue in a Rat Model of Polycystic Ovary

Maasoume Abdollahi <sup>1,\*</sup>, Seyed Mahdi Mirghazanfari <sup>2</sup>, Mozhgan Mehri <sup>3</sup>

<sup>1</sup> Department of Anatomical Sciences, Faculty of Medicine AJA University of Medical Sciences, Tehran, Iran

<sup>2</sup> Department of Physiology and Iranian Medicine, School of Medicine AJA University of Medical Sciences, Tehran, Iran

<sup>3</sup> Department of Iranian Medicine, School of Medicine AJA University of Medical Sciences, Tehran, Iran

\*Corresponding author: Department of Anatomical Sciences, Faculty of Medicine AJA University of Medical Sciences, Tehran, Iran Email: [abdollahi\\_masume@yahoo.com](mailto:abdollahi_masume@yahoo.com)

Received 2024 April 17; Revised 2024 May 5; Accepted 2024 May 11.

## Abstract

**Background:** Polycystic ovary syndrome (PCOS) is the most frequent endocrine disorder in women of reproductive age, which may affect various organs, including the brain and liver.

**Objectives:** This study aimed to investigate the potential ameliorating effects of black seed (*Nigella sativa*) hydroethanolic extract on the liver and brain tissues in a rat model of polycystic ovary.

**Methods:** In this experimental study, eighteen female rats were divided into three groups: control (PCO rats on day 0 after induction of PCO), vehicle (PCO rats receiving saline via gavage for 28 days), and black seed extract (BSE) (PCO rats receiving BSE via gavage for 28 days). Polycystic ovary was induced by a single intraperitoneal injection of 2 mg/kg estradiol valerate. Liver tissue was evaluated for the average number of damaged hepatocytes (segmented nucleus and cytoplasm shrinkage), number of Kupffer cells, and number of lipid droplets, while brain tissue was assessed for vacuolization, apoptosis, and cell shrinkage.

**Results:** In the BSE group, liver weight significantly decreased, while brain weight increased compared to the vehicle and control groups. Moreover, there was a significant decrease in the number of damaged hepatocytes and Kupffer cells in the BSE group compared to the vehicle group in the liver tissue. In the brain tissue, there was a significant reduction in the number of vacuolations in the BSE group compared to the vehicle group.

**Conclusions:** Black seed extract demonstrated potential ameliorating effects on the adverse impacts of PCO in the liver (reducing damaged hepatocytes and Kupffer cells) and brain (reducing vacuolations). Further histologic and molecular analyses are needed to investigate the protective effects of BSE thoroughly.

**Keywords:** Polycystic Ovary, Black Seed Extract, Liver, Brain

## 1. Background

Polycystic ovary syndrome (PCOS), the most common endocrine disorder in women of reproductive age, affects 8 to 20 percent of women globally who are capable of bearing children (1, 2). Factors such as genetic predisposition, diet, lifestyle, gut dysbiosis, and environmental toxins contribute to hormonal imbalances, including elevated luteinizing and follicular stimulating hormones (LH and FSH), hyperandrogenism (high testosterone levels), and insulin resistance (high insulin levels and low glucose tolerance), all of which characterize PCOS (1). Clinical

manifestations such as hirsutism and acne, along with metabolic disturbances and reproductive issues like oligo-anovulation, irregular menstrual cycles, and subfertility, are common in PCOS patients (1).

Metabolic disturbances associated with PCOS can impact other organs, including the brain and liver. Insulin resistance, a hallmark of PCOS, is linked to an increased prevalence of fatty liver disease in affected individuals (3). Additionally, PCOS is regarded as a disorder of the brain, involving dysregulation of the hypothalamic-pituitary-gonadal axis (4).

Black seed (*Nigella sativa*), known for its therapeutic potential and relatively safe profile (5), contains

thymoquinone as its main component, which possesses various beneficial properties such as antifungal, antibacterial, anti-carcinogenic, anti-inflammatory, antioxidant, and anticonvulsant effects (5-8). Investigating whether a dose of 200 mg/kg of black seed extract (BSE) could improve hepatic and brain tissue weight and histopathological markers may open avenues for further research on the therapeutic effects of BSE. Additionally, simultaneous examination of brain and liver tissues in the context of estradiol valerate-induced PCOS and BSE treatment has not been previously explored.

## 2. Objectives

Given the potential therapeutic benefits of BSE and the documented association between PCOS and metabolic and liver disorders in the literature (3, 9, 10), this study aimed to explore the potential ameliorative effects of black seed hydroethanolic extract on liver and brain tissue weight and histopathological markers in a rat model of polycystic ovary. Given that liver diseases, such as metabolic dysfunction-associated fatty liver disease, can lead to cognitive impairment (11), investigating both liver and brain tissues concurrently was deemed important in this study.

## 3. Methods

### 3.1. Polycystic Ovary Model and Study Groups

In this experimental study, 18 female rats aged 2 - 3 months were housed under standard conditions of light (12/12 hours of light/darkness), temperature (22°C), humidity (45 to 55 percent), and diet. The study comprised two phases. In Phase 1, lasting 28 days, the PCO model was induced in all rats by a one-time intraperitoneal injection of 2 mg/kg estradiol valerate (Aburaihan Pharmaceutical Co., Iran) (12). Additionally, during Phase 1, animals in the control group (n = 6) were euthanized 28 days after the estradiol valerate injection. Polycystic ovary syndrome was confirmed through vaginal smear analysis (indicating irregular estrous cycles and the presence of numerous keratinized vaginal epithelial cells) (13) and histological examination (ovarian sections from three rats were stained with hematoxylin and eosin, revealing the presence of cysts) (14) 28 days post-injection. In Phase 2, rats with PCO were divided into two groups: Vehicle (receiving normal saline via gavage for 28 days, n = 6) and BSE (receiving 200 mg/kg hydroethanolic extract of black seed via gavage, n = 6).

### 3.2. Preparation of Black Seed Extract

Black seeds obtained from a local herb store were authenticated by the Department of Herbal Remedies at Qom University of Medical Sciences (Qom, Iran). Ground black seeds (50 grams of powder) were mixed with 200 mL of hydroethanolic solvent (40% water and 60% ethanol) and incubated at room temperature for 72 hours in a sealed container. The solution was then filtered through a Buchner funnel and filter paper size 1. Subsequently, the solution was air-dried at room temperature, yielding a semi-solid mass, which was stored at 4°C until use.

### 3.3. Tissue Preparation

Prior to sacrifice, rats were anesthetized (using 50 mg/kg Ketamine 10% and 10 mg/kg Xylazine 2%), followed by transcardial perfusion with 20 mL heparinized saline and 4% paraformaldehyde (15). Brain and liver tissues were harvested, washed with saline, and weighed (with connective and adipose tissues around the organs removed). The tissues were then fixed in 10% formaldehyde. After dehydration in ascending grades of ethanol, clearing with xylene, and infiltration with paraffin, serial sections were prepared at 5 mm thickness and stained with hematoxylin and eosin.

### 3.4. Histological Analysis

Histological analyses were conducted on at least three different rats in each group, with three sections evaluated per animal at considerable intervals (three random fields were assessed in each section). In the liver tissue, the average number of damaged hepatocytes (characterized by segmented nucleus and cytoplasmic shrinkage), Kupffer cells, and lipid droplets were evaluated, while vacuolization, apoptosis, and cell shrinkage were assessed in the brain tissue.

### 3.5. Statistical Analysis

Normal distribution of data was confirmed using the Kolmogorov-Smirnov test. One-way analysis of variance (ANOVA) with post-hoc Tukey test was performed using SPSS software, version 16 (SPSS, Inc., Chicago, IL, USA) to determine the relationship between groups. Data was presented as mean  $\pm$  standard deviation, with  $P \leq 0.05$  considered statistically significant.

## 4. Results



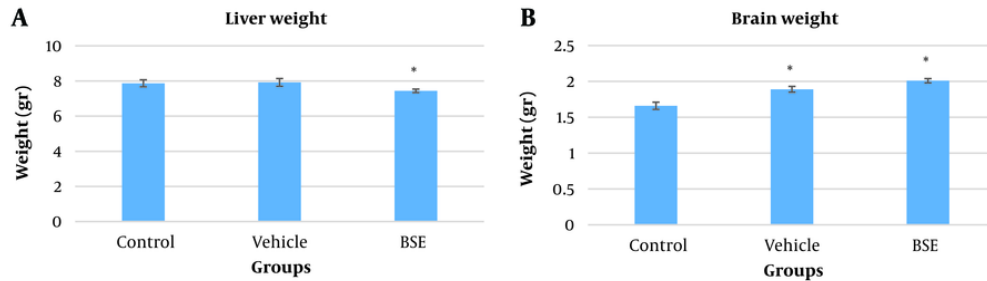

**Figure 1.** Liver and brain weight in the study group. (A), liver weight; (B), brain weight. \* Compared to the controls ( $P \leq 0.05$ ), data are shown as mean  $\pm$  standard deviation assessed by ANOVA and post-hoc Tukey's test.

#### 4.1. Measurement of Brain and Liver Tissue Weight

The liver weight in the BSE group ( $7.44 \pm 0.1$ ) was significantly reduced compared to the vehicle ( $7.92 \pm 0.22$ ) and control ( $7.87 \pm 0.2$ ) groups ( $P \leq 0.05$ ) (Figure 1A). Conversely, the brain weight significantly increased in the vehicle ( $1.89 \pm 0.04$ ) and BSE ( $2.01 \pm 0.03$ ) groups compared to the control ( $1.66 \pm 0.05$ ) group ( $P \leq 0.05$ ) (Figure 1B).

#### 4.2. Damaged Hepatocytes, Kupffer Cells, and Lipid Droplets in the Liver

The number of damaged hepatocytes was significantly higher in the vehicle ( $90 \pm 2.5$ ) and BSE ( $71 \pm 1.8$ ) groups compared to the control ( $25 \pm 1.7$ ) group ( $P \leq 0.001$ ). Additionally, a significant decrease in the number of damaged hepatocytes was observed in the BSE group compared to the vehicle group ( $P \leq 0.05$ ) (Figure 2 and Table 1). There was also a significantly higher number of Kupffer cells in the vehicle ( $34 \pm 1.2$ ) and BSE ( $24 \pm 1.4$ ) groups compared to the control ( $16 \pm 1$ ) group ( $P \leq 0.001$ ). Furthermore, a significant decrease in the number of Kupffer cells was observed in the BSE group compared to the vehicle group ( $P \leq 0.05$ ) (Figure 2 and Table 1). Changes in the number of hepatocytes with lipid droplets were insignificant between the study groups (Figure 2 and Table 1).

#### 4.3. Vacuolation, Apoptosis, and Shrinkage in the Brain

The number of vacuolation in the vehicle ( $51 \pm 2.1$ ) and BSE ( $43 \pm 2.1$ ) groups was significantly higher compared to the control ( $23 \pm 1.5$ ) group ( $P \leq 0.001$ ). Additionally, a significant decrease in the number of vacuolations in the BSE group compared to the vehicle group was observed ( $P \leq 0.05$ ) (Figure 3). There was also

a significantly higher number of apoptotic cells in the vehicle ( $62 \pm 3.2$ ) and BSE ( $56 \pm 2.3$ ) groups compared to the control ( $48 \pm 3.2$ ) group ( $P \leq 0.001$ ) (Figure 3). Furthermore, a significant increase in the number of cells with shrinkage in the vehicle ( $38 \pm 3.5$ ) and BSE ( $32 \pm 3.3$ ) groups compared to the control ( $25 \pm 2.4$ ) group was observed ( $P \leq 0.05$ ) (Figures 3 and 4).

## 5. Discussion

This study demonstrated the adverse effects of PCO on liver and brain tissue through the increased number of damaged hepatocytes and Kupffer cells in the liver, and the increased number of vacuolation, apoptosis, and shrinkage in the brain tissue. The possible ameliorating effects of BSE were observed in decreasing the damage in both tissues through histologic evaluation. Furthermore, the liver's weight decreased and the brain's weight increased after BSE treatment.

Following a one-time injection of estradiol valerate, the PCO model was induced in rats. Studies demonstrate the efficiency of this agent in inducing the PCO model (16, 17). Estradiol valerate's mechanism of action includes dysregulation of the hypothalamus-pituitary-ovarian axis and activation of sympathetic innervation to ovaries, which leads to the suppression of ovulation (16, 17).

Increased serum inflammatory factors and an increased number of Kupffer cells and damaged hepatocytes following PCO are reported in several studies (9). Nonalcoholic fatty liver disease can be found in 47% of patients with PCO (10). Increased androgens in PCO lead to increased lipolysis and free fatty acids, which are primary ligands for immune system receptors. Therefore, the higher levels of free fatty acids activate the inflammatory process (10).



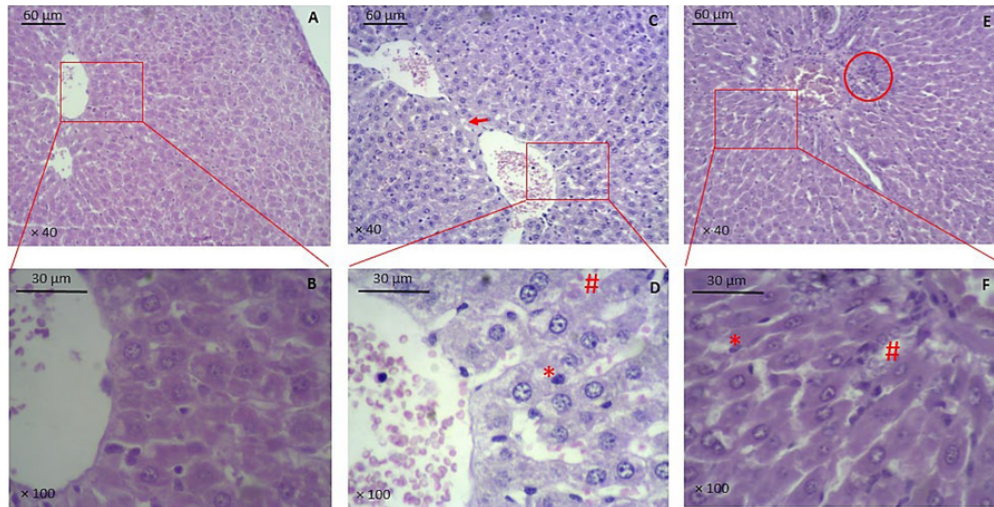

**Figure 2.** Histopathology of liver tissue. A, B, control group; C, D, vehicle group; E, F, BSE group. \* indicates Kupffer cells, # indicates blood cells in sinusoids, arrow indicates vacuolation or lipid droplets, circle indicates cholangitis. (A, C, and E are  $\times 40$  magnified, and B, D, and F are  $\times 100$  magnified; H&E staining; BSE: black seed extract).

**Table 1.** Comparison of the Number of Damaged Hepatocytes, Kupffer Cells, and Hepatocytes with Lipid Droplets in Study Groups<sup>a</sup>

Groups	Number of Damaged Hepatocytes	Number of Kupffer Cells	Number of Hepatocytes with Lipid Droplets in
Control	25 $\pm$ 1.7	16 $\pm$ 1	0.23 $\pm$ 0.18
Vehicle	90 $\pm$ 2.5 <sup>b</sup>	34 $\pm$ 1.2 <sup>b</sup>	0.67 $\pm$ 0.34
Black seed extract	71 $\pm$ 1.8 <sup>b,c</sup>	24 $\pm$ 1.4 <sup>b,c</sup>	0.38 $\pm$ 0.21

<sup>a</sup> Values are expressed as mean  $\pm$  standard deviation and analyzed by ANOVA and post-hoc Tukey's test.

<sup>b</sup> Compared to the controls ( $P \leq 0.001$ ).

<sup>c</sup> Compared to the vehicle ( $P \leq 0.05$ ).

Antioxidant and anti-inflammatory impacts of BSE have been reported in several studies (18, 19). Kushwah et al. (20) have reported decreased serum liver-specific enzymes and malondialdehyde and increased antioxidant enzymes in the liver following BSE treatment. Also, improved histopathology of the liver tissue was reported in this study. Protective effects of BSE have also been reported in Abdel-Daim and Ghazy(21) study in which the mechanism of protection is through the suppression of free radicals and antioxidant activity of BSE.

Neuroprotective, memory, and learning-boosting effects of BSE have been reported in several studies (22, 23). Increased weight, better learning, and spatial memory possibly because of oleic acid, linoleic acid, and antioxidant compositions in BSE are reported in previous studies (23). Ferdosi Makan et al. (22) have reported neuroprotective impacts of BSE through

increased neuronal density following BSE treatment in alpha motor neuron degeneration in rats undergoing sciatic nerve compression.

Increased volume and weight of the liver in patients with liver inflammation and steatosis are suggested in the literature (24). In this study, the decreased weight of the liver tissue accompanied by improved histopathology in the BSE group can be regarded as a sign of the healing effects of BSE. Furthermore, reduced brain tissue volume and weight are obvious in neurodegenerative diseases or normal aging due to neuronal loss (25, 26), thus the increased weight of the brain tissue accompanied by ameliorated histopathology would show affirmative impacts of BSE in this study.

Liver diseases such as fatty liver disease associated with metabolic dysfunction involve extrahepatic



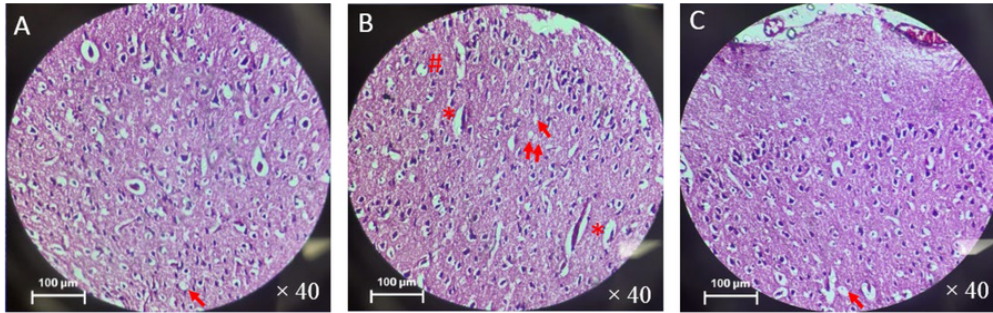

**Figure 3.** Histopathology of brain tissue. A, control; B, vehicle; C, BSE. Arrow indicates vacuolation, \* indicates shrinkage, and # indicates apoptosis. ( $\times 40$  magnification, H&E staining; BSE: black seed extract).



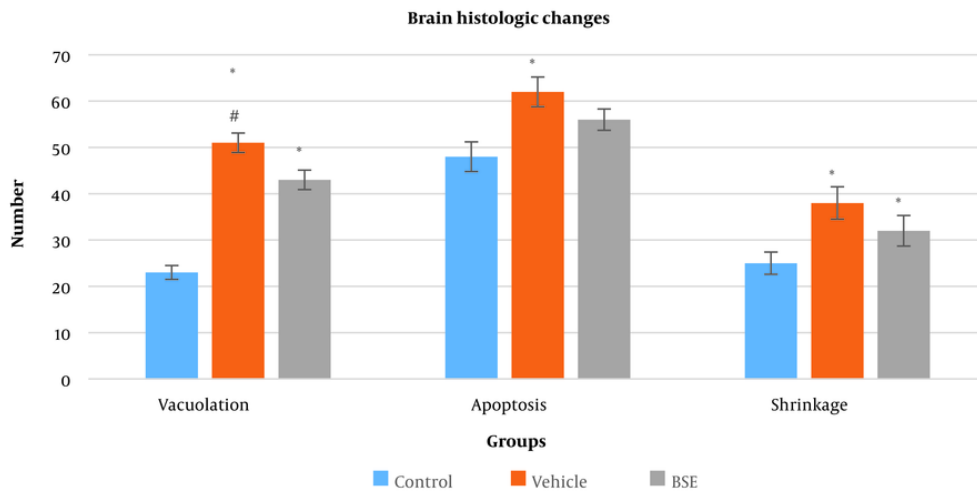

**Figure 4.** Comparison of the number of vacuolation, apoptosis, and shrinkage in study groups. \* vs control ( $P \leq 0.001$ ), # vs BSE ( $P \leq 0.05$ ). Data are shown as mean  $\pm$  standard deviation; ANOVA (post-hoc Tukey) test.

manifestations in the form of cardiovascular, kidney, and cognitive disease (11). Studies suggest that patients at risk of liver fibrosis may show impaired executive function, indicating a potential link between liver and brain diseases, referred to as the liver-brain axis (11, 27, 28). Our study may demonstrate the boosting effects of BSE on liver and brain tissue, suggesting a possible direct neuroprotective effect of BSE or indirect boosting effects through the improvement of liver histopathological markers.

In our previous experience with the effect of BSE on PCO rats, we observed remarkable positive results in serum (increased luteinizing hormone and testosterone) and ovarian tissue (increased number of primary and Graafian follicles and decreased cystic follicles) when higher doses of BSE (200 mg/kg) were administered (29). The neuroprotective effects (increased neuronal density) and antioxidant properties of BSE may be responsible for mild boosting effects on brain tissue by preventing cell death and increasing cell survival (22).

### 5.1. Conclusions

As the potential therapeutic impacts of BSE are emphasized in the literature and enhanced histopathological evidence in the liver and brain tissue in this study, BSE could ameliorate the adverse impacts of PCO in the liver (reducing damaged hepatocytes and Kupffer cells) and brain (reducing vacuolation). It can be concluded that BSE can be regarded as a potent healing herb in several diseases without side effects. However, further investigation into the potential protective effects of BSE is warranted through additional histological and molecular analyses.

### Footnotes

**Authors' Contribution:** Maasoume Abdollahi developed the original idea and the protocol, abstracted and analyzed data, wrote the manuscript. Sayid Mahdi Mirghazanfari and Mojgan Mehri contributed to the study design and development of the protocol, reviewing the literature. Moreover, all authors have read and approved the final version submitted.

**Clinical Trial Registration Code:** Ethical Code: R.AJAUMS.REC.1400.288

**Conflict of Interests Statement:** The authors declare that they have no conflict of interest

**Data Availability:** The dataset presented in the study is available on request from the corresponding author during submission or after publication.

**Ethical Approval:** Procedures related to the animals were approved by the Ethical Committee of AJA University of Medical Sciences (code: IR.AJAUMS.REC.1400.288).

**Funding/Support:** There was no funding for this study to be declared

**Informed Consent:** The Ethical Principles of work on animals were taken in accordance with the agenda of the Ethics Committee of the AJA Medical Sciences University.

### References

- Singh S, Pal N, Shubham S, Sarma DK, Verma V, Marotta F, et al. Polycystic Ovary Syndrome: Etiology, Current Management, and Future Therapeutics. *J Clin Med.* 2023;**12**(4). [PubMed ID: 36835989]. [PubMed Central ID: PMC9964744]. <https://doi.org/10.3390/jcm12041454>.
- Witchel SF, Oberfield SE, Pena AS. Polycystic Ovary Syndrome: Pathophysiology, Presentation, and Treatment With Emphasis on Adolescent Girls. *J Endocr Soc.* 2019;**3**(8):1545-73. [PubMed ID: 31384717]. [PubMed Central ID: PMC6676075]. <https://doi.org/10.1210/js.2019-00078>.
- Vassilatou E. Nonalcoholic fatty liver disease and polycystic ovary syndrome. *World J Gastroenterol.* 2014;**20**(26):8351-63. [PubMed ID: 25024594]. [PubMed Central ID: PMC4093689]. <https://doi.org/10.3748/wjg.v20.i26.8351>.
- Steegers-Theunissen RPM, Wiegel RE, Jansen PW, Laven JSE, Sinclair KD. Polycystic Ovary Syndrome: A Brain Disorder Characterized by Eating Problems Originating during Puberty and Adolescence. *Int J Mol Sci.* 2020;**21**(21). [PubMed ID: 33153014]. [PubMed Central ID: PMC7663730]. <https://doi.org/10.3390/ijms21218211>.
- Ferizi R, Ramadan MF, Maxhuni Q. Black Seeds (*Nigella sativa*) Medical Application and Pharmaceutical Perspectives. *J Pharm Bioallied Sci.* 2023;**15**(2):63-7. [PubMed ID: 37469646]. [PubMed Central ID: PMC10353664]. [https://doi.org/10.4103/jpbs.jpbs\\_364\\_22](https://doi.org/10.4103/jpbs.jpbs_364_22).
- Gali-Muhtasib H, Ocker M, Kuester D, Krueger S, El-Hajj Z, Diestel A, et al. Thymoquinone reduces mouse colon tumor cell invasion and inhibits tumor growth in murine colon cancer models. *J Cell Mol Med.* 2008;**12**(1):330-42. [PubMed ID: 18366456]. [PubMed Central ID: PMC3823493]. <https://doi.org/10.1111/j.1582-4934.2007.00095.x>.
- Halawani E. Antibacterial activity of thymoquinone and thymohydroquinone of *Nigella sativa* L. and their interaction with some antibiotics. *Adv Biol Res.* 2009;**3**(5-6):148-52.
- Hosseinzadeh H, Taiari S, Nassiri-Asl M. Effect of thymoquinone, a constituent of *Nigella sativa* L., on ischemia-reperfusion in rat skeletal muscle. *Naunyn Schmiedeberg's Arch Pharmacol.* 2012;**385**(5):503-8. [PubMed ID: 22271000]. <https://doi.org/10.1007/s00210-012-0726-2>.
- Ghollpour Z, Nejati V, Najafi G, Karimpour Z, Khaneshi F. The protective effect of royal jelly on liver tissue of adult female rats with experimental polycystic ovarian syndrome. *Qom Univ Med Sci J.* 2014;**8**(1):35-41.
- Karimzadeh L, Nabiuni M, Sheikholeslami A, Irian S. Bee venom treatment reduced C-reactive protein and improved follicle quality in a rat model of estradiol valerate-induced polycystic ovarian syndrome. *J Venomous Animal Toxins Includ Tropical Dis.* 2012;**18**(4):384-92. <https://doi.org/10.1590/s1678-91992012000400006>.
- Medina-Julio D, Ramirez-Mejia MM, Cordova-Gallardo J, Peniche-Luna E, Cantu-Brito C, Mendez-Sanchez N. From Liver to Brain: How MAFLD/MASLD Impacts Cognitive Function. *Med Sci Monit.* 2024;**30**. e943417. [PubMed ID: 38282346]. [PubMed Central ID: PMC10836032]. <https://doi.org/10.12659/MSM.943417>.
- Hadijafari M, Khani S, Abouhamzeh B, Abdollahi M, Mirghazanfari SM. Yarrow (*Achillea millefolium* L.) Extract Produces Beneficial effects on Reproductive Parameters in Estradiol Valerate-Induced Polycystic Ovarian Syndrome in Rats. *Future Nat Prod.* 2020;**6**(1):1-13.
- Bekyurek T, Liman N, Bayram G. Diagnosis of sexual cycle by means of vaginal smear method in the chinchilla (*Chinchilla lanigera*). *Lab Anim.* 2002;**36**(1):51-60. [PubMed ID: 11831739]. <https://doi.org/10.1258/0023677021911768>.
- Rafiei S, Edalatmanesh MA. The Effect of Exercise Training on Serum Level of  $\beta$ -Estradiol, Testosterone, and Cognitive Deficit in Rats with Letrozole-Induced Polycystic Ovary Syndrome. *Neur J Shefaye Khatam.* 2016;**4**(2):11-8. <https://doi.org/10.18869/acadpub.shefa.4.2.11>.
- Abdanipour A, Moradi F, Fakheri F, Ghorbanlou M, Nejatbakhsh R. The effect of lithium chloride on BDNF, NT3, and their receptor mRNA levels in the spinal contusion rat models. *Neurol Res.* 2019;**41**(6):577-83. [PubMed ID: 30879425]. <https://doi.org/10.1080/01616412.2019.1588507>.
- Brawer JR, Munoz M, Farookhi R. Development of the polycystic ovarian condition (PCO) in the estradiol valerate-treated rat. *Biol Reprod.* 1986;**35**(3):647-55. [PubMed ID: 3098314]. <https://doi.org/10.1095/biolreprod35.3.647>.

17. Rosa EA, Guimaraes MA, Padmanabhan V, Lara HE. Prepubertal administration of estradiol valerate disrupts cyclicity and leads to cystic ovarian morphology during adult life in the rat: role of sympathetic innervation. *Endocrinol.* 2003;**144**(10):4289-97. [PubMed ID: 12960066]. <https://doi.org/10.1210/en.2003-0146>.
18. Burits M, Bucar F. Antioxidant activity of *Nigella sativa* essential oil. *Phytother Res.* 2000;**14**(5):323-8. [PubMed ID: 10925395]. [https://doi.org/10.1002/1099-1573\(200008\)14:53.0.co;2-q](https://doi.org/10.1002/1099-1573(200008)14:53.0.co;2-q).
19. Kargar Jahromi H, Pourahmad M, Abedi HA, Karimi M, Kargar Jahromi Z. Protective effects of saleg against isoniazid liver toxicity in wistar rats. *J Tradit Complement Med.* 2018;**8**(1):239-43. [PubMed ID: 29322014]. [PubMed Central ID: PMC5756020]. <https://doi.org/10.1016/j.jtcme.2017.06.001>.
20. Kushwah DS, Salman MT, Singh P, Verma VK, Ahmad A. Protective effects of ethanolic extract of *Nigella sativa* seed in paracetamol induced acute hepatotoxicity in vivo. *Pak J Biol Sci.* 2014;**17**(4):517-22. [PubMed ID: 25911839]. <https://doi.org/10.3923/pjbs.2014.517.522>.
21. Abdel-Daim MM, Ghazy EW. Effects of *Nigella sativa* oil and ascorbic acid against oxytetracycline-induced hepato-renal toxicity in rabbits. *Iran J Basic Med Sci.* 2015;**18**(3):221-7. [PubMed ID: 25945233]. [PubMed Central ID: PMC4414986].
22. Ferdosi Makan M, Khayatade J, tehranipoor M, Behnam Rasooli M. The Neuroprotective Effects of Hydroalcoholic Extract of *Nigella sativa* on Alpha Motoneurons Degeneration After Sciatic Nerve Injury in Rats. *J Arak Univ Med Sci.* 2013;**16**(1):79-86. Persian.
23. Rasoli M, Soleimani A, Ilkhanipour M, Heydari R. [The Effect of black cumin (*Nigella Sativa* L.) alcoholic extract on body weight and the harms created in the spital memory and learning caused by stress]. *J Shahrekord Univ Med Sci.* 2016;**17**(6):116-23. Persian.
24. Simon G, Heckmann V, Toth D, Pauka D, Petrus K, Molnar TF. The effect of hepatic steatosis and fibrosis on liver weight and dimensions. *Leg Med (Tokyo).* 2020;**47**:101781. [PubMed ID: 32889367]. <https://doi.org/10.1016/j.legalmed.2020.101781>.
25. Ghorbanlou M, Moradi F, Kazemi-Galougahi MH, Abdollahi M. In search of subcortical and cortical morphologic alterations of a normal brain through aging: an investigation by computed tomography scan. *Anat Cell Biol.* 2024;**57**(1):45-60. [PubMed ID: 38073149]. [PubMed Central ID: PMC10968186]. <https://doi.org/10.5115/acb.23.219>.
26. Traini E, Carotenuto A, Fasanaro AM, Amenta F. Volume Analysis of Brain Cognitive Areas in Alzheimer's Disease: Interim 3-Year Results from the ASCOMALVA Trial. *J Alzheimers Dis.* 2020;**76**(1):317-29. [PubMed ID: 32508323]. [PubMed Central ID: PMC7369051]. <https://doi.org/10.3233/JAD-190623>.
27. Matsubara Y, Kiyohara H, Teratani T, Mikami Y, Kanai T. Organ and brain crosstalk: The liver-brain axis in gastrointestinal, liver, and pancreatic diseases. *Neuropharmacol.* 2022;**205**:108915. [PubMed ID: 34919906]. <https://doi.org/10.1016/j.neuropharm.2021.108915>.
28. Weinstein G, Davis-Plourde K, Himali JJ, Zelber-Sagi S, Beiser AS, Seshadri S. Non-alcoholic fatty liver disease, liver fibrosis score and cognitive function in middle-aged adults: The Framingham Study. *Liver Int.* 2019;**39**(9):1713-21. [PubMed ID: 31155826]. [PubMed Central ID: PMC6736704]. <https://doi.org/10.1111/liv.14161>.
29. Khani S, Abdollahi M, Khalaj A, Heidari H, Zohali S. The effect of hydroalcoholic extract of *Nigella Sativa* seed on dehydroepiandrosterone-induced polycystic ovarian syndrome in rats: An experimental study. *Int J Reprod Biomed.* 2021;**19**(3):271-82. [PubMed ID: 33842824]. [PubMed Central ID: PMC8023008]. <https://doi.org/10.18502/ijrm.v19i3.8575>.