Published online 2018 January 10.

**Case Report** 



# Adrenal Ganglioneuroblastoma in an Adult: A Rare Case Report Zahra Heidari,<sup>1,\*</sup> Mahmoud Ali Kaykhaei,<sup>1</sup> Mahdi Jahantigh,<sup>2</sup> and Vahid Sheikhi<sup>3</sup>

<sup>1</sup>Department of Endocrinology and Metabolism, Zahedan University of Medical Sciences, Zahedan, Iran
<sup>2</sup>Department of Pathology, Zahedan University of Medical Sciences, Zahedan, Iran
<sup>3</sup>Department of Pediatric Nephrology, Zahedan University of Medical Sciences, Zahedan, Iran

*Corresponding author*: Zahra Heidari, Department of Endocrinology and Metabolism, Zahedan University of Medical Sciences, Zahedan, Iran. Tel: +98-5412430230, Fax: +98-5413425607, E-mail: z.heidari10@yahoo.com

Received 2017 October 19; Revised 2017 November 23; Accepted 2017 December 05.

## Abstract

Ganglioneuroblastoma is a primary malignant tumor of the sympathetic nervous system. It usually occurs in children and is extremely rare in adults. Here, we report a case of an adrenal ganglioneuroblastoma in a 38-year-old man. The adrenal incidentaloma was surgically removed and pathologically diagnosed as a ganglioneuroblastoma. The characteristics were described, because it is an unusual tumor based on the published reports in adults. To the best of our knowledge, fewer than 50 cases of ganglioneuroblastoma and 19 cases of adrenal ganglioneuroblastoma, including this case, are reported in the literature.

Keywords: Adrenal, Ganglioneuroblastoma, Adult

## 1. Introduction

Ganglioneuroblastoma is an uncommon malignant tumor of the sympathetic nervous system. It is considered a disease of childhood and rarely occurs in adults (1). Fewer than 50 cases of ganglioneuroblastoma in adults have been reported in the literature and only 18 cases have been observed in the adrenal gland. We report of another patient with an adrenal ganglioneuroblastoma.

### 2. Case Presentation

A 38 -year-old man, with a 3-year history of hypertension and diabetes, was evaluated for abdominal discomfort and urinary tract infection symptoms. He experienced frequency, dysuria, and mild hematuria. He had no history of urologic or chronic medical disorders. Physical examination showed no tenderness and pain elicited by percussion in the kidney areas. The patient underwent a sonography, which indicated absence of kidney stone.

A right adrenal mass was discovered on abdominal sonography. The patient was referred to the endocrinology department for investigation of an adrenal incidentaloma. On admission, physical examination revealed a healthy appearing male, with a blood pressure of 158/88 mmHg, a pulse of 88 beats per minute and his body mass index (BMI) was 25.5. There were no palpable abdominal masses. Other routine examinations were normal. His drug history included metformin 1500 mg daily, atorvastatin 20 mg daily, losartan 50 mg twice daily, and hydrochlorothiazide 25 mg daily.

A multi-slice computed tomography scan of the abdomen revealed a mass measured  $47 \times 42$  mm in the right adrenal gland. The mass was irregular and hyperdense (hounsfield units = 28) and had moderate inhomogeneous contrast uptake. Although these findings suggested a pheochromocytoma, they were also compatible with an adrenal malignancy (Figure 1).

concentration of cortisol and Blood dehydroepiandrosterone sulfate were not significantly elevated. The concentration of aldosterone was 11 ng/dL (normal range: 1 - 21) and plasma renin concentration was 9.2 mcU/mL (normal range: 3.3 - 41). Twenty-four-hour urine studies included vanillylmandelic acid 10.7 mg (normal range: 2 - 12 mg/24 hours), metanephrine 116 mcg (normal: < 350 mcg/24 hours) and normetanephrine 594 mcg (normal: < 600 mcg/24 hours) which were all found to be normal. Urinary free cortisol was normal. The complete blood count, plasma levels of electrolytes, kidney and liver function, and urinalysis were normal. Blood biochemistry showed a fasting plasma glucose value of 135 mg/dL and glycated hemoglobin 7.8%.

A diagnosis of diabetes and hypertension in this patient and the appearance of the adrenal mass in imaging studies compelled us to remove the tumor surgically because of the chance of an atypical pheochromocytoma or an adrenal malignancy. Therefore, the necessary preoperative preparation was undertaken. Preoperative  $\alpha$ -

Copyright © 2017, International Journal of Endocrinology and Metabolism. This is an open-access article distributed under the terms of the Creative Commons Attribution-NonCommercial 4.0 International License (http://creativecommons.org/licenses/by-nc/4.0/) which permits copy and redistribute the material just in noncommercial usages, provided the original work is properly cited.

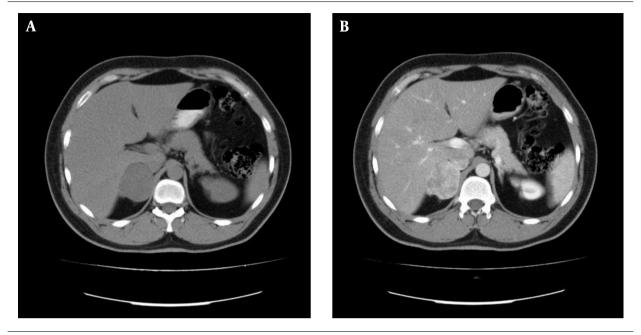

Figure 1. Un-Enhanced (A) and Contrast-Enhanced (B) Computed Tomography Scan Showed a Large Heterogenous Solid Mass in the Right Adrenal Gland

receptor blockade was achieved with prazosin. An adrenal mass resection was scheduled. The peri-operative and postoperative time periods were uneventful. A resection was performed via a trans-abdominal approach. The tumor was encapsulated. The surgical sample sent for pathological examination was composed of a solid, oval mass, tanbrown in color. The mass was 55 mm in its greater diameter and had a remnant of the adrenal gland in its periphery (Figure 2). The histopathological report described an encapsulated proliferation, which consisted of a tumor of small round blue cells characterized by small uniform hyperchromatic nuclei and scant cytoplasm with a vague lobulated architecture. Nodular aggregates of tumor cells were separated by delicate fibrovascular septa. In some areas, tumor cells were surrounded by ganglioneuromatouslike cells characterized by collections of ganglion cells. Many of these were immature multinucleated cells within a fine fibrillary cobweb-like network (Figure 3). The diagnosis was compatible with a ganglioneuroblastoma of the adrenal gland; the nodular classic type. In immunohistochemical staining, the neoplastic cells were immunoreactive for synaptophysin and chromogranin, while they were negative for S100 and vimentin. These findings were consistent with a nodular ganglioneuroblastoma.

The patient received no chemotherapy or radiation. The MIBG (iodine-123-meta-iodobenzylguanidine) scintigraphy following the surgery was negative. Three months after surgery, an abdominal CT scan revealed no local recur-

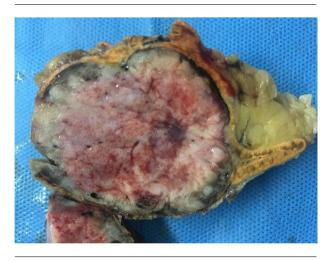

Figure 2. Gross Specimen of the Adrenal Tumor: A Solid and Yellow Oval Mass

rence or distant metastasis. We will continue following up with the patient every three months.

#### 3. Discussion

A ganglioneuroblastoma is an intermediate tumor that arises from nerve tissues. Sometimes the tumor grows slowly, other times it grows and spreads quickly. The cells of a ganglioneuroblastoma have a dual feature. Some are

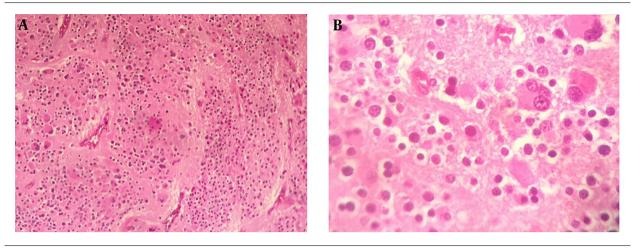

Figure 3. Histologic Examination of the Surgical Specimen Shows Neuroblasts and Ganglion Cells: (A) H and E (× 100); (B): H and E (× 400)

immature and poorly differentiated, and others are mature ganglion cells, specialized with a distinct form and function. Cell differentiation can indicate the likelihood of a tumor to remain localized or metastasize. The pattern of metastases is regional lymph node, adjacent organ, bone marrow, bone, lymph node, liver, intracranial structures, skin and testis (2%) (2). This is a very rare tumor that occurs in children, with a majority of cases seen in young children aged up to four years. It has an incidence rate of less than five cases per 1,000,000 children (3, 4). Fewer than 50 cases of ganglioneuroblastoma have been reported in adults and to our knowledge, only 19 cases of adrenal ganglioneuroblastoma in adults including the present case have been reported (5-22). In these 18 cases, the mean age at diagnosis was 39 years (range: 20 - 67 years). Males were predominantly affected (12: 6). The mean tumor size was 10.4 cm (range: 5 - 18 cm).

The international neuroblastoma pathology classification defined the histological features and recommended four tumor categories: neuroblastoma, ganglioneuroma, ganglioneuroblastoma-intermixed, ganglioneuroblastoma-nodular. The four categories are divided in two distinct prognostic groups: favorable histology and unfavorable histology (23, 24).

The international classification is currently used for the staging of the disease. Important prognostic factors are age at the diagnosis (children aged < 1 year have the most favorable prognosis), primary site of the tumor (retroperitoneum and adrenal gland tumors have a worse prognosis than mediastinum lesions), histology and stage of disease (25, 26).

Clinical presentations of ganglioneuroblastoma are different. The symptoms are a result of a local mass effect or metastasis to various organs. Some cases, such as our case, may be found incidentally. The utility of urine catecholamines in the diagnosis of ganglioneuroblastoma are limited. They cannot be used to differentiate between ganglioneuroblastoma and pheochromocytoma. In our case, we found the upper limit of urinary catecholamines. For incidentalomas, it is difficult to distinguish ganglioneuroblastoma from other adrenal incidentalomas via imaging (27). As preoperative diagnosis is difficult, diagnosis depends on the postoperative pathological findings. Surgical excision of the localized disease appears to be the only curative treatment of adult ganglioneuroblastomas.

Few data are available regarding treatment of adults with ganglioneuroblastomas. It is not clear whether pediatric chemotherapy regimens are effective for adults. Prognosis of adults also remains unclear because of the limited data. Recurrence of disease has been found to occur mostly within the first two years after surgery. Therefore, attention to the symptoms and signs are necessary. Clinical follow-up and imaging studies including CT scans and MIBG scintigraphy should be performed every three months in the first year, then every six months, within the first two years after surgery. In the present case, complete tumor resection was performed, and there was no evidence of metastasis; therefore, post-operative chemotherapy or radiotherapy is not planned for this patient. However, meticulous follow-up is needed.

#### References

- Louis DN, Ohgaki H, Wiestler OD, Cavenee WK, Burger PC, Jouvet A, et al. The 2007 WHO classification of tumours of the central nervous system. *Acta Neuropathol*. 2007;**114**(2):97-109. doi: 10.1007/s00401-007-0243-4. [PubMed: 17618441].
- 2. Matthay KK. Neuroblastoma: biology and therapy. *Oncology (Williston Park)*. 1997;**11**(12):1857–66. [PubMed: 9436190].

- Morris JA, Shcochat SJ, Smith EI, Look AT, Brodeur GM, Cantor AB, et al. Biological variables in thoracic neuroblastoma: a Pediatric Oncology Group study. J Pediatr Surg. 1995;30(2):296–302. [PubMed: 7738754].
- Lonergan GJ, Schwab CM, Suarez ES, Carlson CL. Neuroblastoma, ganglioneuroblastoma, and ganglioneuroma: radiologic-pathologic correlation. *Radiographics*. 2002;**22**(4):911–34. doi: 10.1148/radiographics.22.4.g02jl15911. [PubMed: 12110723].
- Butz H. Uber die sympathicoblastome des nebennierenmarkes. Virchows Arch Pathol Anat Physiol Klin Med. 1940;306(2):360–71. doi: 10.1007/bf02595101.
- Cameron DG, Warner HA, Szabo AJ. Chronic diarrhea in an adult with hypokalemic nephropathy and osteomalacia due to functioning ganglioneuroblastoma. *Am J Med Sci.* 1967;253(4):417–24. [PubMed: 6021377].
- Takahashi Y, Kuriyama M, Kawada Y, Komeda H, Horie M, Isogai K. [Multimodality treatment of adrenal ganglioneuroblastoma: a case report]. *Hinyokika Kiyo*. 1988;**34**(12):2149–54. [PubMed: 3071124].
- Koizumi T, Kanbayashi T, Ichiyoshi T, Nakamura M, Moriyama S. Ganglioneuroblastoma with disseminated bone marrow infiltration in an adult. *Intern Med.* 1992;31(11):1322–4. [PubMed: 1295633].
- Koike K, lihara M, Kanbe M, Omi Y, Aiba M, Obara T. Adult-type ganglioneuroblastoma in the adrenal gland treated by a laparoscopic resection: report of a case. *Surg Today.* 2003;33(10):785–90. doi: 10.1007/s00595-003-2565-8. [PubMed: 14513331].
- Higuchi M, Teshima T, Okada K. Autologous blood stem cells transplantation in an adult with ganglioneuroblastoma. *Nippon Gan Chiryo Gakkai Shi J.* 1993;28:1135.
- Hiroshige K, Sonoda S, Fujita M, Takasugi M, Kuroiwa A, Inatomi H. Primary adrenal ganglioneuroblastoma in an adult. *Intern Med.* 1995;**34**(12):1168–73. [PubMed: 8929643].
- Mehta N, Tripathi RP, Popli MB, Nijhawan VS. Bilateral intraabdominal ganglioneuroblastoma in an adult. *Br J Radiol.* 1997;**70**:96–8. doi: 10.1259/bjr.70.829.9059304. [PubMed: 9059304].
- Rousseau P, Bernard A, Favre JP, Arnould L, Cheynel N, Manuelian M. [Ganglioneuroblastoma in the adult]. *Presse Med.* 1998;27(33):1677–9. [PubMed: 9834780].
- Fujiwara T, Kawamura M, Sasou S, Hiramori K. Results of surgery for a compound adrenal tumor consisting of pheochromocytoma and ganglioneuroblastoma in an adult: 5-year follow-up. *Intern Med.* 2000;**39**(1):58–62. [PubMed: 10674851].
- Leavitt JR, Harold DL, Robinson RB. Adrenal ganglioneuroma: a familial case. Urology. 2000;56(3):508. [PubMed: 10962331].
- 16. Slapa RZ, Jakubowski W, Kasperlik Zaluska AA, Szopinski K, Debski R, Samsel M, et al. Adrenal ganglioneuroblastoma in pregnant woman,

diagnosis with three dimensional ultrasound. *Eur Radiol*. 2002;**12 Suppl 3**:121–6. doi: 10.1007/s00330-002-1457-4. [PubMed: 12522620].

- Gunlusoy B, Arslan M, Selek E, Sural S, Ayder AR. A case report: adrenal ganglioneuroblastoma in a 59-year old man. *Int Urol Nephrol.* 2004;**36**(4):481–3. [PubMed: 15787320].
- Mizuno S, lida T, Fujita S. Adult-onset adrenal ganglioneuroblastoma

   Bone metastasis two years after surgery: report of a case. Surg Today. 2010;40(5):482–6. doi: 10.1007/s00595-008-4084-0. [PubMed: 20425556].
- Gupta R, Dinda AK. Ganglioneuroma of the adrenal gland: a rare case. Indian J Pathol Microbiol. 2007;50(4):782-4. [PubMed: 18306553].
- Bolzacchini E, Martinelli B, Pinotti G. Adult onset of ganglioneuroblastoma of the adrenal gland: case report and review of the literature. *Surg Case Rep.* 2015;1:79. doi: 10.1186/s40792-015-0062-0. [PubMed: 26380803].
- Ding X, Hou Y, Ma X, Huipeng Z, Wang C, Wang Y. Adult adrenal ganglioneuroblastoma, a rare case report. *Can Urol Assoc J.* 2015;9(1-2):75– 7. doi: 10.5489/cuaj.2410. [PubMed: 25737766].
- Qiu W, Li T, Sun XD, Lv GY. Onset of adrenal ganglioneuroblastoma in an adult after delivery. *Ann Surg Treat Res.* 2015;89(4):220–3. doi: 10.4174/astr.2015.89.4.220. [PubMed: 26448921].
- Shimada H, Umehara S, Monobe Y, Hachitanda Y, Nakagawa A, Goto S, et al. International neuroblastoma pathology classification for prognostic evaluation of patients with peripheral neuroblastic tumors: a report from the Children's Cancer Group. *Cancer*. 2001;**92**(9):2451–61. [PubMed: 11745303].
- Peuchmaur M, d'Amore ES, Joshi VV, Hata J, Roald B, Dehner LP, et al. Revision of the International Neuroblastoma Pathology Classification: confirmation of favorable and unfavorable prognostic subsets in ganglioneuroblastoma, nodular. *Cancer.* 2003;**98**(10):2274–81. doi: 10.1002/cncr.11773. [PubMed: 14601099].
- Brodeur GM, Pritchard J, Berthold F, Carlsen NL, Castel V, Castelberry RP, et al. Revisions of the international criteria for neuroblastoma diagnosis, staging, and response to treatment. *J Clin Oncol.* 1993;11(8):1466-77. doi: 10.1200/JCO.1993.11.8.1466. [PubMed: 8336186].
- Cotterill SJ, Pearson AD, Pritchard J, Foot AB, Roald B, Kohler JA, et al. Clinical prognostic factors in 1277 patients with neuroblastoma: results of The European Neuroblastoma Study Group 'Survey' 1982-1992. *Eur J Cancer*. 2000;**36**(7):901-8. [PubMed: 10785596].
- Yip L, Tublin ME, Falcone JA, Nordman CR, Stang MT, Ogilvie JB, et al. The adrenal mass: correlation of histopathology with imaging. *Ann Surg Oncol*. 2010;**17**(3):846–52. doi: 10.1245/s10434-009-0829-2. [PubMed: 19960266].