# Acromegaly Associated with Leukemia: A Case Report

## Adib MH<sup>a</sup>. Ebadi A<sup>b</sup>

<sup>a</sup>Department of Medical Oncology, <sup>b</sup>Department of Endocrinology, Kashan University of Medical Sciences, I.R. Iran

cromegaly is one of the most common clinical presentations of pituitary tumors. Some patients with this condition may be affected by other benign or malignant neoplasms. There are a few reports of acromegaly in association with acute

leukemias. Case report: Reported here is a case of acromega-

ly associated with Philadelphia positive acute lymphoblastic leukemial. The patient was a 61 year-old man, evaluated for complaints of bleeding from pilonidal cyst and weakness. He had typical acromegalic features. Laboratory tests showed he had pancytopernia and elevated IGF-1 levels. Imaging studies revealed he had a pituitary macroadenoma. The result of aspiration and biopsy of bone marrow and flowcytometric analysis confirmed the diagnosis of acute lymphoblastic leukemia, Pre B cell type. Cytogenetic study of lymphoblasts revealed translocation of the 9 and 22 or Philadelphia chromosome.

Conclusion: It is suggested that the proliferative effect of growth hormone, as well as its antiapoptotic activity related to IGF-1 may result in the increased incidence of neoplastic processes including acute leukemias in this group of patients.

Key Words: Acromegaly, Acute lymphoblastic leukemia, Philadelphia chromosome

Received: 10.01.2009 Accepted: 19.02.2009

Correspondence: Dr. A. Ebadi, Department of Internal Medicine, Beheshti Hospital, Kashan University of Medical Sciences, Kashan, I.R. Iran E-mail: ebadi ar@kaums.ac.ir

### Introduction

Acromegaly, a clinical syndrome caused by increased levels of growth hormones,<sup>1</sup> has an incidence of 3-4 per one million people each year, the patients being aged between 40-45 years at time of diagnosis.<sup>2,3</sup> The most common cause of acromegaly is increased secretion of growth hormone from the pituitary somatotrop cells. Usually there is about a 12year interval between the appearance of symptoms and diagnosis.<sup>4</sup> This kind of pituitary adenoma is usually benign, and in 75% of the patients it is a macroadenoma.<sup>5</sup> Some of the clinical findings in these patients are enlargement of distal endings, coarse face, large nose, increased dental spaces, joint diseases,<sup>6</sup> increased bone density,<sup>5</sup> cardiovascular disorders including cardiomyopathy,<sup>7</sup> heart failure,<sup>7,8</sup> pituitary insufficiency,<sup>5</sup> voice changes, hirsutism,<sup>5</sup> enlarged visceral organs including the prostate,9 and increased incidence of some benign lesions, including uterine leiomyoma,<sup>10</sup> and polyps in colon.<sup>11-13</sup> Manifestations of soft tissue overgrowth include macroglossia, deepening of the voice, and paresthesias of the hands due to carpal tunnel syndrome.<sup>14</sup> It is also reported that acromegaly results in the increased chance of some cancers, including colon, stomach, esophagus, breast, and hematological malignancies<sup>13,15</sup> with higher mortality than in the normal population. Some studies have shown that increased growth hormone level is associated with increased chance of leukemia, and lymphoma.<sup>16</sup> It is reported that there is a 3.2 fold increase in incidence of malignant tumors in patients with acromegaly.<sup>17</sup> The best test for the diagnosis of acromegaly is the measurement of IGF-1 blood level, which differs in various age groups.<sup>3</sup> In addition, the measurement of growth hormone, in particular its dynamic measurement, after glucose tolerance test is necessary for the documentation of the disease. Magnetic resonance imaging (MRI) and dynamic CT scan demonstrate the lesion in most cases.<sup>5</sup>

Trans-sphenoidal resection of adenoma is the treatment of choice in patients with acromegaly. The goal of treatment is to normalize IGF-1 level, and to return growth hormone levels to less than 1 gr/mL after glucose tolerance test;<sup>1,2</sup> in case this cannot be achieved, medical treatment and radiotherapy may also be considered.<sup>18</sup>

Acute Lymphocytic Leukemia (ALL) is a malignant disorder originating in a single B or T lymphocyte progenitor. The proliferation and accumulation of blast cells in the bone marrow result in the suppression of hematopoiesis and thereafter anemia, thrombocytopenia and neutropenia.<sup>19,20</sup> The disease is most common in children, but can occur at any age.<sup>20</sup> The relative lack of therapeutic success in adult ALL patients corresponds to a high frequency of cases with unfavorable genetic lesions, such as the BCR-ABL oncogen resulting from the rearrangement of the chromosomes 9 and 22. BCR-ABL expression is associated with an extremely poor prognosis in ALL patients despite treatment using contemporary protocols for high risk disease.<sup>21,23</sup>

# **Case Report**

In February 2006, a 61 year old man referred to Shahid Beheshti University Hospital of Kashan University of Medical Sciences (KAUMS) for bleeding from a pilonidal cyst and pancytopenia; his history showed admis-

sion to hospital for chest pain two months before referring. He received two units of blood for his pallor. He also complained of sweating in upper trunk, weakness, easy fatiguability, and bone pain. He had been diagnosed with diabetes since three years, and was on oral medications. He was smoking 40 cigarette packs/yr. He had also had several admissions in the past few months for his heart problem, and bleeding. He appeared very sallow, with pale conjunctivae, and had typical acromegalic features, including prognatism, increased dental spaces, large nose (Fig. 1), broad fingers and toes. He had two skin tags at 6 and 12 o'clock on anus and 5 on neck and upper thoracic region. His liver span was 13 cm, but no splenomegaly, petechia, purpura, or ecchymosis were detected. Lungs were clear. A systolic murmur grade 2/6 was audible.

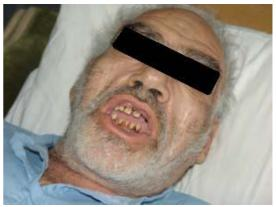

Fig.1. Photograph of the patient shows acromegalic features such as prognatism, increased dental spaces and large nose

Lab data on admission included: WBC: 2700  $\mu$ l; Hb:9.6 g/dL; plt:16000  $\mu$ L; FBS:417 mg/dL. His IGF-1 was 376 ng/mL normal values 78-258 for 50-70 year olds. His random growth hormone level was 75 ng/mL which two hours after glucose tolerance test was 20 ng/mL. A brain CT scan revealed a huge pituitary macroadenoma (Fig. 2).

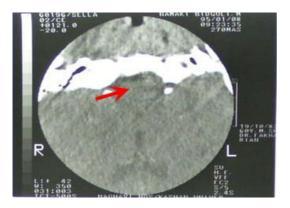

Fig. 2. Computerized tomography (CT) of brain shows pituitary macroadenoma

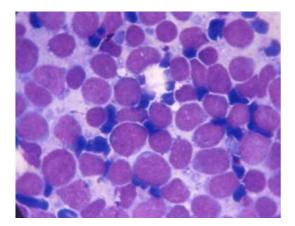

Fig. 3. Photograph of bone marrow aspirate shows lymphoblastic leukemia in which lymphoblasts have fine chromatin, nuclear indentation and basophilic cytoplasm. (geimsa, magnification×100)

Analysis of bone marrow aspiration and bone marrow biopsy specimens showed diffuse infiltration of bone marrow with immature cells with heterogenity in cell size and shape (Fig. 3) with fine chromatin, nuclear indentation and basophilic cytoplasm, a picture more compatible with L2 subtype of acute lymphoblastic leukemia. In flowcytometric analysis, these cells had CD10 and CD19 antigens on the cell surfaces; hence results of aspiration and biopsy of bone marrow and flowcytometric analysis confirmed the diagnosis of Acute Lymphoblastic Leukemia (ALL) pre B cell type. Cytogenetic study of bone marrow aspiration revealed the translocation of 9 and 22 or PhiladelPhia chromosome (Fig. 4). After two courses of induction chemotherapy the patient attained complete remission; he however refused surgical treatment for his pituitary adenoma, and was hence treated with octreotide, and left the hospital in a good condition.



Fig. 4. Cytogenetic study of some marrow cells shows 46 chromosomes with translocation of chromosomes 9 and 22 compatible with philadelphia chromosome

#### Discussion

Although the role of growth hormone is well documented in some benign, as well as malignant processes such as uterine tumors, adenomatous polyps in colon, cancers of colon, stomach, esophagus, and breast, there is limited data available regarding this effect in hematological neoplasms. Cohen reported uterine leiomyoma in 81 per cent of patients with acromegaly.<sup>10</sup> Velmhogen reported a five fold increase in adenomatous polyps of colon in comparison to normal populations.<sup>15</sup> This premalignant lesion is seen in 30 per cent of acromegalic patients. It is reported that the stimulating effect of growth hormone results in the increased incidence of colonic adenocarcinomas.<sup>11-13</sup> One study from Hong Kong reported two cases of leukemia in 106 acromegalic patients in a 15-year follow up period; one of the patients had ALL while the other had Acute Myeloblastic Leukemia (AML), suggesting a synergistic effect for growth hormone in the accurrence of leukemia.<sup>24</sup> Popovic also has reported that in comparison with nonfunctional adenomas and prolactinoma, acromegalic patients are more involved in such diseases as Hodgkin lymphoma, ALL, AML, and thyroid, ovarian, breast, uterus, skin, pancreas, bladder, kidney, and colorectal cancers; he also reported three patients with two cancers, who had 3.39 times more risk of malignant tumors when compared with the normal population.<sup>25</sup> Frandkin studied the effects of growth hormone in those treated for its deficiency and found that there is a 1.8% increased incidence of leukemia in these patients.<sup>26</sup> The initiation and progression of ALL is driven by successive mutations that alter cellular functions, including an enhanced ability of self renewal, a subversion of control of normal proliferation, a block in differentiation and an increased resistance to death signals or apop-

tosis.<sup>16,19</sup> Many risk factors such as environmental factors, acquired genetic changes, genetic syndromes and alterations in host pharmacogenetics are known to be implicated in the induction of ALL in some patients but the relation of other risk factors with ALL needs to be explored.<sup>20</sup> It seems that growth hormone with its proliferative and antiapoptotic effects related to IGF-1 results in the increased incidence of malignant and non malignant diseases.<sup>17</sup> These effects, as well as cardiovascular consequences of acromegaly, hence mandate surgical treatment of growth hormone secreting pituitary adenomas followed by appropriate medical treatment, and if needed radiotherapy. Also these patients should be thoroughly evaluated for occult malignancies.

On the basis of this report and a review of literature, acromegalic patients have an increased incidence of certain solid tumors and hematological malignancies. Therefore in addition to appropriate management of pituitary tumor, these patients must have regular follow ups and further evaluation for occult malignancies.

## References

- 1. Melmed S. Medical progress: Acromegaly. N Engl J Med 2006; 355: 2558-73.
- Bengtsson BA, Edén S, Ernest I, Odén A, Sjögren B. Epidemiology and long-term survival in acromegaly. Acta Med Scand 1988; 223: 327-35.
- Altstadt TJ, Azzarelli B, Bevering C, Edmondson J, Nelson PB. Acromegaly caused by a growth hormone-releasing hormone-secreting carcinoid tumor: case report. Neurosurgery 2002; 50: 1356-9.
- Colao A, Ferone D, Marzullo P, Lombardi G. Systemic complications of acromegaly: epidemiology, pathogenesis, and management. Endocr Rev 2004; 25: 102-52
- Molitch ME. Clinical manifestations of acromegaly. Endocrinol Metab Clin North Am 1992; 21: 597-614.
- Scillitani A, Chiodini I, Carnevale V, Giannatempo GM, Frusciante V, Villella M, et al. Skeletal involvement in female acromegalic subjects: The effects of growth hormone excess in amenorrheal and

menstruating patients. J Bone Miner Res 1997; 12: 1729-36.

- Minniti G, Moroni C, Jaffrain-Rea ML, Esposito V, Santoro A, Affricano C, et al. Marked improvement in cardiovascular function after successful transsphenoidal surgery in acromegalic patients. Clin Endocrinol (Oxf) 2001; 55: 307-13.
- Bihan H, Espinosa C, Valdes-Socin H, Salenave S, Young J, Levasseur S, et al. Long-term outcome of patients with acromegaly and congestive heart failure. J Clin Endocrinol Metab 2004; 89: 5308-13.
- Colao A, Marzullo P, Ferone D, Spiezia S, Cerbone G, Marinò V, et al. Prostatic hyperplasia: An unknown feature of acromegaly. J Clin Endocrinol Metab 1998; 83: 775-9.
- Cohen O, Schindel B, Homburg R. Uterine leiomyomata--a feature of acromegaly. Hum Reprod 1998; 13: 1945-6.
- 11. Renehan AG, Shalet SM. Acromegaly and colorectal cancer: risk assessment should be based on

population-based studies. J Clin Endocrinol Metab 2002; 87: 1909.

- 12. Terzolo M, Reimondo G, Gasperi M, Cozzi R, Pivonello R, Vitale G, et al. Colonoscopic screening and follow-up in patients with acromegaly: a multicenter study in Italy. J Clin Endocrinol Metab 2005; 90: 84-90.
- 13. Ron E, Gridley G, Hrubec Z, Page W, Arora S, Fraumeni JF Jr. Acromegaly and gastrointestinal cancer. Cancer 1991; 68: 1673-7.
- Jenkins PJ, Sohaib SA, Akker S, Phillips RR, Spillane K, Wass JA, et al. The pathology of median neuropathy in acromegaly. Ann Intern Med 2000; 133: 197-201.
- Delhougne B, Deneux C, Abs R, Chanson P, Fierens H, Laurent-Puig P, et al. The prevalence of colonic polyps in acromegaly: A colonoscopic and pathological study in 103 patients. J Clin Endocrinol Metab 1995; 80: 3223-6.
- Puic H, Relling MV, Downing JR. Acute lymphoblastic leukemia. N Engl J Med 2004; 350: 1535-48.
- Baris D, Gridley G, Ron E, Weiderpass E, Mellemkjaer L, Ekbom A, et al. Acromegaly and cancer risk: A cohort study in Sweden and Denmark. Cancer Causes Control 2002; 13: 395-400.
- Biermasz NR, Pereira AM, Smit JW, Romijn JA, Roelfsema F. Morbidity after long-term remission for acromegaly: persisting joint-related complaints cause reduced quality of life. J Clin Endocrinol Metab 2005; 90: 2731-9.

- Gilliland DG, Tallman MS. Focus on acute leukemias. Cancer Cell 2002; 1: 417-20.
- Lichtman M, Beutler E, Kaushansky K, Kipps T, Seligsohn U, Prchal J, editors. Williams Hematology. 7th ed. New York: McGraw-Hill; 2006. p. 1321-4.
- Hoelzer D, Gökbuget N, Ottmann O, Pui CH, Relling MV, Appelbaum FR, et al. Acute lymphoblastic leukemia. Hematology Am Soc Hematol Educ Program 2002: 162-92.
- 22. Kebriaei p, larson RA. progress and challenges in the therapy of adult acute lymphoblastic leukemia. Curr Opin Hematol 2003; 10: 284-9.
- Fletcher JA, Lynch EA, Kimball VM, Donnelly M, Tantravahi R, Sallan SE. Translocation (9;22) is associated with extremely poor prognosis in intensively treated children with acute lymphoblastic leukemia. Blood 1991; 77: 435-9.
- Au WY, Chow WS, Lam KS, Ko GT, Cockram CS, Kwong YL. Acute leukaemia in acromegaly patients. Br J Haematol 2000; 110: 871-3
- Popovic V, Damjanovic S, Micic D, Nesovic M, Djurovic M, Petakov M, et al. Increased incidence of neoplasia in patients with pituitary adenomas. The Pituitary Study Group. Clin Endocrinol (Oxf) 1998; 49: 441-5.
- Fradkin JE, Mills JL, Schonberger LB, Wysowski DK, Thomson R, Durako SJ,et al. Risk of leukemia after treatment with pituitary growth hormone. JAMA 1993; 270: 2829-32.