Published online 2014 December 26.

Case Report

Fasciola hepatica an Unusual Cause of Chronic Cholecystitis

Hadiseh Hosamirudsari ^{1,*}; Yousef Jalali Roudsari ²

Department of Infectious Diseases and Tropical Medicine, Baharloo Hospital, Tehran University of Medical Sciences, Tehran, IR Iran Department of Internal Medicine, Baharloo Hospital, Tehran University of Medical Sciences, Tehran, IR Iran

Received: September 1, 2014; Revised: September 29, 2014; Accepted: October 1, 2014

Introduction: Iran is amongst endemic countries for Fasciola hepatica. Individuals can become infected by consumption of contaminateduncooked green vegetables. In the chronic cases, symptoms are fever, vague abdominal pain with eosinophilia. Patients sometimes have symptoms and signs of hepatobiliary involvements such as cholangitis and cholecystitis.

Case Presentation: Here we present a unique case of chronic cholecystitis due to Fasciola Hepatica.

Conclusions: Fascioliasis should be considered in any hepatobiliary system involvement, especially in endemic areas.

Keywords: Cholecystitis; Fasciola Hepatica; Treatment; Diagnosis

1. Introduction

Fascioliasis is a zoonotic infection caused by Fasciola Hepatica. Water or raw green vegetables contaminated with encysted metacercariae are the major sources of human infections. Penetrating the intestinal wall, the larva enters the peritoneal cavity, passing through the liver and hepatic tissue. They finally become mature in the biliary tract and start producing eggs (1). During the past decade the incidence of Fasciola hepatica infection has increased worldwide, and even in developed countries this infection is not rare (2). Bolivia, China, Ecuador, Egypt, France, Iran, Peru and Portugal host the greatest number of infected patients (3). Here we report a rare case of Fasciola hepatica infection that was primarily diagnosed as cholangitis when later the CT-scan revealed chronic cholecystitis.

2. Case Presentation

During April 2010, a 76-year-old woman from North West of Iran (Ardabil) was admitted to the internal medicine ward with prolonged fever. She had fever, abdominal pain, weight loss, and anorexia for six months. Before being admitted to Baharloo Hospital, she had undergone diagnostic and treatment processes for three months. Her symptoms included fever, severe malaise and anemia; magnetic resonance cholangiopancreatography (MRCP) was carried out, and showed no abnormality in the common bile duct and intrahepatic ducts, however, it revealed multiple lesions in the liver. The patient had undergone liver wedge biopsy and the pathological examination showed eosinophilic rich inflammation with necrosis that was suggestive of parasitic infection. Finally, before her new admission she was treated for visceral larva migrans.

In our physical examination, she was found ill and pale. Her vital signs were temperature 39°C, pulse rate 98 per minute, respiratory rate 24 per minute, blood pressure 110/80. No liver and spleen enlargement were noted on palpation. With intra-abdominal infection diagnosis, ceftriaxone and metronidazole were empirically started on the first hospital day and continued for ten days. After 48 hours she was feeling better but her abdominal pain, anorexia and sweating continued.

Laboratory investigations on the first hospital day revealed the following results: hematocrit 22.6% (normal, 33-45), mean corpuscular volume 84 fL (normal, 80-96 fL), white blood cell count 18500/mm3 (normal, 4000-11000) with 4% eosinophil on peripheral smear, platelet 562000/mm³ (normal, 150000-45000), erythrocyte sedimentation rate (ESR) 95 mm/hour, alanine aminotransferase (ALT) 27 IU/L (normal,5-37), aspartate aminotransferase (AST) 26 IU/L (normal, 5-37), alkaline phosphatase (ALP) 1125 IU/L (normal, 80-306), total bilirubin 1.2 mg/ dL (normal \leq 1.2mg/dL). In sonography, liver size and its parenchyma were normal, while gallbladder wall was thick without stone or sludge, common bile duct and intra hepatic ducts were also normal. Abdominal CT scan with contrast revealed a thick gall bladder wall without any stricture or stone in the distal common bile duct that suggested cholecystitis (Figure 1). Stool examination for ova (Fasciola hepatica) was negative, but ELISA for Fasciola hepatica was positive (nearly three times the normal value that is 11).

^{*}Corresponding author: Hadiseh Hosamirudsari, Department of Infectious Diseases and Tropical Medicine, Baharloo Hospital, Tehran University of Medical Sciences, Tehran, IR Iran. Tel: +98-2155658500-11, Fax: +98-2155648189, E-mail: h-hosami@sina.tums.ac.ir

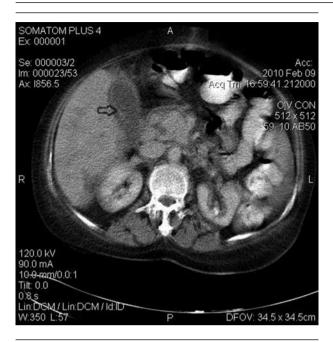

Figure 1. Computerized Tomography Scan of the Abdomen

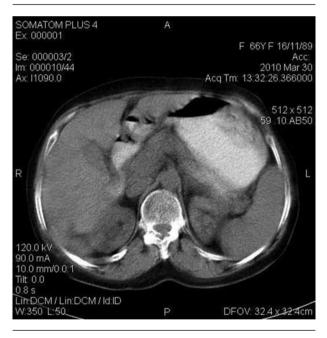

Figure 2. Computerized Tomography Scan of the Abdomen Showing Normal Liver, Common Bile Duct and Gallbladder

Considering the biopsy results (see above) that indicated eosinophilic rich inflammation with necrosis, on the 18th hospital day, the patient was given two individual doses of 10 mg/kg triclabendazole, for each 24 hours. Her symptoms completely disappeared after one week, on the 25th hospital day. During the one-year follow up, she had no symptoms, and abdominal CT scan became normal (Figure 2).

3. Discussion

As common diseases of livestock animals (e.g. sheep and cattle), fascioliasis targets humans only accidentally (4). Iran is frequently cited as one of the major countries with the greatest number of people infected by Fasciola hepatica (3, 5). Considering the popularity of consumption of vegetables such as lettuce, spinach and undercooked infected liver in Iran (6, 7), which are major sources of infection, the risk is significant. After human consumption of contaminated food products, two phases have been described in the evolution of the disease. 1- In the acute phase the larva enter the peritoneal cavity, the liver capsule, hepatic tissue and ultimately the bile ducts. During this phase the following symptoms might appear: urticaria, cough, shortness of the breath (8). Our patient did not present these symptoms. 2- In the chronic phase the parasite, now in bile ducts, is matured into adult flukes and produces eggs. During this phase the patient may be asymptomatic or present the following symptoms: cholangitis, biliary obstruction, cholecystitis, gallstones, pancreatitis and cirrhosis (8).

In the literature, there are several reports of acute cholecystitis due to Fasciola hepatica (9-11); extraction of viable fluke by endoscopic retrograde cholangiopancreatography (ERCP) was the diagnostic tool (10, 11). In the present case, however the ERCP was not applied. Instead, as noted earlier, the result of the liver biopsy implied parasitic infection. Also in the abdominal CT scan of the patient, thickening of the gallbladder wall was another indication (Figure 1). These along with mild eosinophilia are compatible with chronic fascioliasis. Clinical presentation of the patient, elevated alkaline phosphatase, elevated ESR, anemia, eosinophilia and fever suggested a stool examination for detection of Fasciola eggs as the first diagnostic step. The results were negative, thus immunodiagnostic test (ELISA) was carried out giving positive results. A sensitivity and specificity of 100% and 97.8%, respectively, was cited for the enzyme-linked immunosorbent assay (12, 13). This report aimed to emphasize that in chronic cholecystitis especially in endemic areas, we should have fascioliasis in our differential diagnosis.

Fascioliasis has different clinical presentations related to the hepatobiliary system; it may however be easily confused with other conditions. High index of suspicion is required to establish a correct diagnosis. Here we used imaging studies and immunological testing along with clinical presentation to achieve the diagnosis. The present report emphasizes that fascioliasis should be considered in the differential diagnosis of chronic cholecystitis, especially in endemic areas. This would help timely diagnosis of cholecystitis when facing patients with apparent abnormality.

Acknowledgements

We would like to thank Dr. Alireza Forughi for his assistance with imaging diagnosis and patient follow up.

Authors' Contributions

Study concept and design: Hadiseh Hosamirudsari; acquisition of data: Hadiseh Hosamirudsari and yousef Jalali Rudsari; analysis and interpretation of data: Hadiseh Hosamirudsari and yousef Jalali Rudsari; drafting of the manuscript: Hadiseh Hosamirudsari; critical revision of the manuscript for important intellectual content: Hadiseh Hosamirudsari; statistical analysis: Hadiseh Hosamirudsari.

References

- Adel AFM. Trematodes and the other flukes. In: Mandell GL, Bennett JE, Dolin R editors. Principles and Practice of Infectious Diseases.. Philadelphia: Elsevier Churchill Livingstone; 2004. pp. 2954-6.
- Haseeb AN, el-Shazly AM, Arafa MA, Morsy AT. A review on fascioliasis in Egypt. J Egypt Soc Parasitol. 2002;32(1):317–54.
- Ezzat RF, Karboli TA, Kasnazani KA, Hamawandi AM. Endoscopic management of biliary fascioliasis: a case report. J Med Case Rep. 2010;4:83.
- Dobrucali A, Yigitbasi R, Erzin Y, Sunamak O, Polat E, Yakar H. Fasciola hepatica infestation as a very rare cause of extrahepatic cholestasis. World J Gastroenterol. 2004;10(20):3076-7.

- Mas-Coma MS, Esteban JG, Bargues MD. Epidemiology of human fascioliasis: a review and proposed new classification. *Bull World Health Organ*. 1999;77(4):340–6.
- Rondelaud D, Hourdin P, Vignoles P, Dreyfuss G. The contamination of wild watercress with Fasciola hepatica in central France depends on the ability of several lymnaeid snails to migrate upstream towards the beds. *Parasitol Res.* 2005;95(5):305–9.
- Marcos L, Maco V, Samalvides F, Terashima A, Espinoza JR, Gotuzzo E. Risk factors for Fasciola hepatica infection in children: a case-control study. Trans R Soc Trop Med Hyg. 2006;100(2):158-66.
- 8. CDC . Epidemiology & Risk Factors. Parasites Fascioliasis (Fasciola Infection).: Centre for Disease Control and Prevention Atlanta USA: 2013.
- Pavlovic M, Dakic Z, Milosevic B, Korac M, Brmbolic B, Dzamic A. Human case of fasciolosis in Serbia treated with triclabendazole. Vojnosanit Pregl. 2014;71(2):202-6.
- Caprino P, Ferranti F, Passa G, Quintiliani A. [A rare case of obstructive jaundice and cholecystitis in hepatic fascioliasis in Italy]. Chir Ital. 2007;59(6):891-4.
- Riedtmann HJ, Obeid T, Aeberhard P, Sakmann P. [Fasciola hepatica-a unusual cause of acute cholecystitis with cholestatic jaundice]. Schweiz Med Wochenscher. 1995;125(35):1642-8.
- 12. Mas-Coma MS, Esteban JG, Bargues MD. Epidemiology of human fascioliasis: a review and proposed new classification. *Bull World Health Organ*. 1999;77(4):340–6.
- Gulsen MT, Savas MC, Koruk M, Kadayifci A, Demirci F. Fascioliasis: a report of five cases presenting with common bile duct obstruction. Neth J Med. 2006;64(1):17-9.

Int | Infect. 2015;2(2):e23108