HEAD & NECK IMAGING

Iran J Radiol. 2015 July; 12(3): e11044.

Published online 2015 July 22.

DOI: 10.5812/iranjradiol.11044

Sonographic Evaluation of Cervical Lymphadenopathy; Comparison of Metastatic and Reactive Lymph Nodes in Patients With Head and Neck Squamous Cell Carcinoma Using Gray Scale and Doppler Techniques

Mahyar Ghafoori,¹ Amin Azizian,^{1,*} Zahra Pourrajabi,² and Hamed Vaseghi³

¹Department of Radiology, Hazrat Rasoul Akram Hospital, Iran University of Medical Sciences, Tehran, Iran

²Pazrat Rasoul Akram Hospital, Iran University of Medical Sciences, Tehran, Iran ³Medical Student Research Committee (MSRC), Iran University of Medical Sciences, Tehran, Iran

*Corresponding author: Amin Azizian, Department of Radiology, Hazrat Rasoul Akram Hospital, Iran University of Medical Sciences, Tehran, Iran. Tel: +98-2166509775, E-mail: amin321az@vahoo.com

Received: March 7, 2013; Revised: April 20, 2013; Accepted: March 17, 2014

Background: Cervical lymphadenopathy could be seen in several pathologic processes. An accurate differentiation between these conditions is of utmost importance to select an appropriate therapy and assess the prognosis. Gray scale and Doppler are appropriate sonographic techniques for evaluating internal and external features of lymph nodes. Although, various criteria have been proposed to differentiate metastatic lymph nodes from benign ones, the most valuable and specific sonographic features are still under dispute. Objectives: The present study was designed to determine valuable sonographic features for differentiating metastasis from benign nodes using gray scale and Doppler sonography.

Patients and Methods: A prospective diagnostic study was performed on 63 patients with head and neck squamous cell carcinoma (SCC) treated and referred to surgery clinic of Hazrat Rasoul Akram hospital from November 2010 to June 2012 with complaint of palpable cervical lymph node. All patients' necks were scanned multidirectionally by gray-scale and Doppler techniques. After sonography, lymph nodes were biopsied and investigated to find out whether they were metastatic or reactive. Finally, demographic, sonographic and pathologic data were statistically analyzed by SPSS ver. 16 software using t-test, a nonparametric test and ROC analysis. Ninety five percent confidence interval was considered for all parameters.

Results: The study included 41 males and 22 females with a mean age of 57.56 ± 13.79 years. The number of metastatic lymph nodes was 47, while the remaining 16 were reactive. There were significant differences in length (P = 0.037), width (P = 0.001), resistance index (P < 0.001), pulsatility index (P < 0.001) and systolic velocity (P < 0.001) of metastatic and reactive lymph nodes. Cut points for resistive and pulsatility indexes and systolic velocity were calculated as 0.695, 1.35 and 16.5, respectively. The most valuable factor for defining a lymph node as metastatic was circulation pattern with accuracy, sensitivity and specificity of 94%, 85% and 93%, respectively.

Conclusion: Gray scale sonography in combination with Doppler sonography could be a trustworthy technique in differentiating metastatic lymph nodes from reactive ones. Although, circulation pattern had a higher diagnostic accuracy in the present study, combination of sonographic characteristics could be more beneficial in differentiating metastatic cervical nodes from reactive ones.

Keywords: Cervical Lymphadenopathy; Gray Scale Sonography; Doppler Sonography

1. Background

Approximately one third of body lymph nodes are placed in cervical region (1). Cervical lymphadenopathy could be seen in several pathologic processes such as lymphoma, tuberculosis and metastasis (2-4). Therefore, an accurate differentiation between these conditions is of utmost importance to select an appropriate therapy and assess the prognosis (5, 6). Five-year survival of patients with metastatic lymph node in one side of neck is 50% and presence of metastatic lymph nodes in both sides reduces the 5-year survival to 25% (7, 8).

Several imaging modalities such as computed tomography, magnetic resonance imaging and ultrasonography have been used for evaluation of cervical lymph nodes (9). Although some studies reported ultrasonography as the most sensitive technique, some others reported no statistical difference between these modalities in evaluation of cervical lymph nodes (7, 10). Moreover, ultrasonography is a fast and relatively inexpensive modality and could determine small lymph nodes (<55 mm) better than other techniques (10, 11). In addition, ultrasonography could assess both internal and external anatomy of cervical lymph nodes (11). Gray scale sonography is used for evaluation of number, size, shape and borders of lymph nodes (12-14). Pattern of intranodal vessels, blood flow velocity and vascular resistance are assessed by power Doppler sonography as well (15-18). Although, various criteria have been proposed to differentiate metastatic lymph nodes from benign ones, the most valuable and specific sonographic features are under dispute (19).

Copyright @ 2015, Tehran University of Medical Sciences and Iranian Society of Radiology. This is an open-access article distributed under the terms of the Creative Commons Attribution-NonCommercial 4.0 International License (http://creativecommons.org/licenses/by-nc/4.0/) which permits copy and redistribute the material just in noncommercial usages, provided the original work is properly cited.

2. Objectives

Because of mentioned factors, due to the importance of diagnosis of metastatic cervical lymph nodes diagnosis and appropriateness of sonography in evaluation of cervical lymph nodes, the present study was designed to determine valuable sonographic features for differentiating metastasis from benign nodes using gray scale and Doppler sonography.

3. Patients and Methods

This was a prospective diagnostic study on patients with head and neck squamous cell carcinoma (SCC) who had been treated. All patients were referred to surgery clinic of Hazrat Rasoul Akram hospital (a tertiary center) from November 2010 to June 2012 with complaint of palpable cervical lymph node.

Based on the routine diagnosis and treatment protocol of Hazrat Rasoul Akram hospital surgery clinic for patients with head and neck SCC, after confirmation of primary diagnosis by tissue examination, an individualized treatment strategy is used for each patient as follows:

1- Surgery: whenever possible, oncology surgeons aimed to use minimally invasive surgical techniques to preserve patient's function and appearance in the best way possible. 2- Radiation Therapy: in more extensive diseases, which restricted surgical excision resulting in incomplete resection or wide excisions causing severe morbidity. 3-Chemotherapy: a) Neoadjuvant chemotherapy (Chemotherapy only, given prior to radiation or surgery). Neoadjuvant (or induction) chemotherapy was given to patients before radiation or surgery. The aim was to reduce the size of tumor and decrease distant metastasis, to improve the success of additional treatments. b) Concurrent chemoradiation (chemotherapy and radiation simultaneously). This treatment is considered the standard care in the following circumstances: for localized SCCs, for patients who have had their cancer completely removed by surgery but at a high risk of recurrence of cancer, for patients with locally advanced to larynx and certain patients with cancers of the oropharynx (e.g. tonsil, tongue). 4 -Neck Dissection: Whenever possible, the involved lymph nodes were removed, sparing the sternocleidomastoid muscle, the spinal accessory nerve and the internal jugular vein.

Treated patients were informed about routine follow-up visits and warned about alarm signs which should make them seek an out of schedule visit as soon as possible. The most insisted alarm sign was palpable neck mass, which probably represents neck adenopathy or recurrent tumor. All patients with palpable neck mass diagnosed and confirmed by a surgeon, traditionally underwent surgical excisional biopsy of the largest palpated mass and the excised tissue sample was sent for pathological examination to rule out malignancy. During the study, new patients with palpable neck mass were referred for neck ultrasound examination according to Helsinki protocol and with a signed consent to delineate sonographic characteristics of the mass found.

Referred patients' necks were scanned multidirectionally by Gray-scale and duplex techniques. Investigation of all cervical lymph nodes was performed by a single trained resident of radiology (whom his experience was confirmed by professors of radiology) and reviewed by an assistant professor of radiology. Commercially available Esaote Mylabe[™] seven with a 5-MHz curved probe and a 7.5 - 10 MHz linear probe was used for evaluating the largest lymph node in patients. Sonographic evaluation was limited to the single largest palpated mass to avoid any additional confounding data and convenience of patient to avoid extra surgical biopsies. Data such as tumor length, width, appearance, circulation pattern and flow indices including resistive index (RI), pulsatility index (PI) and systolic velocity were gathered through sonographic studies. Studied variables were defined as follows; the maximal diameter was measured as the largest dimension for each node and minimal diameter was defined as the largest diameter perpendicular to the maximal diameter in the axial plane.

The shape index was calculated as the ratio of the minimal to maximal diameter. Consequently, lymph nodes with shape indexes below 0.5 were considered oval, whereas lymph nodes with shape indexes more than 0.5 were defined as round (Figures 1 and 2). The resistance index defined as a measure of pulsatile blood flow that reflects the resistance to blood flow caused by microvascular bed distal to the site of measurement.

The PI defined as the difference between the peak systolic and minimum diastolic velocities divided by the mean velocity during the cardiac cycle. The peak systolic velocity or systolic velocity defined as the maximum speed of blood flow in the arterial segment studied. The vascular pattern was defined as configuration and pattern of vascular branching of feeding arteries specified to every other organ, which include central, peripheral (Figures 2 and 3) and mixed patterns.

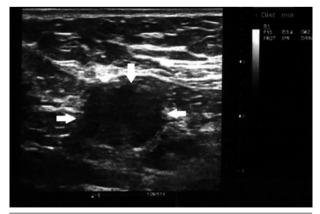

Figure 1. Round shape neck lymphadenopathy (arrows). A 70-year-old patient with treated hypopharyngeal SCC presented with submandibular neck mass, which proved to be benign reactive node in biopsy specimen, solid arrows indicate to the lymph nodes location and border to be distinguished from adjacent soft tissue

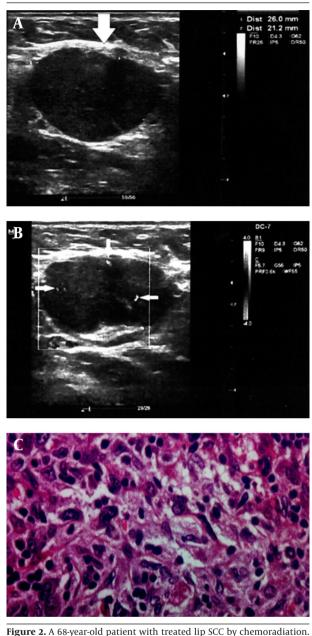

Figure 2. A 68-year-old patient with treated lip SCC by chemoradiation. Patient presented with middle neck mass, which biopsy specimen proved metastatic involvement due to SCC relapse. A and B, Round shape cervical lymphadenopathy (solid arrows) with peripheral pattern in color doppler ultrasonography (thin arrows). A, Solid arrows indicate to the lymph nodes location and border to be distinguished from adjacent soft tissue. B, Thin arrows indicate to the peripherally located vasculatures as discussed in the text as a sign of metastatic lymph nodes. C, Histopathology image (100× magnification).

The largest selected mass was easily palpated (minimum length and width of largest palpated masses were 22 mm and 11 mm); but under sonography guide, it was marked by cutaneous color marker to avoid any unwanted missing during surgical excision. Then, excisional biopsy of the marked mass was performed within seven days of sonography. All of the samples were investigated by a fourth year pathology resident and reviewed by an assistant professor of pathology to find out whether they were metastatic or reactive. Pathologists were blinded to the results of sonography.

Finally, demographic, sonographic and pathologic data were statistically analyzed by SPSS ver. 16 software (SPSS Inc., Chicago, IL, USA). T-test, Fisher exact test and Kruskal-Wallis test were used to evaluate the significance of parameters collected from the two investigated groups. A 95% confidence interval (CI) was considered for all parameters. In addition, to distinguish different characteristics of lymph nodes, receiver operating characteristic (ROC) under the curve analysis was used to calculate the area under the curve (AUC) and sensitivity and specificity using discriminate thresholds (Figure 4).

4. Results

The study included 63 patients with head and neck SCC consisted of 41 males and 22 females. Mean age of patients was 57.56 \pm 13.79 years ranging from 19 to 76 years. Mean age of patients with metastatic lymph nodes was 59.36 years and mean age of patients with reactive lymph nodes was 52.25 years. There was no significant difference in gender of metastatic and reactive lymph node groups (P = 0.075). Moreover, there was no significant difference in patients' age between two groups (P=0.721).

Most patients had hypopharyngeal SCC (22%) followed by oropharyngeal (19%) and tongue (19%) cancers (Table 1). According to pathology reports, the number of metastatic lymph nodes was 47, while the remaining 16 were reactive. Thirty-three lymph nodes were round and the others were oval. Mean minimum and maximum diameter of the lymph nodes were 21.11 mm and 34.03 mm, respectively. Circulation pattern of 41 lymph nodes was peripheral and the others had central (15 lymph nodes) or mixed (7 lymph nodes) circulation. Mean systolic velocity, RI and PI of lymph nodes were 19.51, 0.75 and 1.67, respectively. There was a significant difference in some features of lymph nodes such as length, width, RI, PI and systolic velocity between metastatic and reactive lymph nodes (Table 2). Cut-off levels for different features of lymph nodes were calculated using ROC analysis to distinguish metastatic lymph nodes from reactive types as shown in Table 3.

Mean length diameter of metastatic lymph nodes was 34.98 mm, while reactive lymph nodes had a 31.25 mm mean length diameter (P = 0.037) and mean width diameter of these two groups were 22.62 mm versus 16.63 mm, respectively (P = 0.001). The cut-off level for length or maximal diameter of lymph nodes was 33.5 mm and this level for width or minimal diameter of lymph nodes was 18.5 mm. Using these levels, the sensitivity, specificity, positive predictive value (PPV) and negative predictive value (NPV) of metastatic lymph nodes length were 59%, 68%, 84% and 36%, respectively and these measures for width of metastatic lymph nodes were 63%, 75%, 88% and 41%. The sensitivity, specificity and accuracy for oval shaped metastatic lymph nodes were 63%, 68% and 64% (Table 4).

Ghafoori M et al.

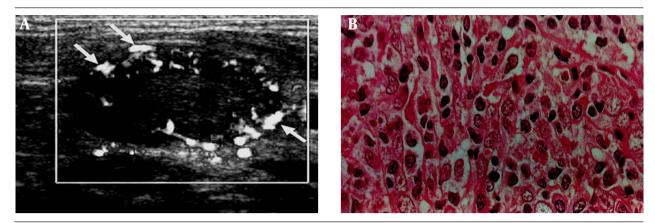

Figure 3. A 71-year-old patient with laryngeal carcinoma treated with tumor resection and received adjuvant chemotherapy. Patient presented with lower neck mass, which biopsy specimen proved metastatic involvement due to SCC relapse. A, Cervical lymphadenopathy with peripheral vascular pattern in color doppler ultrasonography (arrows), thin arrows indicate to the peripherally located vasculatures as discussed in the text as a sign of metastatic lymph nodes. B, Histopathology image (400× magnification).

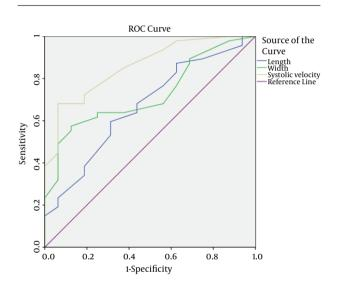

Figure 4. Receiver operating characteristic (ROC) curves for differentiating metastatic and reactive lymph nodes in neck SCC

Table 1. Frequency of Different Types of SCC in Patients			
Type of Cancer	Number (%)		
Hypopharyngeal	14 (22.2)		
Oropharyngeal	12 (19)		
Tongue	12 (19)		
Larynx	11 (17.5)		
Salivary gland	9 (14.3)		
Lip	5 (7.9)		

Table 2. Comparison of Sonographic Features Between Metastatic and Reactive Nodes ^a

	Metastasis	Reactive	P Value
Length	34.98 ± 6.39	31.25 ± 4.82	0.037
Width	22.62 ± 7.43	16.63 ± 5.11	0.001
RI	0.79 ± 0.08	0.64 ± 0.08	< 0.001
PI	1.83 ± 0.52	1.18 ± 0.38	< 0.001
Systolic velocity	21.23 ± 5.14	14.44 ± 3.20	< 0.001

^a Abbreviations: RI, resistive index; PI, pulsatility index

Mean systolic velocity, RI and PI of metastatic lymph nodes were 21.23, 0.79 and 1.83; while these measures were 14.44, 0.64 and 1.18 in reactive lymph nodes (P < 0.001) (Table 2). The cut-off level for RI, PI and systolic velocity were 0.695, 1.35 and 16.5 using ROC analysis (Table 3). The AUC for characteristics of lymph nodes were 0.668 for length (95%CI: 0.517 - 0.818, P value = 0.047), 0.723 for width (95 % CI: 0.593 - 0.854, P value = 0.008) and 0.858 for systolic velocity (95 % CI: 0.761 - 0.956, P value = < 0.001) (Figure 4). The diagnostic accuracy of these cut points is shown in Table 4.

According to the results, the most valuable feature for determining a lymph node as metastatic is circulation pattern and it has the highest accuracy (89%) among all lymph node features previously mentioned. Sensitivity, specificity, PPV and NPV of peripheral circulation pattern were 85%, 93%, 97% and 86%, respectively.

Exact regional distributions of detected lymph nodes were not specified for every patient. They were mostly distributed along the sternocleidomastoid instead of sternocleidomastoid muscles bilaterally, which corresponds to the zones II, III and IV. Zone I including submental and submandibular regions was less equally involved and there was no obvious involvement of zone V and supraclavicular nodes.

Parameters	Metastasis	Reactive	P Value
Appearance			0.05
Oval (L/W ratio < 0.5)	19	11	
Round (L/W ratio > = 0.5)	28	5	
Length			0.05
<33.5	19	11	
>=33.5	28	5	
Width			0.007
<18.5	17	12	
>=18.5	30	4	
Circulation pattern			< 0.001
Peripheral	40	1	
Mix	2	13	
Central	5	2	
น			< 0.001
>= 0.695	39	3	
< 0.695	8	13	
Ч			< 0.001
>=1.35	39	5	
<1.35	8	11	
Systolic Velocity			< 0.001
>=16.5	34	3	
<16.5	13	13	

^a Abbreviations: L/W, Length/Width; RI, resistive index; PI: pulsatility index

Table 4. Comparison of Sensitivity, Specificity, PPV, NPV and Accuracy of Sonographic Features in Differentiating Metastatic Cervical

 Lymph Nodes^a

<u> </u>					
Features	Sensitivity	Specificity	PPV	NPV	Accuracy
Appearance	63 (49 - 78)	68 (43 - 94)	85 (93 - 97)	39 (20 - 58)	64 (42 - 83)
Length	59 (45 - 74)	68 (43 - 94)	84 (71 - 97)	36 (18 - 55)	61 (45 - 83)
Width	63 (49 - 78)	75 (51 - 98)	88 (76 - 99)	41 (22 - 60)	66 (51 - 84)
Circulation pattern	85 (74 - 95)	93 (80 - 100)	97 (92 - 100)	68 (47 - 89)	94 (77 - 98)
RI (>= 0.695)	83 (71 - 94)	81 (59 - 100)	92 (84 - 100)	61 (39 - 84)	82 (62 - 97)
PI (>=1.35)	83 (71 - 94)	68 (43 - 94)	88 (78 - 98)	57 (33 - 82)	79 (52 - 93)
Systolic Velocity (>=16.5)	72 (59 - 85)	81 (59 - 100)	91 (82 - 100)	50 (29 - 70)	74 (59 - 91)

^a Abbreviations: PPV, positive predictive value; NPV, negative predictive value; RI, resistive index; PI, pulsatility index

5. Discussion

SCC tumors constitute most of head and neck malignancies, which are roughly 5% of all carcinomas (20, 21). They are common cause of neck lymph nodes swelling and differentiating involved nodes from benign ones is still a real challenge (22). The efficacy of sonography for evaluation of neck lymph nodes has been shown by numerous researchers (16, 23, 24). The role of both gray scale and color Doppler techniques for differentiating benign lymph nodes from metastatic ones by evaluating internal and external sonographic features is well established (25-28). However, no accurate criteria for differentiating metastatic lymph nodes from benign ones are yet determined (24). In the present study, gray-scale sonographic features such as minimal and maximal diameters and shape as well as color Doppler features including circulation pattern, RI, PI and systolic velocity were evaluated.

In the current study, a significant difference between vascular pattern of metastatic SCC and benign lymph nodes was found. The sensitivity of vascular pattern was 85% for differentiating metastatic SCC lymph nodes from benign ones in the present study. Most studies reported sensitivity of this feature from 78% to 96% similar to the result of this study (5, 16, 17, 29-33). The specificity of this feature in the present study was 93%, which was in concordance with the results of some other studies reporting specificity from 91% to 100% (5, 29-32). In a study on cervical lymphadenopathy in patients with oral SCC, sensitivity and specificity of circulation pattern were 91% and 92%, respectively (27). The high specificity of vascular pattern in differentiating malignant lymph nodes from benign ones is due to the low prevalence of peripheral vascularity in reactive nodes. Another study reported lower specificity as they categorized inflammatory nodes such as tuberculosis in reactive nodes group (16, 17, 33). The vascular pattern of tuberculosis simulates both benign and metastatic patterns and is peripheral in 31% of nodes (34). Five metastatic lymph nodes in the current study depicted central vascularity. This is possibly because the vascular pattern of metastatic nodes could be central in early stages in response to increased local immune reactions (32).

According to our results, RI and PI were significantly lower in reactive nodes compared to metastatic nodes. This result was in agreement with the results of some other studies (35-38). The increase in RI and PI of malignant nodes could be justified by the theory that cell production in metastatic nodes could increase the pressure on internal structures such as vessels and consequently increase their RI and PI (35). On the contrary, Adibelli et al. could not find a significant difference in RI and PI between these two groups (39). In the present study, the most suitable borderline value of RI in differentiating metastatic from reactive lymph nodes was 0.69 with sensitivity and specificity of 82% and 81%. Ying et al. also reported similar cut-points (0.7) with sensitivity of 88% and specificity of 78% (5). However, Steinkamp et al. reported 0.8 as the optimum borderline value with sensitivity of 80% and specificity of 94% (38) Moreover, cut-point of 1.35 was calculated as the optimum PI for differentiating reactive from metastatic nodes with sensitivity and specificity of 82% and 68%, respectively. Although, a similar result was reported by Ying et al. (cut-point = 1.4) with sensitivity and specificity of 82% and 92%, Steinkamp et al. mentioned 1.6 as the cut-point with sensitivity of 94% and specificity of 97%, respectively (5, 38).

According to the present study, there was no significant difference in average maximum diameters between metastatic SCC and reactive nodes. This is in concordance with the results of Takeuchi et al. study; however, some other studies reported the reverse (24). A marked difference in short diameter between the two groups was found, which was in concordance with the results of some other studies (20, 40-42). Sumi et al. investigated SCCs of head and neck and reported a significant difference in short diameter of benign and metastatic nodes (40). The cut-off level for short axis in the current study was 18.5 mm with 63% sensitivity and 75% specificity. Previous studies reported cut-off levels from 5 to 10 mm and this difference is because we evaluated only the largest palpable lymph node in every patient (12, 43-45).

According to the previous studies, nodal shape is a valuable parameter in differentiating malignant and metastatic nodes from benign ones (13, 35, 46) Malignant and metastatic nodes tend to be round, and benign nodes are mostly oval (14, 47, 48). In accordance with recent reports, a significant difference in shape was found between metastatic and reactive nodes in the present study (P = 0.023). In the current study, sensitivity and specificity of this parameter were 63% and 68%, which is different from the results of Mazaher et al. (6) (80.7% and 78.1%, respectively) and Imani Moghaddam et al. (32) (75% and 51%, respectively) studies. Various results can be due to probable differences in nodes regions as Ying et al. reported that 95% of normal submandibular and 59% of normal parotid lymph nodes could be round (5).

We did not compute intra-observer reliability in the present study and it could be considered in future studies. In conclusion, gray scale sonography in combination with Doppler sonography could be a trustworthy technique in differentiating metastatic SCC lymph nodes from reactive ones. Although, circulation pattern had a higher diagnostic accuracy in the present study, combination of sonographic characteristics could be more beneficial in differentiating metastatic SCC cervical nodes from reactive ones.

Acknowledgements

We thank pathology as well as surgery departments of Hazrat Rasoul Akram Hospital for their kind assistance.

Authors' Contribution

Study concept and design: Mahyar Ghafoori and Amin Azizian. Analysis and interpretation of data: Mahyar Ghafoori, Amin Azizian and Zahra Pourrajabi. Drafting the manuscript: Hamed Vaseghi, Mahyar Ghafoori, Amin Azizian and Zahra Pourrajabi. Critical revision of the manuscript for important intellectual content: Mahyar Ghafoori and Amin Azizian. Data Analysis: Hamed Vaseghi and Zahra Pourrajabi.

Funding/Support

This study was supported by Tehran University of Medical Sciences, Tehran, Iran.

References

- 1. Ying M, Ahuja A. Sonography of neck lymph nodes. Part I: normal lymph nodes. *Clin Radiol.* 2003;**58**(5):351–8.
- Ahuja A, Ying M, King W, Metreweli C. A practical approach to ultrasound of cervical lymph nodes. J Laryngol Otol. 1997;111(3):245–56.
- 3. DePena CA, Van Tassel P, Lee YY. Lymphoma of the head and neck. Radiol Clin North Am. 1990;28(4):723-43.
- Gupta A, Rahman K, Shahid M, Kumar A, Qaseem SM, Hassan SA, et al. Sonographic assessment of cervical lymphadenopathy: role of high-resolution and color Doppler imaging. *Head Neck*. 2011;33(3):297–302.
- Ying M, Ahuja A, Brook F. Accuracy of sonographic vascular features in differentiating different causes of cervical lymphadenopathy. Ultrasound Med Biol. 2004;30(4):441–7.
- Mazaher H, Sharifian SSH. Triplex ultrasonographic assessment of cervical lymph nodes. Acta Medica Iranica J. 2004;42(6):441-4.
- Yoon DY, Hwang HS, Chang SK, Rho YS, Ahn HY, Kim JH, et al. CT, MR, US,18F-FDG PET/CT, and their combined use for the assessment of cervical lymph node metastases in squamous cell carcinoma of the head and neck. *Eur Radiol*. 2009;19(3):634–42.
- Som PM. Detection of metastasis in cervical lymph nodes: CT and MR criteria and differential diagnosis. *AJR Am J Roentgenol.* 1992;**158**(5):961-9.
- Giron J, Chisin R, Paul JL, Senac JP, Bonafe A, Manelfe C, et al. Multimodality imaging of cervical adenopathies. *Eur J Radiol.* 1996;21(3):159–66.
- Ahuja AT, Ying M, Ho SY, Antonio G, Lee YP, King AD, et al. Ultrasound of malignant cervical lymph nodes. *Cancer Imaging*. 2008;8:48-56.
- 11. Chan JM, Shin LK, Jeffrey RB. Ultrasonography of abnormal neck lymph nodes. *Ultrasound Q.* 2007;**23**(1):47-54.
- Hajek PC, Salomonowitz E, Turk R, Tscholakoff D, Kumpan W, Czembirek H. Lymph nodes of the neck: evaluation with US. *Radiology*. 1986;158(3):739–42.
- Sakai F, Kiyono K, Sone S, Kondo Y, Oguchi M, Watanabe T, et al. Ultrasonic evaluation of cervical metastatic lymphadenopathy. J Ultrasound Med. 1988;7(6):305–10.
- Vassallo P, Edel G, Roos N, Naguib A, Peters PE. In-vitro highresolution ultrasonography of benign and malignant lymph nodes. A sonographic-pathologic correlation. *Invest Radiol.* 1993;28(8):698-705.
- Ahuja A, Ying M. An overview of neck node sonography. *Invest Ra*diol. 2002;37(6):333–42.
- Wu CH, Chang YL, Hsu WC, Ko JY, Sheen TS, Hsieh FJ. Usefulness of Doppler spectral analysis and power Doppler sonography in the differentiation of cervical lymphadenopathies. AJR Am J Roentgenol. 1998;171(2):503-9.
- Wu CH, Hsu MM, Chang YL, Hsieh FJ. Vascular pathology of malignant cervical lymphadenopathy: qualitative and quantitative assessment with power Doppler ultrasound. *Cancer*. 1998;83(6):1189–96.
- Steinkamp HJ, Mueffelmann M, Bock JC, Thiel T, Kenzel P, Felix R. Differential diagnosis of lymph node lesions: a semiquantitative approach with colour Doppler ultrasound. *Br J Radiol.* 1998;71(848):828–33.
- Yusa H, Yoshida H, Ueno E. Ultrasonographic criteria for diagnosis of cervical lymph node metastasis of squamous cell carcinoma in the oral and maxillofacial region. *J Oral Maxillofac Surg.* 1999;57(1):41–8.
- Parker SL, Tong T, Bolden S, Wingo PA. Cancer statistics, 1996. CA Cancer J Clin. 1996;46(1):5-27.
- 21. Vokes EE, Weichselbaum RR, Lippman SM, Hong WK. Head and neck cancer. N Engl J Med. 1993;**328**(3):184–94.
- 22. Saha S, Woodhouse NR, Gok G, Ramesar K, Moody A, Howlett DC. Ultrasound guided Core Biopsy, Fine Needle Aspiration Cytology and Surgical Excision Biopsy in the diagnosis of metastatic squamous cell carcinoma in the head and neck: an eleven year experience. Eur J Radiol. 2011;80(3):792–5.
- 23. Bruneton JN, Roux P, Caramella E, Demard F, Vallicioni J, Chauvel P. Ear, nose, and throat cancer: ultrasound diagnosis of metastasis to cervical lymph nodes. *Radiology*. 1984;**152**(3):771-3.

- Takeuchi Y, Suzuki H, Omura K, Shigehara T, Yamashita T, Okumura K, et al. Differential diagnosis of cervical lymph nodes in head and neck cancer by ultrasonography. *Auris Nasus Larynx.* 1999;**26**(3):331-6.
- Jank S, Robatscher P, Emshoff R, Strobl H, Gojer G, Norer B. The diagnostic value of ultrasonography to detect occult lymph node involvement at different levels in patients with squamous cell carcinoma in the maxillofacial region. Int J Oral Maxillofac Surg. 2003;32(1):39–42.
- 26. Yonetsu K, Sumi M, Izumi M, Ohki M, Eida S, Nakamura T. Contribution of doppler sonography blood flow information to the diagnosis of metastatic cervical nodes in patients with head and neck cancer: assessment in relation to anatomic levels of the neck. *AJNR Am J Neuroradiol*. 2001;**22**(1):163–9.
- 27. Sakaguchi T, Yamashita Y, Katahira K, Nishimura R, Baba Y, Arakawa A, et al. Differential diagnosis of small round cervical lymph nodes: comparison of power Doppler US with contrast-enhanced CT and pathologic results. *Radiat Med*. 2001;**19**(3):119–25.
- Dangore SB, Degwekar SS, Bhowate RR. Evaluation of the efficacy of colour Doppler ultrasound in diagnosis of cervical lymphadenopathy. *Dentomaxillofac Radiol.* 2008;37(4):205-12.
- Ariji Y, Kimura Y, Hayashi N, Onitsuka T, Yonetsu K, Hayashi K, et al. Power Doppler sonography of cervical lymph nodes in patients with head and neck cancer. *AJNR Am J Neuroradiol.* 1998;19(2):303-7.
- 30. Sato N, Kawabe R, Fujita K, Omura S. Differential diagnosis of cervical lymphadenopathy with intranodal color Doppler flow signals in patients with oral squamous cell carcinoma. *Oral Surg Oral Med Oral Pathol Oral Radiol Endod*. 1998;**86**(4):482–8.
- Tschammler A, Wirkner H, Ott G, Hahn D. Vascular patterns in reactive and malignant lymphadenopathy. *Eur Radiol.* 1996;6(4):473-80.
- 32. Imani Moghaddam M, Davachi B, Mostaan LV, Langaroodi AJ, Memar B, Azimi SA, et al. Evaluation of the sonographic features of metastatic cervical lymph nodes in patients with head and neck malignancy. J Craniofac Surg. 2011;22(6):2179–84.
- Wu CH, Shih JC, Chang YL, Lee SY, Hsieh FJ. Two-dimensional and three-dimensional power Doppler sonographic classification of vascular patterns in cervical lymphadenopathies. J Ultrasound Med. 1998;17(7):459–64.
- Ahuja A, Ying M, Yuen YH, Metreweli C. Power Doppler sonography to differentiate tuberculous cervical lymphadenopathy from nasopharyngeal carcinoma. *AJNR Am J Neuroradiol.* 2001;22(4):735–40.
- Choi MY, Lee JW, Jang KJ. Distinction between benign and malignant causes of cervical, axillary, and inguinal lymphadenopathy: value of Doppler spectral waveform analysis. *AJR Am J Roentgenol.* 1995;**165**(4):981-4.
- Na DG, Lim HK, Byun HS, Kim HD, Ko YH, Baek JH. Differential diagnosis of cervical lymphadenopathy: usefulness of color Doppler sonography. AJR Am J Roentgenol. 1997;168(5):1311–6.
- Maurer J, Willam C, Schroeder R, Hidajad N, Hell B, Bier J, et al. Evaluation of metastases and reactive lymph nodes in Doppler sonography using an ultrasound contrast enhancer. *Invest Radiol*. 1997;**32**(8):441–6.
- Steinkamp HJ, Maurer J, Cornehl M, Knobber D, Hettwer H, Felix R. Recurrent cervical lymphadenopathy: differential diagnosis with color-duplex sonography. *Eur Arch Otorhinolaryngol.* 1994;251(7):404-9.
- Adibelli ZH, Unal G, Gul E, Uslu F, Kocak U, Abali Y. Differentiation of benign and malignant cervical lymph nodes: value of B-mode and color Doppler sonography. *Eur J Radiol.* 1998;28(3):230–4.
- 40. Sumi M, Ohki M, Nakamura T. Comparison of sonography and CT for differentiating benign from malignant cervical lymph nodes in patients with squamous cell carcinoma of the head and neck. *AJR Am J Roentgenol.* 2001;**176**(4):1019–24.
- Dangore-Khasbage S, Degwekar SS, Bhowate RR, Banode PJ, Bhake A, Choudhary MS, et al. Utility of color Doppler ultrasound in evaluating the status of cervical lymph nodes in oral cancer. Oral Surg Oral Med Oral Pathol Oral Radiol Endod. 2009;108(2):255–63.
- 42. Chikui T, Yonetsu K, Nakamura T. Multivariate feature analysis of sonographic findings of metastatic cervical lymph nodes:

contribution of blood flow features revealed by power Doppler sonography for predicting metastasis. *AJNR Am J Neuroradiol.* 2000;**21**(3):561-7.

- Shozushima M, Suzuki M, Nakasima T, Yanagisawa Y, Sakamaki K, Takeda Y. Ultrasound diagnosis of lymph node metastasis in head and neck cancer. *Dentomaxillofac Radiol*. 1990;**19**(4):165–70.
- Solbiati L, Rizzatto G, Bellotti E, Montali G, Cioffi V, Croce F. Highresolution sonography of cervical lymph nodes in head and neck cancer: criteria for differentiation of reactive versus malignant nodes. *Radiology*. 1988;169(Suppl P):113.
- 45. Bruneton JN, Balu-Maestro C, Marcy PY, Melia P, Mourou MY. Very

high frequency (13 MHz) ultrasonographic examination of the normal neck: detection of normal lymph nodes and thyroid nodules. *J Ultrasound Med*. 1994;**13**(2):87–90.

- Steinkamp HJ, Cornehl M, Hosten N, Pegios W, Vogl T, Felix R. Cervical lymphadenopathy: ratio of long- to short-axis diameter as a predictor of malignancy. *Br J Radiol.* 1995;68(807):266–70.
- Vassallo P, Wernecke K, Roos N, Peters PE. Differentiation of benign from malignant superficial lymphadenopathy: the role of high-resolution US. *Radiology*. 1992;**183**(1):215–20.
- 48. Solbiati L, Cioffi V, Ballarati E. Ultrasonography of the neck. *Radiol Clin North Am.* 1992;**30**(5):941–54.