ABDOMINAL IMAGING

Iran J Radiol. 2011;8(3):167-169. DOI: 10.5812/kmp.iranjradiol.17351065.3150

Iranian Journal of RADIOLOGY www.iranjradiol.com



Giant Omental Lipoma in a Child

Vikas Chaudhary ¹*, Mahender Kaur Narula ², Rama Anand ², Isha Gupta ², Gurmeen Kaur ³, Kanika Kalra ³

ARTICLE INFO

Article type: Case Report

Article history: Received: 10 Oct 2010 Revised: 10 Jul 2011 Accepted: 13 Jul 2011

Keywords: Lipoma Omentum Mesentery Tomography, X-Ray Computed

ABSTRACT

Omental lipomas are extremely rare tumors of childhood. We report a case of solitary giant lipoma of the omentum in a child, successfully managed by complete excision, without any recurrence on follow-up study.

Copyright © 2011, Tehran University of Medical Sciences and Iranian Society of Radiology. Published by Kowsar M.P.Co. All rights reserved.

▶ Implication for health policy/practice/research/medical education:

For precise localization and characterization of omental lipomas, computed tomography should always be performed. Complete surgical excision is the treatment of choice for omental lipomas.

▶ Please cite this paper as:

Chaudhary V, Narula MK, Anand R, Gupta I, Kaur G, Kalra K. Giant Omental Lipoma in a Child. *Iran J Radiol.* 2011;8(3):167-9. DOI: 10.5812/kmp.iranjradiol.17351065.3150

1. Introduction

Omental lipomas are rare benign tumors of infants and children that can be accurately diagnosed preoperatively by ultrasound and abdominal computed tomography (CT). Complete surgical excision is the treatment of choice. We report a case of giant omental lipoma in a 2.5-year-old boy, successfully managed by complete excision without any recurrence on follow-up study.

DOI: 10.5812/kmp.iranjradiol.17351065.3150 Copyright © 2011, Tehran University of Medical Sciences and Iranian Society of

Radiology. Published by Kowsar M.P.Co. All rights reserved.

2. Case Presentation

A 2.5-year-old boy was admitted for evaluation of an abdominal mass. He was a well-developed, well-nourished boy who presented with complaints of gradual abdominal distention, intermittent abdominal pain and diarrhea of two months duration. Palpation of the abdomen revealed a large, elastic mass extending in all the quadrants. Plain X-ray of the abdomen demonstrated gross abdominal distension and centrally positioned bowel loops (Figure 1 A). Ultrasound examination of the abdomen revealed a huge, homogeneous echogenic mass occupying the whole abdomen, displacing the bowel loops and retroperitoneal structures posteriorly (Figure 1 B). The CT revealed a well-encapsulated mass of fat density (-70 to -140 HU). Few thin fibrous septations were also noted within the mass (Figures 1 C-F). However, there was no infiltration of adjacent structures by the mass lesion.

 $^{^{1}} Department \ of \ Radio diagnosis, Employees' \ State \ Insurance \ Corporation \ (ESIC) \ Model \ Hospital, Gurgaon, Haryana, India \ Model \ Hospital, Gurgaon, Gurga$

² Department of Radiodiagnosis, Lady Hardinge Medical College, New Delhi, India

 $^{^3}$ Lady Hardinge Medical College, New Delhi, India

^{*} Corresponding author: Vikas Chaudhary, Department of Radiodiagnosis, Employees' State Insurance Corporation (ESIC) Model Hospital, Gurgaon-122001, Haryana, India. Tel/Fax: +91-1242255133. E-mail: dr_vikaschaudhary@yahoo.com

Figure 1. A 2.5-Year-Old Boy Presenting With Complaints of Gradual Abdominal Distention, Intermittent Abdominal Pain and Diarrhea

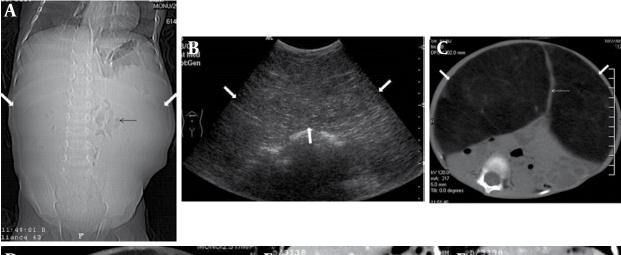

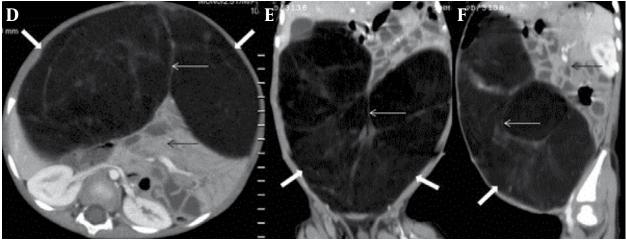

A, Scannogram of the abdomen shows gross abdominal distension (thick white arrow) and centrally positioned bowel loops (thin black arrow). B, Abdominal ultrasound in the same patient reveals a huge homogeneous echogenic mass (thick white arrow) occupying almost the entire abdomen. C, (Plain) and D, E, F(Contrast-enhanced axial/coronal/sagittal) abdominal CT images of the same patient reveal a well-marginated non-enhancing intraperitoneal encapsulated mass (thick white arrow) of fat density (-70 to -140 HU) with few fibrous septae (thin white arrow) traversing the mass. Bowel loops and retroperitoneal structures are displaced posteriorly (thin black arrow). No inflammatory reaction or infiltration of surrounding tissues is

A diagnosis of giant omental/mesenteric lipoma was made. Laboratory results were normal. At surgery, it was found to be a large, round mass, arising from the omentum with no adherence to other abdominal organs. Cut section revealed a mass of adipose tissue, which was capsulated and had a smooth glistening white surface. Histological sections showed mature fat. No recurrence was reported on follow-up after 6 months.

3. Discussion

Primary tumors of the omentum are very rare. Stout and Cassel described the first reported case of a primary omental tumor in 1942 (1).

Common presenting symptoms of a solid omental tumor include abdominal discomfort (45.5%), abdominal lump (34.9%) and abdominal distention (15.2%). Nausea and weight loss may occur occasionally. Abdominal pain is usually exacerbated in the supine position but re-

lieved in the upright position (1). The greater omentum is composed mainly of fatty tissue with blood vessels and lymphatics; therefore, a wide range of pathologies have been reported; namely, leiomyosarcoma, fibrosarcoma, hemangiopericytoma, liposarcoma, leiomyoma, lipoma, fibroma and mesothelioma. Lipomas are perhaps the rarest of all the above forms especially the giant ones, described in literature almost exclusively in the form of case reports (2).

In 1980, Giubilei *et al.* reported a solitary giant lipoma of the omentum and gastrocolic ligament in an 8-year-old boy (3). In 2005, Luo reported complete excision of a giant omental lipoma in an 11-month-old boy in China (4). In 2007, a giant omental lipoblastoma was reported in a 10-month-old girl in Spain that composed 20% of her total body weight (5). Srinivasan *et al.* reported a case of large omental and mesenteric lipoma in a 9-month-old infant in India which occupied nearly the whole of the

abdomen (6). Another case of a similar huge omental lipoma weighing 12.3 kg in a 13-year-old adolescent girl was reported by Abubakar in 2009 (7).

In conclusion, omental lipoma as other solid abdominal tumors is easily diagnosed by ultrasound (US), but for more precise localization and characterization of the lesion, CT should always be performed.

Acknowledgments

There are no acknowledgments.

Financial Disclosure

There is no financial disclosure.

Funding/Support

There was no financial support.

References

- Evans JK, Miller Q, Kline AL. Solid omental tumors. [2008 Apr 29 cited]; Available from: http://emedicine.medscape.com/ article/193622-overview.
- Barauskas V, Malcius D, Jazdauskiene V. Lipoma of the greater omentum in a child. Medicina (Kaunas). 2004;40(9):860-3.
- Giubilei D, Cicia S, Nardis P, Patane E, Villani RM. Lipoma of the omentum in a child. Radiology. 1980;137(2):357-8.
- Luo X, Gao W, Zhan J. Giant omental lipoma in children. J Pediatr Surg. 2005;40(4):734-6.
- Mendez-Gallart R, Estevez-Martinez E, Bautista-Casasnovas A, Cameselle-Teijeiro J, Varela-Cives R. Giant omental lipoblastoma in a 10-month-old infant composing 20% of total body weight. J Pediatr Surg. 2007;42(6):1149-52.
- Srinivasan KG, Gaikwad A, Ritesh K, Ushanandini KP. Giant omental and mesenteric lipoma in an infant. Afr J Paediatr Surg. 2009;6(1):68-9.
- Abubakar AM, Mayun AA, Pindiga UH, Chinda JY, Adamu SA. Giant omental lipoma in a 13-year-old adolescent girl. J Pediatr Surg. 2009;44(11):2230-2.