## **UROGENITAL IMAGING**

A.A. Ketabchi MD<sup>1</sup> Sh. Naroei MD<sup>2</sup> M. Ahmadinejad PhD<sup>3</sup>

# Hematocolpos as a Cause of Urinary Overflow Incontinence in a Young Girl: A Case Report

Urinary overflow incontinence is an unusual problem in young girls. Hereby we introduce hematocolpos as one of the rare causes of overflow incontinence in a 14-year-old girl. In this case, hematocolpos simultaneously compressed the bladder and the bladder-outlet and finally caused overflow incontinence.

Keywords: Hematocolpos, Urinary Incontinence, Imperforate Hymen

## Introduction

Overflow incontinence happens when the normal flow of urine is blocked and the bladder cannot empty completely. It is rare in young girls. Sometimes it is caused by partial obstruction due to external mass compression such as pelvic organ pathologies (e.g. large ovarian cysts) on the urethra and the bladder. An inactive bladder muscle, spinal cord injuries, nervous system disorders are additional causes of overflow incontinence.<sup>1</sup>

In this report, we introduce hematocolpos as a rare cause of overflow incontinence that has not yet been reported.

Hematocolpos due to imperforate hymen can be a rare cause of external mass compression on the lower urinary tract in teenagers. As many as 58% of patients with hematocolpos present with urinary hesitancy or dysuria and 47% manifest with acute urinary retention (AUR).<sup>2</sup> The incidence of imperforate hymen is reported differently in literatures (1%, 1.2%, and 6.7%).<sup>3,4</sup>

Ultrasonography (US) has been the investigation of choice in most cases of imperforate hymen with hematocolpos and hematometra reported in the literature,<sup>5</sup> but if MRI is available, it is a more exact imaging modality in confirming hematocolpos and also in excluding the occurrence of other abnormalities of the mullerian tract or related urological abnormalities. As many as 25%–90% of women with renal anomalies have been reported with concurrent genital anomalies.<sup>6</sup>

#### **Case Presentation**

A 14-year-old girl presented to the urology clinic with a history of frequency, dysuria and previously dribbling incontinence with mid-lower abdominal pain and constipation.

On examination, the vital signs were normal but she was in distress. Secondary sexual characteristics were well developed. Abdominal examination revealed a grossly enlarged mass up to the umbilicus.

After performing examination of the urogenital tract, there was a thin bulging

Associate Professor of Urology, Physiology Research Center, Kerman University of Medical Sciences, Kerman, Iran.
 Assistant Professor, Department of Radiology, Afzalypour Hospital, Kerman University of medical Sciences, Kerman, Iran.

3. Assistant Professor, Department of Molecular Genetics, Kerman University of Medical Sciences, Kerman, Iran.

Corresponding Author: Ali Asghar Ketabchi Address: Department of Urology, Shafa Hospital, Farabi St., Kerman, Iran. Tel: +98341-211-5780 Fax: +98341-211-5803 Email: mrketabchi@yahoo.com

Received May 28, 2008; Accepted after revision December 10, 2008.

Iran J Radiol 2009;6(2):97-99

hymen, which was totally obstructing the vagina. In bladder catheterization, there was no significant urine residue.

Pelvic and abdominal US demonstrated a dilated uterine cavity and vagina and mild bilateral hydrouretero-nephrosis. For more details, we performed MRI (Figs. 1A & B) and with the diagnosis of hematocolpos, she was admitted to the gynecologic department for treatment. At operation, hymenotomy was performed and approximately 3500 ml blood was drained. The patient was discharged home the following day and in the two-week and one-month follow up, she did not have any urinary symptoms. In abdominal US the bladder had a normal capacity without significant residue, and the uterus and the vagina were also normal.

#### Discussion

Along with more common causes of urinary incontinence in children, such as urinary infection, urogenital abnormality and neuropathic bladder-sphincter status, the rare causes such as imperforate hymen with hematocolpos should be considered. US should be performed immediately in suspected cases to confirm the diagnosis and then MRI should be requested for more details and to rule out associated urogenital anomalies. A history of lower abdominal pain, urinary symptoms and a mid-abdominal mass in a 12 to 18-year-old girl should lead any consulting physician to consider imperforate hymen with hematocolpos. Although in recent literatures urinary retention has been the most reported symptom in hematocolopos<sup>7,8</sup> and these patients often have some simultaneous congenital genito-urinary abnormalities,<sup>9</sup> our case had been referred by urinary incontinence without any concurrent congenital genito-urinary anomalies.

## References

- 1. Vigod SN, Stewart DE. Treatment patterns inCanadian women with urinary incontinence: a need to improve case identification. J Womens Health (Larchmt) 2007 Jun;16(5):707-12.
- 2. Yu TJ, Lin MC. Acute urinary retention in two patients with imperforate hymen. Scand J Urol Nephrol 1993;27:543–4.

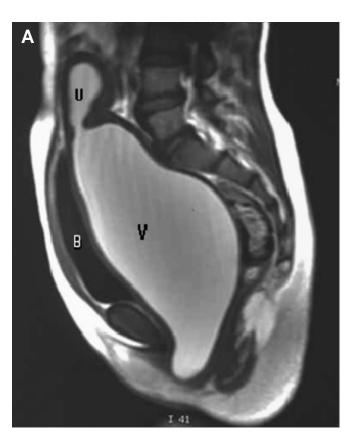

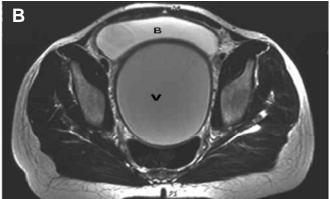

Fig. 1. 14-year-old girl with hematocolpos.
A. Sagittal pelvic T1 weighted MRI.
B. Axial pelvic T2 weighted MRI.
(V: Vagina, U: Uterus, B: Bladder).

- McCann J, Wells R, Simon M, Voris J. Genital findings in prepubertal girls selected for nonabuse: a descriptive study. Pediatrics 1990;86:428–39.
- Attaran M, Falcone T, Gidwani G. Obstructive Mullerian anomalies. In: Gidwani G, Falcone T, editors. Congenital malformation of the female genital tract: diagnosis and management. Philadelphia: Lippincott Williams & Wilkins; 1999. p. 145–6.
- 5. Little HK, Crawford DB, Meister K. Hematocolpos: diagnosis made by ultrasound. J Clin Ultrasound 1978;6:341–2.
- 6. Benitez Navio J, Casanueva Luis T, Laguna Urraca G, Gallardo Galan C, Garcia Velasco S. Right hematocolpos and hematometra with left

renal agenesis. A rare association. Apropos a case. Arch Esp Urol 1993;46:824-7.

- Chuang YC, Kan YY. A girl with episodic abdominal pain. Lancet 2007;369:1890.
- Adali E, Kurdoglu M, Yildizhan R, Kolusari A. An overlooked cause of acute urinary retention in an adolescent girl: a case report. Arch Gynecol Obstet 2009;279:701-3.
- Hollander MH, Verdonk PV, Trap K. Unilateral renal agenesis and associated Mullerian anomalies: a case report and recommendations for pre-adolescent screening. J Pediatr Adolesc Gynecol 2008;21:151-3.