VASCULAR & INTERVENTIONAL RADIOLOGY

Iran J Radiol. 2020 July; 17(3):e99198.

doi: 10.5812/iranjradiol.99198.

Published online 2020 July 18.

Research Article



Feasibility and Effectiveness of Hepatic Artery Guiding Technique in Transjugular Intrahepatic Portosystemic Shunt Procedure

Eung Tae Kim ^{1,2}, Soon-Young Song^{3,*}, Young Kwon Cho⁴ and Seong Whi Cho²

¹Department of Radiology, Hanyang University Guri Hospital, Guri-si, Gyeonggi-do, Republic of Korea ²Department of Radiology, College of Medicine, Kangwon National University, Chuncheon-si, Gangwon-do, Republic of Korea

³Department of Radiology, Hanyang University Hospital, Hanyang University College of Medicine, Seoul, Republic of Korea
⁴Department of Radiology, Kangdong Seong-Sim Hospital, College of Medicine, Hallym University, Chuncheon, South Korea

Department of Ratiology, Ranguong seong-sint Hospital, Conege of Medicine, Hanyin Oniversity, Churcheon, south Rorea

^{*} *Corresponding author*: Department of Radiology, Hanyang University Hospital, Hanyang University College of Medicine, 222-1 Wangsimni-ro, Sungdong-gu, Seoul 04763, Republic of Korea. Tel: +82-2-2290-9160, Email: songsy01@gmail.com

Received 2019 November 04; Revised 2020 March 21; Accepted 2020 June 22.

Abstract

Background: Puncture from the hepatic vein to the portal vein to create a shunt is the most challenging step in transjugular intrahepatic portosystemic shunt (TIPS) procedure

Objectives: To evaluate the feasibility and effectiveness of the hepatic artery guiding technique in TIPS procedure.

Patients and Methods: From January 2009 to December 2018, 41 patients (36 men, five women; mean age, 57.9 years; range, 33 - 77 years) who underwent TIPS were retrospectively evaluated. Total procedure times, puncture times, and total procedure radiation doses as radiation quantity (mGy) and dose area product (μ Gym2) from each procedure were compared using the Mann-Whitney U test between those in the simple blind puncture group and those who underwent hepatic artery guiding technique.

Results: Technical success was achieved in all patients. Out of 41 patients, simple blind puncture was performed in 11 patients (26.8%), and hepatic artery guiding technique was performed in 30 patients (73.2%). No complications were observed in either group. The mean puncture time among those who underwent hepatic artery guiding technique (26.67 \pm 11.46 min) was significantly shorter than the mean puncture time in the simple blind puncture group (38.50 \pm 29.69 min) (P = 0.045). There was no statistical significance in total procedure time and radiation dose (P > 0.05).

Conclusion: Hepatic artery guiding technique could increase the feasibility of portal vein puncture in TIPS without a significant increase in radiation dose.

Keywords: Hypertension, Portal, Portosystemic Shunt, Transjugular Intrahepatic, Hepatic Artery

1. Background

Transjugular intrahepatic portosystemic shunt (TIPS) has been known to be effective in treating complications of portal hypertension such as gastroesophageal variceal bleeding and refractory ascites (1-3). However, with the development of endoscopic techniques and the introduction of less invasive alternative procedures such as balloon-occluded retrograde transvenous obliterans (BRTO) and plug-assisted retrograde transvenous obliterans (PARTO), the number of cases of TIPS has decreased (4-7). Therefore, maintenance of skill is somewhat difficult (8).

Furthermore, it is agreed upon that puncture from the hepatic vein to the portal vein to create a shunt is the most challenging step in the procedure (2, 8-10). Various techniques seeking to enhance the feasibility of portal vein access have been described in the literature in the past decades. For instance, procedures such as wedge hepatic portography with CO_2 injection, intravenous ultrasound

(IVUS), direct portography via portal vein puncture and ultrasound (US), computed tomography (CT), and magnetic resonance imaging (MRI)-guided puncture have been introduced. But in many cases, some of these techniques are not available, owing to various factors as well as potential risks of complications (11, 12).

Previously, Matsui et al. introduced hepatic artery targeting wire with fluoroscopy to facilitate portal vein puncture (10). Additionally, Yamagami et al. reported that this technique exhibited a high technical success rate and a low complication rate (8). To our knowledge, however, there have been no studies comparing this hepatic artery guiding technique with the simple blind puncture technique.

2. Objectives

In this study, we evaluated the effectiveness and feasibility of the hepatic artery guiding technique in the TIPS procedure.

Copyright © 2020, Author(s). This is an open-access article distributed under the terms of the Creative Commons Attribution-NonCommercial 4.0 International License (http://creativecommons.org/licenses/by-nc/4.0/) which permits copy and redistribute the material just in noncommercial usages, provided the original work is properly cited.

3. Patients and Methods

3.1. Patients

This retrospective study was conducted in two hospitals, including one tertiary and one secondary institution. The institutional review boards of each institution approved this study, and the requirement for informed consent was waived. From January 2009 to December 2018, data from consecutive patients who underwent TIPS procedures were collected. In total, 41 patients (36 men, five women; mean age, 57.9 years; range, 33 - 77 years) underwent the TIPS procedure during the specified study period. Electronic medical records from each patient were obtained for demographic characteristics and indications of TIPS.

3.2. Procedures

All TIPS procedures were performed in routine method in the angiography suite by four trained interventional radiologists with 2 - 20 years of experience in interventional radiology. Sterile preparation of the right neck was performed, and the right internal jugular vein was punctured under ultrasound guidance. Dedicated ring transjugular intrahepatic access sets (Cook, USA, Bloomington, IN) were used in all patients to catheterize the appropriate hepatic vein. Hepatic venography was taken via a 5Fr catheter to visualize the hepatic venous anatomy. A TIPS sheath was then introduced to stabilize the needle for puncture. After puncturing from the proximal hepatic vein with a 16-gauge Colapinto needle to target the portal vein, direct portography was obtained via a 5Fr catheter at either the superior mesenteric vein or the splenic vein. Balloon dilatation for the TIPS shunt tract was performed, and the appropriate partially covered stent (Niti-S, Taewoong Medical, Gimpo, Korea) was then deployed from the portal vein to the hepatic vein nearby the inferior vena cava. Pressures at the hepatic vein, portal vein, and shunt were recorded in each procedure for a pressure gradient. In patients who had a lingering high-pressure gradient between the portal vein and the TIPS shunt, additional balloon dilatation was performed. In patients who had residual vascular flow to the varices, variceal embolization was performed.

In the hepatic artery guiding technique group, angiography was performed before puncturing the right internal jugular vein. With celiac and/or superior mesenteric angiography, indirect portography was obtained as well as hepatic artery angiography to delineate the portal vein and hepatic artery anatomy. Determination of the precise anatomy of the hepatic vein, portal vein, and hepatic artery on pre-procedural CT scans was done. The closest hepatic artery adjacent to the targeted portal vein was negotiated with a 0.035-inch guide wire or with a coaxial micro guide wire system. As in many cases, right portal vein traverse posterior-superior aspect of the right hepatic artery, so right hepatic artery was commonly negotiated with the wire. Next, a 16-gauge Colapinto needle was used to puncture in the posterior-superior direction of the targeted wire. If the puncture failed, the C-arm angle was rotated to adjust the puncture direction for the target portal venous system. After these steps, the operators proceeded with the TIPS procedure as in the previously described technique (Figure 1).

No additional means were implemented to delineate the portal vein in the simple blind puncture group. In the hepatic artery guiding technique group, different movements of the C-arm angle were attempted to aid in targeting portal vein puncture. In both technique groups, the procedures were carried out conscientiously and meticulously in order to avoid complications and decrease the radiation dose of each patient. Decision of each type of technique was decided by each operators' preference and no other techniques other than hepatic artery guiding technique was attempted in all patients.

3.3. Data Evaluation

Detailed information from the procedures was obtained via the picture archival communication system (PACS). The selected hepatic vein and punctured portal vein were recorded. Exact time of initial angiography and/or initial hepatic venography, initial portography after puncturing the portal vein, and the last portography after TIPS creation were recorded via the PACS system. In some patients who were available for the total procedural radiation dose, each individual radiation dose was recorded as the radiation quantity (mGy) and dose area product (μ Gym²). Any additional procedures following TIPS creation were recorded.

Technical success was defined as successful creation of TIPS between the hepatic vein and the intrahepatic branch of the portal vein. Total procedure time was defined as the time interval between initial hepatic venography (simple blind puncture) or initial angiography (hepatic artery guiding technique) and last portography after successful TIPS creation. Puncture time was defined as the time interval between the last hepatic venography and initial portography. Radiation dose was defined as the sum of each radiation dose through the course of the procedure. According to the quality improvement guidelines established by the Society of Interventional Radiology, a minor complication is defined as no therapy required or the administration of nominal therapy including overnight observation. A major complication is defined as major therapy required, with unplanned, increased levels of care, prolonged hospitalization, permanent adverse outcomes, or death (13).

3.4. Statistical Analysis

Comparison between the time interval of total procedure and puncture time in the simple blind puncture and

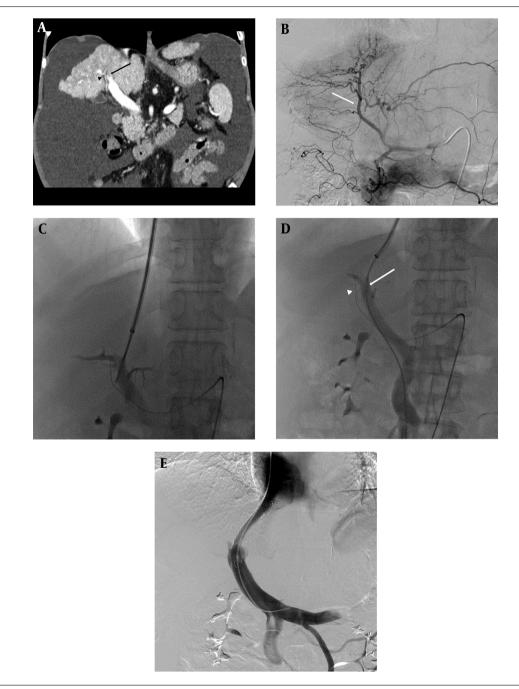

Figure 1. Hepatic artery guiding technique. A, Pre-procedural CT scan showing a large amount of ascites. The right hepatic artery (arrow head) traverses the inferior aspect of the main and right portal vein (arrow). B, Celiac angiography taken before transjugular intrahepatic portosystemic shunt (TIPS) procedure for hepatic artery guiding. Here, the right hepatic artery (arrow) was used as the reference. C, Right portal vein punctured with a 16-gauge Colapinto needle. To avoid hepatic artery injury, the puncture was attempted at the superior aspect of the wire. D, Portography obtained via a 5F catheter at the superior mesenteric vein. Here, puncture time was 9 min. The position of the wire (arrow) in the portal vein E, Final portography showing successful TIPS without complications. The pressure gradient between the portal vein and the inferior vena cava was roughly 10 mmHg.

hepatic artery guiding technique groups was performed using the Mann-Whitney U test. Comparison between radiation doses in the simple blind puncture and hepatic artery guiding technique groups was also done using the Mann-Whitney U test. Results were presented as mean \pm standard deviation. In the hepatic artery guiding tech-

nique group, mean puncture times were compared among operators using the Kruskal-Wallis test. Statistical significance was set at P < 0.05. All statistical analyses were performed using the Statistical Package for Social Science for Windows (SPSS 21.0 version; IBM Corp, Armonk, NY, USA).

4. Results

Among 41 patients, 11 patients (26.8%) underwent TIPS procedure by simple blind puncture, and 30 patients (73.2%) underwent TIPS procedure by hepatic artery guiding technique. Technical success was achieved in all patients. The most common indication for TIPS was refractory ascites (n = 23, 56.1%) followed by variceal bleeding (n = 14, 34.1%). In most of the patients, TIPS creation was performed between the right hepatic vein (n = 40, 97.6%) and the right portal vein (n = 34, 82.9%). After TIPS creation, four patients underwent additional procedures for variceal embolization (left gastric vein embolization [n = 2] and posterior gastric vein embolization [n = 1]) and portal vein thrombus aspiration (n = 1). No significant complications were observed in either group. Demographic characteristics of the patients and procedure details are listed in Table 1.

The mean total procedure time was 86.92 ± 26.55 min. Differences in procedure times between the hepatic artery guiding technique group (93.2 ± 23.94 min) and the simple blind puncture group (94.3 ± 36.32 min) were not statistically significant (P = 0.757). The mean puncture time for all patients was 27.12 ± 18.65 min. When comparing the two groups, mean puncture time was significantly shorter in the hepatic artery guiding technique group (26.67 ± 11.46 min) than in the simple blind puncture group (38.50 ± 29.69 min) (P = 0.045) (Table 2). In the hepatic artery guiding technique group (n = 30), three operators performed TIPS using this technique. Mean puncture times for the operators were 19.7 (n = 17), 32.8 (n = 5), and 24.3 (n = 8) min. There were no statistical differences in mean puncture times among the operators (P = 0.13).

The total radiation dose was available in 25 patients, including 10 from the simple blind puncture group and 15 from the hepatic artery guiding technique group (Table 2). Between the two groups, hepatic artery guiding technique group showed high radiation dose in both the radiation quantity and the dose area product. However, there was no statistical significance (P = 0.086 and P = 0.912).

5. Discussion

In the present study, a technical success rate of 100% was achieved with both the simple blind puncture and the hepatic artery guiding technique, and no complications occurred in either group. With the assistance of the hepatic artery guiding technique, the mean puncture time was

significantly shorter than the mean puncture time in the simple blind puncture group (P = 0.045). Furthermore, there were no significant differences in the total procedure time, despite the additional time required for angiography and guidewire placement. However, since this study is intended to evaluate the ease of puncture, we believe that evaluation of the puncture time itself is of importance.

The most frequently used technique to visualize the portal vein is wedge hepatic venography by CO₂ or iodinate contrast (14, 15). However, portal vein images can sometimes be quite poor due to technical and physiological factors (15). There is also the potential risk of parenchymal laceration, air locking, and air embolism (16). Intravenous ultrasound has been attempted with good results in portal venous access (12). However, IVUS is still an unfamiliar device for radiologists, and it is somewhat unavailable for use by radiologists in Korea. Although direct portal vein approach can provide good image quality of the portal venous system, it is time consuming and suffers from potential several complications (17, 18). Furthermore, these procedures also require additional time to be carried out.

Previously, Matsui et al. introduced a hepatic artery targeting wire technique, having a high technical success rate (10). As the hepatic artery traverses close to portal venous system and the right hepatic artery runs anterior to the right portal vein, keeping the guide wire in the hepatic artery and puncturing posteriorly and superiorly toward the wire in aiming at the portal vein could make the procedure easier, while avoiding damage to the hepatic artery (8, 10).

Among the three operators who performed the hepatic artery guiding technique in the present study, two had less than 5 years of experience in interventional radiology. Although there were differences in levels of experience, mean puncture times of TIPS were not significantly different. Furthermore, TIPS is currently a rarely performed procedure, with less than five procedures performed per year in participating hospitals. This suggests that portal vein access with hepatic artery guiding procedure could be successfully performed with high reproducibility despite lack of experience with the operator.

Data on radiation doses from the procedure were available in 25 patients. Although there was no statistical significance, the hepatic artery guiding technique group had a higher radiation dose than the simple blind puncture group. Compared with previous reports describing ultrasound guided portal vein puncture, the hepatic artery guiding group in our study exhibited high radiation doses ($129 \pm 117 \text{ Gycm}^2 \text{ vs. } 523.14 \pm 255.00 \text{ Gycm}^2$) (19). This is due to the fact that in the hepatic artery guiding group, more than one angiography including celiac and/or superior mesenteric artery angiography must be taken. Thus, with this technique, effort should be taken to reduce radiation dose.

	Simple blind (n = 11)	Hepatic artery guiding (n = 30)	Total
Age (years) ^a	58.4 (48 - 74)	57.8 (33 - 77)	57.9 (33 - 77)
Sex (female to male ratio)	2:9	3:27	5:36
Indication			
Refractory ascites	8	15	23
Variceal bleeding	2	12	14
Refractory hydrothorax	1	1	2
Ascites + variceal bleeding	0	2	2
Hepatic vein			
Right	11	29	40
Middle	0	1	1
Portal vein			
Right	11	23	34
Left	0	5	5
Main	0	2	2
Thrombosed portal vein	0	2	2
Additional stenting	3	2	5
Post-balloon PTA	2	8	10
Additional procedure	0	4 (3 variceal embolizations; 1 portal 4 vein thrombus aspiration)	
Complication	0	0	0

Table 1. Demographic Features and Procedure Details

Abbreviation: PTA; percutaneous transluminal angioplasty

^aData in parenthesis is range

Table 2.	Procedure	Time and	Radiation	Dosea
----------	-----------	----------	-----------	-------

	Total (range)	Simple blind puncture (range)	Hepatic artery guiding (range)	P value
Total procedure time (minutes)	$86.92 \pm 26.55 (38 145)$	94.3 ± 36.32 (51-145)	93.2 ± 23.94 (53 - 130)	0.757
Puncture time (minutes)	27.12 ± 18.65 (1 - 117)	38.50 ± 29.69 (8 - 117)	26.67 ± 11.46 (9 - 50)	0.045
Radiation quantity ^b (mGy)	2273.26 ± 1444.92 (227 - 5450)	2384.20 ± 1755.56 (227 - 5450)	$2199.30 \pm 1258.24 (617 4693)$	0.912
Dose area product ^b (μ Gym ²)	44783.68 ± 25418.00 (5034 - 104150)	33487.60 ± 21795.65 (5034 - 73212)	52314.40 ± 25500.22 (20017 - 104150)	0.086

^aValues are expressed as mean \pm SD (range).

^bRadiation dose – available in 25 patients (simple blind puncture group: n = 10, hepatic artery guiding technique: n = 15).

There were several limitations in this study. First, as this study was designed in retrospective manner and is subject to selection bias. All accurate procedure times were difficult to obtain, and information on fluoroscopic times or radiation doses were not required in some patients. Also there may have outcome measurement error to occur. Thus, further study with randomized clinical trial is needed. Second, there may be limitations in confirming statistical significance due to the small number of patients used. Third, for an accurate evaluation of the technical feasibility, the present procedure should be compared to the various other portal vein puncture techniques. However, TIPS procedure is rarely performed in our institutes, and all operators performed simple puncture or hepatic artery guide puncture techniques. And last, decision of each technique was by operators' preference which affect selection bias.

In conclusion, hepatic artery guiding technique could increase the feasibility of portal vein puncture in TIPS without a significant increase in radiation dose.

Footnotes

Authors' Contributions: Study concept and design: Soon-Young Song and Eung Tae Kim; acquisition of data:

Eung Tae Kim; analysis and interpretation of data: Eung Tae Kim; drafting of the manuscript: Soon-Young Song and Eung Tae Kim; critical revision of the manuscript for important intellectual content: Soon-Young Song and Young Kwon Cho; statistical analysis: Eung Tae Kim; administrative, technical, and material support: Eung Tae Kim and Seong Whi Cho; study supervision: Soon-Young Song

Conflict of Interests: The authors declare that they have no conflict of interests.

Ethical Approval: This retrospective study was proceeded with collected data of previous procedure. Ethical approval was not necessary due to the nature of the study.

Funding/Support: This study was not supported by any funding.

Informed Consent: This study has obtained IRB approval and the need for informed consent was waived.

References

- Richter GM, Noeldge G, Palmaz JC, Roessle M, Slegerstetter V, Franke M, et al. Transjugular intrahepatic portacaval stent shunt: preliminary clinical results. *Radiology*. 1990;**174**(3):1027–30.
- 2. Rössle M, Siegerstetter V, Huber M, Ochs A. The first decade of the transjugular intrahepatic portosystemic shunt (TIPS): state of the art. *Liver*. 1998;**18**(2):73-89.
- Owen AR, Stanley AJ, Vijayananthan A, Moss JG. The transjugular intrahepatic portosystemic shunt (TIPS). *Clin Radiol.* 2009;64(7):664–74.
- Garcia-Tsao G, Bosch J. Management of varices and variceal hemorrhage in cirrhosis. N Engl J Med. 2010;362(9):823–32.
- Gimm G, Chang Y, Kim H, Shin A, Cho EJ, Lee J, et al. Balloon-occluded retrograde transvenous obliteration versus transjugular intrahepatic portosystemic shunt for the management of gastric variceal bleeding. *Gut and liver*. 2018;12(6):704.
- Gwon DI, Kim YH, Ko G, Kim JW, Ko HK, Kim JH, et al. Vascular Plug-Assisted Retrograde Transvenous Obliteration for the Treatment of Gastric Varices and Hepatic Encephalopathy: A Prospective Multicenter Study. J Vasc Interv Radiol. 2015;26(11):1589–95.
- 7. Merli M, Salerno F, Riggio O, de Franchis R, Fiaccadori F, Meddi P, et al. Transjugular intrahepatic portosystemic shunt versus endoscopic

sclerotherapy for the prevention of variceal bleeding in cirrhosis: a randomized multicenter trial. *Hepatology*. 1998;**27**(1):48–53.

- Yamagami T, Tanaka O, Yoshimatsu R, Miura H, Suzuki T, Hirota T, et al. Hepatic artery-targeting guidewire technique during transjugular intrahepatic portosystemic shunt. *BrJ Radiol.* 2011;84(1000):315–8.
- Rösch J, Uchida BT, Barton RE, Keller FS. Coaxial catheter-needle system for transjugular portal vein entrance. J Vasc Interv Radiol. 1993;4(1):145–7.
- 10. Matsui O, Kadoya M, Yoshikawa J, Gabata T, Miyayama S, Takashima T. A new coaxial needle system, hepatic artery targeting wire, and biplane fluoroscopy to increase safety and efficacy of TIPS. *Cardiovasc Intervent Radiol.* 1994;**17**(6):343–6.
- Darcy M. Transjugular intrahepatic portosystemic shunt: techniques for portal localization. *Tech Vasc Interv Radiol*. 2000;3(3):147–57.
- 12. Farsad K, Kaufman JA. Novel image guidance techniques for portal vein targeting during transjugular intrahepatic portosystemic shunt creation. *Tech Vasc Interv Radiol.* 2016;**19**(1):10–20.
- Dariushnia SR, Haskal ZJ, Midia M, Martin LG, Walker TG, Kalva SP, et al. Quality improvement guidelines for transjugular intrahepatic portosystemic shunts. J Vasc Interv Radiol. 2016;27(1):1–7.
- Sheppard DG, Moss J, Miller M. Imaging of the portal vein during transjugular intrahepatic portosystemic shunt procedures: a comparison of carbon dioxide and iodinated contrast. *Clin Radiol.* 1998;53(6):448–50.
- Krajina A, Lojik M, Chovanec V, Raupach J, Hulek P. Wedged hepatic venography for targeting the portal vein during TIPS: comparison of carbon dioxide and iodinated contrast agents. *Cardiovasc Intervent Radiol.* 2002;25(3):171-5.
- Boyd-Kranis R, Sullivan KL, Eschelman DJ, Bonn J, Gardiner GA. Accuracy and safety of carbon dioxide inferior vena cavography. J Vasc Interv Radiol. 1999;10(9):1183–9.
- 17. Teitelbaum GP, Van Allan RJ, Reed RA, Hanks S, Katz MD. Portal venous branch targeting with a platinum-tipped wire to facilitate transjugular intrahepatic portosystemic shunt (TIPS) procedures. *Cardiovasc Intervent Radiol.* 1993;**16**(3):198–200.
- Chin MS, Stavas JM, Burke CT, Dixon RG, Mauro MA. Direct puncture of the recanalized paraumbilical vein for portal vein targeting during transjugular intrahepatic portosystemic shunt procedures: assessment of technical success and safety. J Vasc Interv Radiol. 2010;21(5):671–6.
- 19. Miraglia R, Maruzzelli L, Cortis K, D'Amico M, Floridia G, Gallo G, et al. Radiation exposure in transjugular intrahepatic portosystemic shunt creation. *Cardiovasc Intervent Radiol*. 2016;**39**(2):210–7.