






Can Highly Specific Ultrasound Criteria Obviate the Need for Sentinel Lymph Node Biopsy in Breast Cancer Patients with Axillary Lymph Node Metastasis

Hajar Heidarzadeh¹, Niloufar Nazeri ¹, Mohammad Naser Forghani¹, Elham Bakhtiari ¹, Seyed Ali Alamdaran ^{1,*}

¹ Mashhad University of Medical Sciences, Mashhad, Iran

*Corresponding author: Mashhad University of Medical Sciences, Mashhad, Iran. Email: alamdarana@mums.ac.ir

Received 2023 July 29; Revised 2024 May 29; Accepted 2024 June 1.

Abstract

Background: Sentinel lymph node biopsy (SLNB) is primarily performed to detect axillary lymph node involvement and determine the need for surgical axillary lymph node dissection (ALND). However, the procedure is expensive and necessitates the use of radio-labelled colloids that are not readily available to a large number of patients. It also carries the risk of producing occasional false negative results.

Objectives: This study aimed to define highly specific ultrasound parameters to ascertain axillary lymph node involvement as an alternative or complementary method to SLNB in selected patients who require ALND.

Patients and Methods: In this prospective cross-sectional study, 256 patients with confirmed breast cancer and normal axillary clinical examination were selected through non-probability purposive sampling. The selected patients were referred to Omid Hospital, a tertiary educational oncology center in Mashhad, Iran, from 2018 to 2022. This study identified highly specific cut-off points for ultrasound parameters to determine lymph node involvement in comparison with the histological diagnosis post-SLNB or ALND. Measurements were taken of the tumor size, the cortical thickness of the axillary lymph node, the short axis diameter of the node, and the count of lymph nodes with a cortical thickness of ≥ 3 mm. Patients without visible lymph nodes in axillary ultrasound and those with a history of neo-adjuvant treatments were excluded from the study.

Results: Among 256 patients with a mean age of 46.41 ± 10.77 years, 202 (87.9%) had histologically confirmed metastatic adenopathy. The ultrasound cut-off values identified to define metastasis with high certainty were as follows: A tumor size > 50.5 mm (with 97% specificity), a difference in cortical thickness of ≥ 4.5 mm (with 100% specificity), a short axis diameter of the node > 12 mm (with 95% specificity), more than three lymph nodes with a cortical thickness of ≥ 3 mm (with 94.3% specificity), and a cortical thickness of ≥ 6 mm (with 95% specificity).

Conclusions: Highly specific ultrasound findings can diagnose lymph node metastasis with a high degree of certainty. Patients exhibiting these abnormal findings should be managed with caution, even in cases where SLNB results are negative. Under certain conditions, these patients may be directly referred for ALND.

Keywords: Breast Cancer, Lymph Node, Lymphadenopathy, Ultrasound, Metastasis

1. Background

Over the past few decades, there have been substantial advancements in the screening, diagnosis, and treatment of breast cancer. Despite these improvements, approximately 12% of women diagnosed with this disease still develop metastases. This development can significantly impact breast cancer mortality rates, as the axillary lymph nodes are the

primary pathway for the systemic spread of cancer cells. In recent years, axillary staging via sentinel lymph node biopsy (SLNB) has emerged as the preferred method for early nodal staging of breast cancer (1). However, the findings from extensive randomized trials have shown that in addition to its high cost and invasive nature which can lead to several complications, SLNB has a false negative rate of approximately 12%, particularly in nodes that are completely infiltrated (2). While numerous

studies have highlighted the potential of ultrasound in reducing the high rate of false negative results (3), there are currently no established ultrasound criteria for this purpose (3).

Moreover, the recently conducted sentinel node versus observation after axillary ultrasound (SOUND) trial, along with the earlier Z0011 clinical trial, showed no improvement in survival rates or long-term outcomes for certain patients with early-stage breast cancer who underwent axillary lymph node dissection (ALND). Some research even proposed the idea of marking metastatic nodes with clips and reassessing the axilla by excising these nodes following neoadjuvant treatment (4). As the findings from these trials are incorporated into clinical practice, the significance of residual axillary disease and the role of imaging in the preoperative staging of the axilla continue to evolve.

Ultrasound has become the most prevalent method for evaluating the axilla in patients with breast cancer due to its cost-effectiveness and non-invasive nature. It identifies lymph node involvement by assessing specific parameters, such as the absence of hilum or the presence of focal or diffuse cortical thickening. Other proposed ultrasound criteria include the long-axis and short-axis diameters of the lymph node, the size of the primary tumor, the number of visible lymph nodes, and the presence of focal or diffuse cortical changes (2, 5-7), (8-11).

The majority of research to date has primarily concentrated on the sensitivity of ultrasound findings, establishing criteria to rule out clinically significant axillary lymph node involvement. However, the use of ultrasound parameters to pinpoint patients who might not need ALND has proven to be challenging. Despite their sensitivity, these ultrasound parameters have not supplanted SLNB or fine needle biopsy (FNB). As of now, there are still no standard ultrasound criteria in place for this purpose (3). In this study, we sought to approach the issue from a different perspective. Our goal was to confirm the presence of metastatic adenopathy using sonographic parameters. As such, we opted for cut-off values that exhibit high specificity and focused solely on the lymph nodes that appeared most abnormal. Our hypothesis was that the application of ultrasound criteria with high specificity could provide clinicians with assurance of lymph node metastasis. This could be particularly useful in special cases where SLNB results are falsely negative. Furthermore, these criteria could help identify patients who could be potentially excluded from a treatment course directed by the Z0011 trial. In certain patients, this could even eliminate the need for further investigations, including SLNB. The use of highly

specific cutoff values could indeed prove beneficial for future research, particularly when devising targeted treatment strategies for axillary metastasis.

2. Objectives

This study aimed to define highly specific ultrasound parameters to ascertain axillary lymph node involvement in selected patients who need ALND.

3. Patients and Methods

3.1. Study Setting and Population

In this prospective cross-sectional study, patients admitted to Omid Hospital in Mashhad, Iran from 2018 to 2022 were included through non-probability purposive sampling. These patients had a confirmed diagnosis of breast cancer, as verified by an oncologist, and a normal clinical examination of the axilla. Generally, Omid Hospital is a tertiary educational oncology center in the northeast of Iran and a referral center with various patients from nearby cities and provinces. Meanwhile, patients undergoing neoadjuvant treatments and those with no visible lymph nodes in axillary ultrasound examinations were excluded.

3.2. Sample Size

The sample size (250 patients) was determined based on the area under the curve (AUC) for cortical thickness in patients with metastatic breast cancer, according to a study by Farrokh et al. (12). The study was designed with an alpha level of 0.05 and a power of 90%, taking into account a potential dropout rate of 10%.

3.3. Data Collection

Data were gathered using a checklist including demographic characteristics and ultrasound findings. All participants underwent B-mode ultrasound examination of the breast and axilla by a single experienced radiologist with 15 years of experience in the field of breast imaging after collection of demographic data. Both breasts and axilla were scanned bilaterally using a high-resolution ultrasound scanner (12-MHz linear-array transducer, Samsung WS80, Korea, class C Esaote, Italy) under the same standard setting. The radiologist performing the ultrasound examinations was blinded to the patients' demographic, clinical, and histological information. The intra-rater agreement for ultrasound examinations was calculated

in 10 patients. The interclass correlation coefficient (ICC) was measured to be 0.9.

For the axillary evaluation, patients were placed in a supine oblique position, with their arms abducted and externally rotated above their heads. Both axillary regions were examined in longitudinal and transverse planes. The lymph node with the most atypical cortex, appearing most suspicious, was selected. If all lymph nodes appeared normal, the most prominent ipsilateral lymph node in the lower axilla was chosen for further evaluation. Additionally, the most prominent normal-appearing lymph node on the contralateral side was assessed.

In order to identify the optimal cut-off points for ultrasound parameters in detecting lymph node involvement, several measurements were taken, including the tumor size (greatest diameter), the cortical thickness of the axillary lymph node, the short axis diameter of the node, and the number of lymph nodes with a cortical thickness of ≥ 3 mm. These measurements were then compared with the histological diagnosis following SLNB or ALND. After SLNB and subsequent ALND if necessary, the patients' primary tumor histology, lymphovascular invasion, number of dissected lymph nodes, and number of involved lymph nodes were recorded. Lymph node involvement was defined by the presence of micro (< 2 mm) or macro (> 2 mm) metastasis in histology.

3.4. Ethical Considerations

Informed consent was obtained from all patients before participating in this study. The Research Ethics Committee of Mashhad University of Medical Sciences approved the present study under the code of [IR.MUMS.MEDICAL.REC.1399.532](#).

3.5. Statistical Analysis

Data were analyzed using IBM SPSS version 25 (IBM SPSS statistics for Windows, version 25.0. Armonk, NY: IBM Corp). All characteristics of the patients were described as mean \pm standard deviation (SD), median, and interquartile range (IQR) or frequency. Normal distribution of data was verified using Kolmogorov-Smirnov test. The relationship between qualitative variables was evaluated using chi-square test or Fisher's exact test. The optimal cut-off values for ultrasound criteria were determined using a receiver operating characteristic (ROC) curve analysis, AUC, and the Youden Index. For all statistical analyses, a P-value of less than 0.05 was considered statistically significant. The AUC values of 0.9 to 1 indicated a high diagnostic accuracy,

values of 0.8 to 0.9 represented a very good diagnostic power, values of 0.7 to 0.8 indicated a good diagnostic power, and values of 0.7 to 0.6 represented an adequate diagnostic power. A P-value < 0.05 was considered statistically significant.

4. Results

A total of 256 women, with an average age of 46.41 ± 10.77 years, participated in this study. The AUC and optimal cut-off values for each of the ultrasound parameters measured are presented in [Figure 1](#) and [Table 1](#). The average of the maximum tumor diameters among the patients was found to be 29.1 mm. [Table 2](#) represents the T staging, number of lymph nodes, and age range of the participants.

According to the ROC curves, tumor diameters above 50.5 mm could detect lymph node involvement with 97% specificity and 91% sensitivity. A cut-off point of 12 mm for the short axis diameter (SAD) of the lymph node on ultrasound was associated with 95% specificity. A cortical thickness above 6 mm could detect lymph node involvement with 95% specificity and 56% sensitivity. Likewise, a difference of > 4.5 mm between the cortical thickness of the suspicious lymph node and that of the contralateral normal lymph node had 100% specificity for diagnosing lymph node involvement.

Based on the findings, having more than three detectable lymph nodes with a cortical thickness of ≥ 3 mm showed 94.3% specificity for diagnosing axillary lymph node involvement. Among our patients, 49 (20.5%) exhibited lymphadenopathy with a cortical thickness of ≥ 3 mm in ≥ 3 lymph nodes. According to these criteria, 129 (56%) patients had metastatic lymphadenopathy with a sensitivity of 64.6% and a specificity of 91.4% and did not benefit from SLNB. [Figures 2-4](#) demonstrate several ultrasound features of metastatic axillary lymph nodes and primary tumors.

5. Discussion

Traditionally, ALND has been utilized as a method to evaluate axillary lymph nodes. While the primary aim of this procedure is to decrease the risk of axillary recurrence ([12](#), [13](#)), it is associated with significant morbidity and does not provide therapeutic benefits for all patients. According to recent studies, following the publication of clinical trials, including Z0011, many surgeons have begun to reconsider the use of ALND in certain patients with metastatic axillary adenopathy ([14](#)). Although intraoperative SLNB has widely replaced ALND as a primary diagnostic modality in many centers ([5](#), [15](#)), it has certain drawbacks, including a high cost,

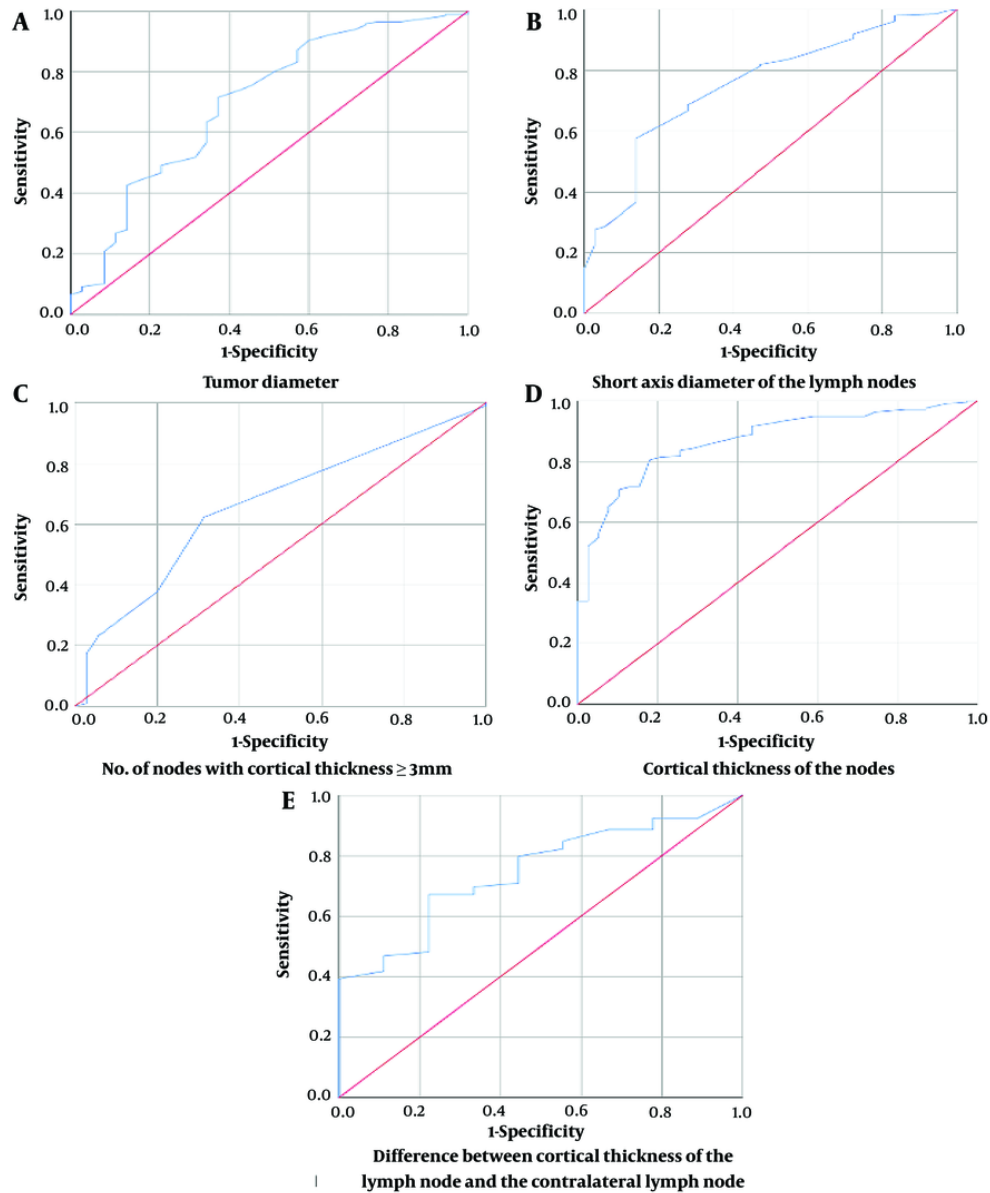

Figure 1. Receiver operating characteristic (ROC) curves for the measured ultrasound parameters

invasiveness, limited accessibility to radio-labelled colloids in some countries, and a 12% false negative rate in completely infiltrated nodes that do not take up the sulfur colloid (16, 17). While procedures, such as core needle biopsy and fine needle aspiration (FNA) are effective methods to decrease the number of SLNBs, they are still invasive in nature. There is also a risk that these procedures could potentially damage the afferent

lymphatic vessels, which could subsequently result in a decreased detection rate by SLNB (2).

Ultrasound examination is a prevalent initial assessment method for patients with breast cancer. It is a cost-effective and reliable technique for determining the disease stage. As suggested by Alvarez et al., using morphological criteria, ultrasound can accurately predict lymph node involvement in breast cancer. This

Table 1. Results of Receiver Operating Characteristic (ROC) Analysis to Estimate the Area Under the Curve

Parameter	AUC (95% CI)	P-Value	Cut-off Point	Sensitivity (%)	Specificity (%)	PPV (%)	NPV (%)	Accuracy (%)
Tumor diameter (mm)	0.700 (0.599 - 0.801)	< 0.01	50.5	91	97	90	97.38	95.62
Number of nodes with cortical thickness ≥ 3 mm	0.660 (0.568 - 0.752)	< 0.01	3.5	23.2	94.3	53.06	80.33	77.58
Short axis diameter of lymph node (mm)	0.756 (0.675 - 0.836)	< 0.01	12.2	28.6	94.4	58.7	81.38	78.78
Cortical thickness of lymph node (mm)	0.869 (0.817 - 0.922)	< 0.01	6.05	56	95	77.10	87.92	85.95
Difference in cortical thickness with contralateral node (mm)	0.745 (0.605 - 0.884)	< 0.01	4.6	40	100.0	100	84.80	86.2

Abbreviations: ROC, receiver operating characteristic; AUC, area under the curve; CI, confidence interval; PPV, positive predictive value; NPV, negative predictive value; mm, millimeters.

Table 2. Patients' age Groups, Tumor Size, and Number of Involved Lymph Nodes

Age Range (y)	No. (%)
≤ 40	76 (29.6)
40 - 60	147 (57.4)
60 <	33 (12.8)
Tumor Size	
T1 (0 - 2 centimeters)	75 (29.2)
T2 (2 - 5 centimeters)	154 (60.1)
T3 (> 5 centimeters)	27 (10.5)
Number of lymph nodes	
< 3	164 (64)
≥ 3	92 (35.9)

allows patients with positive ultrasound results to be directly referred for ALND (5). While some studies have highlighted the significance of false negative results in preoperative ultrasound, there is evidence suggesting that an advanced nodal stage is linked with lower false negative rates (18).

While axillary dissection remains the standard care and is unavoidable for many patients (19), it is important to consider the clinical implications of emerging evidence. This includes findings from the SOUND clinical trial and the Z0011 trial, which suggest that ALND may not be routinely necessary for all patients with positive sentinel lymph nodes. In other words, the presence of any small cancerous deposit in the axilla does not automatically necessitate ALND in all patients. In the present study, we examined different ultrasound parameters to determine the cut-off values with high specificity by which we can diagnose severe lymph node involvement with high certainty. These parameters could potentially eliminate the need for SLNB, aiding clinicians in treating these patients with caution in their future management, even in cases of

negative SLNB results. Furthermore, these parameters could assist surgeons in identifying patients who may not benefit from a treatment course directed by the Z0011 trial.

The first important feature evaluated in our study for predicting axillary lymph node involvement in breast cancer was the size of the primary tumor (20). Previously, Mainiero et al. evaluated lymph node appearance and FNA results in 224 patients with breast cancer and revealed that ultrasound-guided FNA of lymph nodes was most useful when the tumor size was > 2 cm (21). Similarly, in a study on 3,115 patients with breast cancer, those with a tumor size > 2 cm were more likely to have sentinel lymph node involvement (22). We found that a tumor size > 50.5 mm had a 97% specificity for predicting lymph node metastasis, with an accuracy of 95.62% and a negative predictive value (NPV) of 97.38%. These results align closely with the tumor size used in the staging of breast cancer, where a tumor size > 5 cm is considered stage T3 (23).

While the literature indicates that a lymph node with a short axis diameter (SAD) of ≥ 10 mm is considered

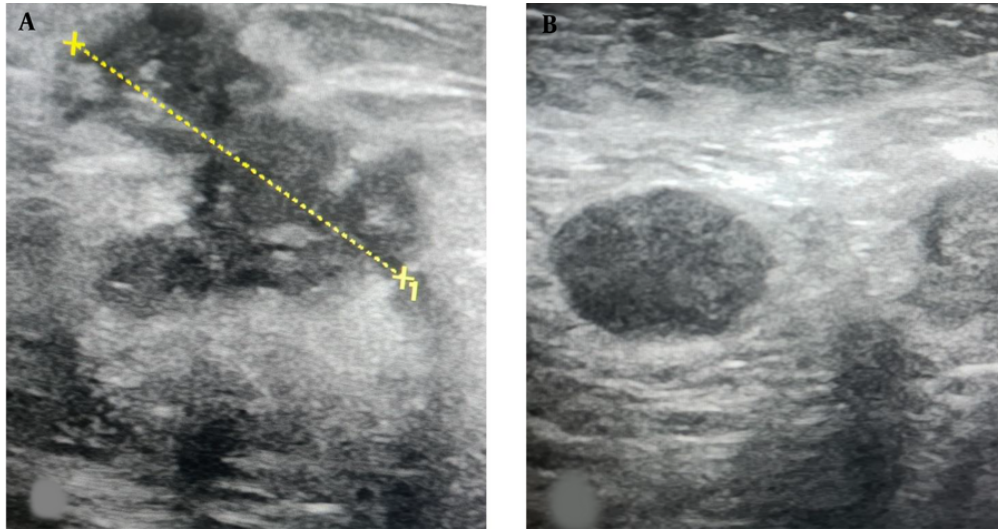

Figure 2. (a), ultrasound image of the upper outer left breast in a 44-year-old female shows a 5.2 cm irregular hypoechoic mass (calipers) which was an invasive ductal carcinoma at biopsy; (b), US image of the left axilla shows a suspicious lymph node with complete loss of the fatty hilum. Sentinel lymph node biopsy (SLNB) confirmed the presence of metastatic disease and axillary lymph node dissection (ALND) was performed at the time of mastectomy.

abnormal, numerous studies have demonstrated that benign and malignant nodes can have similar mean diameters. Therefore, size alone may not be a reliable indicator of metastasis (24, 25). One systematic review reported a sensitivity of 49 - 87% and a specificity of 55 - 97% for ultrasound examination in detecting lymph node metastasis based solely on size (5). Meanwhile, by using morphological criteria, the sensitivity was measured to be 26 - 76%, and the specificity was 88 - 98% (26). Using a short axis diameter of 12.7 mm, we could predict metastatic involvement with 97.2% specificity, 80.81% accuracy, and 81.70% NPV. However, some studies suggest that size cannot be a reliable parameter, as reactive lymph nodes may be larger than metastatic ones. Therefore, measuring the size alone is not recommended for diagnosing a metastatic disease (27).

As metastatic cells represent a centrifugal pattern of implantation in lymph nodes, cortical changes may be more important than other ultrasound indices (6, 9). It has been shown that a cortical thickness of > 3 mm is the most useful indicator of malignancy in clinical practice (21). However, defining a cut-off point for cortical thickness mainly depends on the purpose of the ultrasound examination (11). Our study identified a cortical thickness of 6 mm as the optimal cut-off point, with a sensitivity of 56% and a specificity of 95%. This suggests that setting a 6 mm threshold for lymph node cortical thickness significantly reduces the false positive

results. Furthermore, patients exhibiting this abnormal ultrasound finding may not derive substantial benefit from SLNB or FNA. Our findings align closely with those of a systematic review by Alvarez et al., which reported that ultrasonography alone could detect approximately half of the axillary metastases with a specificity of 96.5%. While this study also applied morphological criteria, it was evident that lymph nodes with thicker cortices represented more significant morphological changes. Consequently, the authors suggested that patients with these characteristics could be directed towards axillary dissection (5).

Similarly, Farrokh et al. showed that a cortical thickness of > 5 mm was the best cut-off point, with 80% sensitivity and 94 - 100% specificity (12). A retrospective study conducted in 2022 assessed 336 breast cancer patients and showed that cortical parameters, including a cortical thickness of > 3 mm on ultrasound, yielded sensitivity, specificity, positive predictive value (PPV), NPV, and accuracy of 83%, 62%, 59.2%, 54.8%, and 79.1%, respectively, for detecting lymph node metastases. The authors used a smaller cut-off value compared to our study, which accounts for the higher sensitivity. Interestingly, their findings suggested that the performance of MRI was only marginally superior to axillary ultrasound (28).

Our study determined that the optimal cut-off point for cortical thickness difference, when compared with

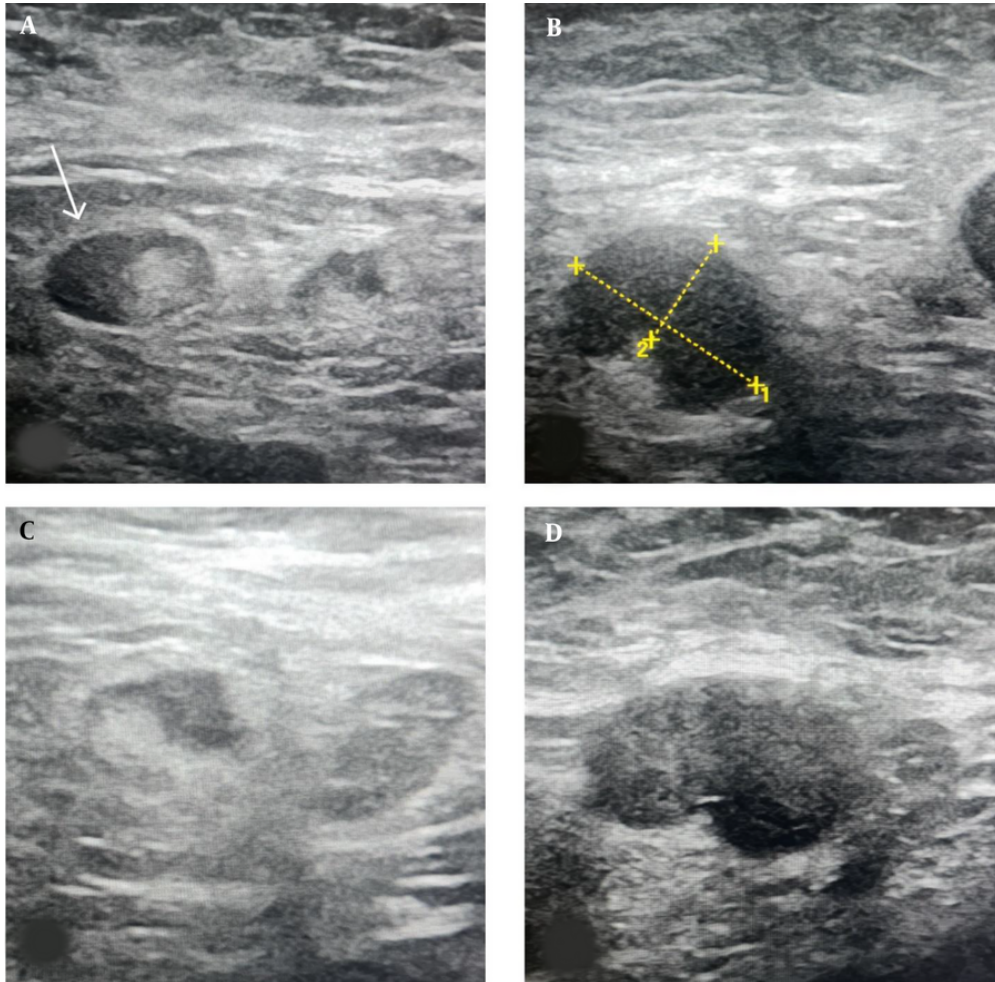

Figure 3. Ultrasound Features of metastatic axillary lymph nodes: (a), US image shows a metastatic axillary node with a focally eccentric thickened cortex (arrow); (b), US image shows a 16 mm metastatic axillary node with an abnormal round shape, partial loss of the fatty hilum, and a 9 mm thickened cortex (calipers); (c), US image shows another infiltrated lymph node with an abnormal focal bulge in the cortex; (d), another biopsy-proven metastatic lymph node in a 63-year-old female patient with invasive ductal carcinoma (IDC). Ultrasound image shows an oval-shaped, marked hypoechoic and enlarged lymph node with absent fatty hilum.

contralateral normal nodes, was 4.6 mm. This value, which demonstrated 100% specificity, suggests that a cortical thickness difference of > 4.5 mm can definitively indicate the involvement of ipsilateral axillary nodes. Additionally, the detection of ≥ 3 axillary lymph nodes with a cortical thickness ≥ 3 mm could diagnose involvement with a specificity of 94.3% and an NPV of 85.6%. These findings are consistent with the pathological nodal (pN) staging of breast cancer according to the National Comprehensive Cancer Network (NCCN) guidelines, where the presence of metastasis in 1 - 3 axillary lymph nodes is considered pN1, and metastasis in 4 - 9 axillary lymph nodes is

considered pN2 (23). In line with these results, a decrease in the rate of false negative results has been observed in breast cancer patients with ≥ 3 sentinel nodes excised (17). In addition, Imai et al., in a retrospective study of 470 patients with breast cancer, observed that those with three lymph nodes with SAD > 10 mm had metastatic involvement (8).

In summary, three ultrasound findings can detect metastasis to axillary lymph nodes with a specificity of $> 95\%$. These include axillary lymphadenopathy with a cortical thickness exceeding 6 mm, a difference > 4.5 mm between the cortical thickness of the suspected lymph node and the contralateral lymph node, and/or

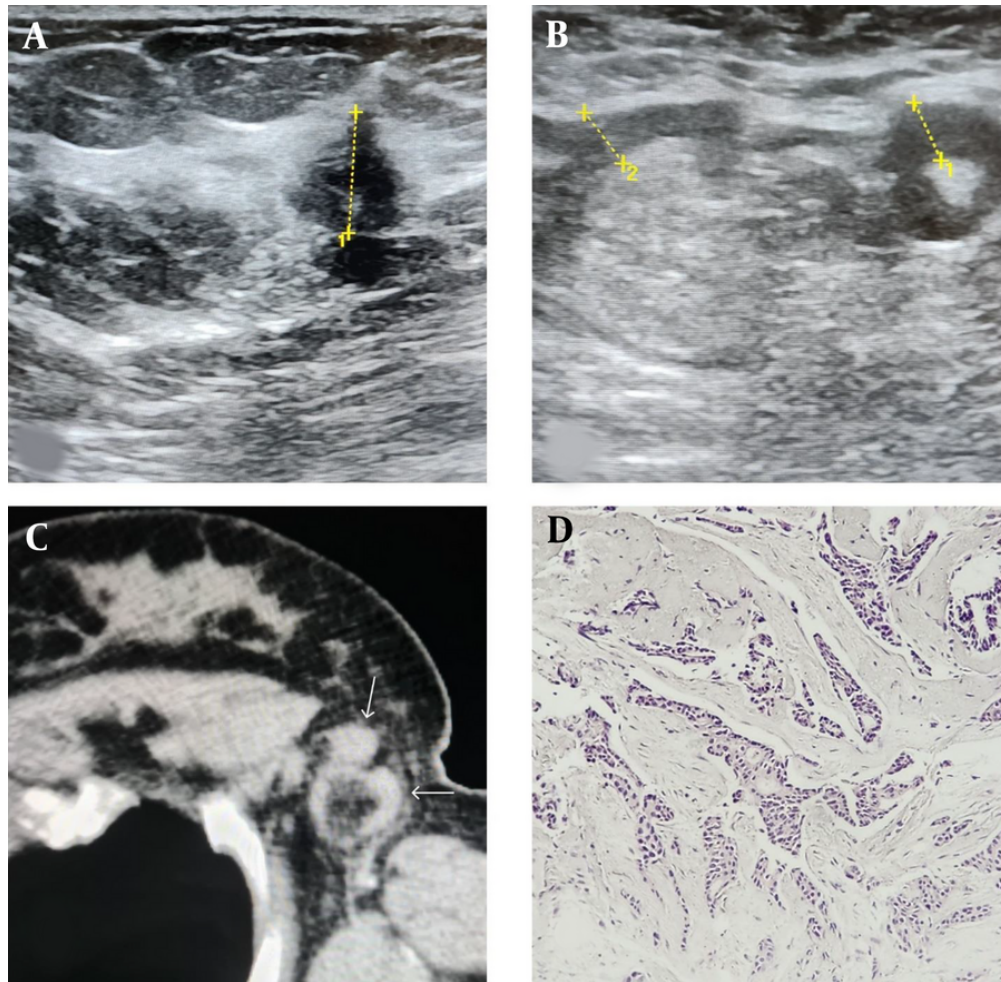

Figure 4. (a), ultrasound image of the upper outer left breast in a 42-year-old female shows a 13 mm hypoechoic irregular mass with an angular margin (calipers 1); (b), ultrasound image of the axilla in the same patients shows two suspicious lymphadenopathies with uneven thick cortices measuring 6 mm (calipers 1) and 5.7 mm (calipers 2); (c), CT scan image of the axilla in the same patient shows the two suspicious nodes with fatty hilum (white arrows); (d), the pathologic specimen demonstrates malignant carcinomatous proliferation evident as small irregular cell clusters and atypical ductal cells compatible with low grade invasive ductal carcinoma

the presence of ≥ 3 lymph nodes with a cortical thickness of ≥ 3 mm. As such, ultrasound, being a readily available alternative method, can detect lymph node metastasis in over 50% of patients. Therefore, it appears that patients exhibiting these abnormal ultrasound findings may not derive significant benefit from SLNB, FNA, and/or biopsy.

Our study had a few limitations. First, it was carried out in a referral oncology hospital and utilized non-probability purposive sampling. A significant number of patients who visited our clinic were already in the advanced stages of breast cancer. As a result, the study

population exhibited a high prevalence of lymph node involvement. Therefore, further research with a multicenter design and using a random sampling method is required to confirm our results. Second, our study did not incorporate certain parameters derived from cortical thickness (such as eccentricity, irregularity, and focal cortical thickness), flow parameters, or the BIRADS classification in the lymph node analysis. Including these parameters might have enhanced the specificity of the ultrasound criteria, but it would have also added a layer of complexity to the analysis. Indeed, incorporating these parameters in future studies and including patients without visible

lymph nodes in axillary ultrasound examinations could indeed enhance the generalizability of the findings.

While large clinical trials, including the SOUND Trial (29), the Intergroup-Sentinel-Mamma (INSEMA) Trial (30), the Dutch BOOG 2013-08 Trial in Europe, and the NAUTILUS study for the Asian population, have evaluated the outcomes of omitting SLNB (31), undoubtedly, the use of ultrasound criteria with high specificity can significantly aid clinicians in accurately predicting lymph node metastasis prior to surgery. The implications of this finding are substantial and should not be overlooked.

In conclusion ultrasound, being a cost-effective, accessible, and non-invasive diagnostic tool, can serve as a supplementary method to SLNB or even an alternative to it in detecting lymph node involvement in over 50% of patients. The presence of > 3 lymph nodes with a cortical thickness of ≥ 3 mm, a difference of ≥ 4.5 mm between the cortical thickness of the suspected lymph node and the contralateral lymph node, a cortical thickness of ≥ 6 mm, and nodal SAD of > 12 mm are ultrasound findings that can detect metastasis to axillary lymph nodes, with a specificity ranging from 94% to 100%.

Acknowledgements

This research was supported by the Vice Chancellor for Research of Mashhad University of Medical Sciences. The results described in this paper are part of a thesis submitted by H.H. for the degree of specialty in radiology.

Footnotes

Authors' Contribution: H.H. and S.A.A and N.N., conceived and designed the evaluation and drafted the manuscript.; E. B. and N.F., participated in designing the evaluation, performed parts of the statistical analysis and helped to draft the manuscript; N.N., re-evaluated the clinical data, revised the manuscript and performed the statistical analysis and revised the manuscript; S.A.A. and N.F., collected the clinical data, interpreted them and revised the manuscript; E. B., re-analyzed the clinical and statistical data and revised the manuscript. All authors read and approved the final manuscript.

Conflict of Interests Statement: The authors declared there is no conflict of interests.

Data Availability: The dataset presented in the study is available on request from the corresponding author during submission or after publication.

Ethical Approval: The Research Ethics Committee of Mashhad University of Medical Sciences approved the present study under the code of [IR.MUMS.MEDICAL.REC.1399.532](https://doi.org/10.1007/s00428-021-03128-z).

Funding/Support: The authors declare no funding for this study.

Informed Consent: Informed consent was obtained from all patients before participating in this study.

References

- Cserni G, Maguire A, Bianchi S, Ryska A, Kovacs A. Sentinel lymph node assessment in breast cancer-an update on current recommendations. *Virchows Arch.* 2022;**480**(1):95-107. [PubMed ID: [34164706](https://pubmed.ncbi.nlm.nih.gov/34164706/)]. <https://doi.org/10.1007/s00428-021-03128-z>.
- Deurloo EE, Tanis PJ, Gilhuijs KG, Muller SH, Kroger R, Peterse JL, et al. Reduction in the number of sentinel lymph node procedures by preoperative ultrasonography of the axilla in breast cancer. *Eur J Cancer.* 2003;**39**(8):1068-73. [PubMed ID: [12736105](https://pubmed.ncbi.nlm.nih.gov/12736105/)]. [https://doi.org/10.1016/s0959-8049\(02\)00748-7](https://doi.org/10.1016/s0959-8049(02)00748-7).
- Ionica M, Iliina RS, Neagoe OC. Ultrasound Pretreatment Lymph Node Evaluation in Early-Stage Breast Cancer: Should We Biopsy High Suspicion Nodes? *Clin Pract.* 2023;**13**(6):1532-40. [PubMed ID: [38131683](https://pubmed.ncbi.nlm.nih.gov/38131683/)]. [PubMed Central ID: [PMC10742685](https://pubmed.ncbi.nlm.nih.gov/PMC10742685/)]. <https://doi.org/10.3390/clinpract13060134>.
- Caudle AS, Yang WT, Krishnamurthy S, Mittendorf EA, Black DM, Gilcrease MZ, et al. Improved Axillary Evaluation Following Neoadjuvant Therapy for Patients With Node-Positive Breast Cancer Using Selective Evaluation of Clipped Nodes: Implementation of Targeted Axillary Dissection. *J Clin Oncol.* 2016;**34**(10):1072-8. [PubMed ID: [26811528](https://pubmed.ncbi.nlm.nih.gov/26811528/)]. [PubMed Central ID: [PMC4933133](https://pubmed.ncbi.nlm.nih.gov/PMC4933133/)]. <https://doi.org/10.1200/JCO.2015.64.0094>.
- Alvarez S, Anorbe E, Alcorta P, Lopez F, Alonso I, Cortes J. Role of sonography in the diagnosis of axillary lymph node metastases in breast cancer: a systematic review. *AJR Am J Roentgenol.* 2006;**186**(5):1342-8. [PubMed ID: [16632729](https://pubmed.ncbi.nlm.nih.gov/16632729/)]. <https://doi.org/10.2214/AJR.05.0936>.
- Cho N, Moon WK, Han W, Park IA, Cho J, Noh DY. Preoperative sonographic classification of axillary lymph nodes in patients with breast cancer: node-to-node correlation with surgical histology and sentinel node biopsy results. *AJR Am J Roentgenol.* 2009;**193**(6):1731-7. [PubMed ID: [19933672](https://pubmed.ncbi.nlm.nih.gov/19933672/)]. <https://doi.org/10.2214/AJR.09.3122>.
- Gentilini O, Veronesi U. Abandoning sentinel lymph node biopsy in early breast cancer? A new trial in progress at the European Institute of Oncology of Milan (SOUND: Sentinel node vs Observation after axillary UltraSOUND). *Breast.* 2012;**21**(5):678-81. [PubMed ID: [22835916](https://pubmed.ncbi.nlm.nih.gov/22835916/)]. <https://doi.org/10.1016/j.breast.2012.06.013>.
- Imai N, Kitayama M, Shibahara A, Bessho Y, Shibusawa M, Noro A, et al. Strategy for the accurate preoperative evaluation of the number of metastatic axillary lymph nodes in breast cancer. *Asian J Surg.* 2019;**42**(1):228-34. [PubMed ID: [29661546](https://pubmed.ncbi.nlm.nih.gov/29661546/)]. <https://doi.org/10.1016/j.asjsur.2018.03.003>.
- Luparia A, Campanino P, Cotti R, Lucarelli D, Durando M, Mariscotti G, et al. Role of axillary ultrasound in the preoperative diagnosis of lymph node metastases in patients affected by breast carcinoma. *Radiol Med.* 2010;**115**(2):225-37. [PubMed ID: [19795183](https://pubmed.ncbi.nlm.nih.gov/19795183/)]. <https://doi.org/10.1007/s11547-009-0465-8>.
- Rahbar H, Partridge SC, Javid SH, Lehman CD. Imaging axillary lymph nodes in patients with newly diagnosed breast cancer. *Curr Probl Diagn Radiol.* 2012;**41**(5):149-58. [PubMed ID: [22818835](https://pubmed.ncbi.nlm.nih.gov/22818835/)]. <https://doi.org/10.1067/j.cpradiol.2011.08.002>.

11. Stachs A, Thi AT, Dieterich M, Stubert J, Hartmann S, Glass A, et al. Assessment of Ultrasound Features Predicting Axillary Nodal Metastasis in Breast Cancer: The Impact of Cortical Thickness. *Ultrasound Int Open*. 2015;1(1):E19-24. [PubMed ID: 27689144]. [PubMed Central ID: PMC5023201]. <https://doi.org/10.1055/s-0035-1555872>.
12. Farrokh D, Ameri L, Olliaee F, Maftouh M, Sadeghi M, Forghani MN, et al. Can ultrasound be considered as a potential alternative for sentinel lymph node biopsy for axillary lymph node metastasis detection in breast cancer patients? *Breast J*. 2019;25(6):1300-2. [PubMed ID: 31359536]. <https://doi.org/10.1111/tbj.13475>.
13. Almahariq MF, Levitin R, Quinn TJ, Chen PY, Dekhne N, Kiran S, et al. Omission of Axillary Lymph Node Dissection is Associated with Inferior Survival in Breast Cancer Patients with Residual N1 Nodal Disease Following Neoadjuvant Chemotherapy. *Ann Surg Oncol*. 2021;28(2):930-40. [PubMed ID: 32712895]. <https://doi.org/10.1245/s10434-020-08928-2>.
14. Millen EC, Cavalcante FP, Zerwes F, Novita G, de Souza ABA, Reis JHP, et al. The Attitudes of Brazilian Breast Surgeons on Axillary Management in Early Breast Cancer-10 Years after the ACOSOG Z0011 Trial First Publication. *Ann Surg Oncol*. 2022;29(2):1087-95. [PubMed ID: 34570334]. <https://doi.org/10.1245/s10434-021-10812-6>.
15. Mobbs LM, Jannicky EA, Weaver DL, Harvey SC. The Accuracy of Sonography in Detecting Abnormal Axillary Lymph Nodes When Breast Cancer Is Present. *J Diagn Med Sonogr*. 2016;21(4):297-303. <https://doi.org/10.1177/8756479305278268>.
16. Ahmed M, Purushotham AD, Douek M. Novel techniques for sentinel lymph node biopsy in breast cancer: a systematic review. *Lancet Oncol*. 2014;15(8):e351-62. [PubMed ID: 24988938]. [https://doi.org/10.1016/S1470-2045\(13\)70590-4](https://doi.org/10.1016/S1470-2045(13)70590-4).
17. Boughey JC, Suman VJ, Mittendorf EA, Ahrendt GM, Wilke LG, Taback B, et al. Sentinel lymph node surgery after neoadjuvant chemotherapy in patients with node-positive breast cancer: the ACOSOG Z1071 (Alliance) clinical trial. *JAMA*. 2013;310(14):1455-61. [PubMed ID: 24101169]. [PubMed Central ID: PMC4075763]. <https://doi.org/10.1001/jama.2013.278932>.
18. Zhang YN, Wang CJ, Xu Y, Zhu QL, Zhou YD, Zhang J, et al. Sensitivity, Specificity and Accuracy of Ultrasound in Diagnosis of Breast Cancer Metastasis to the Axillary Lymph Nodes in Chinese Patients. *Ultrasound Med Biol*. 2015;41(7):1835-41. [PubMed ID: 25933712]. <https://doi.org/10.1016/j.ultrasmedbio.2015.03.024>.
19. Yuan Q, Wu G, Xiao SY, Hou J, Ren Y, Wang H, et al. Identification and Preservation of Arm Lymphatic System in Axillary Dissection for Breast Cancer to Reduce Arm Lymphedema Events: A Randomized Clinical Trial. *Ann Surg Oncol*. 2019;26(11):3446-54. [PubMed ID: 31240591]. <https://doi.org/10.1245/s10434-019-07569-4>.
20. Fidan N, Ozturk E, Yucesoy C, Hekimoglu B. Preoperative Evaluation of Axillary Lymph Nodes in Malignant Breast Lesions with Ultrasonography and Histopathologic Correlation. *J Belg Soc Radiol*. 2016;100(1):58. [PubMed ID: 30038983]. [PubMed Central ID: PMC5854458]. <https://doi.org/10.5334/jbr-btr.899>.
21. Mainiero MB, Cinelli CM, Koelliker SL, Graves TA, Chung MA. Axillary ultrasound and fine-needle aspiration in the preoperative evaluation of the breast cancer patient: an algorithm based on tumor size and lymph node appearance. *AJR Am J Roentgenol*. 2010;195(5):1261-7. [PubMed ID: 20966338]. <https://doi.org/10.2214/AJR.10.4414>.
22. Chen X, He Y, Wang J, Huo L, Fan Z, Li J, et al. Feasibility of using negative ultrasonography results of axillary lymph nodes to predict sentinel lymph node metastasis in breast cancer patients. *Cancer Med*. 2018;7(7):3066-72. [PubMed ID: 29905036]. [PubMed Central ID: PMC6051146]. <https://doi.org/10.1002/cam4.1606>.
23. Telli ML, Gradishar WJ, Ward JH. NCCN Guidelines Updates: Breast Cancer. *J Natl Compr Canc Netw*. 2019;17(5.5):552-5. [PubMed ID: 31117035]. <https://doi.org/10.6004/jnccn.2019.5006>.
24. Harris CK, Tran HT, Lee K, Mylander C, Pack D, Rosman M, et al. Positive Ultrasound-guided Lymph Node Needle Biopsy in Breast Cancer may not Mandate Axillary Lymph Node Dissection. *Ann Surg Oncol*. 2017;24(10):3004-10. [PubMed ID: 28766210]. <https://doi.org/10.1245/s10434-017-5935-y>.
25. Rumack CM, Levine D. *Diagnostic Ultrasound: Diagnostic Ultrasound*. Amsterdam, Netherlands: Elsevier Health Sciences; 2017.
26. Chang JM, Leung JWT, Moy L, Ha SM, Moon WK. Axillary Nodal Evaluation in Breast Cancer: State of the Art. *Radiol*. 2020;295(3):500-15. [PubMed ID: 32315268]. <https://doi.org/10.1148/radiol.2020192534>.
27. Marino MA, Avendano D, Zapata P, Riedl CC, Pinker K. Lymph Node Imaging in Patients with Primary Breast Cancer: Concurrent Diagnostic Tools. *Oncol*. 2020;25(2):e231-42. [PubMed ID: 32043792]. [PubMed Central ID: PMC7011661]. <https://doi.org/10.1634/theoncologist.2019-0427>.
28. Aktas A, Gurleyik MG, Aydin Aksu S, Aker F, Gungor S. Diagnostic Value of Axillary Ultrasound, MRI, and (18)F-FDG-PET/ CT in Determining Axillary Lymph Node Status in Breast Cancer Patients. *Eur J Breast Health*. 2022;18(1):37-47. [PubMed ID: 35059590]. [PubMed Central ID: PMC8734531]. <https://doi.org/10.4274/ejbh.galenos.2021.2021-3-10>.
29. Gentilini OD, Botteri E, Sangalli C, Galimberti V, Porpiglia M, Agresti R, et al. Sentinel Lymph Node Biopsy vs No Axillary Surgery in Patients With Small Breast Cancer and Negative Results on Ultrasonography of Axillary Lymph Nodes: The SOUND Randomized Clinical Trial. *JAMA Oncol*. 2023;9(11):1557-64. [PubMed ID: 37733364]. [PubMed Central ID: PMC10514873]. <https://doi.org/10.1001/jamaoncol.2023.3759>.
30. Gerber B, Stachs A, Veselinovic K, Polata S, Müller T, Kühn T, et al. Abstract GS4-03: Patient-reported outcomes (PROs) for the intergroup sentinel mamma study (INSEMA, GBG75, ABCSG43): Persistent impact of axillary surgery on arm and breast symptoms in early breast cancer. *Cancer Res*. 2022;82(4_Supplement):GS4-3-GS4-03. <https://doi.org/10.1158/1538-7445.sabcs21-gs4-03>.
31. Chang JM, Shin HJ, Choi JS, Shin SU, Choi BH, Kim MJ, et al. Imaging Protocol and Criteria for Evaluation of Axillary Lymph Nodes in the NAUTILUS Trial. *J Breast Cancer*. 2021;24(6):554-60. [PubMed ID: 34877830]. [PubMed Central ID: PMC8724375]. <https://doi.org/10.4048/jbc.2021.24.e47>.