LETTER TO THE EDITOR

The bearded smoker

- He keeps smoking, even at the pelvic floor.

Axial T2 image of the pelvic floor: a. Pelvic floor MRI, b. Close up image, c. Outline drawing, d. Drawing superimposed on the MR image

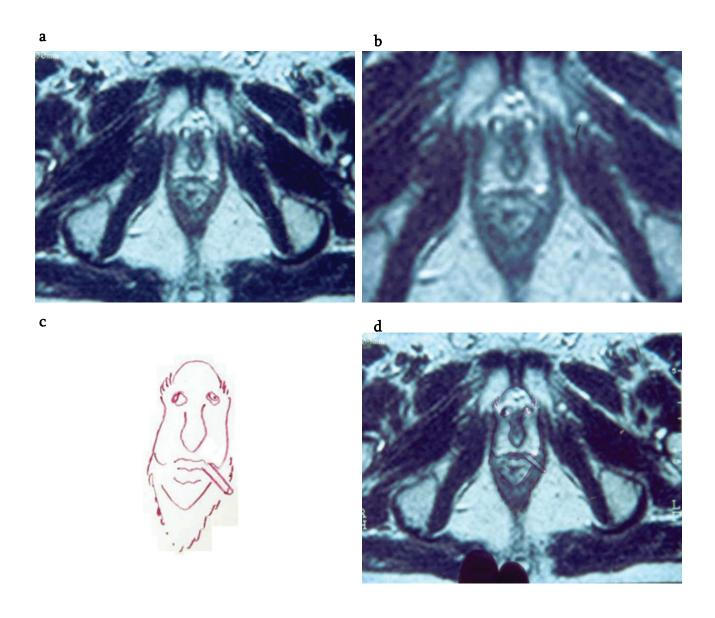

J. Jalal Shokouhi MD.

Radiologist, Jam-e-Jam Imaging Center, Tehran, Iran.

Tel: 009821-88785823 Fax: 009821-88780139

E-mail: jalal jalal shokouhi@hotmail.com