



# Gallium-68-Labeled Prostate-Specific Membrane Antigen ( $^{68}\text{Ga}$ -PSMA) Uptake in Renal Cell Carcinoma and Lung Adenocarcinoma: A Case Report

Abtin Doroudinia <sup>1,\*</sup>, Payam Mehrian<sup>1</sup> and Maedeh Forghani<sup>1</sup>

<sup>1</sup>Chronic Respiratory Diseases Research Center, National Research Institute of Tuberculosis and Lung Diseases (NRITLD), Shahid Beheshti University of Medical Sciences, Tehran, Iran

\*Corresponding author: Chronic Respiratory Diseases Research Center, National Research Institute of Tuberculosis and Lung Diseases (NRITLD), Shahid Beheshti University of Medical Sciences, Tehran, Iran. Email: abtin1354@gmail.com

Received 2021 May 09; Revised 2021 September 19; Accepted 2021 September 22.

## Abstract

Gallium-68-labeled prostate-specific membrane antigen ( $^{68}\text{Ga}$ -PSMA), as a relatively new positron emission tomography (PET) radio-tracer, can be used to evaluate tumors other than prostate cancer, including renal cell carcinoma and probably non-small cell lung cancer, as discussed in our case. We present the case of a 65-year-old man with a history of lung adenocarcinoma diagnosed in 2015 and a subsequent diagnosis of renal cell carcinoma in 2018, treated with a right lower lobectomy and a left partial nephrectomy, respectively. Both conditions were evaluated using  $^{18}\text{F}$ -fluorodeoxyglucose ( $^{18}\text{F}$ -FDG) PET/computed tomography (CT) scan before surgery. A rise in prostate-specific antigen (PSA) was detected in the follow-up in September 2020, and the patient was referred for a  $^{68}\text{Ga}$ -PSMA PET/CT scan following pelvic magnetic resonance imaging (MRI). The  $^{68}\text{Ga}$ -PSMA PET/CT scan demonstrated avid lesions in both lung and kidney surgical beds. The  $^{68}\text{Ga}$ -PSMA PET/CT scan can be potentially used in patients with recurrent renal cell carcinoma to detect metastasis. This modality may also detect non-small cell lung cancer lesions; however, further investigation is needed.

**Keywords:** Gallium-68, PET/CT, RCC, FDG, PSMA

## 1. Introduction

Prostate-specific membrane antigen (PSMA), which is highly expressed in prostate carcinoma cells, is a type II transmembrane protein. Gallium-68-labeled PSMA ( $^{68}\text{Ga}$ -PSMA) is a relatively novel radiotracer, which targets PSMA and can detect cancer relapse and metastasis. PSMA is also expressed in the neovasculature of various solid malignant tumors, including clear cell renal cell carcinoma (ccRCC). For the first time, Demirci et al. reported a case of ccRCC with  $^{68}\text{Ga}$ -PSMA uptake (1). The  $^{68}\text{Ga}$ -PSMA positron emission tomography/computed tomography (PET/CT) scan is potentially useful in patients with RCC recurrence to detect metastasis. Moreover,  $^{68}\text{Ga}$ -PSMA PET/CT may detect lung cancer lesions; however, further investigation is needed.

## 2. Case Presentation

We present the case of a 65-year-old man with a history of right lower lobe adenocarcinoma in 2015 and a subsequent diagnosis of ccRCC of the left kidney in 2018. Both conditions were treated with a right lower lobectomy and a left partial nephrectomy, respectively. Also, they were evaluated using  $^{18}\text{F}$ -fluorodeoxyglucose ( $^{18}\text{F}$ -FDG) PET/CT scan

before surgery. As an age screening protocol, the prostate-specific antigen (PSA) level was examined annually. An increase in PSA (15.98 ng/mL) was detected in the follow-up for the first time in September 2020. The initial transrectal and pelvic ultrasounds demonstrated a hypoechoic lesion in the right peripheral zone of prostate, which was confirmed via pelvic magnetic resonance imaging (MRI), as it indicated a lesion at the same site with low T2 signals, restricted diffusion, and reduced apparent diffusion coefficient (ADC).

The subsequent transrectal prostate biopsy demonstrated prostate adenocarcinoma with a Gleason score of eight. Although not recommended by the National Comprehensive Cancer Network (NCCN) guidelines, the patient was referred for  $^{68}\text{Ga}$ -PSMA PET/CT scan for the initial staging and metastatic evaluation. The  $^{68}\text{Ga}$ -PSMA PET/CT scan demonstrated  $^{68}\text{Ga}$ -avid lesions in both lung and kidney surgical beds, along with prostate as the primary tumor site (Figure 1). There was no other  $^{68}\text{Ga}$ -PSMA avid lesion in the study. The subsequent biopsy of the right lung and the left kidney surgical bed lesions was consistent with non-small cell lung carcinoma and ccRCC, respectively (Figure 2).



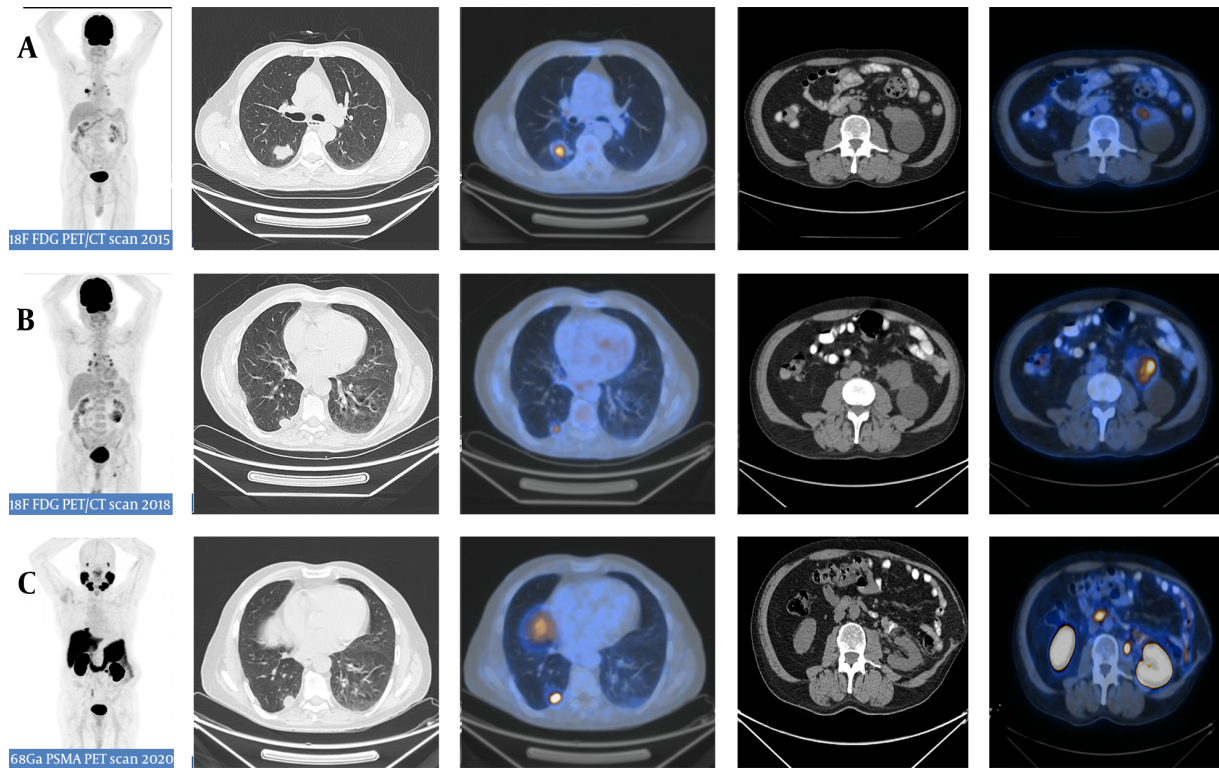

**Figure 1.** A 65-year-old man with a history of two surgeries for lung adenocarcinoma and renal cell carcinoma, presenting with a peripheral prostate lesion that was confirmed as prostate adenocarcinoma in the histopathology. The patient underwent Gallium-68-labeled prostate-specific membrane antigen ( $^{68}\text{Ga}$ -PSMA) PET/CT scan for prostatic cancer staging. Three consecutive PET/CT scans were performed. The first  $^{18}\text{F}$ -fluorodeoxyglucose ( $^{18}\text{F}$ -FDG) PET/CT scan (A) in 2015 demonstrated a hypermetabolic lesion in the right lower lobe, while no significant hypermetabolic lesion was detected in the left kidney despite an apparent simple cyst. The second  $^{18}\text{F}$ -FDG PET/CT scan (B) in 2018 demonstrated the recurrence of the hypermetabolic lesion in the right lower lobe, besides the emergence of a new hypermetabolic lesion adjacent to the left renal cystic lesion. The third PET/CT scan (C) with prostate-specific membrane antigen (PSMA) in 2020 demonstrated the recurrence of both right lung adenocarcinoma and left RCC lesions in the respective surgical beds.



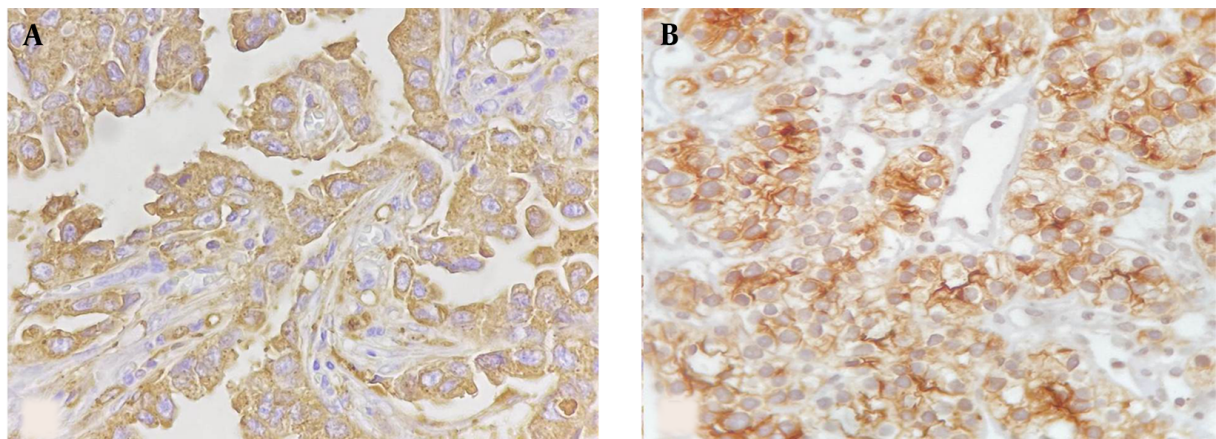

**Figure 2.** The biopsy (immunohistochemistry staining) confirmed lung adenocarcinoma (A) and renal cell carcinoma (B) recurrence in the Gallium-68-labeled prostate-specific membrane antigen ( $^{68}\text{Ga}$ -PSMA)-avid surgical beds.

### 3. Discussion

The expression of PSMA has been demonstrated in the neovasculature of various malignancies other than prostate cancer, including breast adenocarcinoma, colorectal adenocarcinoma, transitional cell carcinoma, glioblastoma multiforme, pancreatic ductal and gastric adenocarcinomas, and a variety of renal tumors, including ccRCC, papillary RCC, oncocytomas, and angiomyolipomas (2). However, breast, lung, colorectal, and renal cell carcinomas are the most common primary tumors with PSMA expression (3, 4).

Siva et al. published a case series, including eight patients with RCC, undergoing both <sup>18</sup>F-FDG and <sup>68</sup>Ga-PSMA PET imaging. The PSMA uptake was typically more intense than FDG in RCC. Both PET radiotracers demonstrated treatment response before the emergence of morphological changes on either CT or MRI. They concluded that PSMA PET scan is suitable for diagnostic and response assessments in metastatic RCC patients after local treatments (5).

Mads et al. reported an interesting case of primary lung adenocarcinoma in a 70-year-old man with prostate cancer on <sup>68</sup>Ga-PSMA PET scan for the first time in 2018 (6). On the other hand, Pyka et al. reported that <sup>68</sup>Ga-PSMA PET scan cannot differentiate between pulmonary metastasis and primary lung tumors in patients with prostate cancer. They found no clear reason for the high PSMA uptake in non-prostate cancer lesions. However, they hypothesized that PSMA protein expression in the neovasculature can be related to other factors, such as tracer binding to proteins other than PSMA (7). Nadebaum et al. also described the “flip-flop” phenomenon using <sup>68</sup>Ga-PSMA and <sup>18</sup>F-FDG PET/CT scans in a patient with sarcomatoid RCC. Areas with a slow recurrence and a low grade of sarcomatoid differentiation demonstrated intense <sup>68</sup>Ga-PSMA expression with a low <sup>18</sup>F-FDG uptake (8).

Overall, <sup>68</sup>Ga-PSMA PET/CT scan is potentially useful for patients with RCC recurrence to detect metastasis; it may be also used for the assessment of treatment response to novel therapeutic agents (9, 10). The expression of PSMA may be considered as an indicator of lutetium-177 (<sup>177</sup>Lu)-PSMA therapy efficacy and an alternative treatment for patients with RCC recurrence. However, further studies with a larger sample size (9, 11) and prospective trials are needed to evaluate PSMA-targeted agents for imaging and treatment of non-prostate neoplasms. Also, the role of <sup>68</sup>Ga-PSMA PET scan in the evaluation of lung cancer lesions is less understood, and further research is necessary.

In conclusion, we found the expression of PSMA in a patient with concurrent renal and pulmonary cancers. Based on the findings, <sup>68</sup>Ga-PSMA PET scan is a potentially useful tool for the evaluation and treatment of tumors other than prostate cancer with PSMA expression. Nonetheless, further investigation is needed on a larger sample size to confirm its potential role.

### Footnotes

**Authors' Contribution:** We certify that all authors contributed significantly to this work.

**Conflict of Interests:** We declare that there is no conflict of interest in this study.

**Ethical Approval:** This case report was approved by our institutional review board (IRB).

**Funding/Support:** This study received no funding or financial resource.

**Informed Consent:** Informed consent was obtained from the patient to report his medical information anonymously.

### References

- Demirci E, Ocak M, KabasakalZade L, Decristoforo C, Talat Z, Halac M, et al. (68)Ga-PSMA PET/CT imaging of metastatic clear cell renal cell carcinoma. *Eur J Nucl Med Mol Imaging*. 2014;**41**(7):1461-2. doi: [10.1007/s00259-014-2766-y](https://doi.org/10.1007/s00259-014-2766-y). [PubMed: [24756358](https://pubmed.ncbi.nlm.nih.gov/24756358/)].
- Salas Fragomeni RA, Amir T, Sheikhabahaei S, Harvey SC, Javadi MS, Solnes LB, et al. Imaging of Nonprostate Cancers Using PSMA-Targeted Radiotracers: Rationale, Current State of the Field, and a Call to Arms. *J Nucl Med*. 2018;**59**(6):871-7. doi: [10.2967/jnumed.117.203570](https://doi.org/10.2967/jnumed.117.203570). [PubMed: [29545375](https://pubmed.ncbi.nlm.nih.gov/29545375/)].
- Kulkarni HR, Singh A, Schuchardt C. PSMA-based radioligand therapy for metastatic castration-resistant prostate cancer: the Bad Berka experience since 2013. *J Nucl Med*. 2016;**57**(Supplement 3):97-104. doi: [10.2967/jnumed.115.170167](https://doi.org/10.2967/jnumed.115.170167).
- Shetty D, Loh H, Bui C, Mansberg R, Stevanovic A. Elevated 68Ga prostate specific membrane antigen activity in metastatic non-small cell lung cancer. *Clin Nucl Med*. 2016;**41**(5):414-6. doi: [10.1097/RLU.0000000000001139](https://doi.org/10.1097/RLU.0000000000001139).
- Siva S, Callahan J, Pryor D, Martin J, Lawrentschuk N, Hofman MS. Utility of (68)Ga prostate specific membrane antigen-positron emission tomography in diagnosis and response assessment of recurrent renal cell carcinoma. *J Med Imaging Radiat Oncol*. 2017;**61**(3):372-8. doi: [10.1111/1754-9485.12590](https://doi.org/10.1111/1754-9485.12590). [PubMed: [28116853](https://pubmed.ncbi.nlm.nih.gov/28116853/)].
- Mads Ryo J, Lars Christian G, Gitte Lund N. 68Ga-PSMA Avid Primary Adenocarcinoma of the Lung With Complementary Low 18F-FDG Uptake. *Clin Nucl Med*. 2018;**43**(2):117-9. doi: [10.1097/RLU.0000000000001935](https://doi.org/10.1097/RLU.0000000000001935). [PubMed: [29261620](https://pubmed.ncbi.nlm.nih.gov/29261620/)].
- Pyka T, Weirich G, Einspieler I, Maurer T, Theisen J, Hatzichristodoulou G, et al. 68Ga-PSMA-HBED-CC PET for Differential Diagnosis of Suggestive Lung Lesions in Patients with Prostate Cancer. *J Nucl Med*. 2016;**57**(3):367-71. doi: [10.2967/jnumed.115.164442](https://doi.org/10.2967/jnumed.115.164442). [PubMed: [26585062](https://pubmed.ncbi.nlm.nih.gov/26585062/)].
- Nadebaum DP, Hofman MS, Mitchell CA, Siva S, Hicks RJ. Oligometastatic renal cell carcinoma with sarcomatoid differentiation demonstrating variable imaging phenotypes on 68Ga-PSMA and 18F-FDG PET/CT: A case report and review of the literature. *Clin Genitourin Cancer*. 2018. doi: [10.1016/j.clgc.2017.08.009](https://doi.org/10.1016/j.clgc.2017.08.009).
- Evangelista L, Cuppari L. 18F-FDG or 68Ga/18F-PSMA PET/CT in recurrent renal cancer? *Clin Transl Imaging*. 2018;**6**(4):329-30. doi: [10.1007/s40336-018-0286-7](https://doi.org/10.1007/s40336-018-0286-7).
- Gorin MA, Rowe SP, Hooper JE, Kates M, Hammers HJ, Szabo Z, et al. PSMA-Targeted (18)F-DCFPyL PET/CT Imaging of Clear Cell Renal Cell Carcinoma: Results from a Rapid Autopsy. *Eur Urol*. 2017;**71**(1):145-6. doi: [10.1016/j.eururo.2016.06.019](https://doi.org/10.1016/j.eururo.2016.06.019). [PubMed: [27363386](https://pubmed.ncbi.nlm.nih.gov/27363386/)]. [PubMed Central: [PMC5516900](https://pubmed.ncbi.nlm.nih.gov/PMC5516900/)].
- Ahn T, Roberts MJ, Abduljabar A, Joshi A, Perera M, Rhee H, et al. A Review of Prostate-Specific Membrane Antigen (PSMA) Positron Emission Tomography (PET) in Renal Cell Carcinoma (RCC). *Mol Imaging Biol*. 2019;**21**(5):799-807. doi: [10.1007/s11307-018-01307-0](https://doi.org/10.1007/s11307-018-01307-0). [PubMed: [30617728](https://pubmed.ncbi.nlm.nih.gov/30617728/)].