Iran J Radiol. 2016 October; 13(4):e36779.

Published online 2016 August 1.

**Case Report** 

# Unexplained Cardiac Arrest After Near Drowning in a Young Experienced Swimmer: Insight from Cardiovascular Magnetic Resonance Imaging

Cesare Mantini,<sup>1,\*</sup> Giancarlo Messalli,<sup>1</sup> Leonardo Paloscia,<sup>2</sup> Domenico Mastrodicasa,<sup>1</sup> Marco Francone,<sup>3</sup>

Marco Mascellanti,<sup>2</sup> Alberto D'Alleva,<sup>2</sup> and Antonio Raffaele Cotroneo<sup>1</sup>

<sup>1</sup>Department of Neuroscience and Imaging, Section of Diagnostic Imaging and Therapy-Radiology Division, "G. d'Annunzio" University, Chieti, Italy
<sup>2</sup>Cardiac Intensive Care and Interventional Cardiology Unit, Santo Spirito Hospital, Pescara, Italy
<sup>3</sup>Department of Radiological, Oncological and Pathological Sciences, Sapienza University of Rome, Rome, Italy

corresponding author: Cesare Mantini, E. Campana street 19, Postal code: 66100, Chieti, Italy. Tel: +39-3282717256, Fax: +39-0871358979, E-mail: cesare.mantini@gmail.com

Received 2016 January 31; Revised 2016 March 01; Accepted 2016 March 15.

# Abstract

Cardiac magnetic resonance imaging (cMRI) is a well-established noninvasive imaging modality in clinical cardiology. Its ability to provide tissue characterization make it well suited for the study of patients with cardiac diseases. We describe a multi-modality imaging evaluation of a 45-year-old man who experienced a near drowning event during swimming. We underline the unique capability of tissue characterization provided by cMRI, which allowed detection of subtle, clinically unrecognizable myocardial damage for understanding the causes of sudden cardiac arrest and also showed the small damages caused by cardiopulmonary resuscitation.

Keywords: Magnetic Resonance, Cardiopulmonary Arrest, Cardiopulmonary Resuscitation

# 1. Introduction

Cardiac magnetic resonance imaging (cMRI) is a wellestablished noninvasive imaging modality in clinical cardiology. Its unsurpassed accuracy in defining cardiac morphology and function and its ability to provide tissue characterization make it well suited for the study of patients with cardiac diseases (1, 2). Using T2-weighted techniques, areas of edema and inflammation can be identified in the myocardium. Late gadolinium enhancement (LGE) was a major advancement in the development of tissue characterization techniques, allowing the unique ability of cMRI to differentiate ischemic heart disease from nonischemic cardiomyopathies.

## 2. Case Presentation

A 45-year-old man without cardiovascular risk factors experienced a near drowning event during swimming and was admitted to our hospital after about forty minutes of successfully accomplished basic and advanced cardiopulmonary resuscitation (early tracheal intubation, chest compressions and five 200-J successive transthoracic shocks) for low voltage ventricular fibrillation (Figure 1) (3).

At admission, cardiac Troponin T was 83.7 pg/mL (normal < 14 pg/mL), creatine kinase isoenzyme Mb was 14 ng/mL (normal value ranges: 1.39-6.22 ng/mL), and myoglobin was 2988 ng/mL (normal value ranges: 25 - 72 ng/mL). Transthoracic echocardiography was unremarkable and emergency coronary angiography (Figure 2A-C) performed at admission showed a very well preserved coronary artery tree.

Thin-section chest CT obtained about 8-hours later revealed bilateral diffuse areas of ground-glass attenuation and airspace consolidation compatible with lung damage and ventilation-perfusion mismatching by water inhalation (Figure 2D-F). Since 1975, it has been reported that cardiac enzymes can rise as a result of cardiopulmonary resuscitation (4). To figure out the cause of near drowning, on the tenth day after resuscitation, the patient underwent cMRI. On cMRI, global left ventricular function and volumes were preserved, whereas a mild regional hypokinesis was present at the level of the left ventricular mid-inferior wall on cine steady-state free precession (SSFP) images.

In the same location, T2 weighted short tau inversionrecovery images (T2W-STIR) depicted a subtle high sig-

Copyright © 2016, Tehran University of Medical Sciences and Iranian Society of Radiology. This is an open-access article distributed under the terms of the Creative Commons Attribution-NonCommercial 4.0 International License (http://creativecommons.org/licenses/by-nc/4.0/) which permits copy and redistribute the material just in noncommercial usages, provided the original work is properly cited.

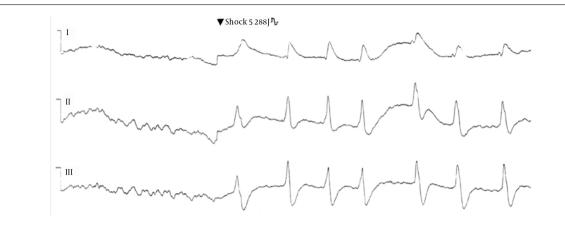

Figure 1. A 45-year-old man with a near drowning experience who underwent cardiopulmonary resuscitation. ECG shows conversion of ventricular fibrillation to sinus rhythm after the fifth 200-J transthoracic shock.

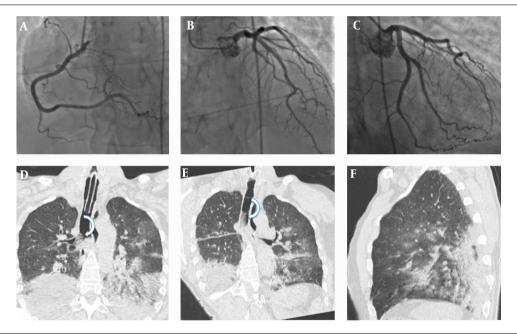

Figure 2. A-C, Coronary angiography performed at admission shows normal coronary flow without obvious angiographic obstruction. Coronal (D, E) and sagittal (F) thinsection chest computed tomography reveals bilateral and diffuse areas of ground-glass attenuation and airspace consolidation with air bronchogram seen mainly in lung bases resulted from lung damage and ventilation-perfusion mismatching caused by water inhalation and laryngospasm secondary to hypoxia. Curved arrows in D and E show the presence of secretions in the trachea and right main bronchus.

nal intensity linear band subendocardially located with corresponding subendocardial late gadolinium enhancement (LGE) on two dimensional (2D) inversion-recovery sequences compatible with a small acute inferior myocardial infarction (curved arrow in Figure 3B and Figure 3E).

An associated papillary muscle involvement was also observed with cMRI, characterized with edematous imbibition of the anterolateral and the medial portion of the posteromedial papillary muscle (arrow and arrowhead in Figure 3B-D), with an associated complete perfusion defect (arrow and arrowhead in Figure 3G) and corresponding intense LGE detectable on contrast enhanced inversion recovery (CE-IR) sequences (arrow and arrowhead in Figure 3E, F, and H). T2W-STIR imaging also showed slight edema of the anterior chest wall likely referable to the recent cardiac resuscitation experienced by the patient (asterisks in Figure 3B). Papillary muscle involvement was previously described in an out-of-hospital cardiac arrest sur-

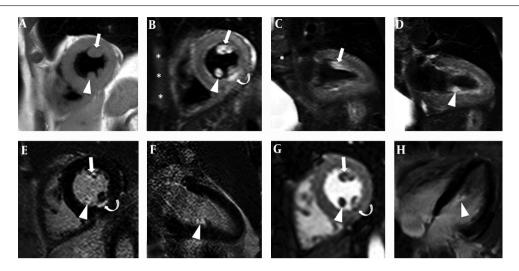

**Figure 3.** A, Short-axis T1 weighted (T1W) anatomical image shows the anterolateral (arrow) and posterior (arrowhead) muscles. In the short-axis (B) and vertical long axis (C, D) T2W-STIR images, the anterolateral (arrows in B and C) and posteromedial (arrowheads in B and D) papillary muscles have a hyperintense signal caused by increased water content (myocardial edema). On late contrast-enhanced (CE) imaging (E, F, and H), the anterolateral (arrow) and the medial portion of the posterior papillary muscles (arrowheads) are strongly enhanced. On T2W-STIR images (curved-arrow in B), a subtle hyperintensity, suggestive of edema, was detected in the middle inferior wall and CE-IR images confirmed a small (< 10 mm) correspondent subendocardial infarction (curved-arrow in E). The first-pass perfusion image (G) clearly shows a perfusion defect localized exactly at this cardiac structure. Short-axis T2W-STIR image (asterisks in B) also shows slight edema of the anterior chest wall probably due to chest compressions and transthoracic shocks.

vivor without angiographic evidence of coronary artery disease and together with chest wall edema was correlated with cardiopulmonary resuscitation (5). Medicolegal autopsy cases demostrated that prolonged resuscitation in adults produces a recognizable pattern of myocardial injury often distributed in the papillary muscles (6) as demonstrated by the presence of hyperintense signal on T2W-STIR (edema) and late contrast-enhanced images (necrosis) of our cases.

#### 3. Discussion

This case emphasizes the unique capability of tissue characterization provided by cMRI which allows detection of subtle, clinically unrecognizable myocardial damage, very important to aid other diagnostic techniques for understanding the causes of a sudden cardiac arrest and eventually to change patient management for secondary prevention.

In this case, cMRI also showed small damages of cardiopulmonary resuscitation, damages that could be considered a favourable trade off to have a life saved.

#### Footnotes

Authors' Contributions: All authors contributed equally. Financial Disclosure: There is no financial disclosure. Funding/Support: There was no financial support.

### References

- Karamitsos TD, Francis JM, Myerson S, Selvanayagam JB, Neubauer S. The role of cardiovascular magnetic resonance imaging in heart failure. J Am Coll Cardiol. 2009;54(15):1407-24. doi: 10.1016/j.jacc.2009.04.094. [PubMed: 19796734].
- 2. Pennell DJ. Cardiovascular magnetic resonance. *Circulation*. 2010;**121**(5):692-705. doi: 10.1161/CIRCULATIONAHA.108.811547. [PubMed: 20142462].
- Ornato JP. Special resuscitation situations: near drowning, traumatic injury, electric shock, and hypothermia. *Circulation*. 1986;74(6 Pt 2):23– 6. [PubMed: 3536161].
- Tonkin AM, Lester RM, Guthrow CE, Roe CR, Hackel DB, Wagner GS. Persistence of MB isoenzyme of creatine phosphokinase in the serum after minor iatrogenic cardiac trauma. Absence of postmortem evidence of myocardial infarction. *Circulation*. 1975;**51**(4):627. [PubMed: 1116253].
- Masci PG, Dymarkowski S, Bogaert J. Images in cardiovascular medicine. Papillary muscle infarction after cardiopulmonary resuscitation. *Circulation*. 2007;**116**(8):308–9. doi: 10.1161/CIRCULATION-AHA.107.705624. [PubMed: 17709646].
- Bunai Y, Akaza K, Tsujinaka M, Nakazawa T, Nagai A, Nakamura I, et al. Myocardial damage by resuscitation methods. *Leg Med (Tokyo)*. 2003;5 Suppl 1:302-6. [PubMed: 12935617].