Iran J Radiol. 2019 January; 16(1):e79333.

Published online 2018 December 29.

doi: 10.5812/iranjradiol.79333.

Research Article

Clinical and Radiological Differences Between Fistular and Non-Fistular Idiopathic Granulomatous Mastitis

Necla Eryilmaz¹, Mehmet Ali Eryilmaz², Serdar Arslan^{3,*}, Ibrahim Solak⁴, Selma Pekgor⁴, Aysegul Altunkeser³ and Ethem Omeroglu⁵

¹Department of Dermatology, K.T.O. Karatay University Medical Faculty, Konya, Turkey

²Department of General Surgery, Konya Training and Research Hospital, University of Health Science, Konya, Turkey

³Department of Radiology, Konya Training and Research Hospital, University of Health Sciences, Konya, Turkey

⁴Department of Family Medicine, Training and Research Hospital, Medical Sciences University, Konya, Turkey

⁵Department of Pathology, Konya Training and Research Hospital, University of Health Sciences, Konya, Turkey

^{*} Corresponding author: Haci Saban Mah, Meram Yeniyol Cad, No: 97 PK: 42090 Meram, Konya, Turkey. Tel: +90-3322210000, Fax: +90-3323236723, Email: arslanserdar10@gmail.com

Received 2018 May 19; Revised 2018 December 04; Accepted 2018 December 08.

Abstract

Background: Idiopathic granulomatous mastitis (IGM) is a rare and benign chronic inflammatory breast disease. The disease is usually associated with recurrent attacks and may result in the formation of fistulas. Fistula or ulceration on the skin of the breast makes it difficult to medication treatment and may necessitate extensive skin excision in patients undergoing surgery.

Objectives: This study aimed to compare the clinical and radiological findings between fistular and non-fistular idiopathic granulomatous mastitis.

Patients and Methods: The clinical and radiologic findings of 52 women with a histopathology diagnosis of idiopathic granulomatous mastitis were retrospectively evaluated. All the patients were assessed using ultrasonography and magnetic resonance imaging. Of the 52 patients, 20 underwent mammography. The findings in patients with fistular and non-fistular idiopathic granulomatous mastitis were compared.

Results: Erythema, ulceration, and nipple changes were more common in patients with fistular idiopathic granulomatous mastitis. While the most common finding in ultrasounography in fistular IGM patients were collection areas with complicated cysts consistent with abscess, the finding in non-fistular IGM patients were multiple irregularly shaped hypoechoic masses. In magnetic resonance imaging, the most common finding in fistular IGM patients was non-mass lesions with regional clustering ring enhancement, whereas the most frequent finding in non-fistular IGM patients was non-mass lesions with regional heterogeneous enhancement. There were statistically significant differences between findings of both groups.

Conclusion: There are differences in the clinical and radiologic findings of fistular and non-fistular idiopathic granulomatous mastitis. Ultrasonography and magnetic resonance imaging could be useful in identifying patients with a high risk of developing fistulas.

Keywords: Idiopathic Granulomatous Mastitis, Fistula, Ultrasonography, Magnetic Resonance Imaging

1. Background

Idiopathic granulomatous mastitis (IGM) is a rare and benign inflammatory breast disease of unknown etiology (1, 2). The clinical and radiologic findings of IGM may resemble those of breast carcinoma and can delay prompt treatment (3). IGM is usually noted during the reproductive age and in women who use oral contraceptives (4, 5). The disease is usually associated with recurrent attacks and may result in the formation of fistulas, ulceration, abscesses, erythema, and hardening of the skin (6).

Different management options may be implemented,

and include conservative approaches with close surveillance, mastectomy, wide excision, abscess drainage, and immunosuppressive therapy with corticosteroids. However, there is no consensus on the optimal treatment of IGM (7, 8). Larger inflammatory masses are more frequently detected in patients with fistula and ulceration (9). Medication treatment may be unsuccessful in these patients and more invasive treatment methods such as therapeutic mammoplasty are recommended (10). However, surgical approaches may cause repeated surgical procedures, multiple scars, nipple and breast distortion (11).

Copyright © 2018, Author(s). This is an open-access article distributed under the terms of the Creative Commons Attribution-NonCommercial 4.0 International License (http://creativecommons.org/licenses/by-nc/4.0/) which permits copy and redistribute the material just in noncommercial usages, provided the original work is properly cited.

2. Objectives

The purpose of this study was to ascertain if differences exist between fistular and non-fistular IGM with respect to clinical and radiological findings.

3. Patients and Methods

Fifty-two women with a histologic diagnosis of IGM were retrospectively investigated between February 2012 and December 2017. The study was approved by the local ethics committee and the need for informed consent was waived because of the retrospective design of the study. Other mastitis patients whose histopathologic diagnosis was not IGM, who previously underwent breast surgery, and/or who had a history of chemotherapy were excluded from the study.

All clinical evaluations were performed by a general surgeon with more than 14 years' experience in breast surgery. Breast examination was performed for all the women in order to identify palpable lumps, nipple change, erythema, fistula, and ulceration.

Breast imaging findings were classified using the terminology described in the American College of Radiology Breast Imaging report and Data System (BI-RADS) lexicon 5th edition. Ultrasonography was performed using Aplio 500 (Toshiba Medical Systems Corporation, Tokyo, Japan) and a high-frequency (12 MHz) linear array transducer. Descriptive ultrasonographic characteristics of the lesions, including margin, shape, echo pattern, posterior acoustic features, and distribution were recorded.

Mammography (with Mammomat Inspiration, Siemens, Erlangen, Germany) was performed in all patients above the age of 40 years (n = 20). Mammography data in the craniocaudal and mediolateral oblique positions were obtained. Breast density pattern and morphological features were evaluated.

Magnetic Resonance Imaging (MRI) was performed using a 1.5 Tesla System (Aera, Siemens, Erlangen Germany). Axial plane images were taken with a breast coil; T2 weighted (T2W) (repetition time [TR]/echo time [TE]: 3960/105 ms); slice thickness, 3 mm, number of excitations (NEX), 1; matrix, 512 - 85; short tau inversion recovery (STIR) (TR/TE/inversion time [TI], 4120/99/160 ms); slice thickness, 3 mm; NEX, 2; and matrix, 320 - 85. Before and after intravenous contrast-injection 6-sequential fat-suppressed 3D TI-weighted images were obtained, and subtraction was performed. The contrast agent used was gadolinium-diethylenetriamine penta-acetic acid (DTPA) (0.1 mmol/kg; Omniscan), intravenously. The contrast enhancement patterns and skin thicknesses of the lesions were evaluated. Lesion areas were drawn manually in subtracted contrast-enhanced MR image and the lesion volume was determined by multiplying the areas by the interslice gap.

All radiological findings were reviewed on a workstation (Philips Extended Brilliance Workspace; Philips Healthcare) by a radiologist with 8 years of experience in breast radiology.

The histopathology of the 52 breast lesions was confirmed using an ultrasound-guided 14-gauge core-needle (Geotek Medical, Ankara, Turkey) biopsy. All histopathology results were evaluated by a pathologist with more than 12 years of experience in breast pathology.

3.1. Statistical Analysis

Statistical analyses were performed using SAS University Edition 9.4 (SAS Institute, Cary, NC, USA). Categorical variables are presented as frequencies and percentages. Fisher exact tests were used to compare proportions. The independent samples *t*-test was used to compare continuous variables. A P value < 0.05 was considered statistically significant.

4. Results

The patients' mean age was 37.6 ± 7.4 (range 18 - 53) years. Of 52 IGM patients, fistula was detected in 19 (36.5 %), whereas no fistula was detected in 33 (63.4 %). None of the patients had a history of autoimmune disease, oral contraceptive use, or tuberculosis. All but three patients had a history of breastfeeding. At the time of presentation, two patients were in the lactation period.

The most common symptom was a palpable breast mass (86.5%). Erythema, nipple changes, and ulceration were more common in fistular IGM than in non-fistular IGM. Left-side (57.6%) involvement was more common than right-side (42.3%) involvement in all patients. Most of the patients were in the premenopausal period in both groups. The clinical findings, lesion characteristics and treatment outcomes of the patients are presented in Table 1.

Ultrasonography was performed in all patients and the most common finding was multiple irregularly shaped hypoechoic masses (44.2 %). Collection areas with complicated cysts consistent with abscess were commonly noted in patients with fistular IGM patients than in patients with

	Fistula (+) n = 19	Fistula (-) n = 33	P value
Patients			
Age (range), y	35.3±6.1(25-48)	39 ± 7.8 (18 - 53)	0.09
Breastfeeding duration (range), mo	25.9 ± 14.2 (3 - 60)	20.9 ± 13.4 (0 - 48)	0.21
Premenopausal	18 (34.6)	29 (55.7)	
Menopausal	1(1.9)	4 (7.6)	
Symptoms			0.02
Palpable mass	17 (32.6)	28 (53.8)	
Breast pain	15 (28.8)	23 (44.2)	
Erythema	8 (15.3)	3 (5.7)	
Nipple change	7(13.4)	2 (3.8)	
Ulceration	7 (13.4)	3 (5.7)	
Location of lesion			0.09
Right	5 (9.6)	17 (32.6)	
Left	14 (26.9)	16 (30.7)	
Lesion characteristics			
Lesion volume (range), mm ³	95±68 (3.4 - 270)	43.3 ± 54.9 (1.1 - 269)	0.004
Skin thickness (range), mm	3.67 ± 1.07 (2.1 - 6.3)	2.63 ± 0.73 (1.5 - 4.5)	0.0001
Unilateral axiliary adenopathy	10 (19.2)	12 (23)	0.253
Treatment outcomes			0.21
Steroid	11 (21.1)	25 (48)	
Steroid + methotrexate	2 (3.8)	4 (7.6)	
Steroid + bromocriptine	0 (0)	1(1.9)	
Surgery	6 (11.5)	3 (5.7)	

Abbreviation: SD, standard deviation; mo, month.

^aValues are expressed as No. (%) or mean \pm SD.

non-fistular IGM. Twenty-two (42.3 %) patients had moderately enlarged axiliary nodes with mild cortical thickening and preservation of the hila. Mammography was performed in 20 patients and the main finding was focal asymmetry in 6 (11.5 %) patients (Figure 1). Heterogeneously dense breast patterns were noted in 15 (28.8 %) of the 20 patients. In one patient with fistular IGM, it presented with tissue distortion and global asymmetry. Calcifications and skin thickening were not present in any of the patients. The ultrasound and mammography findings in fistular and non-fistular IGM are summarized in Table 2.

MRI was performed in all patients. The most common MRI enhancement pattern was non-mass lesions with regional heterogeneous enhancement (30.7 %). The most common MRI enhancement pattern was non-mass lesions with regional clustering ring enhancement pattern in IGM

patients with fistulas (19.2 %), whereas, the most common MRI enhancement pattern in non-fistular IGM was nonmass lesions with regional heterogeneous enhancement (23 %) (Figure 2). Lesion volumes and skin thickness were higher in fistular IGM than in non-fistular IGM, with a statistically significant difference. In the kinetic analysis, the initial enhancement pattern of IGM was classified as slow in 36 (69.2%) patients, medium in 13 (25%) patients and fast in three (5.7 %) patients. In 34 (65.3 %) patients, the timesignal intensity curve revealed gradual and progressive enhancement (Type 1), and a plateau-like pattern following early contrast enhancement (Type 2) in 18 (34.6 %). No statistically significant differences were detected between the kinetic analysis findings of fistular and and non-fistular IGM patients. The MRI findings in fistular and non-fistular IGM are presented in Table 3.

	Fistula (+) n = 19	Fistula (-) n = 33	P value
trasonography findings			0.025
Multiple irregularly shaped hypoechoic masses	7(13.4)	16 (30.7)	
Heterogeneous mass with indistinct borders	2 (3.8)	8 (15.3)	
Mass with circumscribed margin and posterior enhancement	0(0)	3 (5.7)	
Collection areas with complicated cysts consistent with abscess	9 (17.3)	3 (5.7)	
Millimetric hypoechoic mass with indistinct borders	1(1.9)	3 (5.7)	
ammography findings			1.0
No mammography	15 (29.2)	17 (32.6)	
Normal	1(1.9)	3 (5.7)	
Irregular focal mass	1(1.9)	4 (7.6)	
Focal asymmetry	1(1.9)	5 (9.6)	
Global asymmetry	1(1.9)	4 (7.6)	

Abbreviation: IGM, idiopathic granulamotous mastitis.

^aValues are expressed as No. (%).

Table 3. Magnetic Resonance Imaging Findings in Fistular and Non-Fistular IGMsup^a

	Fistula (+) n = 19	Fistula (-) n = 33	P value
Mass-like lesion with irregular border and homogenous enhancement	0(0)	1 (1.9)	
Mass-like lesion with irregular border and heterogeneous enhancement	2 (3.8)	4 (7.6)	
Mass-like lesion with round shape and rim enhancement	1 (1.9)	7(13.4)	0.019
Non-mass lesions with regional clustering ring enhancement	10 (19.2)	3 (7.6)	
Non-mass lesions with diffuse heterogeneous enhancement	2 (3.8)	6 (9.6)	
Non-mass lesions with regional heterogeneous enhancement	4 (7.6)	12 (23)	
Initial phase			0.883
Slow	14 (26.9)	22 (42.3)	
Medium	4 (7.6)	9 (17.3)	
Fast	1(1.9)	2 (3.8)	
Delayed phase (TSI curve)			1.0
Persistent	12 (23)	22 (42.3)	
Plateau	7(13.4)	11 (21.1)	
Washout	0(0)	0(0)	

Abbreviations: IGM, idiopathic granulamotous mastitis; TSI, time signal intensity curve.

^aValues are expressed as No. (%).

Thirty six (69.2%) of the patients with fistular and nonfistular IGM were treated with only steroid (10 - 20 mg prednisolone) three times a day. The maximum duration of the steroid treatment was six months. Six (11.5%) of the patients with fistular and non-fistular IGM were treated with the combination of steriod and methotrexate (7.5 to 10 mg once a week) while only 1 (1.9%) patient with nonfistular IGM was treated with the combination of steriod and bromocriptine (5 - 10 mg daily). Nine (17.3%) of the patients with fistular and non-fistular IGM who did not respond to medical treatment underwent wide surgical excision. Surgical treatment in fistular IGM patients was performed more than in non-fistular IGM patients. Complications of steroid therapy did not occur in any of the patients. Post treatment follow up was performed with clinical examination, ultrasound and mammography between 3 and 6 months. No recurrences were detected in any of the patients.

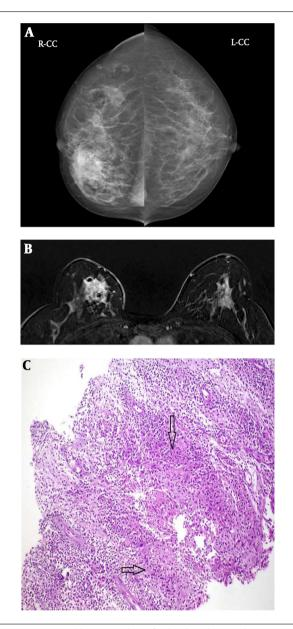

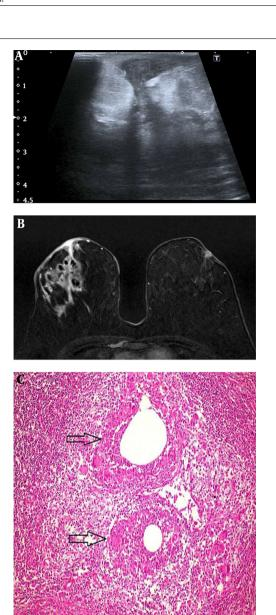

Figure 1. A 43-year-old woman with non-fistular idiopathic granulomatous mastitis of the right breast. A, Mammograms show focal asymmetric opacity; B, Subtracted contrast-enhanced magnetic resonance image shows a non-mass regional heterogeneously enhanced lesion; C, Core biopsy specimen demonstrates lobulo centric granuloma which contains neutrophils (black arrows) (Hematoxylin and Eosin [H&E] staining, $150 \times$).

5. Discussion

IGM is a rare and benign chronic inflammatory breast disease (12). Its etiology is not clear; however, local inflammatory response in the connective tissue due to the transition of the luminal secretions to the lobular breast stroma has been suggested as an etiological mechanism (13). The clinical and radiological findings of IGM usually mimic those of breast carcinoma, and the initial diagnosis is often breast carcinoma (14). Tissue sampling is still a commonly used method to differentiate these lesions (5). As the severity of the inflammation and the lesion size increase in patients with IGM, so does the frequency of ulceration and erosion in the breast tissue (9). Moreover, IGM

Figure 2. A 25-year-old woman with fistular idiopathic granulomatous mastitis of

the right breast. A, Ultrasonography image shows a hypoechoic mass with tubu-

lar extension and fistula formation; B, Subtracted contrast-enhanced magnetic res-

onance image shows non-mass lesions with regional clustering ring enhancement

and a fistula tract; C, Core biopsy specimen shows abscess formations (black arrows)

(Hematoxylin and Eosin [H&E] staining, 100×).

manifests itself as different clinical and radiological findings in each patient (12, 15-17). In this study, we presented for the first time whether there are differences between radiological and clinical findings in fistular and non-fistular granulomatous mastitis.

Symptoms of IGM usually include a palpable mass and breast pain (18). Other symptoms such as erythema, ulceration, and nipple involvement are more infrequently detected (19). IGM more frequently presents as a unilateral breast mass; the involvement of both breasts is less common (20). The majority of patients with IGM are found in the premenopausal period and have a breastfeeding history (21). In our study, the most frequent symptom in IGM patients was a palpable mass and the second most common symptom was breast pain. Erythema, ulceration, and nipple changes were observed more often in IGM patients with fistulas, and most of the patients were in the premenopausal period.

Ultrasonography is the preferred imaging method for the evaluation of breast lesions. However, the ultrasound findings of IGM vary (16, 22). In their study, Yildiz et al. and Aghajanzadeh et al. detected multiple irregular hypoechoic masses and collections with tubular connections and with fingerlike aspects as the most common ultrasound finding (16, 17). Additionally, ultrasonography is useful for detecting fluid collections or abscess cavities, sinus tracts extending to the skin surface, and enlarged axiliary lymph nodes (2, 5). In our study, the most common finding in all IGM patients was multiple irregularly shaped hypoechoic masses (44.2%). Collection areas with complicated cysts consistent with abscess, were the most common ultrasound finding in fistular IGM, and a statistically significant difference was noted between fistular and nonfistular IGM regarding ultrasound findings. However, similar results were noted in both groups in terms of enlarged axillary lymph nodes.

The mammography findings of IGM are nonspecific (23). Because most of the patients were of reproductive age, mammography could not be applied to most of these patients, and the breast density of the patients who underwent mammography had decreased mammography sensitivity. In a study, Aghajanzadeh et al. identified an irregular focal mass as the most common mammography finding in 186 IGM patients (16). In another study by Yilmaz et al. the most common mammography finding was focal asymmetry (24). In our study, we performed mammography for only 20 patients, and the most common finding was focal asymmetry. However, there were no significant differences between the mammography findings in fistular and nonfistular IGM.

IGM has a wide range of MRI enhancement patterns such as intensively and strongly enhanced irregular masses, ring enhancement, regional or diffuse enhancement, and the formation of multiple abscesses with peripheral enhancement (5, 24, 25). In previous studies, the most common enhancement patterns on MRI were a regional area of non-mass enhancement and abscess with regional enhancement (15, 25, 26). In our study, the most common MRI enhancement pattern was non-mass lesions with regional heterogeneous enhancement. However, the most common MRI enhancement pattern in fistular IGM was non-mass lesions with regional clustering ring enhancement. Yet, statistically, the thickness of the skin and the volumes of lesions were significantly higher in fistular IGM than in non-fistular IGM.

This study had some limitations. The study design was retrospective and the sample size was relatively small. Moreover, inter- and intra-observer variability were not assessed in this study.

In conclusion, there were statistically significant differences between fistular and non-fistular IGM with respect to clinical and radiological findings. Imaging methods such as ultrasonography and MRI could be useful in identifying patients with a high risk of developing fistulas.

Footnotes

Authors' Contributions: Study concept and design: Necla Eryilmaz, Mehmet Ali Eryilmaz, and Serdar Arslan; analysis and interpretation of data: Ibrahim Solak, Selma Pekgor, Aysegul Altunkeser, and Ethem Omeroglu; drafting of the manuscript: Necla Eryilmaz, and Serdar Arslan; critical revision of the manuscript for important intellectual content: Mehmet Ali Eryilmaz, Serdar Arslan, Ibrahim Solak, Aysegul Altunkeser, Ethem Omeroglu, and Necla Eryilmaz; statistical analysis: Selma Pekgor, Ibrahim Solak, and Aysegul Altunkeser

Conflict of Interests: The authors declare that they have no conflict of interest.

Ethical Considerations: The study was approved by the local ethics committee and the need for informed consent was waived because of the retrospective design of the study (29016/302).

Financial Disclosure: None declared.

Funding/Support: The authors declare that no grants or funds were received.

References

- Ozel L, Unal A, Unal E, Kara M, Erdogdu E, Krand O, et al. Granulomatous mastitis: Is it an autoimmune disease? Diagnostic and therapeutic dilemmas. *Surg Today*. 2012;42(8):729–33. doi: 10.1007/s00595-011-0046-z. [PubMed: 22068681].
- Gautier N, Lalonde L, Tran-Thanh D, El Khoury M, David J, Labelle M, et al. Chronic granulomatous mastitis: Imaging, pathology and management. *Eur J Radiol.* 2013;82(4):e165–75. doi: 10.1016/j.ejrad.2012.11.010. [PubMed: 23200627].
- Lai EC, Chan WC, Ma TK, Tang AP, Poon CS, Leong HT. The role of conservative treatment in idiopathic granulomatous mastitis. *Breast J.* 2005;11(6):454–6. doi: 10.1111/j.1075-122X.2005.00127.x. [PubMed: 16297091].
- Aldaqal SM. Idiopathic granulomatous mastitis. Clinical presentation, radiological features and treatment. Saudi Med J. 2004;25(12):1884-7. [PubMed: 15711659].
- Hovanessian Larsen LJ, Peyvandi B, Klipfel N, Grant E, Iyengar G. Granulomatous lobular mastitis: Imaging, diagnosis, and treatment. *AJRAm J Roentgenol*. 2009;**193**(2):574–81. doi: 10.2214/AJR.08.1528. [PubMed: 19620458].
- Tuli R, O'Hara BJ, Hines J, Rosenberg AL. Idiopathic granulomatous mastitis masquerading as carcinoma of the breast: a case report and review of the literature. *Int Semin Surg Oncol.* 2007;4:21. doi: 10.1186/1477-7800-4-21. [PubMed: 17662130]. [PubMed Central: PMC1949402].
- Kok KY, Telisinghe PU. Granulomatous mastitis: Presentation, treatment and outcome in 43 patients. *Surgeon*. 2010;8(4):197–201. doi: 10.1016/j.surge.2010.02.002. [PubMed: 20569938].
- Sakurai K, Fujisaki S, Enomoto K, Amano S, Sugitani M. Evaluation of follow-up strategies for corticosteroid therapy of idiopathic granulomatous mastitis. *Surg Today*. 2011;**41**(3):333-7. doi: 10.1007/s00595-009-4292-2. [PubMed: 21365412].
- Altintoprak F, Kivilcim T, Yalkin O, Uzunoglu Y, Kahyaoglu Z, Dilek ON. Topical steroids are effective in the treatment of idiopathic granulomatous mastitis. *World J Surg.* 2015;**39**(11):2718–23. doi: 10.1007/s00268-015-3147-9. [PubMed: 26148520].
- Ahmed YS, Abd El Maksoud W. Evaluation of therapeutic mammoplasty techniques in the surgical management of female patients with idiopathic granulomatous mastitis with mild to moderate inflammatory symptoms in terms of recurrence and patients' satisfaction. *Breast Dis.* 2016;**36**(1):37–45. doi: 10.3233/BD-150198. [PubMed: 27177342].
- Li S, Grant CS, Degnim A, Donohue J. Surgical management of recurrent subareolar breast abscesses: Mayo Clinic experience. *Am J Surg.* 2006;**192**(4):528–9. doi: 10.1016/j.amjsurg.2006.06.010. [PubMed: 16978967].
- Handa P, Leibman AJ, Sun D, Abadi M, Goldberg A. Granulomatous mastitis: Changing clinical and imaging features with imageguided biopsy correlation. *Eur Radiol.* 2014;24(10):2404–11. doi: 10.1007/s00330-014-3273-z. [PubMed: 24962828].
- Pluguez-Turull CW, Nanyes JE, Quintero CJ, Alizai H, Mais DD, Kist KA, et al. Idiopathic granulomatous mastitis: Manifestations at multi-

modality imaging and pitfalls. *Radiographics*. 2018;**38**(2):330–56. doi: 10.1148/rg.2018170095. [PubMed: 29528819].

- Cho SH, Park SH. Mimickers of breast malignancy on breast sonography. J Ultrasound Med. 2013;32(11):2029–36. doi: 10.7863/ultra.32.11.2029. [PubMed: 24154908].
- Ozturk M, Mavili E, Kahriman G, Akcan AC, Ozturk F. Granulomatous mastitis: Radiological findings. *Acta Radiol.* 2007;48(2):150–5. doi:10.1080/02841850601128975. [PubMed: 17354134].
- Aghajanzadeh M, Hassanzadeh R, Alizadeh Sefat S, Alavi A, Hemmati H, Esmaeili Delshad MS, et al. Granulomatous mastitis: Presentations, diagnosis, treatment and outcome in 206 patients from the north of Iran. *Breast.* 2015;24(4):456–60. doi: 10.1016/j.breast.2015.04.003. [PubMed: 25935828].
- Yildiz S, Aralasmak A, Kadioglu H, Toprak H, Yetis H, Gucin Z, et al. Radiologic findings of idiopathic granulomatous mastitis. *Med Ultrason*. 2015;**17**(1):39–44. doi: 10.11152/mu.2013.2066.171.rfm. [PubMed: 25745656].
- Skandarajah A, Marley L. Idiopathic granulomatous mastitis: A medical or surgical disease of the breast? ANZ J Surg. 2015;85(12):979–82. doi: 10.1111/ans.12929. [PubMed: 25424519].
- Seo HR, Na KY, Yim HE, Kim TH, Kang DK, Oh KK, et al. Differential diagnosis in idiopathic granulomatous mastitis and tuberculous mastitis. *J Breast Cancer*. 2012;15(1):111–8. doi: 10.4048/jbc.2012.15.1.111. [PubMed: 22493637]. [PubMed Central: PMC3318162].
- Akcan A, Akyildiz H, Deneme MA, Akgun H, Aritas Y. Granulomatous lobular mastitis: A complex diagnostic and therapeutic problem. *World J Surg.* 2006;**30**(8):1403–9. doi: 10.1007/s00268-005-0476-0. [PubMed: 16847715].
- Patel RA, Strickland P, Sankara IR, Pinkston G, Many WJ, Rodriguez M. Idiopathic granulomatous mastitis: Case reports and review of literature. J Gen Intern Med. 2010;25(3):270–3. doi: 10.1007/s11606-009-1207-2. [PubMed: 20013067]. [PubMed Central: PMC2839326].
- Boufettal H, Essodegui F, Noun M, Hermas S, Samouh N. Idiopathic granulomatous mastitis: A report of twenty cases. *Diagn Interv Imaging*. 2012;93(7-8):586–96. doi: 10.1016/j.diii.2012.04.028. [PubMed: 22677299].
- Han BK, Choe YH, Park JM, Moon WK, Ko YH, Yang JH, et al. Granulomatous mastitis: Mammographic and sonographic appearances. *AJR Am J Roentgenol.* 1999;**173**(2):317–20. doi: 10.2214/ajr.173.2.10430126. [PubMed: 10430126].
- Yilmaz E, Lebe B, Usal C, Balci P. Mammographic and sonographic findings in the diagnosis of idiopathic granulomatous mastitis. *Eur Radiol.* 2001;11(11):2236–40. doi: 10.1007/s003300100965. [PubMed: 11702165].
- Aslan H, Pourbagher A, Colakoglu T. Idiopathic granulomatous mastitis: Magnetic resonance imaging findings with diffusion MRI. *Acta Radiol.* 2016;57(7):796–801. doi: 10.1177/0284185115609804. [PubMed: 26508792].
- Dursun M, Yilmaz S, Yahyayev A, Salmaslioglu A, Yavuz E, Igci A, et al. Multimodality imaging features of idiopathic granulomatous mastitis: Outcome of 12 years of experience. *Radiol Med.* 2012;**117**(4):529–38. doi: 10.1007/s11547-011-0733-2. [PubMed: 22020426].