Aortocoronary Dissection during Diagnostic Coronary Angiography: Treatment with Multiple Stenting of the Coronary Artery

A Ghaemian, R Jalalian

Cardiovascular Department, Mazandaran University of Medical Sciences, Sari, Iran

Catheter-induced combined coronary artery- ascending aorta dissection following diagnostic coronary angiography is rare. Localized aortic dissection has been treated by stenting the coronary artery and sealing the entry point. We describe a very long spiral right coronary artery dissection extending to the ascending aorta during coronary angiography. The dissection was limited to the proximal 35mm of the ascending aorta evaluated by Transesophagial echocardiography and was successfully treated by multiple stenting of the right coronary artery including the entry point of the aortic dissection which was monitored by means of echocardiography.

Key words: Dissection, Coronary Artery Angiography, Multiple Stenting

Introduction

A ortic dissection is a rare complication of coronary angiography and angioplasty,1-5 with a frequency of about 0.02%.6 Aortic dissection can lead to serious complications, such as myocardial infarction or sudden cardiac death. Most described cases occurred during angiography and angioplasty of the right coronary artery (RCA). 1,7,8 The morphological and structural differences between right and left coronary arteries may explain the fact that left aortic sinus is less prone to iatrogenic dissection.9 Some right coronary artery dissections with retrograde extension to the right coronary sinus were treated by coronary artery bypass grafting with repaired of the aortic dissection, 10 some just stented the right coronary artery and monitored the aortic dissection by means of transesophageal echocardiography (TEE),¹¹ while others implanted coronary stents to maintain coronary blood flow before surgery and repairing aortic dissection surgically. In addition, to ensure the distal right coronary blood flow an aortocoronary bypass graft was implanted during surgery.12 In our patient the aortic dissection was limited to the ascending aorta and treated the right coronary artery dissection by stenting and monitoring the aortic dissection by TEE.

Correspondence:

R Jalalian

Cardiovascular Department, Mazandaran University of Medical Sciences, Sari, Iran.

Cell: +98-9126587969 Fax: +98-1512224002 Email: fatemehzahrahospital@yahoo.com

Case Report

Our patient was a 46-year-old female visited because of exertional chest pain. She had no history of diabetes mellitus, hypertension or smoking. She only had hypercholestrolemia and was on 20 mg daily atorvastatin. Her sister had sudden death at 51 years without any definite diagnosis. The patient had no abnormality on physical examination. Electrocardiography (ECG) was normal and echocardiography showed no regional wall motion abnormality. During exercise tolerance test, patient had angina and ST segment depression in inferolateral leads, requiring diagnostic coronary angiography. Coronary angiography was performed using left and right Judkins coronary catheters (Cordis, Jonson and Jonson, USA). Her left coronary circulation was normal. Right coronary catheter was easily engaged in right coronary sinus and initial testing showed no abnormality. However, during first injection for obtaining image, a spiral dissection was seen from ostium of the right coronary artery extending to its distal part with staining in right coronary sinus (Fig. 1), and followed shortly by patients experiencing a severe sustained chest pain. ECG showed ST segment elevation in inferior leads and then her rhythm indicated complete heart block with systolic blood pressure falling to 40 mmHg.

Immediately, a temporary pacemaker was used for the patient and the diagnostic catheter was changed to a guiding right Judkins. We stented the RCA distally with 3 long overlapping stents. An additional stent covering the ostium of RCA and

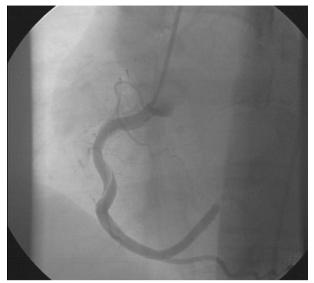

Figure 1. Spiral dissection of the Right Coronary Artery from Ostium to distal portion

extending about 2 mm into the right coronary sinus was placed to seal the entrance point of aortic dissection. During the procedure we noticed that the line of aortic dissection was propagated retrogradely involving the ascending aorta (Fig. 2, 3). At this point we performed TEE in the cath lab to monitor the size and extension of aortic dissection (Fig. 4). The dissection of aorta was limited to about 35mm of the proximal part of ascending aorta, and the false lumen had no flow evaluated by color flow Doppler. We therefore decided to manage the patient medically. The patient was transferred to intensive care unit. Her rhythm was converted to sinus rhythm after about 4 hours. Her hemodynamic condition became stable and repeat transthoracic echocardiography showed mild left ventricular dysfunction (ejection fraction about 45%) without any evidence of pericardial effusion or extension of the dissection. TEE was performed after 24 hours and found no further abnormality. The patient's general condition improved significantly, but CPK-MB isoenzyme increased to 6 times the normal level. The patient was discharged from hospital after about 6 days and following about 3 months she is doing well

Discussion

Catheter-induced coronary dissection is rare but potentially life threatening complication. Although the reported incidence of coronary dissection involving the aortic root was 0.02% for diagnostic angiography (6), it was 0.07 for coronary angioplasty cases.¹³ The mechanism by which dissection of the right coronary artery occurs more frequently than the left is not clear.^{1,3,4,14} In histological and structural

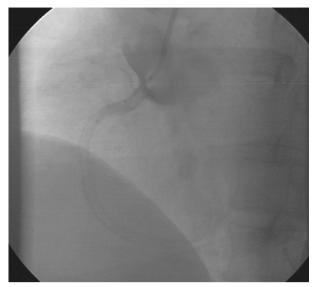

Figure 2. Beginning of retrograde extension of coronary dissection into the Aorta

study morphological and structural differences between right and left sides were explained denoting left aortic sinus to be more resistant to traction and so less prone to iatrogenic dissection.9 These major differences were due to the greater diameter of the left coronary artery than the right, the acute angle between left coronary artery and the ascending aorta, compared to nearly right angle for right coronary artery, and finally because of larger number of smooth muscle cells and collagen type-1 fibers covering the periostal wall and sinotubular junction of the left coronary artery.9 Aortic dissection occurs when a hematoma develops within the aortic media and may have some predisposing conditions such as hypertension, Marfan syndrome, congenital unicuspid and bicuspid aortic valves.15 In our case, the patient did not have any of these conditions. The incidence of iatrogenic aortic dissection in the setting of acute myocardial infarction (AMI) has been reported to be higher compared to elective procedures.5 Our patient underwent elective coronary angiography and not after AMI. A classification for combined coronary artery- ascending aorta dissection has been described which could be a guideline for management of the patients. 5 Class 1 is a focal dissection restricted to the coronary cusp, and class 2 extends retrogradely to the ascending aorta but <40mm. Class 3 extends >40mm to the ascending aorta. Most class 1, 2 patients were successfully managed with stenting of the coronary dissection entry point whereas class 3 patients required surgical repair, but with high mortality.5 The dissection of the ascending aorta of our patient evaluated by

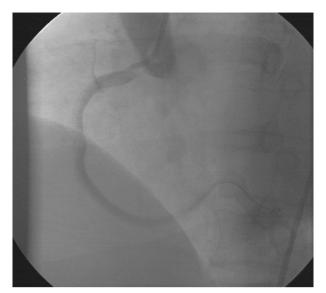

Figure 3. Extension of the Aortic dissection

TEE was up to 35 mm and after stenting of the entry point of the dissection which was illustrated by TEE, did not progress. We therefore believe that in regard to such fateful events the availability of TEE in the cath lab can be very helpful for making a decision.

References

- 1 Yip HK, Wu CJ, Yeh KH, Hang CL, Fang CY, Hsieh KY, et al. Unusual complication of retrograde dissection to the coronary sinus of valsalva during percutaneous revascularization: a single-center experience and literature review. *Chest* 2001;119:493-501. [11171728]
- 2 Seifein HB, Missari JC, Warner MF. Coronary stenting for aorto-coronary dissection following balloon angioplasty. *Catheter Cardiovasc Diagn*. 1996;38:222-5. [8776535]
- 3 Antoniucci D, Valenti R, Moschi G, Trapani M, Bolognese L, Dovellini EV, et al. Dissection of the aortic sinus of Valsalva complicating coronary catheterization: cause, mechanism, evolution and management. *Catheter Cardiovasc Diagn*1998;43:273-9. [11066104]
- 4 Bapat VN, Venn GE. A rare case of aortocoronary dissection following percutaneous transluminal coronary angioplasty: successful treatment using offpump coronary artery bypasses grafting. Eur J Cardiothorac Surg 2003;24:312-4. [12895633]
- 5 Dunning DW, Kahn JK, Hawkins ET, O'Neil WW. Iatrogenic coronary dissections extending into and involving the aortic root. *Cathet Cardiovasc Intervent* 2000;51:387-93. [11108666]
- 6 Vega MR. Aortic dissection: exceedingly rare complication of coronary angioplasty. Cathet Cardiovasc Diagn 1997;42:416. [9408626]
- 7 Wyman RM, Safin RD, Portway V, Skillman JJ, McKay RG, Baim DS. Current complications of diagnostic and therapeutic cardiac catheterization. *J Am Coll Cardiol* 1988;12:1400-6. [2973480]
- 8 Ahmed AAM, Mahadevan VS, Webb SW, MacGowan SW. Glue aortoplasty repair of aortic dissection after coronary angioplasty. Ann Thorac Surg 2001;72:922-4. [11565687]

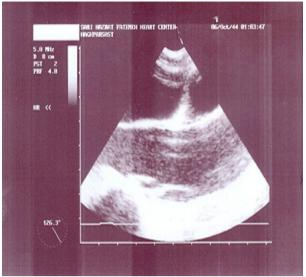

Figure 4. Trans Esophageal Echo (TEE) showing the extension of the dissection into the ascending Aorta

Acknowledgement

This work was financially supported by Vice Chancellor for Research of Sari University of Medical Science. The authors declare that they have no conflicts of interest.

- 9 Lopez-Minguez JR, Climent V, Yen-Ho S, Gonzalez-Fernandez R, Nogales-Asensio JM, Sanchez-Quintana D. Structural features of sinus of valsalva and the proximal portion of the coronary arteries: their relevance to retrograde aortocoronary dissection. *Rev Esp Car*diol 2006;**59**:696-702. [16938212]
- 10 Darwazah AK, Aloul J, Abu Sham'a RA, Eida M, Ismail H. Iatrogenic right coronary artery dissection with retrograde extension to the right coronary sinus. J Card Surg 2008;23:177-9. [18304141]
- 11 Maiello L, La Marchesina U, Presbitero P, Faletra F. Iatrogenic aortic dissection during coronary intervention. *Ital Heart J* 2003;4:419-22. [12898808]
- 12 Rangel-Abundis A, Basave-Rojas MN, Albarran-Lopez H. Iatrogenic dissection of the right coronary artery and the ascending aorta secondary to endoluminal angioplasty. A case report. Cir Cir 2005;73:207-10. [16091161]
- 13 Carter AJ, Brinker JA. Dissection of the ascending aorta with coronary angioplasty. Am J Cardiol 1994;73:922-3. [8184828]
- 14 Januzzi JL, Sabatine MS, Eagle KA, Evangelista A, Bruckman D, Fattori R, et al. Iatrogenic aortic dissection. Am J Cardiol 2002;89:623-6. [11867057]
- 15 Spittel PC, Spittel JA, Joyce JW, Tajik AJ, Edwards WD, Schaff HV, et al. Clinical features and differential diagnosis of aortic dissection: Experience 236 cases (1980-90). Mayo Clin Proc 1993;68:642-51. [8350637]