Published online 2018 October 2.

Case Report

The First Report of Cerebral Nocardiosis Caused by *Nocardia terpenica* Together With *Exiguobacterium profundum* Bacteremia

Niya Hu¹, Wei Zou¹, Qingming Cai², Yanling Liu¹, Kaisen Chen¹, Ming Li¹, Yongming Tan¹, Qing Zhu¹ and Lingbing Zeng^{1,*}

¹The First Affilated Hospital of Nanchang University, Nanchang, China ²Nanchang University, Nanchang, China

Corresponding author: The First Affilated Hospital of Nanchang University, Nanchang, China. Tel: +86 18970807431, Email: lingbing_zeng@163.com

Received 2018 April 20; Revised 2018 August 15; Accepted 2018 August 23.

Abstract

Introduction: With the widespread use of antibiotics and increasing number of immunocompromised patients, many rare bacterial infections have become increasing. Recently, only a few cases showed central nervous system (CNS) nocardiosis and *Exiguobacterium* bacteremia. However, the case that CNS nocardiosis together with *Exiguobacterium* bacteremia has never been reported. **Case Presentation:** The patient was admitted to a tertiary hospital with CNS infection symptoms. Cerebrospinal fluid and blood were both sent to culture. Pathogens were both isolated from cerebrospinal fluid and blood, following 16s rRNA sequencing, which were finally identified as *Nocardia* and *Exiguobacterium* species.

Conclusions: It is the first reported case of CNS *Nocardia terpenica* infection in a patient without abscess formation in the CNS. Additionally, this patient also had a complex infection involving *Exiguobacterium profundum* bacteremia.

Keywords: Nocardiosis, Nocardia, Meningitis, Bacteremia

1. Introduction

Central nervous system (CNS) infection is a major cause of morbidity and mortality in chronically immunosuppressed patients. Bacteria, viruses, fungi, and parasites are the main culprit pathogens. Conventional bacterial CNS infections were almost secondary to bacteremia (1). *Nocardia* is a kind of rod-shaped, catalase-positive bacterium, and variable by Gram stain. It belongs to partially acid-fast bacteria. *Nocardia* contains a total of 85 species, including non-pathogenic and pathogenic strains (2). *Nocardia* species are rarely found in CNS infections; however, they are generally known to cause cutaneous, pulmonary, or systemic nocardiosis. Brain abscess is the main clinical manifestation of CNS nocardiosis with bad prognosis.

To date, CNS nocardiosis was reported to be caused by *Nocardia asteroides*, *N. farcinica*, *N. otitidiscaviarum*, and *N. paucivorans*. The strain of *N. terpenica* was first isolated from a patient with lung nocardiosis in Japan (3); however, it has not been found in cerebrospinal fluid (CSF). In addition, CNS nocardiosis, together with bacteremia, is rare, especially when the bacteremia is caused by a kind of rare species, such as *Exiguobacterium* spp. *Exiguobacterium* spp. belongs to Gram positive bacillus, and was first described

in 1983 by Collins et al. (4). It is a group of coryneform, facultative anaerobic bacteria. A few cases of *Exiguobacterium* bacteremia and skin infection were reported before (5-9), due to its low pathogenic potential. In our case, we identified *Exiguobacterium profundum*, which has not been isolated from the bacteremia patients before. Although CNS nocardiosis, together with *Exiguobacterium* bacteremia is unusual, the complex infection would be fatal. Therefore, we would like to share the case that we hope could provide useful information for future diagnosis and treatment.

2. Case Presentation

A 53-year-old female was admitted into the department of infectious diseases in our hospital on June 6th, 2017, after a fever of over 41°C for 20 days and obnubilation for half a day. This patient had a history of nephrotic syndrome for more than two years, and had been taking prednisone for the past one year (started with 50 mg/day, then gradually decreased to 27.5 mg/day until recently. Four days before her admission prednisone was withdrawn. Besides, this patient also had a long history of diabetes and had been taking oral hypoglycemic agents to manage her high

Copyright © 2018, Author(s). This is an open-access article distributed under the terms of the Creative Commons Attribution-NonCommercial 4.0 International License (http://creativecommons.org/licenses/by-nc/4.0/) which permits copy and redistribute the material just in noncommercial usages, provided the original work is properly cited.

blood glucose level; however, the management was undesirable. Physical examination showed a rigid neck and positive Brudzinskin, Kernig, and Barbinski sign.

Some whitish stuff was seen attached to the surface of her tongue, and pharyngeal swab revealed a few hypha and spores, and Gram (-) rods (1+). Lab tests indicated an elevated level of WBC count (14.31 \times 10⁹ /L with neutrophil % 80%[†]), PCT (1.79 ng/mL[†]), CRP (113 mg/L[†]), and ESR (107 mm/h⁺) suggesting bacterial infection. Biochemistry panel of her CSF after admission exhibited a glucose level of 4.09 mol/L \downarrow (< 1/3 of her concomitant blood glucose level), chloride of 114.9 mmol/LL, and protein level of 1882 mg/L⁺. Computed tomography (CT) scans of her chest only showed a small amount of effusion in both sides of the chest cavities without other obvious indications of pulmonary infection. A head MRI scan without contrast was normal. With these results, tuberculous meningitis was empirically considered, and diagnostic treatment regimen was prescribed on June 9th including moxifloxacin (0.4 g i.v. QD), isoniazid (600 mg i.v./300 mg PO, QD), rifampicin (450 mg PO, QD), pyrazinamide (500 mg PO, TID), and ethambutol (750 mg PO, QD). However, after one week's anti-TB treatment, this patient's condition and CSF parameters didn't show any sign of improvement (Figure 1).

Meanwhile, blood and CSF specimens were inoculated for both aerobic and anaerobic bacterial culture (automated blood culture system, BD BACTECTM FX). After three days' incubation, aerobic blood culture showed a positive alarm. To further identify the bacterium, blood agar (BA, OXOID), chocolate agar (CA, OXOID), and MacConkey agar (MA, OXOID) was used for subculture at 35°C, 5% CO₂ atmosphere. A total of 24 hours later, wet and yellowish colonies were observed in BA plates. A Gram positive bacillus was found via Gram staining. Although both biochemical reactions and mass spectrometry failed to identify the species of this bacillus, 16s rDNA sequencing (forward primer 27f-5'AGAGTTTGATCCTGGCTCAG3'; reverse primer 1492r-5'GGTTACCTTGTTACGACTT3') indicated a high identity (> 98%) to E. profundum (Figure 2D, E, F). Therefore, teicoplanin (0.4 g i.v. for the first three times, Q12h, followed by 0.4 g i.v. QD) was added to the treatment regimen on June 13th.

Interestingly, the CSF culture was alarmed at day 5 after inoculation. With the same methods as above, an irregularly shaped colony with a slightly serrated border was observed in BA and CA plates after 48 hours' culture, and white aerial hyphae grew out from these colonies after another 3 to 4 days' incubation at 35° C, 5% CO₂ atmosphere. Colonies were further examined by Gram and fast-acid staining and Gram positive, partially-acidfast branched rods were identified. In combination of *terpenica* was further confirmed by 16s rDNA sequencing (Figure 2A, B, and C). In addition, this isolate was found to be susceptible to a wide range of antimicrobial agents including amikacin, amoxicillin-clavalomic acid, ceftriaxone, ciprofloxacin, imipenem, linezolid, TMP-SMX, cefepine, cefotaxime, and gentamicin (10). At this point, the diagnosis was amended to no-cardiosis meningitis together with *E. profundum* bacteremia. Accordingly, the treatment regimen was adjusted

teremia. Accordingly, the treatment regimen was adjusted to meropenem (2 g, i.v. Q8h) and amikacin (0.4 g, i.v. QD) in combination with sulfamethoxazole and trimethoprim (SMZ-TMP, 2 pills PO BID, each pill contains 80 mg of TMZ and 400 mg of SMZ) on June 16th. At this point, lumber puncture was repeated and CSF routine and biochemistry panel did suggest CNS bacterial infection (glucose 2.63 mmol/L, < 1/3 of her concomitant blood glucose level, chloride 116.3 mmol/L, protein 1762 mg/L). After adjusting antibiotic treatment regimen, this patients' condition began to improve and her temperature gradually decreased, however, it lingered around 38°C. On June 24th, eight days after the start of meropenem and amikacin, this patient still had a fever of 38°C, treatment regimen was then adjusted to linezolid (600 mg i.v. Q12h) and SMZ-TMP (5 pills/day) in combination of fluconazole (200 mg, i.v. QD).

the morphology of colonies and the staining results, es-

pecially the partially-acid fast staining results, the diag-

nosis of Nocardia species infection was made. Nocardia

The reason why fluconazole was added is that Candida albicans was isolated from sputum (June 17th), urine (June 21st) and deep venous catheter (June 24th). This patient responded very well to this regimen change and her temperature returned to normal the next day after the start of the new treatments. With time going by, she didn't have a fever anymore and became better. Fluconazole was used for two weeks and was withdrawn on July 7th. Before she was discharged another lumber puncture was conducted and CSF parameters were significantly improved as shown by normal glucose (2.74 mmol/L, concomitant blood glucose level 4.52 mmol/L), chloride (122.1 mmol/L), and decreased protein level (942 mg/L). SMZ-TMP (5 pills/day) and linezolid (600 mg PO, BID) was prescribed for continuing treatment after discharge and follow-up was scheduled for this patient in the clinic.

3. Discussion

Complex infection with multiple different pathogens in different locations of the body, especially one of the pathogens being a rare one, often poses the victim to an increased risk of mortality. Here, we presented a case of *N. terpenica* meningitis together with *E. profundum* bacteremia. Fortunately, our patient was eventually recov-

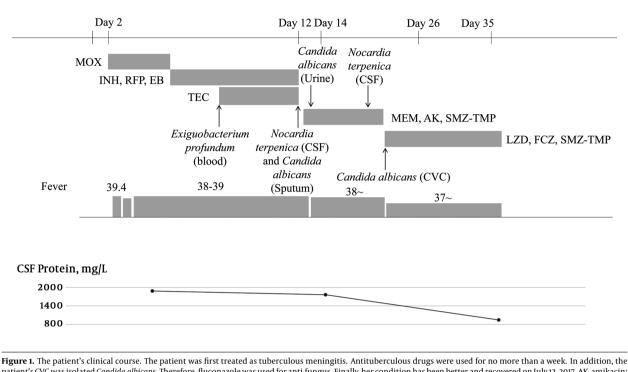

patient's CVC was isolated *Candida albicans*. Therefore, fluconazole was used for anti-fungus. Finally, her condition has been better and recovered on July 12, 2017. AK, amikacin; CVC, central venous catheter; EB, ethambutol; FCZ, fluconazole; INH, isoniazid; LZD, linezolid; MEM, meropenem; MOX, moxifloxacin; RFP, rifampin; SMZ-TMP, sulfamethoxazole and trimethoprim; TEC, teicoplanin.

ered. *Nocardia* species are aerobic actinomycetes existing in soil, sand, and dust. The bacteria could form irregular branching colonies in agar, and are characterized as Grampositive, partially-acid-fast branched bacillus. Nocardiosis commonly occurs in lung, skin, and CNS. Immunocompromised patients, especially those with deficient cellmediated immunity such as patients with AIDS or lymphoma and those having long-term immune suppressive therapy are very susceptible to *Nocardia* species infection.

Nocardiosis can also be seen in diabetic patients and those taking long-term broad spectrum antibiotics (11, 12). Previous reports indicated that brain abscess was found in a majority of patients with CNS nocardiosis and the mortality of CNS nocardiosis was high reaching 30% - 50% (13-15). Trimethoprim-sulfamethoxazole, minocycline, amikacin, imipenem, and cefotaxime are the most frequently used antibiotics for the disease. Our patient first received SMZ-TMP, meropenem, and amikacin. Although her condition was improved and temperature was decreased, her fever was not completely gone and lingered around 38°C. When we changed the regimen into linezolid and SMZ-TMP in combination of fluconazole, the fever was gone and she was on the way to recovery.

There were several issues here worth of discussion. First, since the in vitro drug susceptibility test indicates that the *N. terpenica* isolate is sensitive to SMZ-TMP, meropenem, and amikacin, will continuation of this regimen also recover our patient considering Nocardia species are slow growing bacterial? Secondly, is Candida albicans infection the last straw contributing to the fever this patient had left after anti-nocardiosis therapy? Third, is linezolid more potent than meropenem and amikacin in vivo against CNS infection of *N. terpenica* in our patient? Since this is a single isolated case, answers to the above questions will probably never be acquired. The desirable duration of antibiotic therapy for nocardiosis remains inconclusive. It is suggested that patients with nocardiosis, especially those immunocompromised patients, should receive appropriate antibiotic treatment for the duration varying from 6 to 12 months. CNS nocardiosis will normally need a longer time to clear the infection.

The brain abscess that is found in nocardiosis meningitis may contribute to the high mortality rate in affected patients. Interestingly, no abscess was found in our patient, which may be one of the reasons of her survival. An early start of anti-tuberculosis therapy is probably another reason of her survival. Due to a high prevalence of tuberculosis in China and tuberculosis meningitis-like change of her CSF from her first lumber puncture after admission, this patient started the regimen against tuberculous meningi-

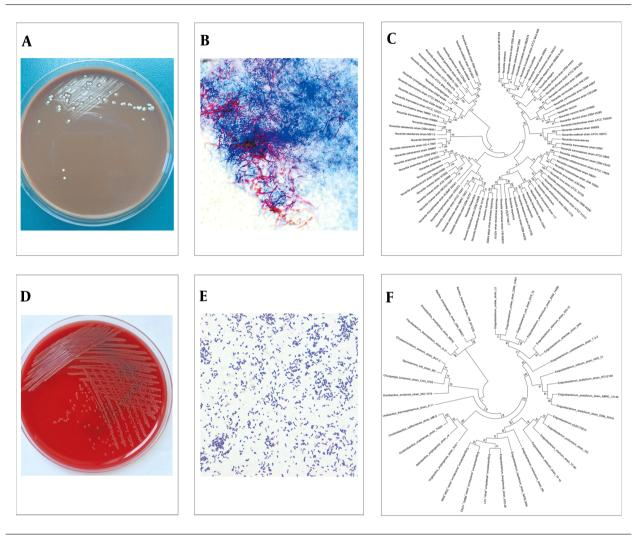

Figure 2. Characteristics of Nocardia terpenica and Exiguobacterium profundum. A and D, N. terpenica, and E. profundum colonies on CA and BA. B, Fast-acid stain for N. terpenica. E, Gram stain for E. profundum. C and F, Phylogenic trees of N. terpenica and E. profundum.

tis empirically. Although there is no evidence suggesting that anti-tuberculosis drugs could be used for the treatment of nocardiosis, it was possible that these drugs, especially moxifloxacin could inhibit the growth of *Nocardia* in the CNS.

Absence of abscess formation and relatively benign clinical course in our patient may suggest that *N. terpenica* is not a very virulent strain of *Nocardia* species, which may be explained by the finding that evolutionarily *N. terpenica* is far away from those highly virulent strains such as *N. asteroides*, *N. farcinica*, *N. otitidiscaviarum*, and *N. paucivorans* (Figure 2C) (16, 17). It has been pointed out that *Nocardia* meningitis is difficult to diagnose due to the fact that CNS nocardiosis is relatively infrequently seen in clinics; in addition, *Nocardia* species grow very slowly making the diagnosis be missed sometimes. In our case the same *Nocardia* strain was isolated twice from the CSF samples of two different time points, suggesting the patients that are highly suspicious of *Nocardia* species infection have a longer incubation time of their specimen than standard bacterium culture is needed.

Exiguobacterium is a Gram positive bacillus belonging to Firmicutes. It was first described by Collins et al., when it was isolated from an alkaline potato processing plant (4). In 2007, Pitt et al. reported that *E. aurantiacum* was isolated from the blood of six patients, and among these six patients three were diagnosed with myeloma (8), suggesting that *Exiguobacterium* could cause bacteremia in immunocompromised patients, as is shown in our case.

3.1. Conclusions

In conclusion, it is the first reported case of CNS *N. terpenica* infection in a patient without abscess formation in the CNS. Additionally, this patient also had a complex infection involving *E. profundum* bacteremia. In this case, not only is treatment information provided, our data emphasize the importance of applying molecular biology methods in the diagnosis of pathogen infection is also provided. The accession numbers are: *N. terpenica* (MF417548) and *E. profundum* (MF423088)

Footnotes

Authors' Contribution: Niya Hu and Wei Zou contributed equally in this work.

Financial Disclosure: The authors declare that the research was conducted in the absence of any commercial or financial relationships that could be construed as a potential conflict of interest.

Funding/Support: This study was supported by the National Natural Science Foundation of China (No. 31660035, 81460300 and 81660279), the Science and Technology Foundation of Jiangxi province (20151BAB205059, 20151BAB205062, 20161ACB21016, 2017ACB20003 and 20171BCB23088), the science and technology plan projects of Health and Family Planning Commission of Jiangxi province (20155115), and the startup funding for the scholars studying and coming back from abroad from Ministry of Education, P.R.C.

References

- 1. Hooper DC, Pruitt AA, Rubin RH. Central nervous system infection in the chronically immunosuppressed. *Medicine*. 1982;**61**(3):166–88. doi: 10.1097/00005792-198205000-00004.
- Ryan KJ, Ray CG, Sherris JC. Sherris medical microbiology: An introduction to infectious diseases. McGraw-Hill; 2004.
- Hoshino Y, Watanabe K, Iida S, Suzuki S, Kudo T, Kogure T, et al. Nocardia terpenica sp. nov., isolated from Japanese patients with nocardiosis. *Int J Syst Evol Microbiol*. 2007;57(Pt 7):1456–60. doi: 10.1099/ijs.0.64695-0. [PubMed: 17625175].
- Collins MD, Lund BM, Farrow JAE, Schleifer KH. Chemotaxonomic study of an alkalophilic bacterium, Exiguobacterium aurantiacum gen. nov., sp. nov. *Microbiology*. 1983;**129**(7):2037-42. doi: 10.1099/00221287-129-7-2037.

- Cheng A, Liu CY, Tsai HY, Hsu MS, Yang CJ, Huang YT, et al. Bacteremia caused by Pantoea agglomerans at a medical center in Taiwan, 2000-2010. *J Microbiol Immunol Infect.* 2013;46(3):187–94. doi: 10.1016/j.jmii.2012.05.005. [PubMed: 22841622].
- Kenny F, Xu J, Millar BC, McClurg RB, Moore JE. Potential misidentification of a new Exiguobacterium sp. as Oerskovia xanthineolytica isolated from blood culture. *Br J Biomed Sci.* 2006;63(2):86. [PubMed: 16872001].
- Keynan Y, Weber G, Sprecher H. Molecular identification of Exiguobacterium acetylicum as the aetiological agent of bacteraemia. *J Med Microbiol.* 2007;56(Pt 4):563–4. doi: 10.1099/jmm.0.46866-0. [PubMed: 17374901].
- Pitt TL, Malnick H, Shah J, Chattaway MA, Keys CJ, Cooke FJ, et al. Characterisation of Exiguobacterium aurantiacum isolates from blood cultures of six patients. *Clin Microbiol Infect*. 2007;**13**(9):946–8. doi: 10.1111/j.1469-0691.2007.01779.x. [PubMed: 17645563].
- Tena D, Martinez NM, Casanova J, Garcia JL, Roman E, Medina MJ, et al. Possible Exiguobacterium sibiricum skin infection in human. *Emerg Infect Dis.* 2014;20(12):2178–9. doi: 10.3201/eid2012.140493. [PubMed: 25419837]. [PubMed Central: PMC4257833].
- Woods GL. Susceptibility testing of mycobacteria, Nocardiae, and other aerobic actinomycetes. 2nd ed. USA: Clinical and Laboratory Standards Institute; 2011.
- Tan CK, Lai CC, Lin SH, Liao CH, Chou CH, Hsu HL, et al. Clinical and microbiological characteristics of nocardiosis including those caused by emerging Nocardia species in Taiwan, 1998-2008. *Clin Microbiol Infect*. 2010;16(7):966–72. doi: 10.1111/j.1469-0691.2009.02950.x. [PubMed: 19860823].
- Wilson JW. Nocardiosis: Updates and clinical overview. Mayo Clin Proc. 2012;87(4):403-7. doi: 10.1016/j.mayocp.2011.11.016. [PubMed: 22469352]. [PubMed Central: PMC3498414].
- Fleetwood IG, Embil JM, Ross IB. Nocardia asteroides cerebral abscess in immunocompetent hosts: Report of three cases and review of surgical recommendations. *Surg Neurol*. 2000;**53**(6):605–10. [PubMed: 10940433].
- Saubolle MA, Sussland D. Nocardiosis: Review of clinical and laboratory experience. *J Clin Microbiol*. 2003;41(10):4497-501. [PubMed: 14532173]. [PubMed Central: PMC254378].
- Welsh O, Vera-Cabrera L, Salinas-Carmona MC. Current treatment for Nocardia infections. *Expert Opin Pharmacother*. 2013;14(17):2387–98. doi: 10.1517/14656566.2013.842553. [PubMed: 24093436].
- Eisenblatter M, Disko U, Stoltenburg-Didinger G, Scherubl H, Schaal KP, Roth A, et al. Isolation of Nocardia paucivorans from the cerebrospinal fluid of a patient with relapse of cerebral nocardiosis. *J Clin Microbiol.* 2002;40(9):3532–4. [PubMed: 12202613]. [PubMed Central: PMC130694].
- Yamamoto F, Yamashita S, Kawano H, Tanigawa T, Mihara Y, Gonoi T, et al. Meningitis and Ventriculitis due to Nocardia araoensis Infection. *Intern Med.* 2017;**56**(7):853–9. doi: 10.2169/internalmedicine.56.7332. [PubMed: 28381755]. [PubMed Central: PMC5457932].