



The Relative Position of the Optic Foramen to the Anterior Sphenoid Sinus Wall: A CT Anatomic Study

Mohammad Ghasem Hanafi ¹, Mohammadamin Mohammadi ^{2,*}, Azim Motamed Far ³

¹ Full professor, Department of Radiology, Ahvaz Jundishapur University of Medical Sciences, Ahvaz, Iran

² Ahvaz Jundishapur University of Medical Sciences, Ahvaz, Iran

³ Department of Radiology, School of Medicine, Ahvaz Jundishapur University of Medical Sciences, Ahvaz, Iran

*Corresponding Author: Department of Radiology, Ahvaz Jundishapur University of Medical Sciences, Ahvaz, Iran. Email: dramnm68@gmail.com

Received: 28 October, 2024; Revised: 8 July, 2025; Accepted: 16 July, 2025

Abstract

Background: To delineate the position of the optic foramen (OTF) relative to the anterior face of the sphenoid sinus (AFS) using computed tomography (CT) scans.

Objectives: This information could help surgeons to better plan orbital decompression surgery.

Methods: This cross-sectional study was conducted on 80 normal CT scans (160 orbits) from the Iranian population between March 21 and September 22, 2022. The relative position of the OTF to the AFS was evaluated, and the distance between them was measured. Other measurements included the medial orbital wall length (MOWL) and the distance from the OTF and the AFS to the carotid prominence (CP). Chi-square and independent *t*-tests were used for data analysis.

Results: In 52.5% of orbits, the OTF was positioned anterior to the AFS; it was positioned posterior in 24.3% and at the same level in the remaining 23.1%. The mean distance of the OTF to the AFS was 4.35 ± 1.378 mm when the OTF was anterior to the AFS and 4.7 ± 1.80 mm when the OTF was located posterior to the AFS. The mean distances from the OTF and the AFS to the CP were 6.74 ± 2.25 mm and 7.87 ± 2.76 mm, respectively.

Conclusions: Our findings suggest that in approximately half of the subjects, the OTF is positioned anterior to the AFS. The position was symmetric in 50% of individuals.

Keywords: Optic Foramen, Sphenoid Sinus, Orbital Decompression, CT Scan

1. Background

The orbits can be described as a pair of cone-shaped bony housings surrounding and thus protecting the organs of vision (1). They have a complex anatomy, containing extraocular muscles, adipose tissue, and many important neurovascular structures (2). There are canals, fissures, and foramina in the apex region that serve as passageways for nerves and vessels (3). The optic nerve passes through the optic foramen (OTF) to enter the orbit (4). Because of these connecting pathways, infections and diseases in the orbit can spread to the sinus and surrounding areas (5). One of the important anatomical structures adjacent to the orbital apex is the sphenoid sinus, which has a complex structure with difficult accessibility (6). It is known as the most variable

cavity in the human body (7). It is surrounded by many vital structures, and its relationship is subject to several anatomic variations. Due to its adjacency to important anatomical structures within a limited space, thorough knowledge of the detailed anatomy of the orbital apex and the surrounding structures is crucial in understanding the spreading pattern of different diseases and also in planning and performing safe surgeries with minimum complications in this region (8, 9).

Orbital decompression is a surgery that reduces intra-orbital pressure by removing tissues around the orbit, such as fat and bone. In this surgical procedure, the volume of the orbit is increased, thus minimizing the pressure on the optic nerve (10). Indications for orbital decompression include selected cases of thyroid

eye disease, ethmoiditis with orbital complications, exophthalmos, optic neuropathy, diplopia, orbital hemorrhage, progressive proptosis, and different orbital tumors, including benign, malignant, and metastatic (11-13). Among the different techniques for orbital decompression, the trans-nasal technique is being used the most as a result of the development of endoscopic surgical techniques and the improvement of endoscopic instruments (14, 15). When maximum decompression is needed, it may become necessary to expand the orbital opening in the posterior direction to the OTF and the annulus of Zinn (orbital apex) (4). When the annulus of Zinn is positioned posterior to the anterior wall of the sphenoid sinus, in order to achieve complete decompression, it might become inevitable to involve the sphenoid sinus and remove some part of it. Involving the sphenoid sinus raises the risk of serious complications (4).

Preventing these complications cannot be achieved without comprehensive and detailed knowledge of anatomy, the ability to predict possible difficulties, expertise, and adequate experience (16, 17). Several variants of the orbital apex anatomy and its surrounding structures have been discussed in the literature (4, 5, 9, 18). However, due to the extensive range of anatomical variations in this complex region, there is still a need for additional research in this area.

2. Objectives

The aim of this study is to determine radiologically the relative position of the OTF to the anterior face of the sphenoid sinus (AFS) (Figure 1). Other important bony landmarks that are used and measured in this study are the carotid prominence (CP) in the posterior sphenoid sinus and the medial orbital wall length (MOWL). Our findings might be a useful aid for surgeons in their planning for surgeries such as orbital decompression.

3. Methods

This cross-sectional study was carried out at Imam Khomeini Medical Faculty Hospital (Ahvaz, Iran) between March 21 and September 22, 2022. The study was approved by the institutional review board/ethics committee of Ahvaz Jundishapur University of Medical Sciences (IR.AJUMS.HGOLESTAN.REC.1402.096). All research stages were in accordance with the principles of the Declaration of Helsinki. Eighty computed tomography (CT) scans of the orbits and sinuses (160 orbits) were included from the Picture Archiving and Communication System (PACS) server at the Radiology Department between March and September 2022. A 64

multi-slice CT scanner (Siemens Medical Solutions, Erlangen, Germany) was used to take cranial CT images. Obtained images were multi-planar (axial, coronal, and sagittal) bone window slices taken from the paranasal sinuses, with thin (1.5 mm) axial slices. The orbitomeatal line was used for standardizing the imaging planes. Patients aged 17 years or older who had normal CT scans of orbits and sinuses, regardless of the reasons for the scans, were included in the study. Subjects with any major sinus or orbital abnormality as seen on CT scans, or cases with a past history of any kind of paranasal sinus, or orbital surgery, trauma, or any abnormal findings such as benign and malignant lesions in the orbital/sinus area were excluded from the study. Other exclusion criteria included massive polyps of the sphenoid sinus, any orbital or cranial deformation involving the sphenoid sinus, or any other marked facial deformity.

3.1. Sample Size Calculation

The required sample size was estimated based on the results of a previous study. In the study conducted by Cinaroglu et al. (5), the proportion of individuals with symmetrical positioning of the OTF between the right and left orbits was reported as $P = 0.609$. Considering a significance level of $\alpha = 0.05$ and a margin of error $d = 0.25$, the minimum required sample size was calculated to be 63. This estimation was performed using PASS software, based on the Score with Continuity Correction method. However, a total of 80 participants were ultimately included in the study due to the availability of sufficient data and to enhance the precision of the data analysis.

A single radiologist was exclusively trained in identifying the specific landmarks in order to review the CT scans and undertake measurements. Anatomical landmarks were identified by multiplanar evaluation of images. The first image on the axial plane, which identified the structures to be measured, was used for the tomographic analysis in the anterior to posterior directions. If two landmarks were not identified in the same slice, tilting was done so both landmarks were identifiable. The following measurements were performed.

By examination of the obtained CT slices, the locations of the medial part of the OTF, the superolateral area of the AFS where it joins the medial orbital wall (MOW), and the CP in the posterior area of the sphenoid sinus were determined. The CP is caused by the protrusion of a segment of the internal carotid artery in the posterior wall of the sphenoid sinus; the point of maximum convexity was chosen as the landmark for

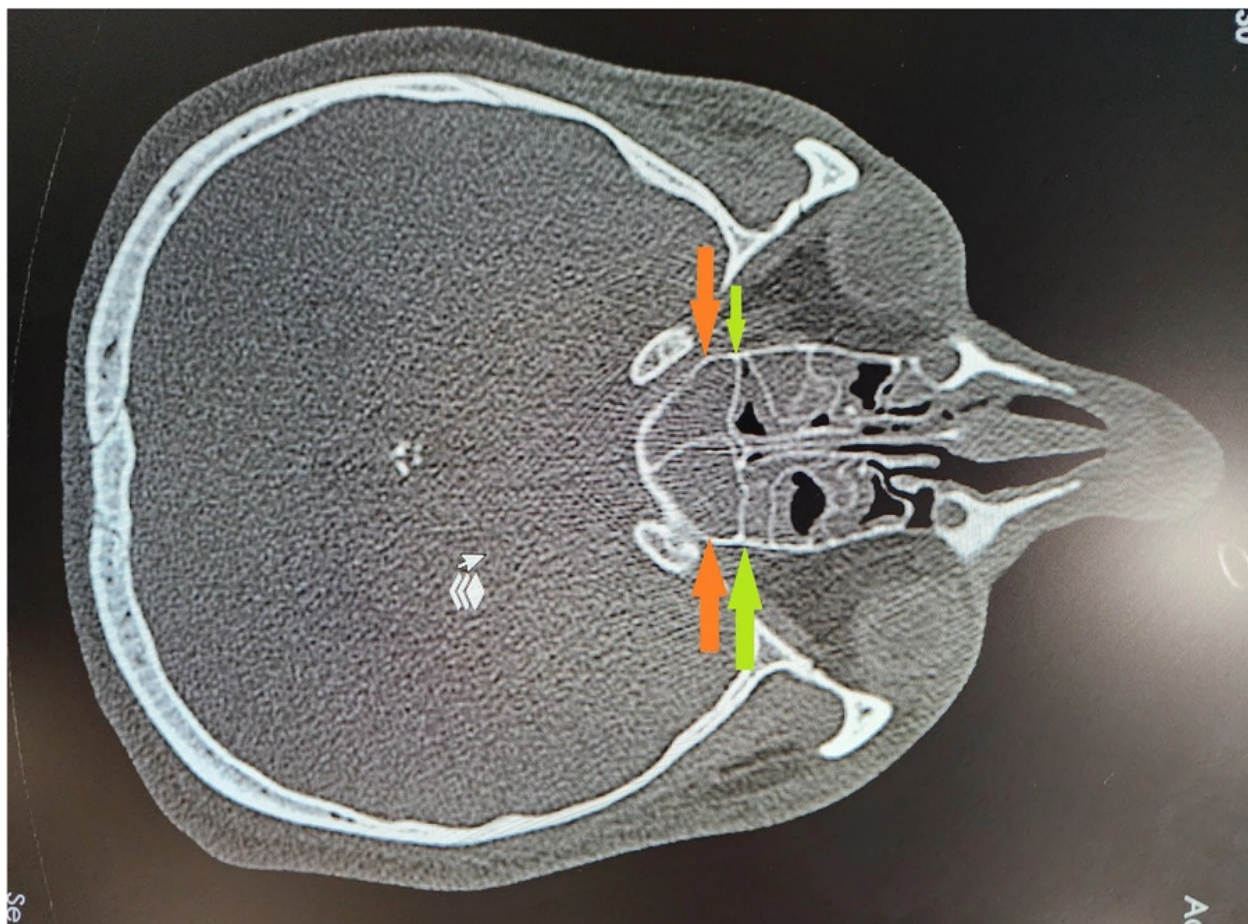

Figure 1. Relationship between the anterior face of sphenoid sinus (green arrows) and optical foramen (orange arrows)

measurements. The relative position of the OTF and the AFS was reported as anterior, posterior, and equal to each other. The OTF's position was reported as symmetrical if it was the same in both the right and left orbit, and it was considered asymmetrical if the location was different between the two orbits of the same patient.

A digital caliper was used to measure the front-to-back distance (mm) between the OTF and the AFS, as well as the distances from both the OTF and AFS to the CP in thin axial slices (Figure 1). The acquired data were rechecked to ensure accuracy and consistency prior to analysis. We used Stata version 14 (StataCorp.) software to perform the statistical analysis. An independent *t*-test was performed to compare the mean values based on sex and laterality (right/left) (Table 1). A Pearson correlation test was performed to investigate the

correlation between all measurements and variables (age, sex, and laterality) included in the study. A *P*-value < 0.05 was considered to be statistically significant. The results of the descriptive statistics for the categorical variables are reported as number (%) and for continuous variables are reported as mean \pm SD.

4. Results

One hundred and sixty orbits of 80 subjects (males = 40 and females = 40) were included. The subjects were aged between 17 and 75 years, with an average age of 46.81 ± 16.74 years. The CT scans that were entered in the study were all reported to be normal.

Findings of the relative position of the OTF to the AFS (regardless of sex and orbit side): Among the 160 evaluated orbits, the OTF was positioned anterior to the

Table 1. The Mean Values of Parameters Based on Sex

Orbit; Parameters	N	Mean \pm SD	P-Value
Right			
OTF-AFS			0.365
Male	40	3.528 \pm 2.4943	
Female	40	3.040 \pm 2.2862	
MOWL			< 0.001
Male	40	38.935 \pm 2.4707	
Female	40	37.010 \pm 2.2027	
AFS-CP			0.398
Male	40	7.817 \pm 3.2130	
Female	40	7.205 \pm 3.2333	
OTF-CP			0.229
Male	40	6.960 \pm 2.3403	
Female	40	6.325 \pm 2.3420	
Left			
OTF-AFS			0.548
Male	40	3.715 \pm 2.4795	
Female	40	3.393 \pm 2.4795	
MOWL			\leq 0.001
Male	40	38.563 \pm 2.3192	
Female	40	36.678 \pm 2.3946	
AFS-CP			0.407
Male	40	8.533 \pm 2.9325	
Female	40	7.972 \pm 3.0800	
OTF-CP			0.808
Male	40	6.780 \pm 2.5764	
Female	40	6.910 \pm 2.1801	

Abbreviations: SD, standard deviation; OTF, optic foramen; AFS, anterior face of sphenoid; MOWL, medial orbital wall length; CP, carotid prominence.

Table 2. Position of the Optic Foramen Relative to the Anterior Aspect of the Sphenoid Sinus Based on Sex^a

Sex	Right				Left				Total			
	Equal	Anterior	Posterior	Total	Equal	Anterior	Posterior	Total	Equal	Anterior	Posterior	Total
Male	6 (15)	25 (62.5)	9 (22.5)	40 (100)	11 (27.5)	22 (55)	7 (17.5)	40 (100)	17 (23.1)	47 (58.8)	16 (20)	80 (100)
Female	8 (20)	20 (50)	12 (30)	40 (100)	12 (30)	17 (42.5)	11 (27.5)	40 (100)	20 (25)	37 (46.3)	23 (28.7)	80 (100)
P-value			0.635				0.391				0.45	

^a Values are expressed as No. (%).

AFS in 84 (52.5%), it was in an equal position to the AFS in 37 (23.1%), while it was posterior to the AFS in the remaining 39 (24.3%) (Table 2). The finding was symmetrical in 50% of patients (n = 40).

In the right orbit, the mean distance when the OTF was positioned anterior to the AFS was 4.778 \pm 1.56 mm, and when the OTF was posterior to the AFS, the mean distance was 4.195 \pm 1.62 mm. In the left orbit, the corresponding rates were 3.86 \pm 2.168 mm and 5.29 \pm 2.03 mm, respectively (Table 3). The mean distance of the

OTF to the AFS was 4.35 \pm 1.378 mm when the OTF was anterior to the AFS and 4.7 \pm 1.80 mm when the OTF was located posterior to the AFS.

The outcomes of other measurements, including the average MOWL and the average distance between the OTF and AFS to the CP, were 37.79 \pm 2.29 mm, 6.74 \pm 2.25 mm, and 7.87 \pm 2.76 mm, respectively (Table 1). The localization of the OTF relative to the AFS is shown in Table 2. In the right orbit, the AFS and the OTF were in the same positions (anteroposteriorly) in 15% of men (n

Table 3. Mean Values of Parameters Based on the Position of the Optic Foramen Relative to the Anterior Surface of the Sphenoid Sinus (mm)

Parameters	N	Mean \pm SD	Min-Max	95% Confidence Interval for Mean (Lower-Upper Bound)
OTF-AFS (right); mm				
Equal	14	0.00 \pm 0.00	0 - 0	0 - 0
Anterior	45	4.778 \pm 1.56	2 - 8.7	4.284 - 5.259
Posterior	21	4.195 \pm 1.62	1.5 - 8	3.434 - 4.956
OTF-AFS (left); mm				
Equal	23	0.00 \pm 0.00	0 - 0	0 - 0
Anterior	39	3.86 \pm 2.168	1.1 - 6.8	3.422 - 4.297
Posterior	18	5.29 \pm 2.03	2.7 - 9	4.313 - 6.276

Abbreviations: SD, standard deviation; OTF, optic foramen; AFS, anterior face of the sphenoid sinus.

= 6) and 20% of women (n = 8), while in the left orbit, the corresponding rates were 27.5% (n = 11) and 30% (n = 12), respectively. The OTF was anterior to the AFS in 62.5% (n = 25) of men and 50% (n = 20) of women in the right orbit, whereas in the left orbit, the corresponding frequencies were 55% (n = 22) and 42.5% (n = 17), respectively. In the right orbit, the OTF was posterior to the AFS in 22.5% of men (n = 9) and 30% of women (n = 12), while in the left orbit, the corresponding rates were 17.5% (n = 7) and 27.5% (n = 11), respectively.

By evaluating both women and men, in the right orbit, the OTF was in front of the AFS in 56.2% of cases (n = 45), in an equal position to it in 17.5% (n = 14), and posterior to it in 26.2% of subjects (n = 21). In the left orbit, the corresponding rates were 48.7% (n = 39), 28.7% (n = 23), and 22.5% (n = 18), respectively. Using the chi-square test, the position of the OTF relative to the AFS (anterior/posterior/equal) based on sex and laterality (right/left) was evaluated (Table 2). No statistically significant correlations were found between any of the measurements and variables, sex, and the side of the orbit ($P > 0.05$). The mean distance and the relative position between the OTF and the AFS are presented in Table 3.

The mean values of measurements such as MOWL, the distance between the OTF and the AFS, the distance between the OTF and the CP, and the distance between the AFS and the CP, stratified by sex, are presented in Table 1. An independent *t*-test was performed to compare the mean values based on sex and laterality (right/left). According to the results, MOWL was the only parameter that was significantly different between the two sexes; in both right and left orbits, the mean values of MOWL were significantly higher in men compared to women (P -value in right orbit = 0.00 and left orbit = 0.001). Regarding other parameters, there was no statistically significant difference between men and women in both right and left orbits (Table 1). The Pearson correlation

test showed a negative correlation between AFS-CP and MOWL and a positive correlation between OTF-CP and AFS-CP in both men and women.

5. Discussion

In the current research, the relative relationship and correlation between the two landmarks (OTF and the anterior face of the sphenoid sinus) were evaluated in CT images of subjects in Ahvaz city, Iran. According to our findings, the OTF was positioned anterior to the AFS in 52.5% of the cases, it was in an equal position to the AFS in 23.1%, while it was posterior to the AFS in the remaining 24.3%. The finding was symmetrical in 50% of patients (n = 40).

According to our findings, the OTF was mainly anterior (52.5%) to the AFS in both males and females; this was more often seen in males than females (62.5% of males versus 50% of females in the right orbit and 55% of males versus 42.5% of females in the left orbit) (Table 2). In the right orbit, the mean distance when the OTF was positioned anterior to the AFS was 4.778 ± 1.56 mm, and when the OTF was posterior to the AFS, the mean distance was 4.195 ± 1.62 mm. In the left orbit, the corresponding rates were 3.86 ± 2.168 mm and 5.29 ± 2.03 mm, respectively (Table 3). The mean distance of the OTF to the AFS was 4.35 ± 1.378 mm when the OTF was anterior to the AFS and 4.7 ± 1.80 mm when the OTF was located posterior to the AFS. The results of other measurements, including the average MOWL and the average distance between the OTF and AFS to the CP, were 37.79 ± 2.29 mm, 6.74 ± 2.25 mm, and 7.87 ± 2.76 mm, respectively (Table 1).

The superolateral part of the anterior sphenoid sinus wall (where it meets the MOW) was the chosen landmark for measurements in this study. The reason for selecting this specific point of the anterior sinus wall (as an alternative to the ostium or other areas of the wall) was to assess the accessibility of this area from a

surgical perspective, especially in cases where there is a need for maximal posterior orbital decompression to the level of the orbital apex. In addition, although in a few instances the anterior sinus wall may be well located vertically in the coronal plane, in the majority of cases, due to high structural variability, the anterior wall has variable inclinations in different planes (4, 19). Therefore, from a surgical standpoint, for performing surgery in the orbital apex region, this superolateral insertion point may have the highest level of practical clinical significance. In cases where the optical foramen was located posterior to the anterior sinus wall, it might be necessary to involve the sphenoid sinus by removing some part of it (sphenoidectomy) to reach the orbital apex in maximal orbital decompression surgeries (9).

This involvement by itself potentially increases the risk of surgery because of the proximity of the sphenoid sinus to a number of vital anatomical structures such as the optic canal, carotid artery, and other structures in the skull base (9). Injury to the carotid artery could result in profuse hemorrhage, which is an emergency situation. Therefore, the importance of planning prior to the surgery and evaluating the necessity of involving the sphenoid sinus cannot be overstated. In our study, it was inevitable to involve the sphenoid sinus during this intervention in 24.3% of the cases.

In cases where the optical foramen was located anterior to the anterior sinus wall, it indicates that part of the optical canal was also located anterior to the sinus wall. Therefore, surgeries in the posterior ethmoidal sinus area or the anterior part of the sphenoid sinus could increase the risk of optic canal and subsequently optic nerve injury (9). This was the case in 52.5% of the subjects. The high standard deviation obtained from different measurements indicates the high level of variation in the orbital apex area in different individuals and even between the right and left sides in one person. No statistically significant correlations were found between the obtained results and age and sex. Higher study populations in the future might reveal possible correlations among different variables.

In recent years, three similar studies have been conducted by Aujla et al. (4), Cinaroglu et al. (5), and Nguyen et al. (9), evaluating the position of the optical foramen relative to the anterior wall of the sphenoid sinus in CT scans and measuring the distance from the optical foramen and anterior wall of the sphenoid sinus to the CP. We will compare our results to these previous studies in the following section.

Our results showed that the optical foramen was positioned anterior to the sphenoid sinus wall in 52.5%

of orbits, while it was located posterior in 24.3% of the orbits, and in the remaining 23.1%, it was at the same level as the sinus wall. These results are well in line with previous findings reported by Nguyen et al. and Cinaroglu et al., revealing that the optical foramen was positioned anterior to the anterior wall of the sphenoid sinus in 50% and 51.5% of the orbits, respectively. A study by Aujla et al. (4) revealed a 40.6% anterior position of the OTF relative to the sinus wall, which shows a mostly posterior position of the OTF contrary to our study and reports by Cinaroglu et al. and Nguyen et al. (5, 9). Slight discrepancies between the findings could be attributed to race and sex variables.

In the study by Aujla et al. (4) and Nguyen et al. (9), the relative position of the OTF to the anterior face of the sphenoid sinus was reported as being either anterior or posterior to the sphenoid sinus (3). Nevertheless, in our study, similar to the article by Cinaroglu et al. (5), the relative position of the OTF was categorized as being anterior, posterior, or in an equal position to the sphenoid sinus wall. It seems that more precise and detailed information can be obtained by reporting the relative position of the optical foramen to the anterior sinus wall as anterior, posterior, and equal. Furthermore, the sex factor was taken into account in our study.

In the current study, the relative position of the OTF to the anterior sinus wall was symmetrical in 50% ($n = 40$) of the cases. In the previous studies by Nguyen et al., Cinaroglu et al., and Aujla et al. (4, 5, 9), symmetry was reported as 65%, 60.9%, and 80%, respectively, which were all higher than the 50% symmetry reported in our study. In the study by Cinaroglu et al. (5), where the sex factor was also evaluated, symmetry was higher in females (75%) compared to males (46.9%). However, contrary to these findings, our results suggest a higher rate of symmetry in males (55%) relative to females (45%).

Among the symmetric cases, regardless of sex, in 70.7% the OTF was anterior to the AFS, in 22% it was located posterior to the AFS, and it was positioned at the same level in the remaining 7.3%. These findings could be useful in cases that need revision surgery after previous surgeries that may have altered the anatomical landmarks and in cases with unilateral involvement of lesions or diseases. The mean distance of the OTF to the AFS was 4.35 ± 1.378 mm when the OTF was anterior to the AFS and 4.7 ± 1.80 mm when the OTF was located posterior to the AFS, which is similar to findings reported by other studies (1, 9).

The average distance of the OTF and the AFS to the CP, located in the posterior sinus wall, was 6.74 ± 2.25 mm and 7.87 ± 2.76 mm, respectively, which falls well within

the range of variations reported previously by other authors (4, 9). There is, of course, a need for surgeons to be familiar with the relationship between these important anatomical landmarks in order to minimize the risk of complications such as injuring the carotid artery and other vital structures. The average length of the MOWL was reported as 37.79 ± 2.29 mm, which is in line with previous studies (4, 20-23).

Regarding the sex factor, all the measurements obtained in this study were slightly higher in males compared to females, which is in agreement with the findings reported by Enatsu et al. (8).

Finally, a number of potential limitations need to be considered. First, key landmarks used for measurements are not usually identifiable on a single axial CT slice. In order to obtain a proper view for measurements on a patient, CT planes may require reconstruction by tilting the plane and thickening the slices. It might be useful to integrate such a reconstruction in the preoperative protocols so the need for manual reconstruction of the images will be eliminated. Another limitation was that all measurements were taken by a single radiologist. In order to increase accuracy and reduce errors, it is recommended that measurements be taken by at least two individuals. Artificial intelligence could also be applied in future studies to better help address challenges in certain areas.

5.1. Conclusions

Based on the results of CT scans, the OTF lies anterior to the anterior sphenoid sinus wall in nearly half of the orbits (52.5%), is positioned posterior in a quarter of cases (24.3%), and is at the same level in the remaining quarter of orbits (23.1%). Additionally, the OTF was in a symmetrical position in the two orbits in 50% of subjects. The data collected in the current study provides detailed measurements in the area of the sphenoid sinus, carotid canal, and optic canal, and our findings could be a useful aid for surgeons to avoid complications while performing surgeries such as orbital decompression. It should be noted that there may be differences in terms of race and sex.

Footnotes

Authors' Contribution: Study concept and design: M. G. H. and M. M.; Analysis and interpretation of data: M. M.; Drafting of the manuscript: A. M.; Critical revision of the manuscript for important intellectual content: M. G. H. and A. M.; Statistical analysis: M. M.

Conflict of Interests Statement: The authors declare no conflict of interest.

Data Availability: The dataset presented in the study is available on request from the corresponding author during submission or after its publication. The data are not publicly available due to ethical issues and medical confidentiality.

Ethical Approval: The study was approved by The Institutional Review Board/Ethics Committee of Ahvaz Jundishapur University of Medical Sciences (IR.AJUMS.HGOLESTAN.REC.1402.096).

Funding/Support: This study was supported in part by Faculty of Medicine Jundishapur Ahwaz University of Medical Sciences.

References

- Cornelius CP, Mayer P, Ehrenfeld M, Metzger MC. The orbits-anatomical features in view of innovative surgical methods. *Facial Plast Surg.* 2014;**30**(5):487-508. [PubMed ID: 25397705]. <https://doi.org/10.1055/s-0034-1394303>.
- René C. Update on orbital anatomy. *Eye (Lond).* 2006;**20**(10):1119-29. [PubMed ID: 17019410]. <https://doi.org/10.1038/sj.eye.6702376>.
- Turvey TA, Golden BA. Orbital anatomy for the surgeon. *Oral Maxillofac Surg Clin North Am.* 2012;**24**(4):525-36. [PubMed ID: 23107426]. [PubMed Central ID: PMC3566239]. <https://doi.org/10.1016/j.coms.2012.08.003>.
- Aujla JS, Curragh DS, Patel S, Selva D. Orbital apex anatomy: relationship between the optic foramen and anterior face of sphenoid sinus - a radiological study. *Eye (Lond).* 2021;**35**(9):2613-8. [PubMed ID: 33223532]. [PubMed Central ID: PMC8376897]. <https://doi.org/10.1038/s41433-020-01289-w>.
- Cinaroglu S, Zor KR, Guresci K, Keles H. Location of the optic foramen relative to the sphenoid sinus and orbital apex structures. *Iran J Radiol.* 2022;**19**(19).
- Van Alyea O. Sphenoid sinus: anatomic study, with consideration of the clinical significance of the structural characteristics of the sphenoid sinus. *JAMA.* 1994;**34**(2):225-53. <https://doi.org/10.1001/archotol.1941.00660040251002>.
- Vleming M, Middelweerd RJ, de Vries N. Complications of endoscopic sinus surgery. *Arch Otolaryngol Head Neck Surg.* 1992;**118**(6):617-23. [PubMed ID: 1637539]. <https://doi.org/10.1001/archotol.1992.01880060067015>.
- Enatsu K, Takasaki K, Kase K, Jinnouchi S, Kumagami H, Nakamura T, et al. Surgical anatomy of the sphenoid sinus on the CT using multiplanar reconstruction technique. *Otolaryngol Head Neck Surg.* 2008;**138**(2):182-6. [PubMed ID: 18241713]. <https://doi.org/10.1016/j.otohns.2007.10.010>.
- Nguyen VD, Le MTQ, Nguyen CD, Nguyen TTK. Optic foramen location on computed tomography. *Arch Craniofac Surg.* 2023;**24**(4):174-8. [PubMed ID: 37654237]. [PubMed Central ID: PMC10475700]. <https://doi.org/10.7181/acfs.2023.00339>.
- Binnetoğlu A, Demir B, Yumuşakhuylu AC, Bağlam T, Sari M. Transnazal endoskopik orbital dekompresyon: 24 hastayı içeren klinik deneyimimiz. *Electronic Journal of Otolaryngology-Head and Neck Surg.* 2016;**15**(2):56-64.

11. Wu W, Selva D, Bian Y, Wang X, Sun MT, Kong Q, et al. Endoscopic medial orbital fat decompression for proptosis in type 1 graves orbitopathy. *Am J Ophthalmol*. 2015;**159**(2):277-84. [PubMed ID: 25448997]. <https://doi.org/10.1016/j.ajo.2014.10.029>.
12. Stokken J, Gumber D, Antisdal J, Sindwani R. Endoscopic surgery of the orbital apex: Outcomes and emerging techniques. *Laryngoscope*. 2016;**126**(1):20-4. [PubMed ID: 26297902]. <https://doi.org/10.1002/lary.25539>.
13. Singh S, Curragh DS, Selva D. Augmented endoscopic orbital apex decompression in dysthyroid optic neuropathy. *Eye (Lond)*. 2019;**33**(10):1613-8. [PubMed ID: 31068660]. [PubMed Central ID: PMC7002575]. <https://doi.org/10.1038/s41433-019-0464-5>.
14. Hainăroșie R, Ioniță I, Pietroșanu C, Pițuru S, Hainăroșie M, Zăinea V. Transnasal endoscopic orbital decompression. *Rom J Ophthalmol*. 2017;**61**(3):192-5. [PubMed ID: 29450397]. [PubMed Central ID: PMC5710037]. <https://doi.org/10.22336/rjo.2017.35>.
15. Lund VJ, Larkin G, Fells P, Adams G. Orbital decompression for thyroid eye disease: a comparison of external and endoscopic techniques. *J Laryngol Otol*. 1997;**111**(11):1051-5. [PubMed ID: 9472575]. <https://doi.org/10.1017/s0022215100139313>.
16. Battaglia P, Lamberton A, Castelnovo P. Transnasal Endoscopic Surgery: Surgical Techniques and Complications. *Adv Otorhinolaryngol*. 2020;**84**:46-55. [PubMed ID: 32731234]. <https://doi.org/10.1159/000457924>.
17. Stankiewicz JA, Lal D, Connor M, Welch K. Complications in endoscopic sinus surgery for chronic rhinosinusitis: a 25-year experience. *Laryngoscope*. 2011;**121**(12):2684-701. [PubMed ID: 22086769]. <https://doi.org/10.1002/lary.21446>.
18. Engin Ö, Adriaensen G, Hoefnagels FWA, Saeed P. A systematic review of the surgical anatomy of the orbital apex. *Surg Radiol Anat*. 2021;**43**(2):169-78. [PubMed ID: 33128648]. [PubMed Central ID: PMC7843489]. <https://doi.org/10.1007/s00276-020-02573-w>.
19. Gormley PD, Bowyer J, Jones NS, Downes RN. The sphenoidal sinus in optic nerve decompression. *Eye (Lond)*. 1997;**11** (Pt 5):723-6. [PubMed ID: 9474325]. <https://doi.org/10.1038/eye.1997.184>.
20. Abed SF, Shams P, Shen S, Adds PJ, Uddin JM. A cadaveric study of the morphometric and geometric relationships of the orbital apex. *Orbit*. 2011;**30**(2):72-6. [PubMed ID: 21291301]. <https://doi.org/10.3109/01676830.2010.538126>.
21. Akdemir G, Tekdemir I, Altin L. Transethmoidal approach to the optic canal: surgical and radiological microanatomy. *Surg Neurol*. 2004;**62**(3):268-74. discussion 274. [PubMed ID: 15336879]. <https://doi.org/10.1016/j.surneu.2004.01.022>.
22. Karakaş P, Bozkır MG, Oguz O. Morphometric measurements from various reference points in the orbit of male Caucasians. *Surg Radiol Anat*. 2003;**24**(6):358-62. [PubMed ID: 12652362]. <https://doi.org/10.1007/s00276-002-0071-0>.
23. Singh J, Rahman RA, Rajion ZA, Abdullah J, Mohamad I. Orbital Morphometry: A Computed Tomography Analysis. *J Craniofac Surg*. 2017;**28**(1):e64-70. [PubMed ID: 27922969]. <https://doi.org/10.1097/scs.0000000000003218>.