

Department of Internal Medicine

Shiraz E-Medical Journal Vol. 6, No. 3 & 4, July and October 2005

ECG Quiz

Nikoo, MH. Cardiologist, Lamerd, Iran.

Correspondence: Dr. Nikoo, Department of Internal Medicine, Nemazi Hospital, Shiraz, Iran, Tel: +98 (711)626-1089, Email: medicine@sums.ac.ir.

This ECG strip is taken from a 20 years old man complaining of dyspnea that had progressed over last 10 years. Cardiac auscultation revealed early diastolic sound without murmur.

1. What are the ECG findings?

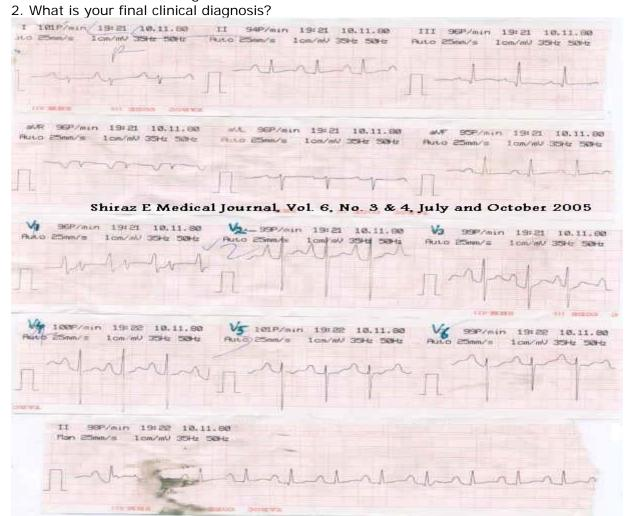

Copyright © 2005 by Department of Internal Medicine, Shiraz University of Medical Sciences, Shiraz, Iran. All rights reserved.