Published online 2015 August 29.

Research Article

# Treatment Outcome of Total Thyroidectomy for Multinodular Goiter

Mohammad Toluee<sup>1</sup>; Mohammad Hassan Hedayati-Emami<sup>2</sup>; Mohammad Reza Barzegar-Savasari <sup>1</sup>; Yousef Shahrousvand <sup>1</sup>; Mohammad Reza Mobayen <sup>1,\*</sup>

Received: February 26, 2014; Accepted: April 22, 2014

Background: In cosmetic problems, compressive symptoms, toxicity and suspicion of malignancy, the best choice of multinodular goiter treatment are surgery. There are several surgical methods. Here we managed to describe the results of total thyroidectomy method for multi nodular goiter surgeries.

Patients and Methods: In this cross sectional study, from January 2009 to January 2011, 101 included patients with multi nodular goiter underwent total thyroidectomy. Outcome assessment was performed for two weeks, 1 months, 10 months and 20 months after surgery for each patient. All data were analyzed with using SPSS-19 software.

Results: Of 101 included cases, with mean age of 47.1 ± 12.9 years, 10 cases were male and 91 cases were female. Bilateral gland involvement showed in 88.11%. The fine needle aspiration results were negative for malignancy in 41.6% of patients and were indeterminate and suspicious in 53.5% and 5% of cases. Transient recurrent laryngeal nerve palsy was observed in only one case. Transient hypocalcaemia showed up in 25 patients. Incidental malignancy was determined in 15.84% of patients: one patient with medullary carcinoma, two cases with folicullar carcinoma and 13 patients with papillary carcinoma. All these cases were female and had been presented bilateral involvement of multi nodular goiter. No recurrence appeared.

Conclusions: We believe that, despite the higher rate of post-operative complications, total thyroidectomy will be more beneficial in the surgical treatment of benign thyroid disorders.

Keywords: Nodular goiter; Thyroidectomy; Hypoparathyroidism; Vocal cord paralysis

## 1. Background

Multinodular goiter (MNG) comprises a spectrum of clinical features, consist of multiple hyper functioning nodules scattered throughout an enlarged thyroid gland that also may contain non-functioning nodules [1]. Using ultrasonography, in an area with borderline iodine deficiency, MNG is found in approximate 23% of the general population [2]. Medical care or radioactive iodine may use for larger goiters, but the best choice of MNG treatment is surgery, especially in cosmetic problem, compressive symptom, toxicity and suspicion of malignancy [3]. There are several methods for thyroid gland operation such as subtotal thyroidectomy (STT), near-total thyroidectomy (NTT), hemi-thyroidectomy plus subtotal resection (Dunhill procedure) and total thyroidectomy (TT). But the surgical method of benign thyroid disease treatment is still controversial [3, 4].

Before 20th century, the risks associated with major surgery for treating thyroid diseases and the problems of adequate hormonal replacement had deterred surgeons from performing total thyroidectomy, and in fact, this method, was only performed occasionally for thyroid cancers [5, 6]. Nowadays, the use of total thyroidectomy, which is designed to remove whole thyroid tissue, remains controversial for small differentiated thyroid carcinomas, but even more controversial is its use to treat benign diseases [7, 8]. The major complications related to total thyroidectomy are permanent hypoparathyroidism and recurrent larvngeal nerve injuries [9]. Also there are several studies which have showed that the complication rates of permanent recurrent laryngeal nerve palsy (0 - 1.3%) and permanent hypoparathyroidism (0.5 - 1%) following subtotal thyroidectomy are similar to those following total thyroidectomy [10-14]. Other disadvantages of subtotal thyroidectomy for treat multinodular goiters are that the procedure does not reduce the risk of persisting symptoms and has a high recurrence rate (30 - 50%) owing to gland remnants [15, 16]. The aim of a surgeon performing subtotal and near total thyroidectomy (STT and NTT) for MNG is to try to keep the patient euthyroid post-operatively avoiding the need for lifelong thyroid replacement. But despite of the little remnant thyroid tissue in all surgical pro-

Copyright © 2015, Zahedan University of Medical Sciences. This is an open-access article distributed under the terms of the Creative Commons Attribution-Non-Commercial 4.0 International License (http://creativecommons.org/licenses/by-nc/4.0/) which permits copy and redistribute the material just in noncommercial usages, provided the original work is properly cited.

<sup>&</sup>lt;sup>1</sup>Department of Surgery, Guilan Road Trauma Research Center, Guilan University of Medical Sciences, Rasht, IR Iran <sup>2</sup>Department of Endocrinology and Metabolism, Guilan Road Trauma Research Center, Guilan University of Medical Sciences, Rasht, IR Iran

<sup>\*</sup>Corresponding author: Mohammad Reza Mobayen, Department of Surgery, Guilan Road Trauma Research Center, Guilan University of Medical Sciences, Rasht, IR Iran. E-mail: maziar.mobayen@gmail.com

cedures, except of total thyroidectomy, the necessity of treatment with thyroid hormone still remains [17]. On the other hand, the incidence of thyroid cancer varies from 7.5 - 13% in cases of nontoxic MNG [18] and due to the possibility of malignancy in remnant thyroid tissue or recurrence of MNG, sometimes it is necessary to reoperation for complete thyroidectomy. During this subsequence surgery, the incidence of complications such as serious indemnifies to recurrent laryngeal nerve (RLN) and parathyroid and near organs is higher [18, 19]. Otherwise, in TT method, the risk of repeated surgery and its complication decreases in large scale and it may be the prefer approach [20]. The objective of this study is describing the complication rates of total thyroidectomy in MNG treatment.

### 2. Patients and Methods

In this cross sectional study, from January 2009 to January 2011, 118 consecutive patients with MNG underwent TT operation in two referral surgery centers in Rasht (North of Iran): Razi and Pursina hospitals.

#### 2.1. The Inclusion Criteria

All patients with MNG indicated for TT due to cosmetic problems, hoarseness or compressive disorders.

#### 2.2. The Exclusion Criteria

Suspicion of malignancy, positive family history of thyroid malignancy, Grave's disease, thyroiditis, previous thyroid surgery, positive history of head and neck radiation and disturbed calcium metabolism.

So, 17 cases excluded from this survey [1 case with positive fine needle aspiration specimen for malignancy, 3 cases with Grave's disease, 1 case with positive history of thyroid malignancy in his father and 12 cases with unavailability of fine needle aspiration (FNA) results].

### 2.3. Pre-Operation Management

Clinical assessments in all patients included measurements of serum thyrotropin, thyroxine, triiodothyronine, thyroid antibodies and calcium, fine needle aspiration (negative, suspicious, indeterminate) and ultrasound estimation of thyroid volume and morphology. Surgery was performed under general anesthesia by an experienced surgeon. Written informed consent was obtained from all patients; patient information included detailed explanation of the treatment.

### 2.4. Surgical Methods

Surgical dissection of the thyroid took place after the identification and preservation of both laryngeal nerves and superior and inferior parathyroid glands. In all patients, we identified 3 - 4 parathyroid glands and left them in situation with their own vascularization. If we

inadvertently removed or devascularized a parathyroid gland, we auto-transplanted the gland into the ipsilateral sternocleidomastoid muscle.

### 2.5. Post-Operation Management

At the time of extubation, the anesthesiologist evaluated vocal cord motility in all patients. Because unilateral recurrent laryngeal nerve palsy sometimes can be clinically difficult to detect, an otolaryngologist performed a larvngoscopy in all patients before they had discharged. We defined recurrent laryngeal nerve palsy as horseness associated with vocal cord paralysis at laryngoscopy within 6 months post-operatively. After 6 months, we considered recurrent laryngeal nerve palsy permanently. Hormonal treatment with levothyroxin began within 5 days after surgery in all patients. We drained the neck with bilateral suction drains for 48 hours and patients were discharged within 4 days after surgery. Calcium levels were obtained on the first and second post-operative days and on 6 months follow up appointment. Hypocalcaemia was defined as less than 2.00 mmol/L and permanent if requiring ongoing oral calcium supplementation beyond 3 months.

## 2.6. Follow up Planning

Outcome assessment was performed for two weeks, 1 month, 2 months, 10 months and 20 months after surgery for each patient. All clinical variables were assessed by unbiased observer (a research surgeon who was not involved in the surgery or clinical decisions and who was blinded to the treatment group).

We extracted data on sex, age, WHO classification of goiter [21] (Grade I: palpable but visible with the neck extended, Grade II: visible with the neck in normal position, Grade III: visible from a considerable distance), pre-operative assessment (operative time, intra operative blood loss, hematoma, mortality), seroma (a collection of fluid under the skin at the site of the surgical incision), recurrent laryngeal nerve palsy (temporary, permanent) and hypocalcemia rates (temporary, permanent), rates of other post-operative complications, final pathology and recurrence. We diagnosed recurrence if one of the following criteria showed up: 1) Volume of one lobe more than 9 mL for women and more than 12 mL for men or volume of both lobes more than 18 mL for women and more than 24 mL for men; 2) Presence of a nodule more than 9 mm; 3) Presence of an autonomous adenoma.

### 2.7. Statistical analysis

All data were statistically analyzed using SPSS-19 software (SPSS Inc., Chicago, IL, USA). Analysis of variance (ANOVA), Fisher exact test and  $\chi^2$  test were used. P-Value < 0.0001 is considered statistically significant.

### 3. Results

Of 101 included cases, with mean age of  $47.1\pm12.9$  years, 10 cases were male and 91 cases were female (Figure 1). Eighty one percent of all cases aged below 60 years. Ultrasonography showed MNG in all patients. The minimum and maximum time between beginning of symptoms and operation time were 2 months and 40 years. More than 50% of cases referred after 6 years of beginning manifestations. Bilateral gland involvement showed in 88.11% (n = 89) of patients. Figure 2 shows the frequency of different symptoms of presentations among all cases.

The FNA results in 41.6% (n = 42) of patients was negative for malignancy and was indeterminate and suspicious in 53.5% (n = 54) and 5% (n = 5) of all cases (Figure 3). The demographic features, intra operative characteristics and complications are showed in Table 1. No mortality happened during this survey and post-operative hematoma requiring repeat surgery occurred in no patients.

Transient RLN palsy was observed in only one case. She was a 42 years old women with cosmetic complain and bilateral MNG. Transient hypocalcaemia showed up in 25 patients (2 cases with clinical presentations of tetanus and 23 cases with calcium level dropping in laboratory findings). There was no direct relationship between age and presenting transient hypocalcaemia or RLN palsy.

No permanent hypocalcaemia and permanent RLN palsy appeared (Table 2).

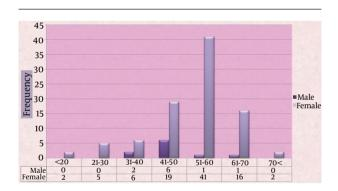

Figure 1. Age Wise Distribution of Patients With MNG

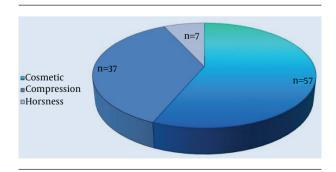

Figure 2. Symptoms of Presentation

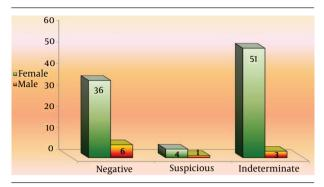

Figure 3. Different FNA Results Among Patients

**Table 1.** The Distribution of Demographic Features and Intra Operative Characteristics

Variables	Values
Age, y <sup>a</sup>	47.1 ± 12.9
Female <sup>b</sup>	91 (90.01)
Bilateral involvement <sup>b</sup>	89 (88.11)
WHO classification of goiter, N	
Grade I	0
Grade II	23
Grade III	78
Operative time, min <sup>a</sup>	48 ± 11
Intra operative blood loss, mL <sup>a</sup>	$261\pm21$
Hematoma <sup>b</sup>	0(0)
Wound seroma <sup>b</sup>	2 (1.98)
<b>Wound infection</b> b	0(0)
Mortality b	0(0)

<sup>&</sup>lt;sup>a</sup> Data are presented as mean  $\pm$  SD.

**Table 2.** Long Term Results of Total Thyroidectomy <sup>a,b</sup>

Variables	Values
Normal laryngoscopy	100 (99.01)
Transient RLN palsy	1(0.99)
Permanent RLN palsy	0(0)
Normocalcemia	76 (75.25)
Transient hypocalcemia	25 (24.75)
Permanent hypocalcemia	0 (0)

<sup>&</sup>lt;sup>a</sup> Abbreviation: RLN, recurrent laryngeal nerve.

b Data are presented as No. (%).

b Data are presented as No. (%).

Incidental malignancy within the pathology specimen was determined in 15.84% of patients (n = 16): 1 patient with medullary carcinoma, 2 cases with folicullar carcinoma and 13 patients with papillary carcinoma. There was no direct relationship between age and presenting malignancy. All these cases were female and had been presented with compression problems and bilateral involvement of MNG. The pre-operative FNA results of these patients were 2 cases (with follicular carcinoma) as suspicious, 4 cases (1 case with medullary carcinoma and 3 cases with papillary carcinoma) as negative and 10 cases (with papillary carcinoma) as indeterminate. No recurrence of MNG showed up during our follow up.

#### 4. Discussion

Our study results revealed that post-operative transient hypocalcaemia and transient RLN palsy happened in 24.75% and 0.99% of all cases. No permanent complications and recurrence were shown. No patients in this study who required re-operation for hematoma. Also, we found incidental thyroid carcinomas on histology in 16 patients (15.84%): 1 patient with medullary carcinoma, 2 cases with follicular carcinoma and 13 patients with papillary carcinoma. There was no wound infection during follow-up.

Multi nodular goiter is clinically important for several reasons. It may cause thyroid dysfunction or compressive symptoms, but it is even more important because of the need to exclude thyroid cancer [22]. The reported prevalence of malignancy in thyroid nodules, evaluated by biopsy, ranges from 4 - 6.5% and is largely independent of the nodule size [22, 23]. Complications of thyroid surgery consist of temporary or permanent RLN palsy, temporary and permanent hypocalcemia, hematoma and seroma. Due to ligation of the all branches of vessels on superior and inferior pole, there were no patients in this study who required re-operation for hematoma.

The incidence of post-operative transient hypocalcaemia and transient RLN palsy were 24.75% and 0.99%. No permanent complications and recurrence were shown. Some other studies had been accomplished to show the same results. Gal et al. [24] studied 264 cases underwent TT and the results showed 31 cases (11.7%) with transient hypocalcaemia, but only 1 (0.3%) symptomatic and only 4 (1.5%) with permanent hypocalcaemia. Other complications included hematoma in 4 cases (1.5%), temporary RLN palsy in 7 cases (2.6%), permanent RLN palsy in 2 cases (0.75%) and seroma in 8 cases (3%). Incidental thyroid carcinomas were found on histology in 9 patients (3.5%) which was lower than our results (15.84%). No MNG recurrence presented in their study.

In a study of Veyseller et al. [25], the incidence of postoperative permanent hypocalcaemia and permanent RLN palsy were 0.6% and 1.86% whereas we had no cases of these complications. Efremidou et al. [26], showed the incidence of permanent RLN palsy as 0% and that of permanent unilateral RLN palsy as 0.2%. Their results showed permanent hypocalcaemia in 0.3% and temporary hypocalcaemia in 7.3%. Hemorrhage requiring repeat surgery occurred in 0.2% and post-operative mortality was zero. There was no wound infection during follow-up.

FNA biopsy was available but was not distinct tool for diagnosing thyroid malignancy and selecting candidates for surgery with a sensibility and specificity of 16% and 97% [27].

There are some studies which declare that using FNA in MNG had been unnoticed for more than 80% of carcinomas [28]. In our survey, incidental malignancy within the pathology specimen was determined in 16 patients. The pre-operative FNA results of these patients were 2 cases (with follicular carcinoma) as suspecious, 4 cases (1 case with medullary carcinoma and 3 cases with papillary carcinoma) as negative and 10 cases (with papillary carcinoma) as indeterminate. Patients with malignancy needed no resurgery for completion thyroidectomy in our survey.

Due to the small remnant tissue and the scar of previous surgery, re-operation is difficult and carries a significant risk of damage to both RLNs and the parathyroid glands. It means that during completion thyroidectomy there is an increased risk in iatrogenic injuries. So, when the frequency of complications in recurrent operations and the malignity possibility of the thyroid tissue left behind (15.84% in our study) are taken into consideration, we believe that, despite the higher rate of post-operative complications, TT will be more beneficial in the surgical treatment of benign thyroid disorders, especially those which are bilateral or extended to substernal space or which presented with compression symptoms.

One of the most important limitations of our survey was no comparison between surgery and radioiodine therapy. To give attention to the high rate of thyroid malignancy in this study and low incidence of complication such as temporary RLN injury and no permanent injury to RLN and so parathyroid, total thyroidectomy could be a safe method in surgical treatment of MNG. As respects of breaking out more malignancy in patients with pressure symptom, surgeon should be more sensitive perform total thyroidectomy as soon as possible. Similarly mentioned in this study, FNA did not have any truth value in MNG diagnosis.

# Acknowledgements

This study is extracted from thesis with the code 1481 and supported by Guilan University. We thank Dr. Zahra Haghparast-Ghadim-Limudahi for critical reading of the manuscript and for the insightful suggestions.

### **Authors' Contributions**

Main Author: Mohammad Toluee; Data collection: Mohammad Reza Barzegar-Savasari, Yousef Shahrousvand; Analysis: Mohammad Reza Mobayen; Draft and revision: Mohammad Hassan Hedayati-Emami.

# **Funding/Support**

This study was supported by the Guilan road trauma research center of Pursina hospital in Rasht.

#### References

- Ho TW, Shaheen AA, Dixon E, Harvey A. Utilization of thyroidectomy for benign disease in the United States: a 15-year population-based study. Am J Surg. 2011;201(5):570-4.
- Knudsen N, Perrild H, Christiansen E, Rasmussen S, Dige-Petersen H, Jorgensen T. Thyroid structure and size and two-year follow-up of solitary cold thyroid nodules in an unselected population with borderline iodine deficiency. Eur J Endocrinol. 2000;142(3):224–30.
- 3. Unnikrishnan AG, Kalra S, Baruah M, Nair G, Nair V, Bantwal G, et al. Endocrine Society of India management guidelines for patients with thyroid nodules: a position statement. *Indian J Endocrinol Metab*. 2011;15(1):2–8.
- Sheikh IA, Waleem SS, Haider IZ, Haroon A, Ashfaq M. Total thyroidectomy as primary elective procedure in multinodular thyroid disease. J Ayub Med Coll Abbottabad. 2009;21(4):57–9.
- Gough IR, Wilkinson D. Total thyroidectomy for management of thyroid disease. World J Surg. 2000;24(8):962-5.
- Moalem J, Suh I, Duh QY. Treatment and prevention of recurrence of multinodular goiter: an evidence-based review of the literature. World J Surg. 2008;32(7):1301–12.
- Olson SE, Starling J, Chen H. Symptomatic benign multinodular goiter: unilateral or bilateral thyroidectomy? Surgery. 2007:142(4):458-61.
- Agarwal G, Aggarwal V. Is total thyroidectomy the surgical procedure of choice for benign multinodular goiter? An evidencebased review. World J Surg. 2008;32(7):1313–24.
- Vassiliou I, Tympa A, Arkadopoulos N, Nikolakopoulos F, Petropoulou T, Smyrniotis V. Total thyroidectomy as the single surgical option for benign and malignant thyroid disease: a surgical challenge. Arch Med Sci. 2013;9(1):74–8.
- Ozbas S, Kocak S, Aydintug S, Cakmak A, Demirkiran MA, Wishart GC. Comparison of the complications of subtotal, near total and total thyroidectomy in the surgical management of multinodular goitre. *Endocr J.* 2005;52(2):199–205.
- Bauer PS, Murray S, Clark N, Pontes DS, Sippel RS, Chen H. Unilateral thyroidectomy for the treatment of benign multinodular goiter. J Surg Res. 2013;184(1):514–8.
- Bron LP, O'Brien CJ. Total thyroidectomy for clinically benign disease of the thyroid gland. Br J Surg. 2004;91(5):569-74.
- Barczynski M, Konturek A, Stopa M, Cichon S, Richter P, Nowak W. Total thyroidectomy for benign thyroid disease: is it really worthwhile? Ann Surg. 2011;254(5):724-9.
- 14. Friguglietti CU, Lin CS, Kulcsar MA. Total thyroidectomy for be-

- nign thyroid disease. Laryngoscope. 2003;113(10):1820-6.
- Barczynski M, Konturek A, Hubalewska-Dydejczyk A, Golkowski F, Cichon S, Nowak W. Five-year follow-up of a randomized clinical trial of total thyroidectomy versus Dunhill operation versus bilateral subtotal thyroidectomy for multinodular nontoxic goiter. World J Surg. 2010;34(6):1203-13.
- Bakiri F, Hassaim M, Bourouba MS. Subtotal thyroidectomy for benign multinodular goiter: a 6-month postoperative study of the remnant's function and sonographic aspect. World J Surg. 2006;30(6):1096-9.
- Tezelman S, Borucu I, Senyurek Giles Y, Tunca F, Terzioglu T. The change in surgical practice from subtotal to near-total or total thyroidectomy in the treatment of patients with benign multinodular goiter. World J Surg. 2009;33(3):400–5.
- Mazzaferri EL, Kloos RT. Clinical review 128: current approaches to primary therapy for papillary and follicular thyroid cancer. J Clin Endocrinol Metab. 2001;86(4):1447–63.
- Lefevre JH, Tresallet C, Leenhardt L, Jublanc C, Chigot JP, Menegaux F. Reoperative surgery for thyroid disease. *Langenbecks Arch Surg.* 2007;392(6):685–91.
- Colak T, Akca T, Kanik A, Yapici D, Aydin S. Total versus subtotal thyroidectomy for the management of benign multinodular goiter in an endemic region. ANZ J Surg. 2004;74(11):974–8.
- World Health Organization. Indicators for assessing iodine deficiency disorders and the control through salt iodization. Geneva: World Health Organization; 1994.
- Hanumanthappa MB, Gopinthan S, Rithin S. The incidence of malignancy in multi-nodular goiter: a prospective study at a tertiary academic center. J Clin Diagn Res. 2012;6(2):267–70.
- Lin JD, Chao TC, Huang BY, Chen ST, Chang HY, Hsueh C. Thyroid cancer in the thyroid nodules evaluated by ultrasonography and fine-needle aspiration cytology. *Thyroid*. 2005;15(7):708-17.
- 24. Gal I, Solymosi T, Lukacs-Toth G, Weber G. [Effectiveness and safety of total thyroidectomy in the management of benign multinodular goiters]. *Magy Seb.* 2013;**66**(5):245–9.
- Veyseller B, Aksoy F, Demirhan H, Yildirim YS, Ertas B, Acikalin RM, et al. [Total thyroidectomy in benign thyroid diseases]. Kulak Burun Bogaz Ihtis Derg. 2009;19(6):299–303.
- Efremidou EI, Papageorgiou MS, Liratzopoulos N, Manolas KJ.
   The efficacy and safety of total thyroidectomy in the management of benign thyroid disease: a review of 932 cases. Can J Surg. 2009;52(1):39-44.
- 27. Al-Yaarubi S, Farhan H, Al-Futaisi A, Al-Qassabi S, Al-Rasadi K, Al-Riyami S, et al. Accuracy of ultrasound-guided fine-needle aspiration cytology for diagnosis of carcinoma in patients with multinodular goiter. *Indian | Endocrinol Metab.* 2011;15(Suppl 2):S132-5.
- Rios A, Rodriguez JM, Galindo PJ, Montoya M, Tebar FJ, Sola J, et al. Utility of fine-needle aspiration for diagnosis of carcinoma associated with multinodular goitre. Clin Endocrinol (Oxf). 2004;61(6):732-7.